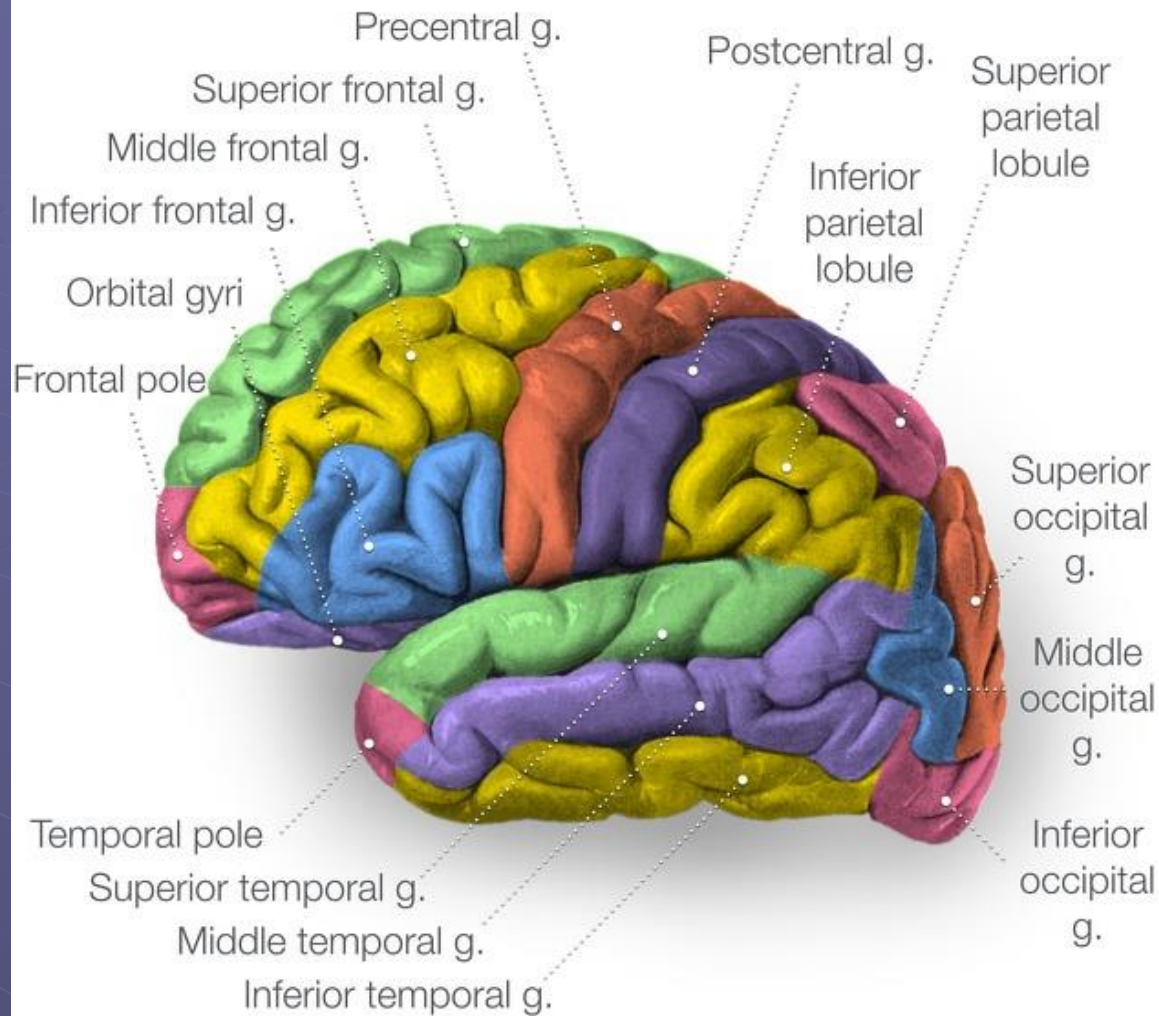
Adapted from illustration from "Sobotta's Textbook and Atlas of Human Anatomy" 1908, now in the public domain.



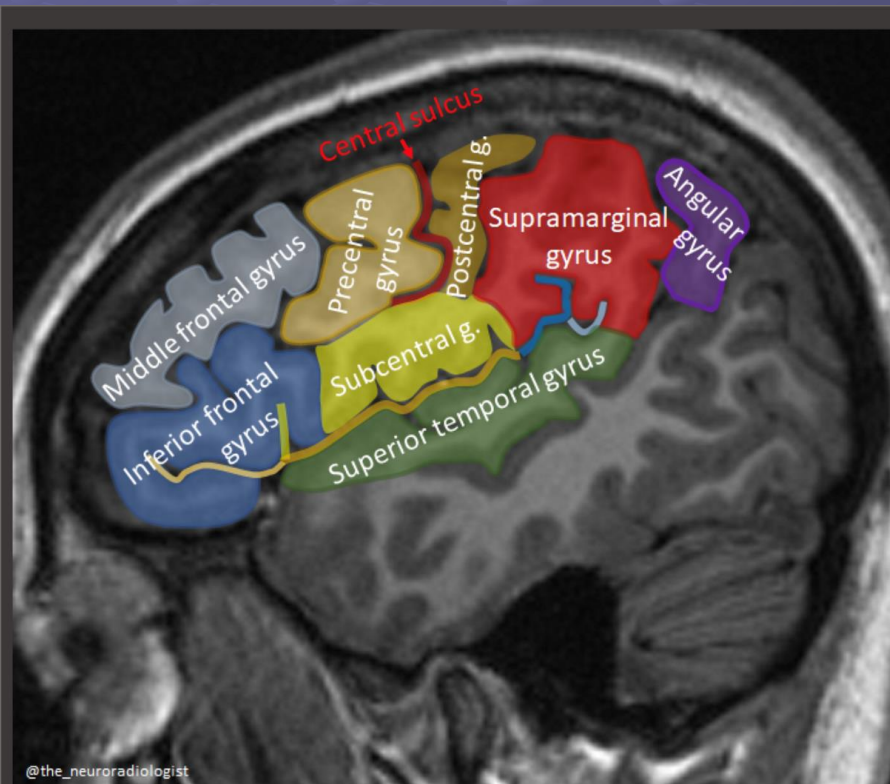

Perisylvian cortical and sulcal anatomy

A walk along and around the Sylvian fissure

Functional Mapping



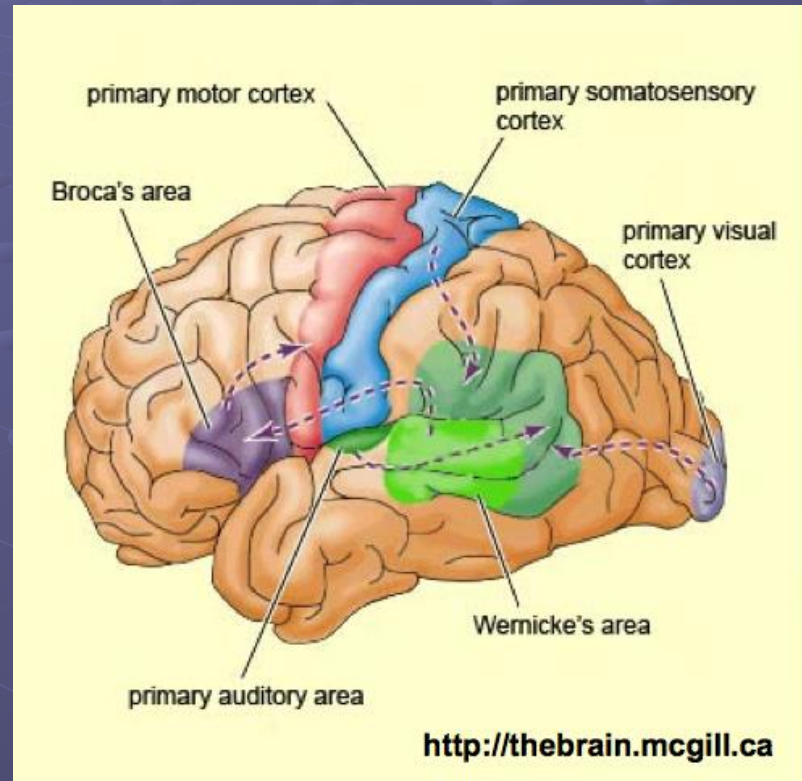

Anatomy

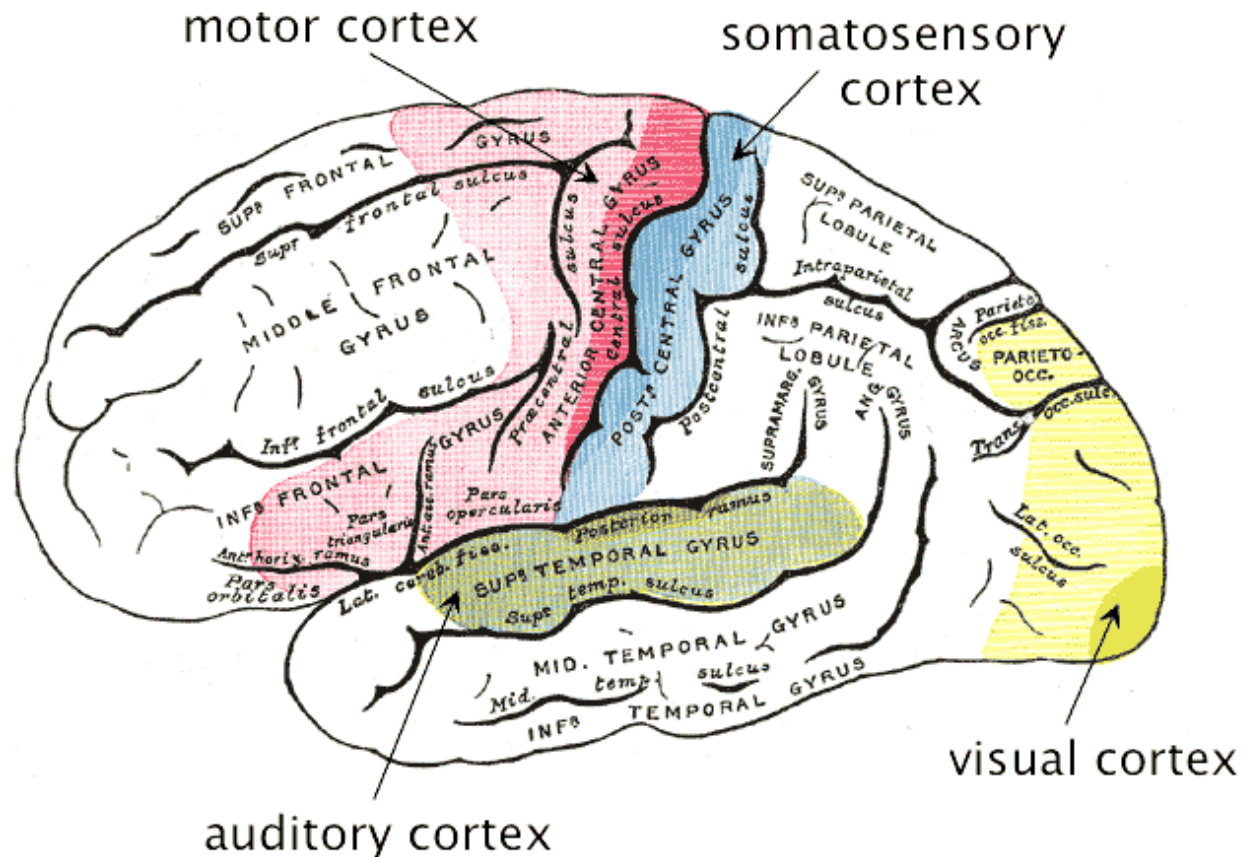

Frontal lobe

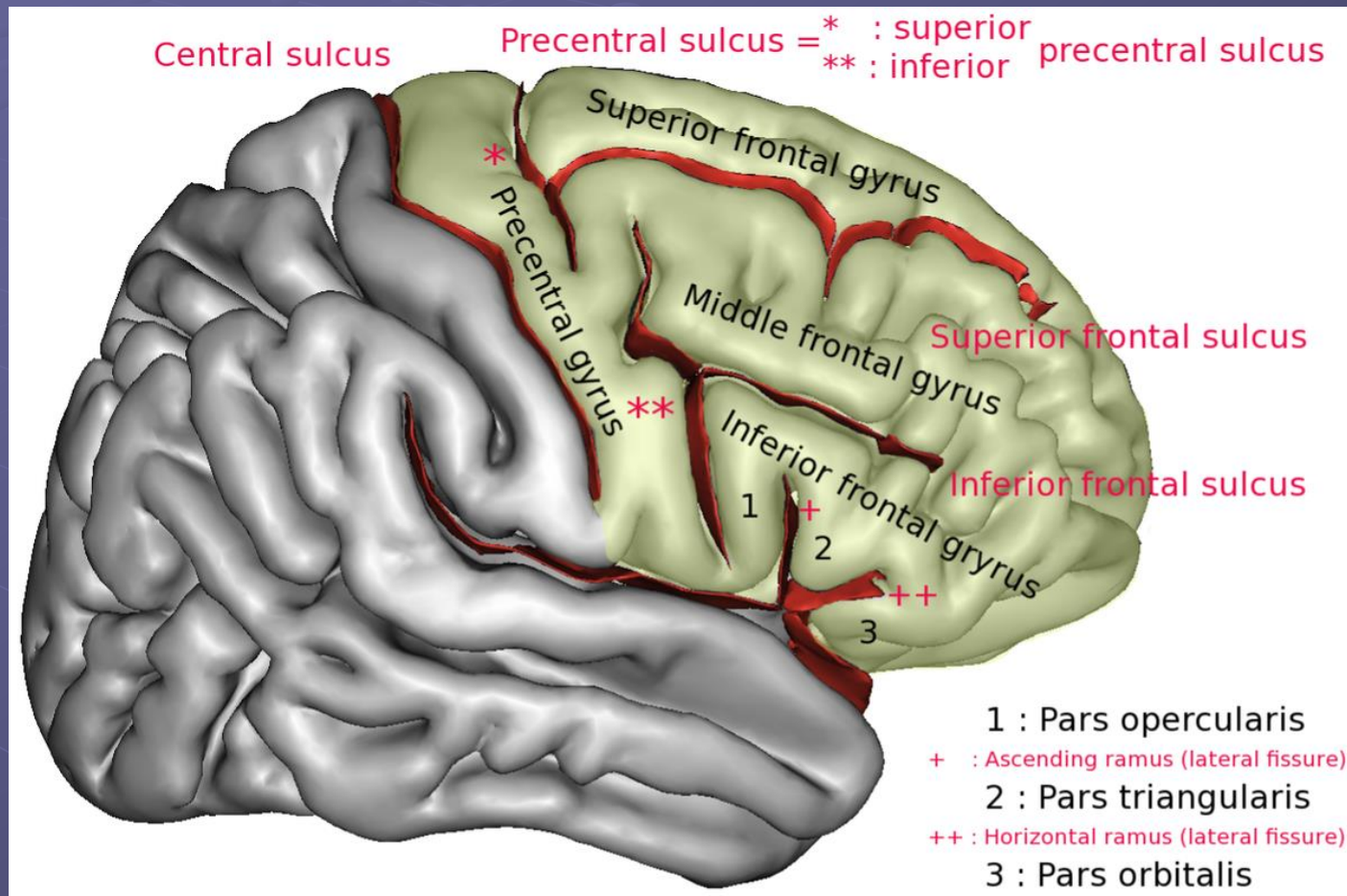

Frontal lobe

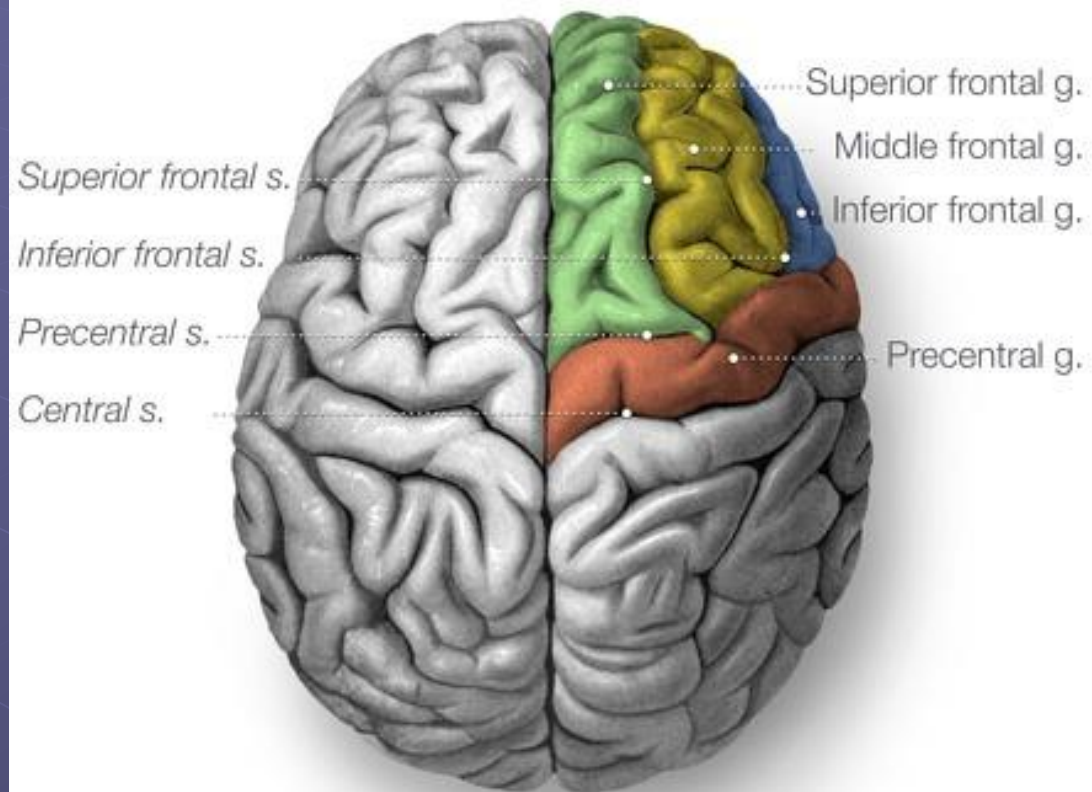

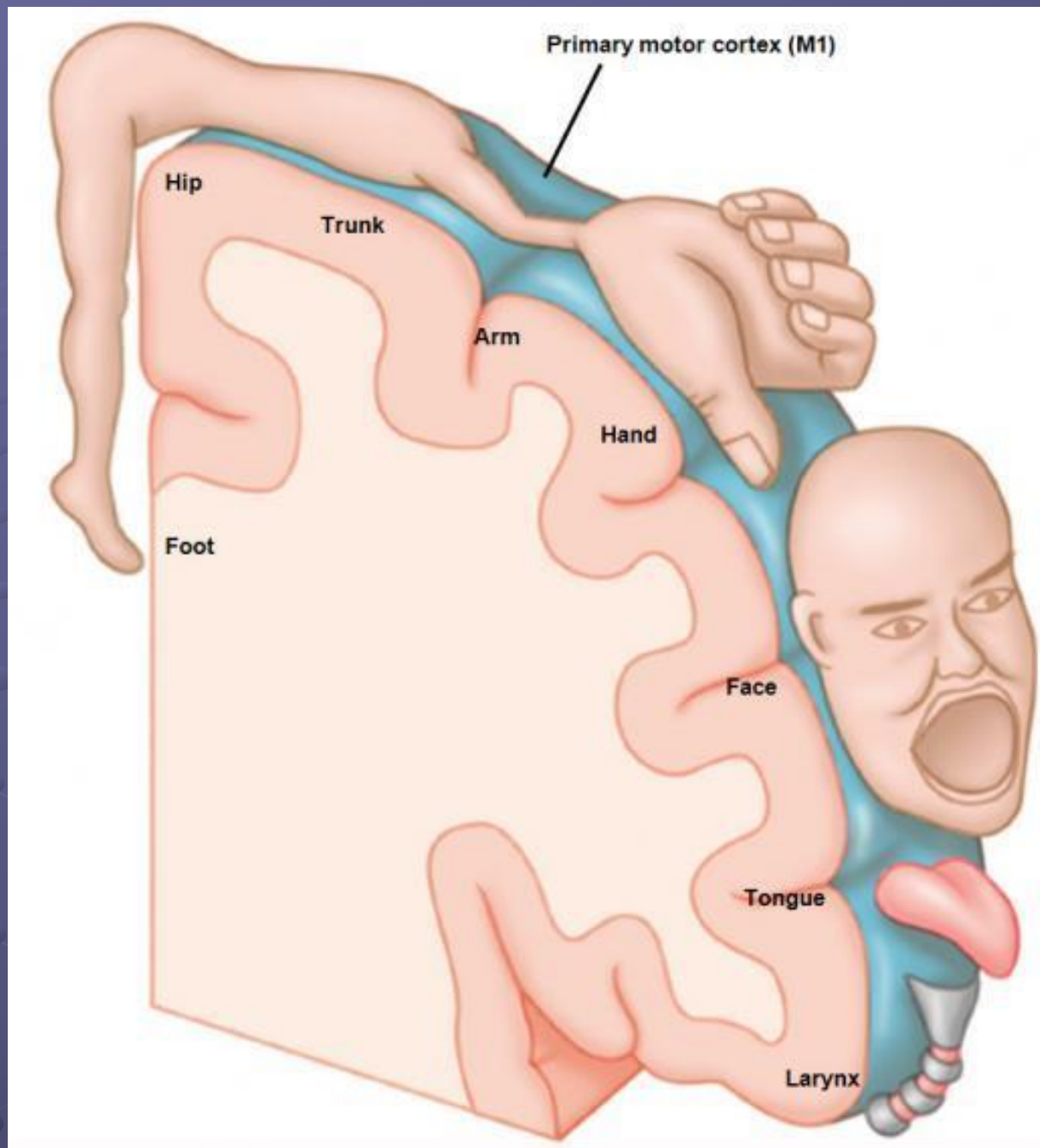

Parietal Lobe

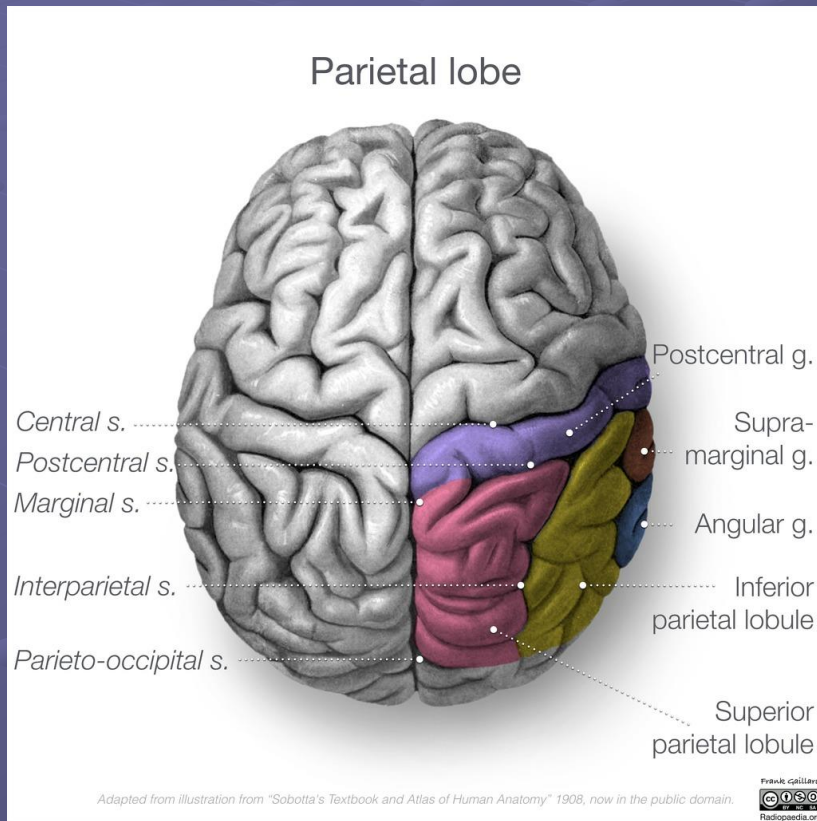

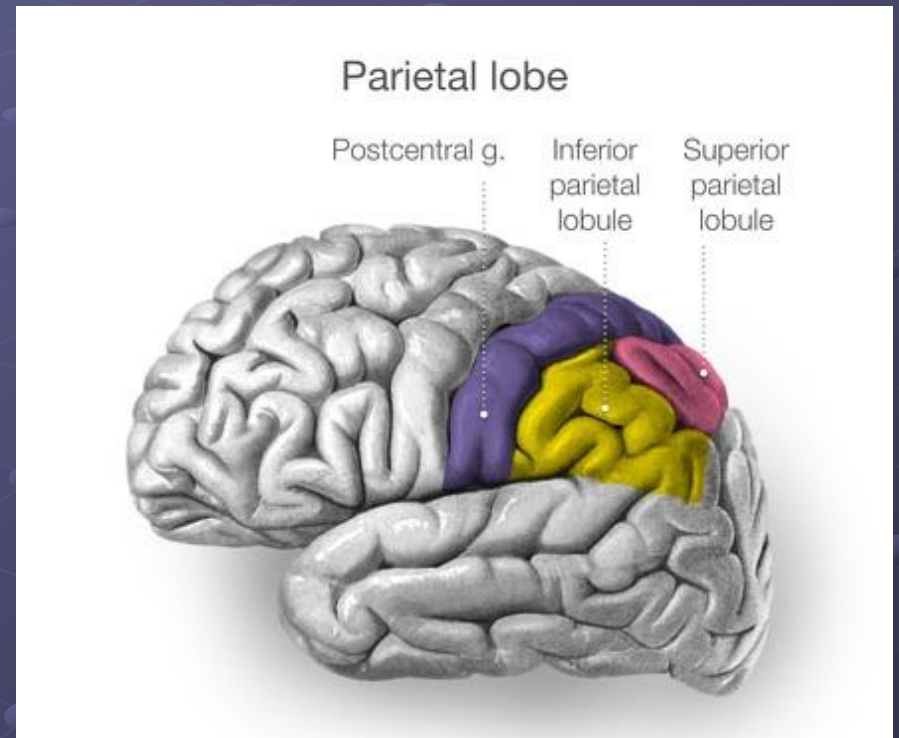

Parietal Lobe

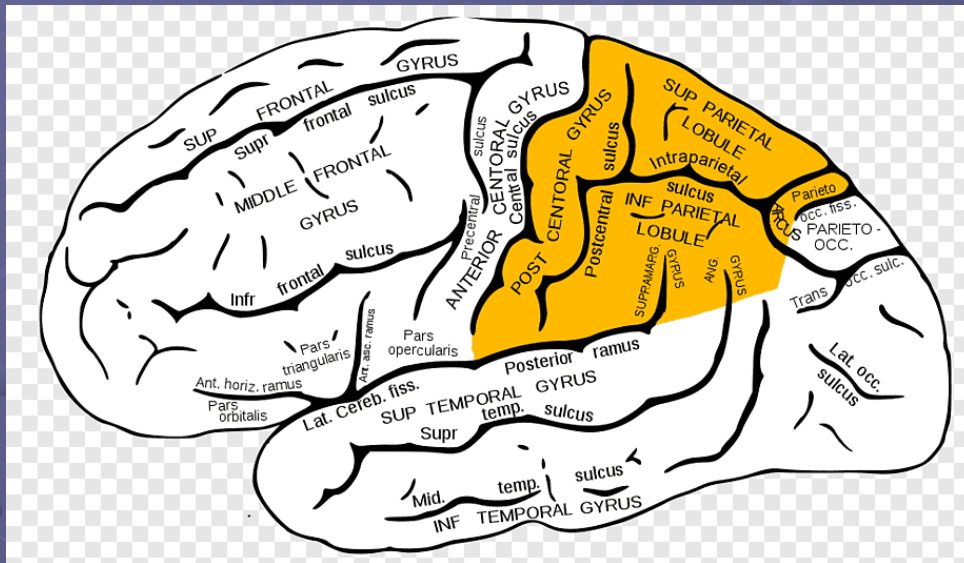

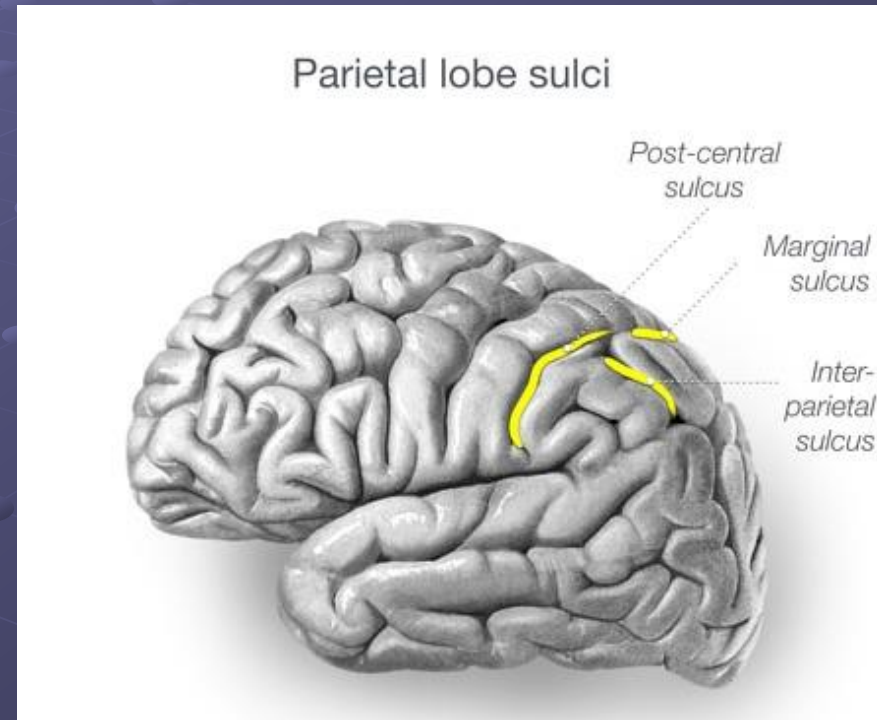

Temporal lobe

LATERAL VIEW

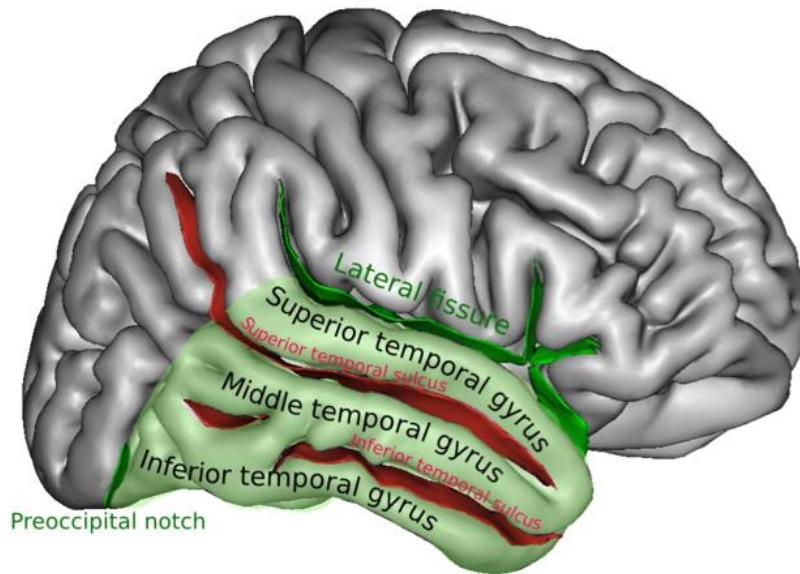

MIDSAGITTAL & OBLIQUE VIEW

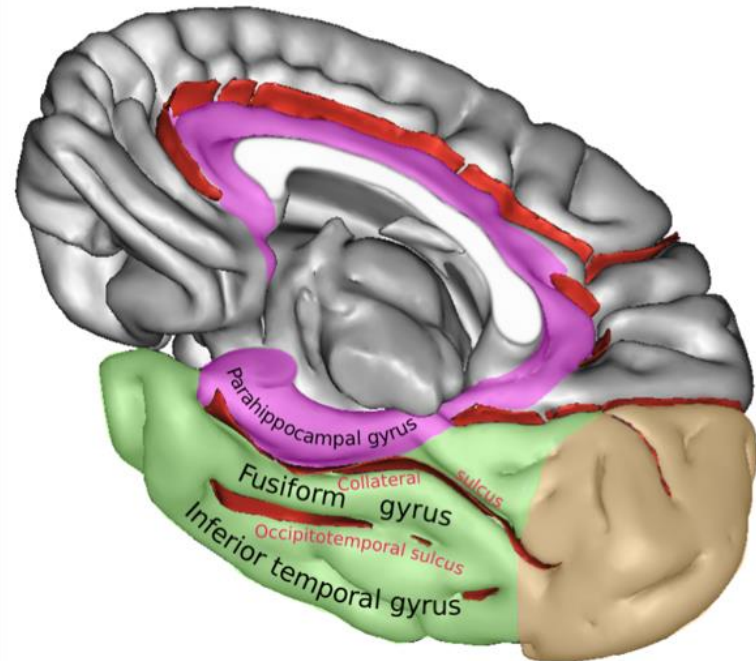

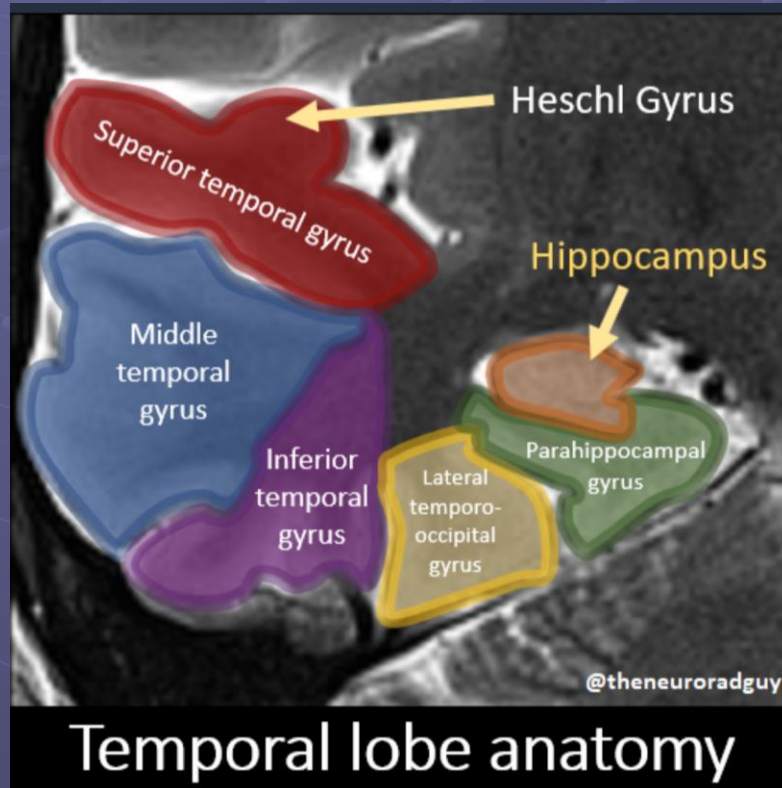

Occipital lobe



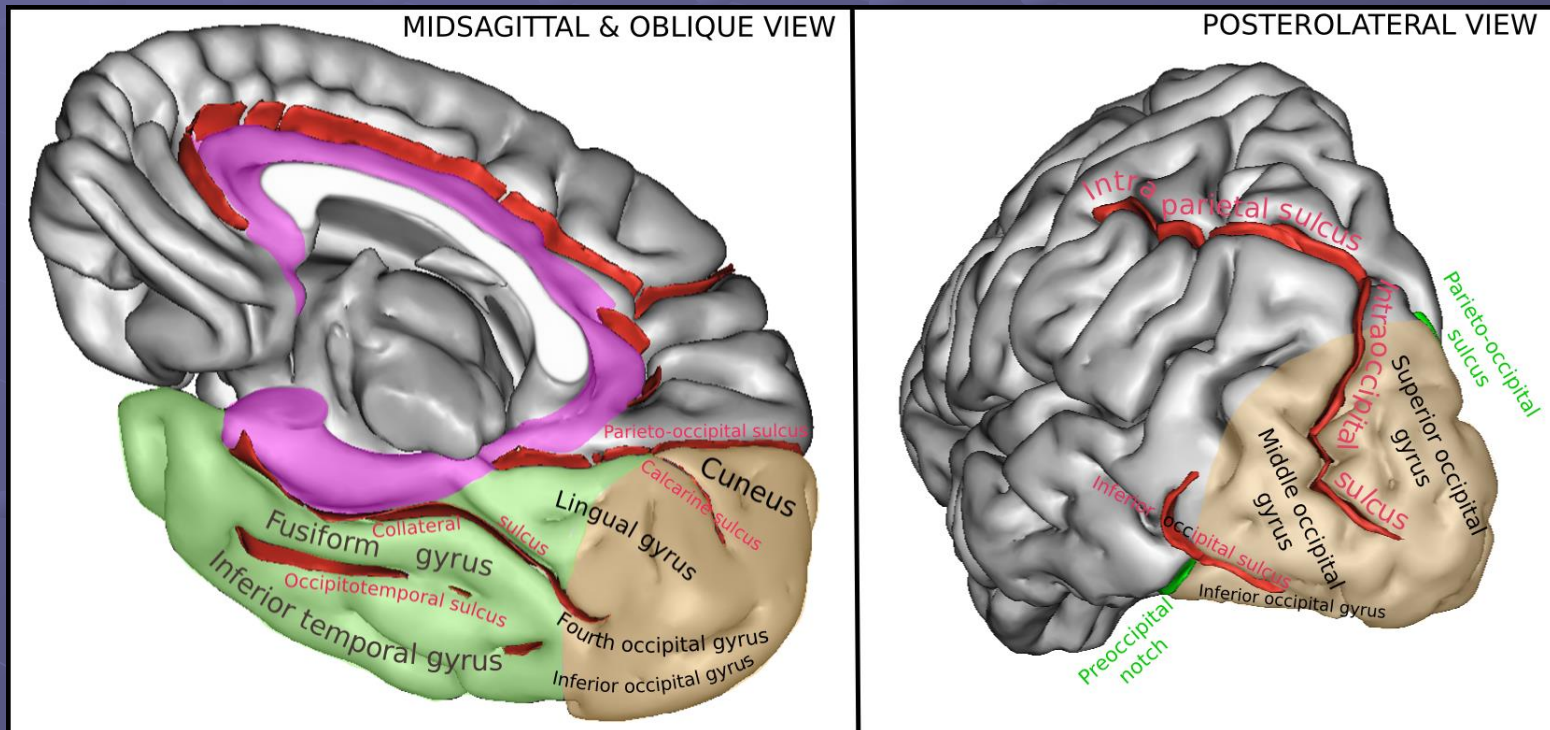

Occipital lobe



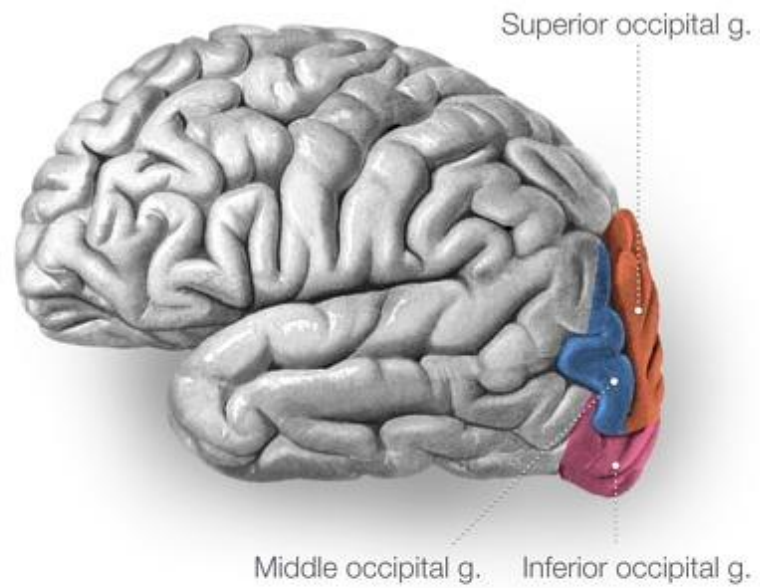

Adapted from illustration from "Sobotta's Textbook and Atlas of Human Anatomy" 1908, now in the public domain.

Occipital lobe

Occipital lobe sulci



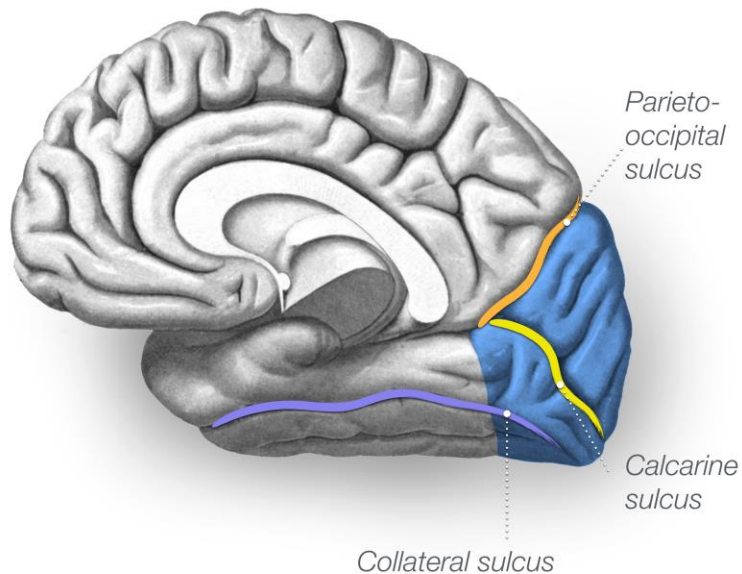

Adapted from illustration from "Sobotta's Textbook and Atlas of Human Anatomy" 1908, now in the public domain.



Cuneus



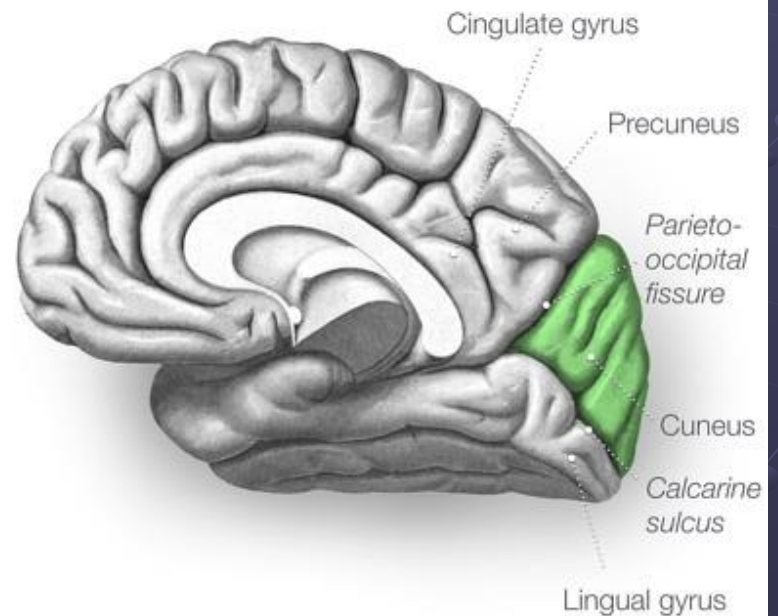

Adapted from illustration from "Sobotta's Textbook and Atlas of Human Anatomy" 1908, now in the public domain.

