Occipital lobe



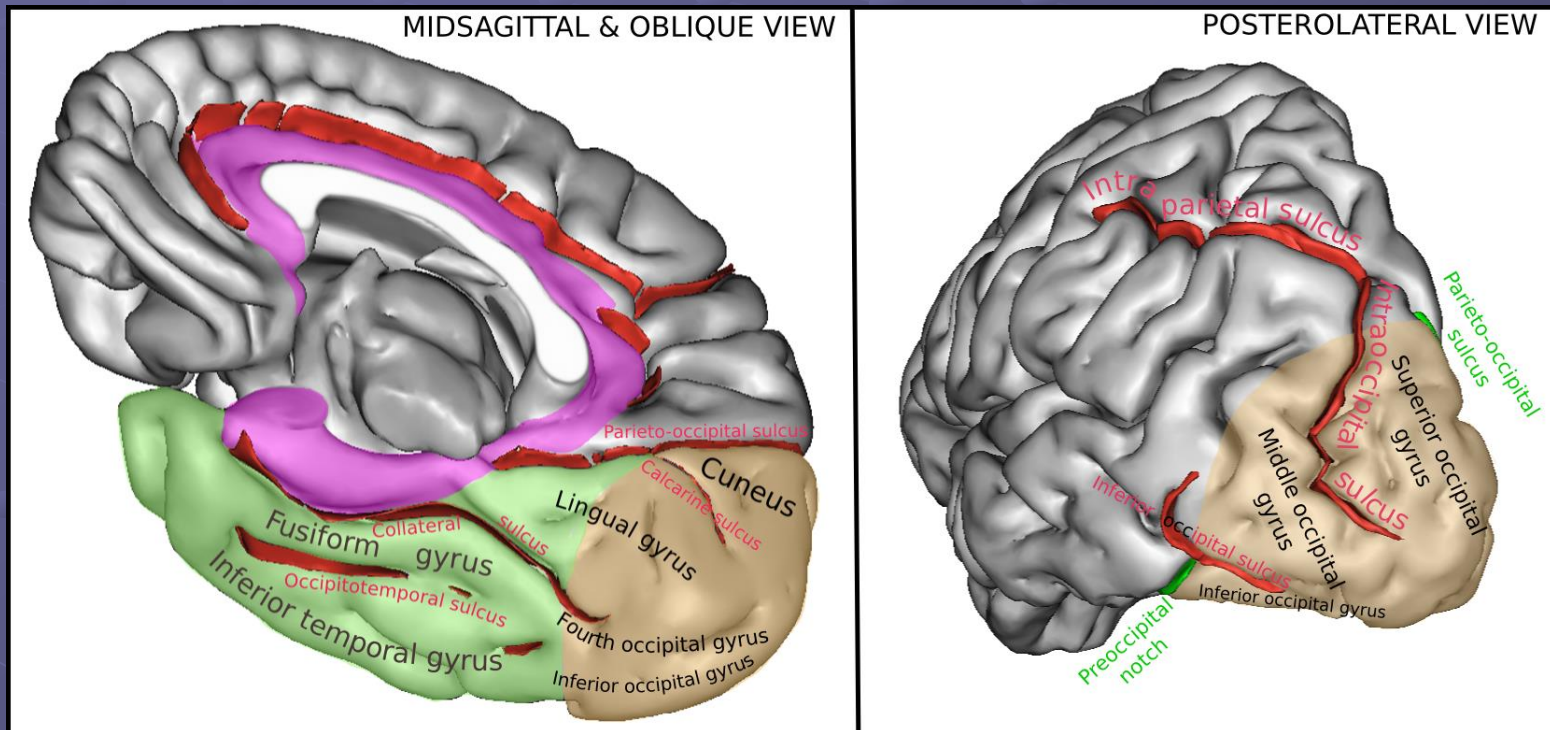

Occipital lobe



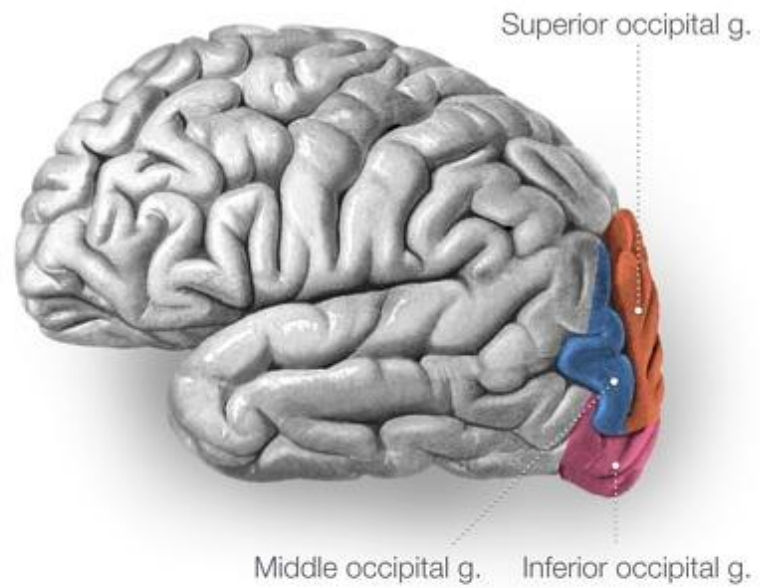

Adapted from illustration from "Sobotta's Textbook and Atlas of Human Anatomy" 1908, now in the public domain.

Occipital lobe

Occipital lobe sulci



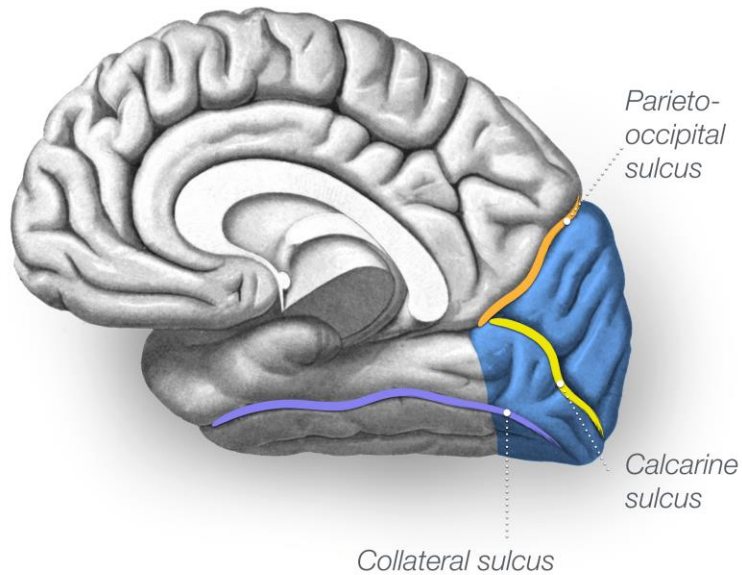

Adapted from illustration from "Sobotta's Textbook and Atlas of Human Anatomy" 1908, now in the public domain.



Cuneus



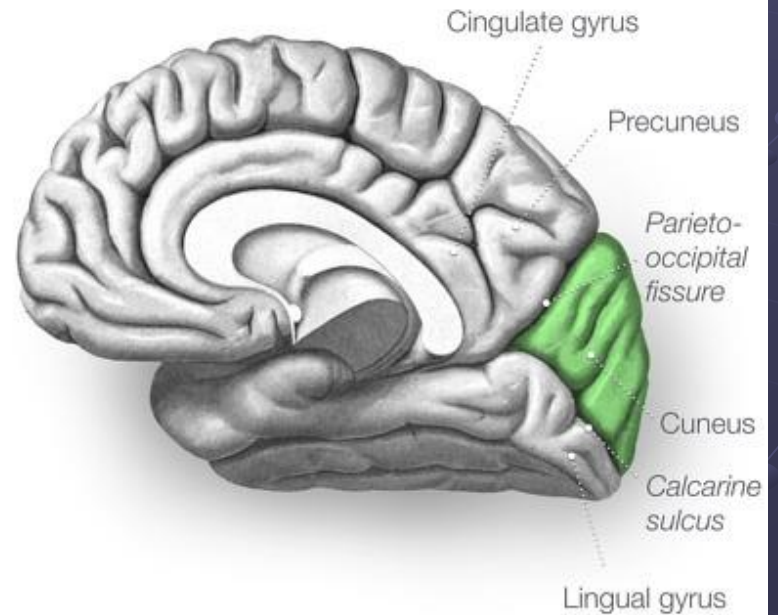

Adapted from illustration from "Sobotta's Textbook and Atlas of Human Anatomy" 1908, now in the public domain.



