Sylvian Fissure (Lateral Sulcus)

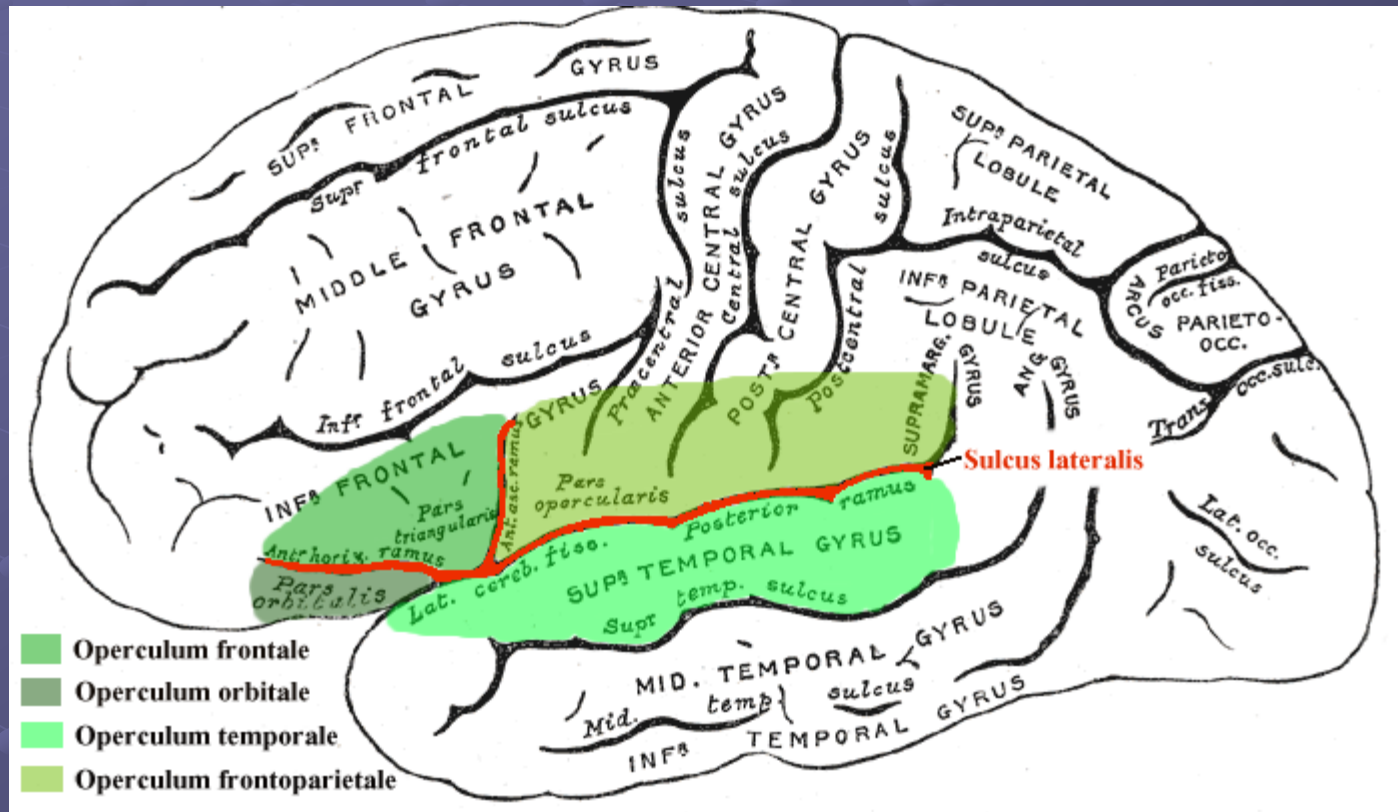

Insular cortex



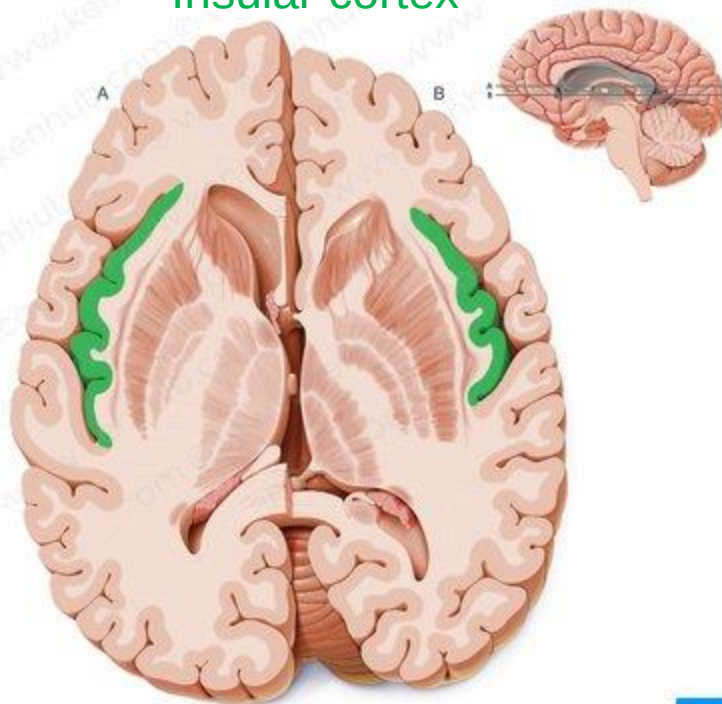

© www.kenhub.com

Insula and operculum



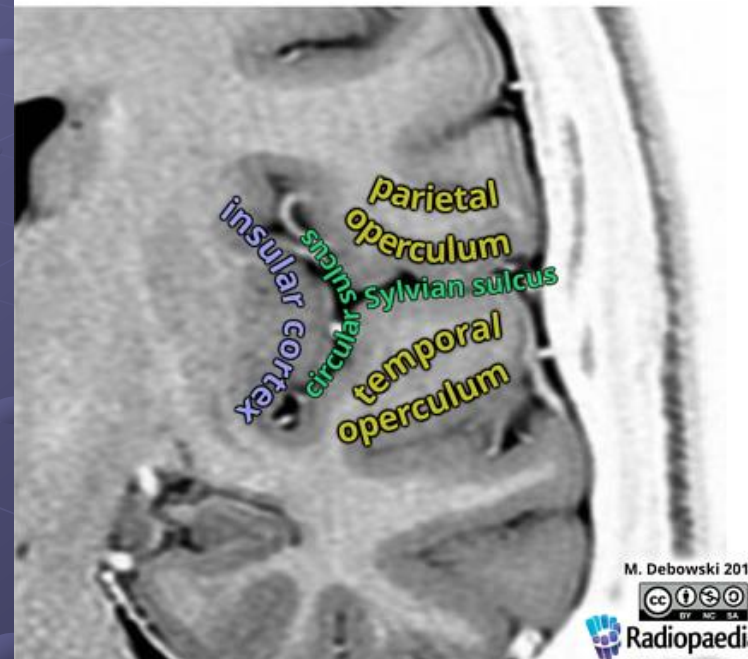

M. Debowski 2019



Radiopaedia

Insula and operculum

