

A)

Abducens nerve

Facial nerve

Corticospinal tract

Transverse
pontine fibres

Spinothalamic
tract

Medial lemniscus



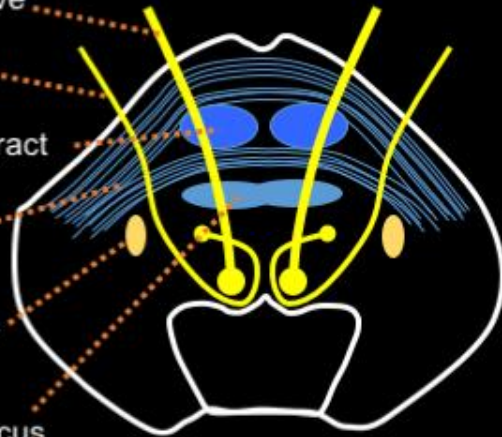

B)



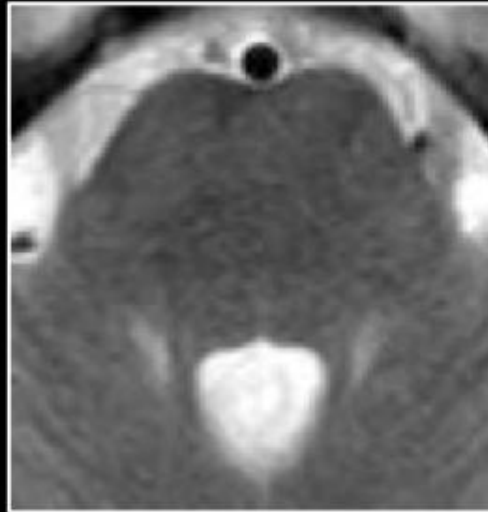

C)

