Sublingual Space





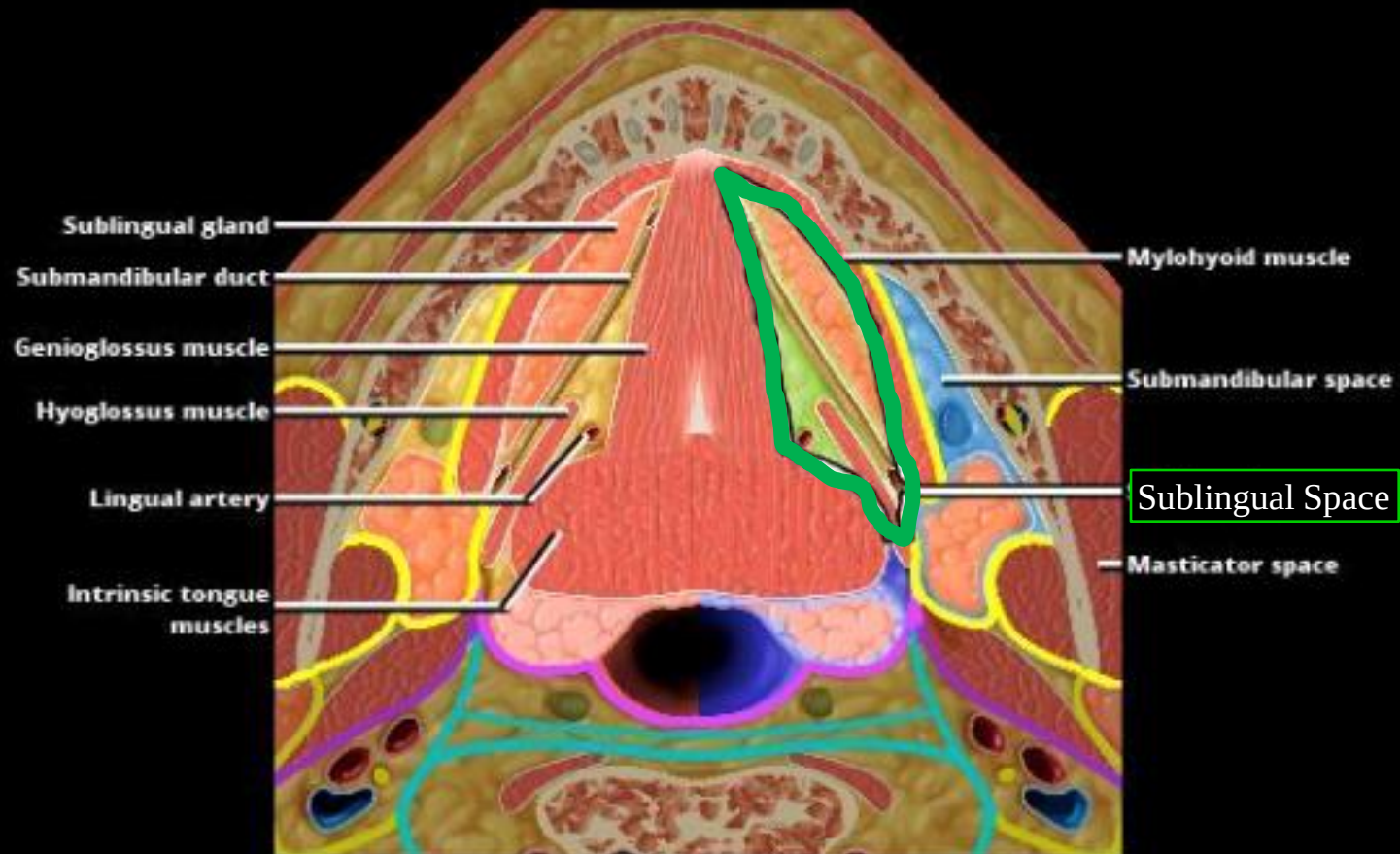

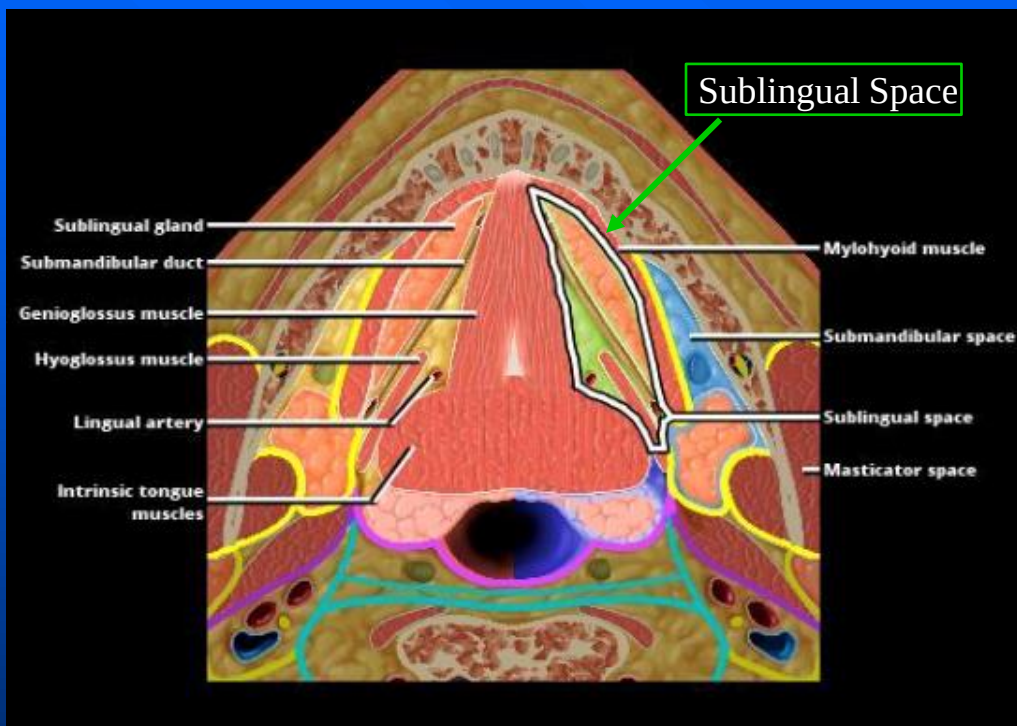

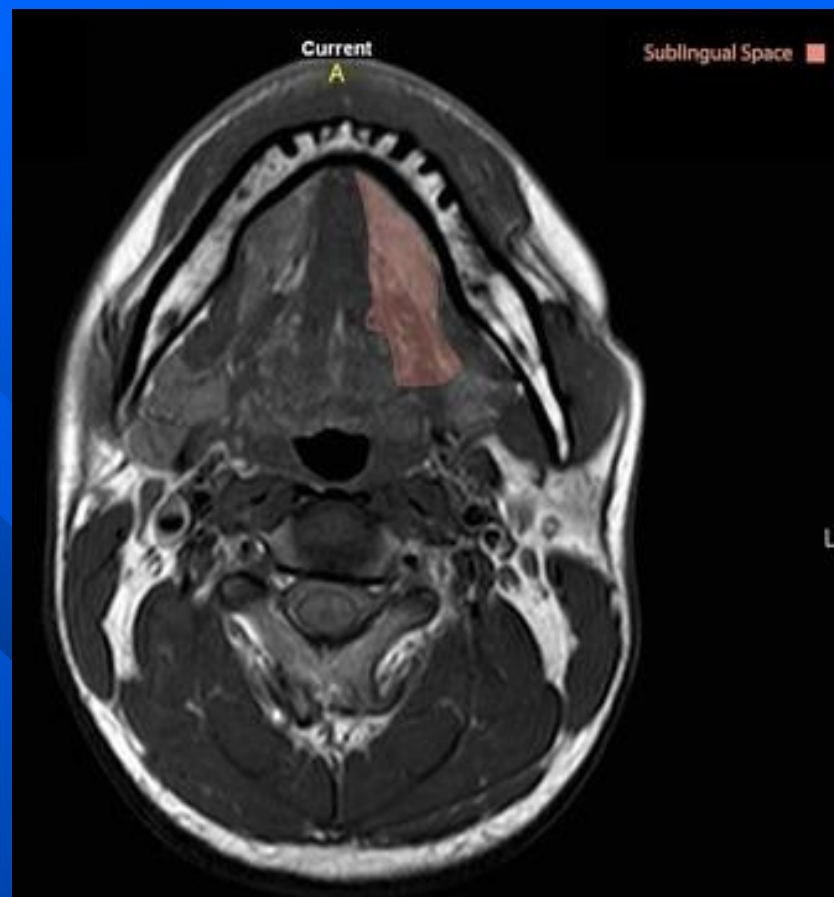

Sublingual and Submandibular space



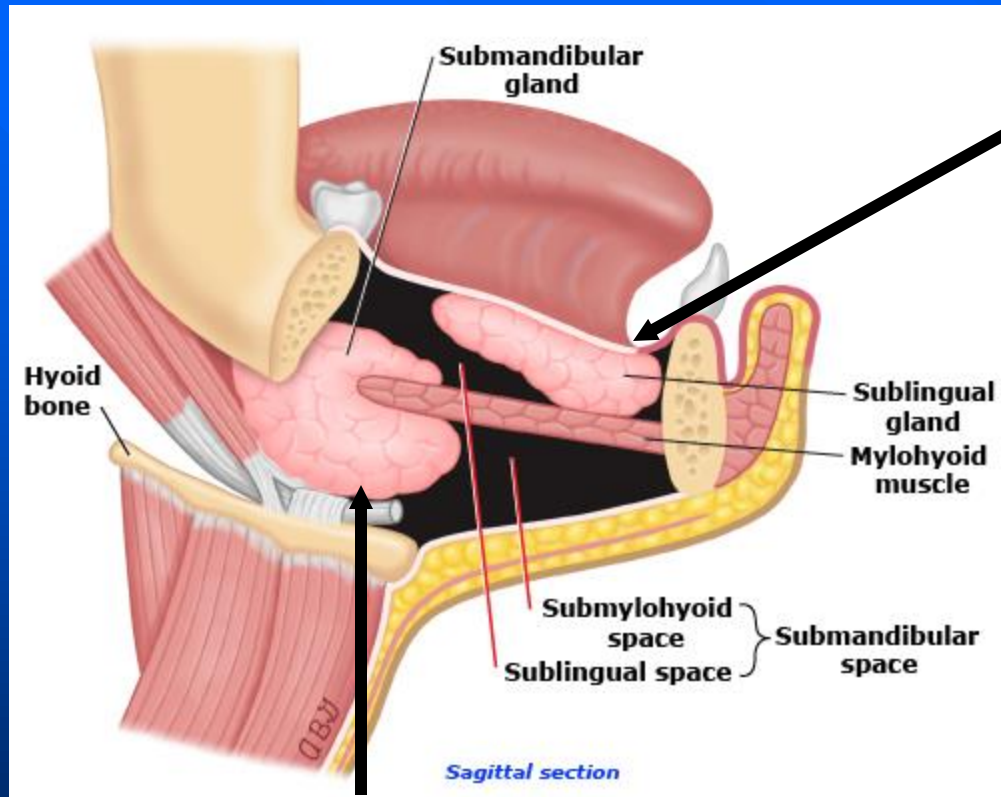

Sublingual gland
superior to
mylohyoid

Submandibular superior and inferior to mylohyoid

Sublingual space – Contents

- **Submandibular duct** is approximately 5cm long
- Deep aspect of the submandibular gland bends round the posterior aspect of the **mylohyoid muscle** to abut into the posterior aspect of the floor of mouth

