Submandibular Space





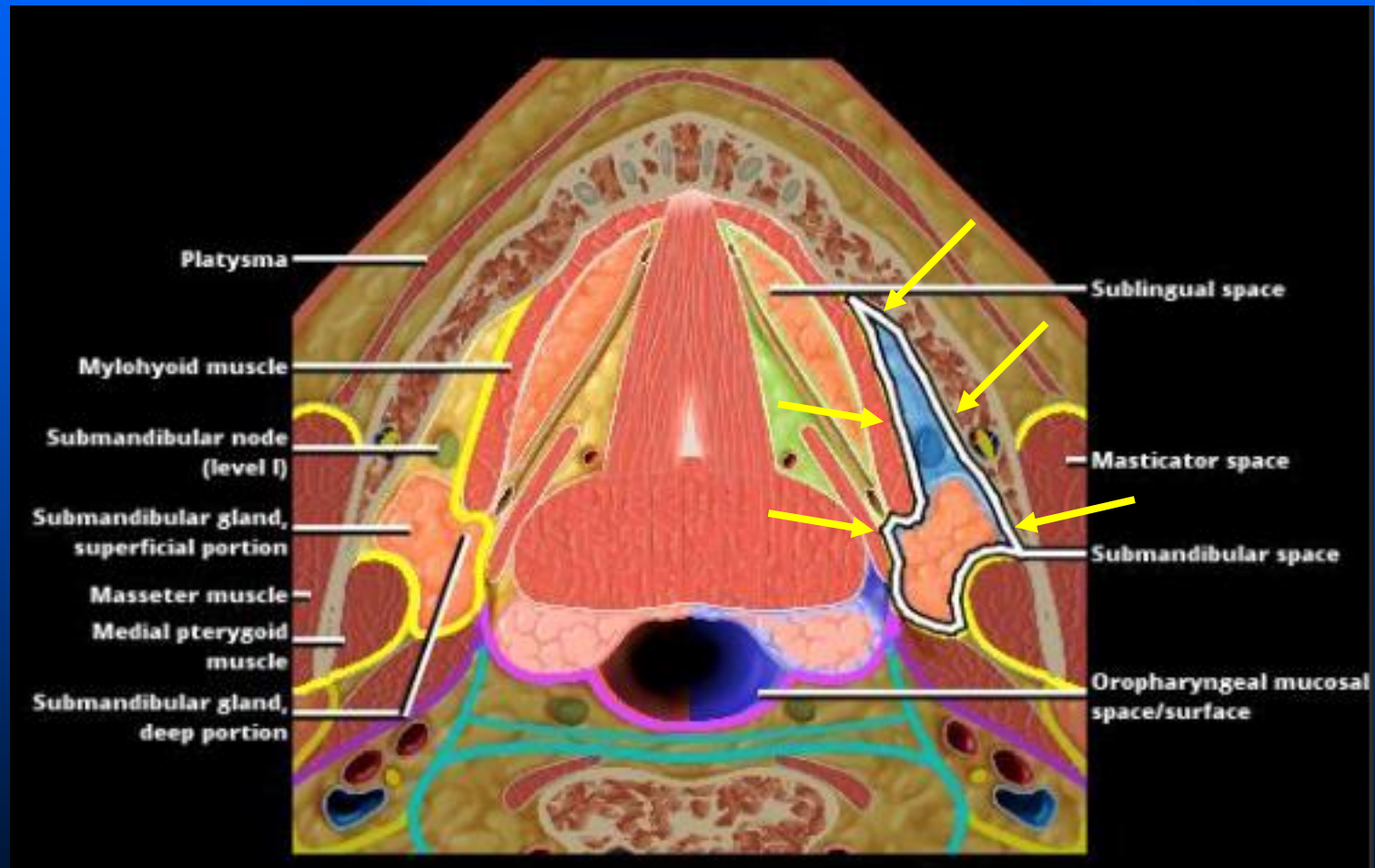

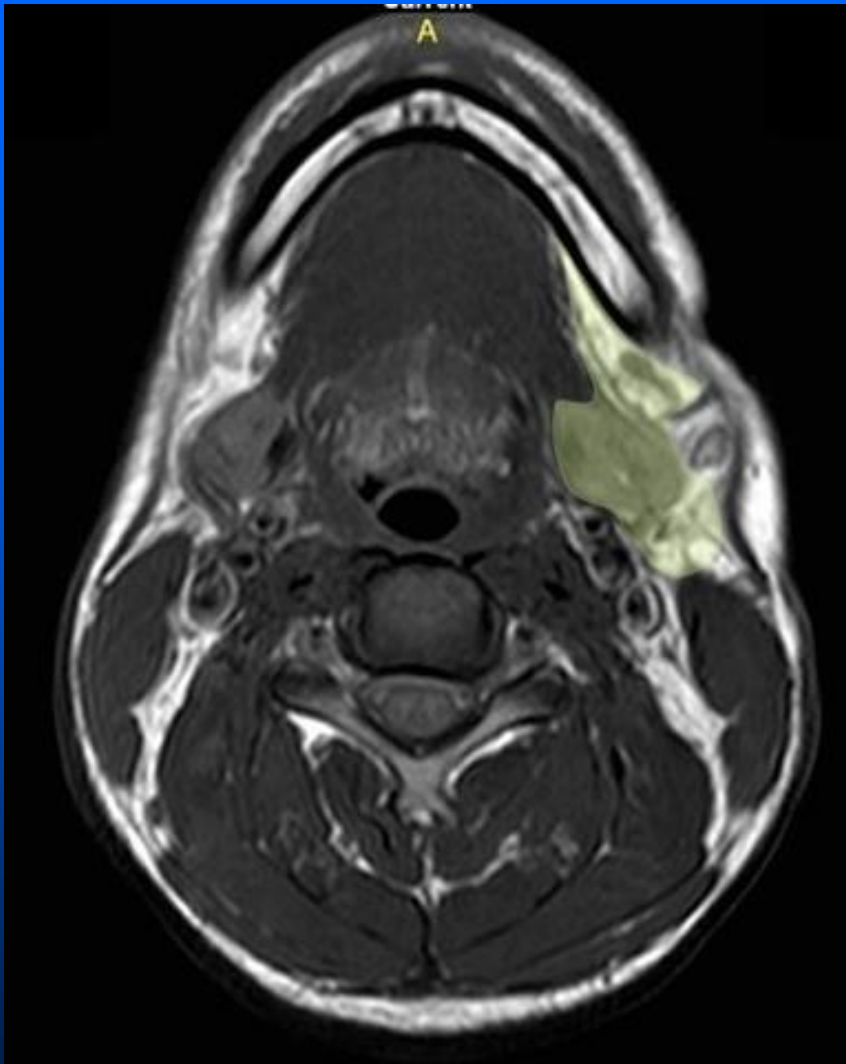

Contents:

- Superficial (main) portion of the submandibular gland
- Submandibular lymph nodes (level Ib)
- facial artery and vein
- Fat
- Inferior loop of the hypoglossal nerve