Interstitial lung disease



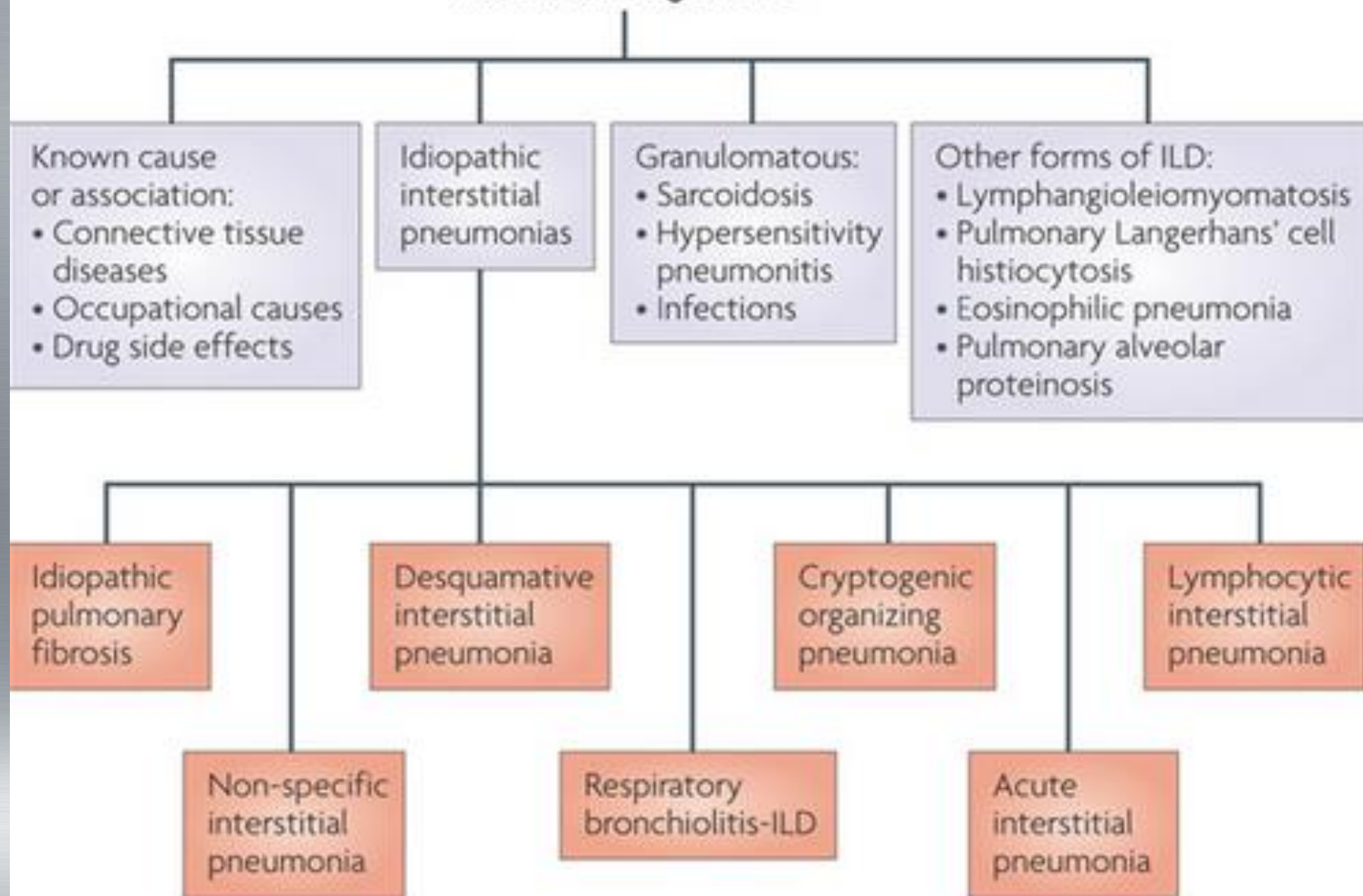

Major Idiopathic Interstitial Pneumonias

Category	Clinical-Radiologic-Pathologic Diagnosis	Associated Radiographic and/or Pathologic pattern
Chronic fibrosing	IPF	UIP
	Idiopathic nonspecific interstitial Pneumonia (iNSIP)	NSIP
Smoking-related	Respiratory bronchiolitis-ILD (RB-ILD)	Respiratory bronchiolitis
	Desquamative interstitial pneumonia (DIP)	Desquamative interstitial pneumonia
Acute/subacute	Cryptogenic organizing pneumonia (COP)	Organizing pneumonia
	Acute interstitial pneumonia (AIP)	Diffuse alveolar damage

Lung predominance of some DLD

Upper Lung	Cardiac edema
Sarcoidosis	Metastases
Cystic Fibrosis	Central Lung
RB and RB-ILD	Pulmonary hemorrhage
Centrilobular emphysema	Pulmonary alveolar proteinosis
Hypersensitivity Pneumonitis	Renal edema
Langerhans Cell Histiocytosis	MALT lymphoma
Pneumocystis Jjroveci Pneumonia	Peripheral Lung
Silicosis and CWP	Idiopathic UIP
Lower Lung	NSIP
Idiopathic UIP	Asbestosis
NSIP	Paraseptal emphysema
Asbestosis	Chronic eosinophilic pneumonia
Desquamative Interstitial Pneumonia	Organizing pneumonia

