Old lacunar Infarction



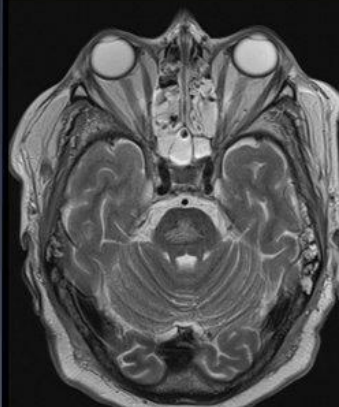

Pontine myelinolysis



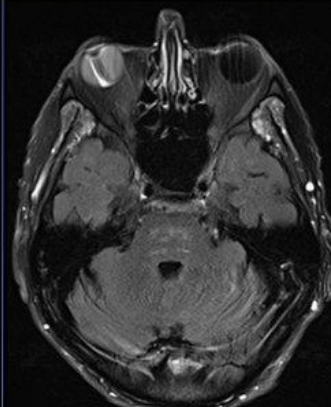

Microvascular changes



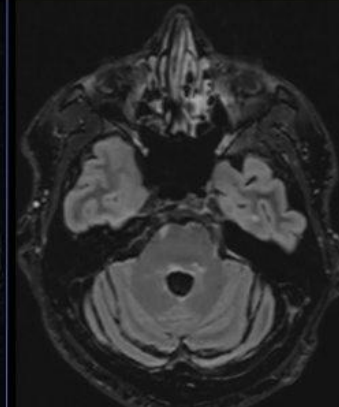

Multiple Sclerosis



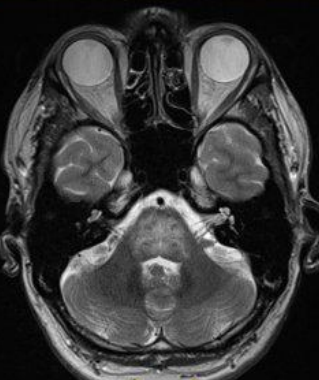

**Listeria
Rhombencephalitis**



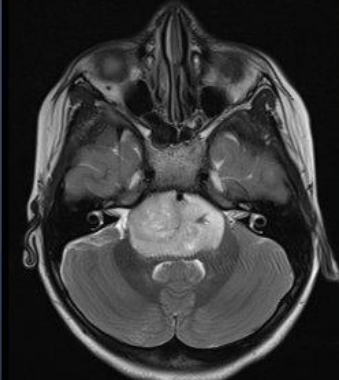

**H3K27M midline
glioma**



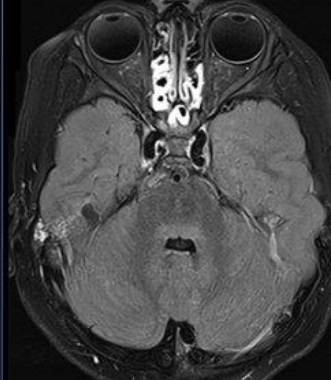

**EV71
rhombencephalitis**



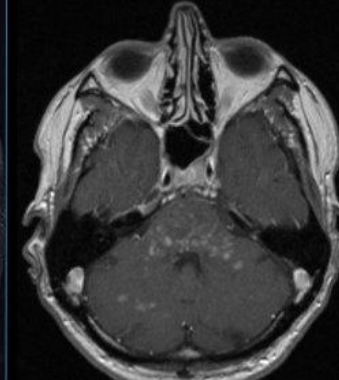

CLIPPERS



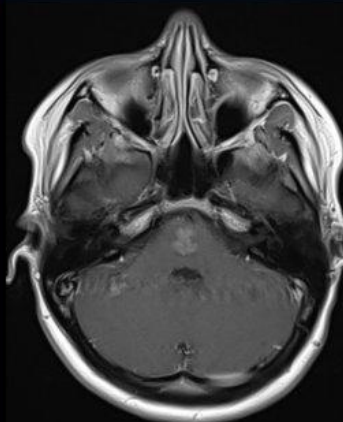

Capillary telangiectasia



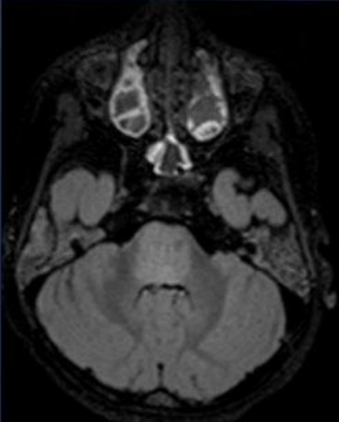

ADEM



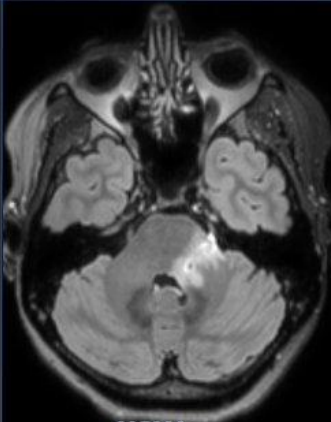

**HSV1-
rhombencephalitis**



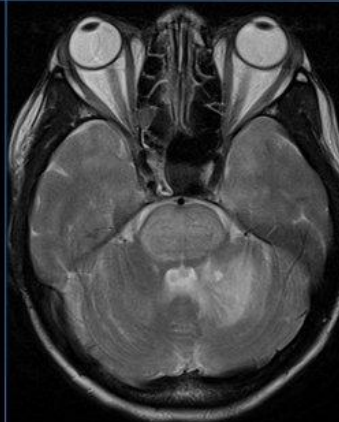

Central Variant PRES