Glioma



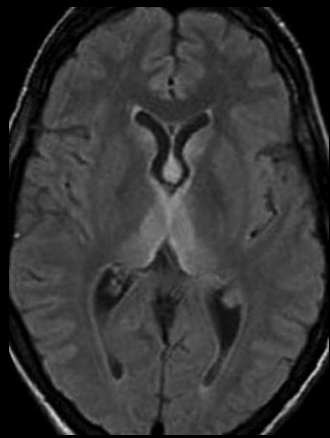

Wernicke encephalopathy



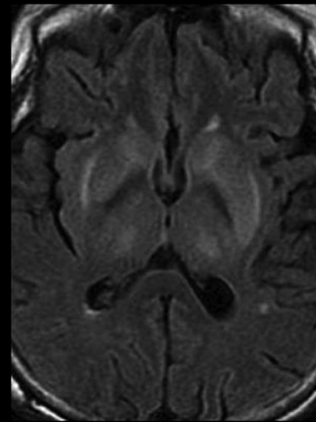

Osmotic myelinolysis



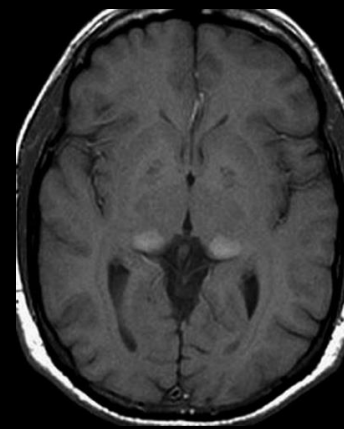

Fabry Disease



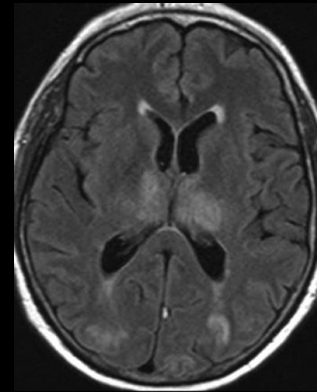

PRES



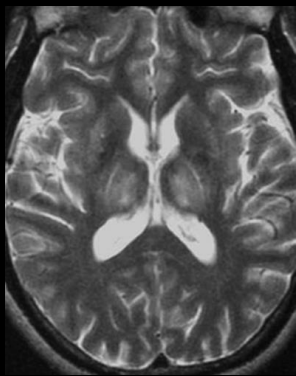

Wilson's Disease



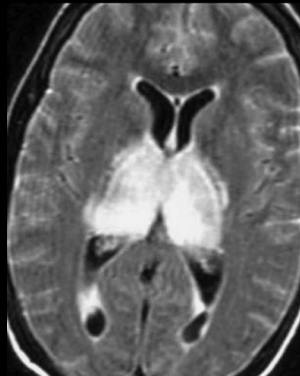

Encephalitis (West Nile)



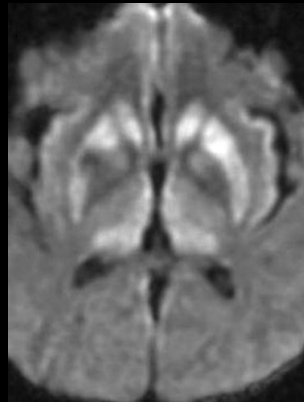

CJD



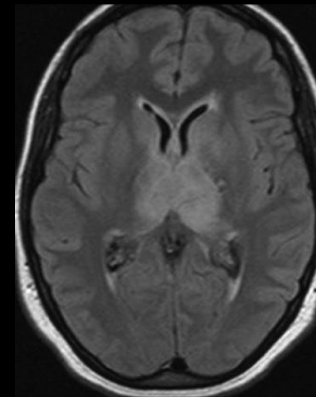

Deep Vein Thrombosis



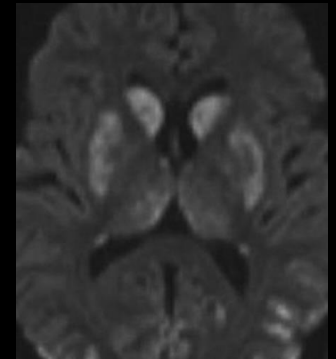

Hypoxic event



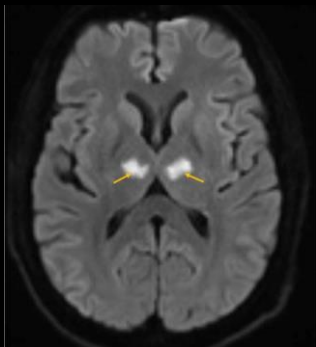

Artery of percheron infarct



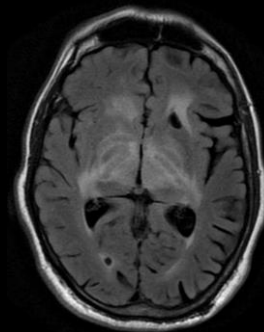

CNS Lymphoma



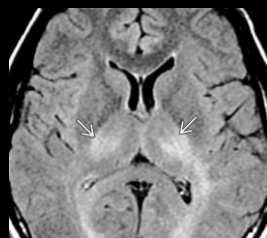

Infectious mononucleosis.
EBV commonly involves the
basal ganglia, thalami,
cortex, &/or brainstem.



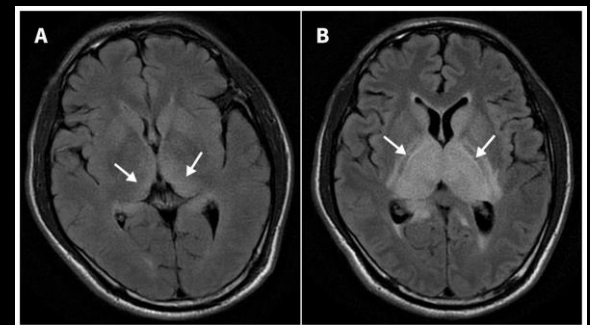

Japanese encephalitis virus