Lateral Ankle ligaments

- Syndesmosis - Ant and Post tibiofibular ligaments and intrasosseus membrane.
- On axial at level of tibio talar joint.
- Anterior talofibular ligament
 - Most common torn
- Calcaneofibular ligament
 - May tear next
 - May be seen best on coronal images
- Posterior talofibular ligament
 - Rarely torn

Anterior talofibular ligament tear



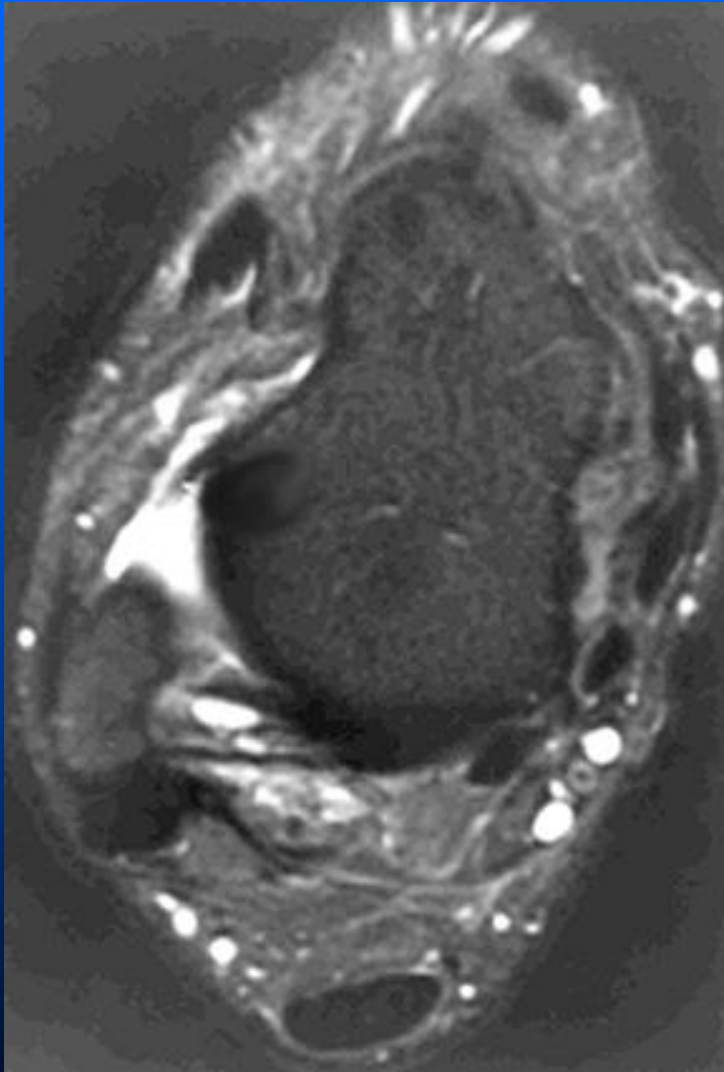

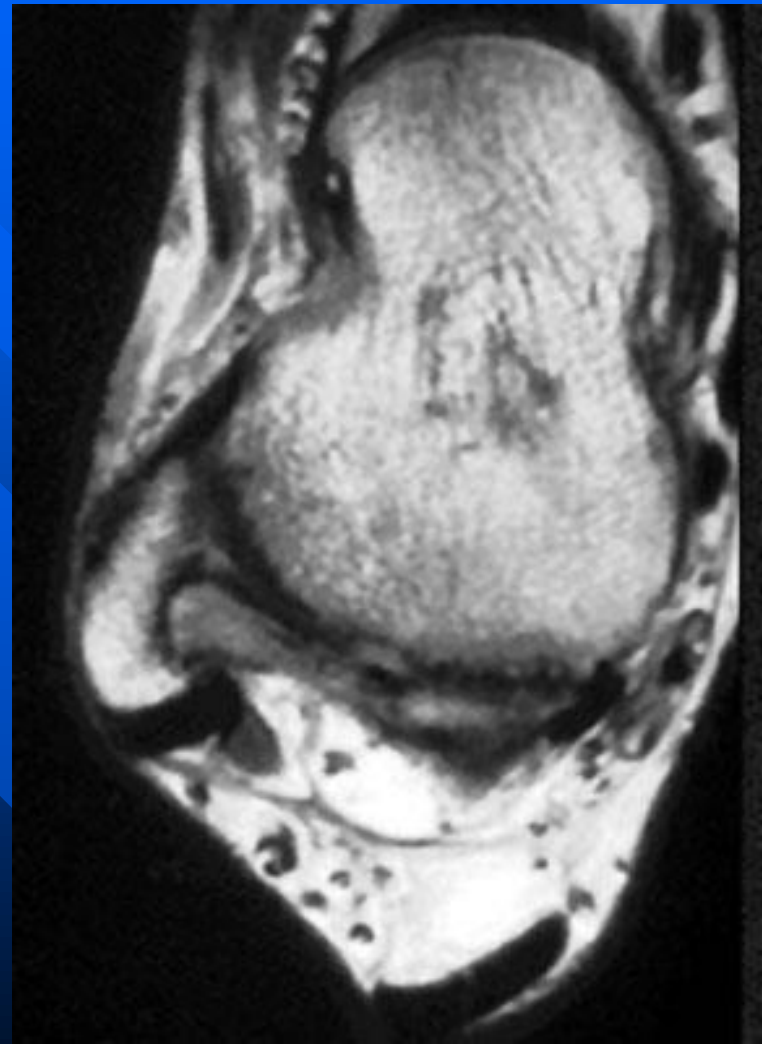

Lateral Ligaments

Anterior talofibular ligament



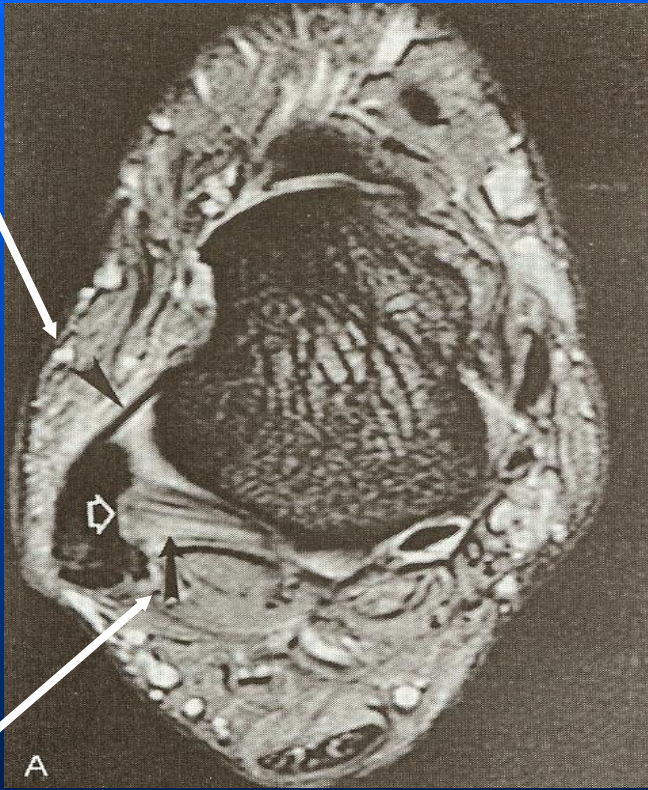

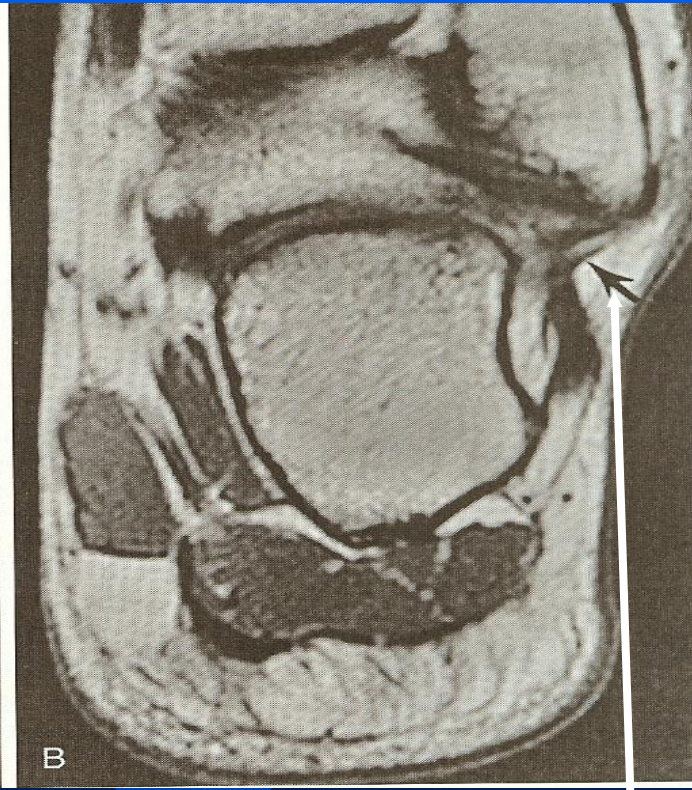

Striated Posterior talofibular ligament

Calcaneofibular ligament