Pes Anserinus Bursitis

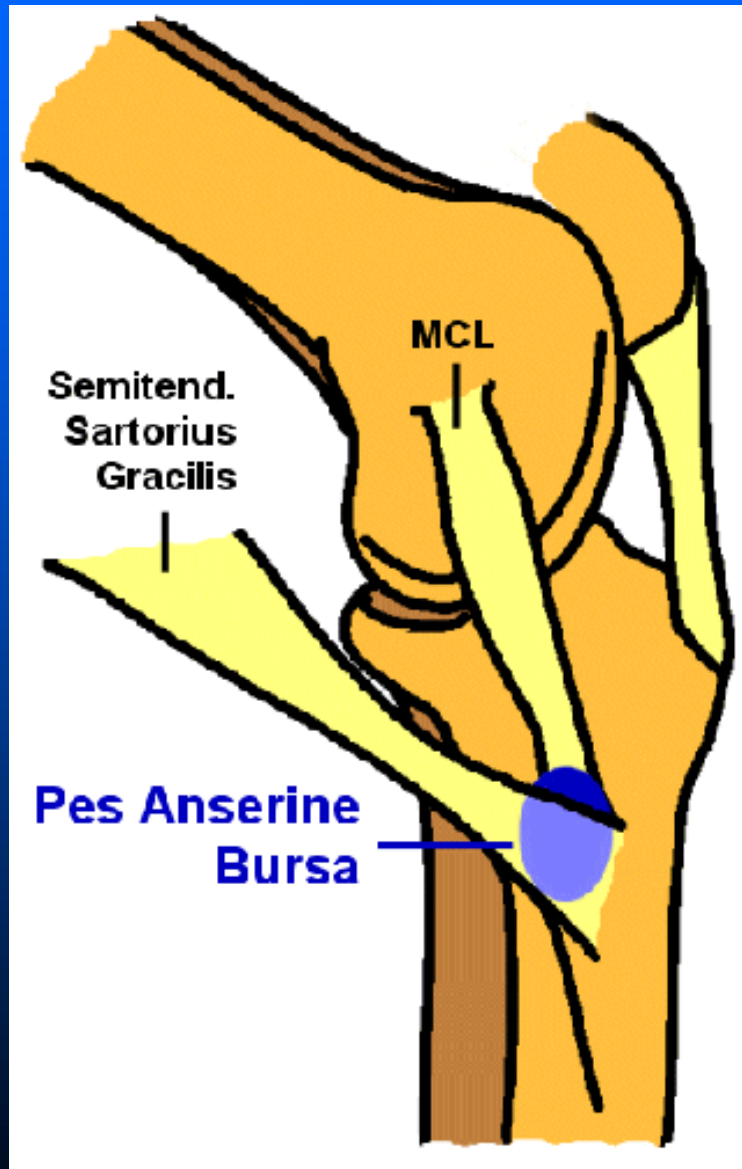

- Coinjoined tendon
 - Sartorius
 - Gracilis
 - Semitendinosus muscles

Say Grace before
Tinner



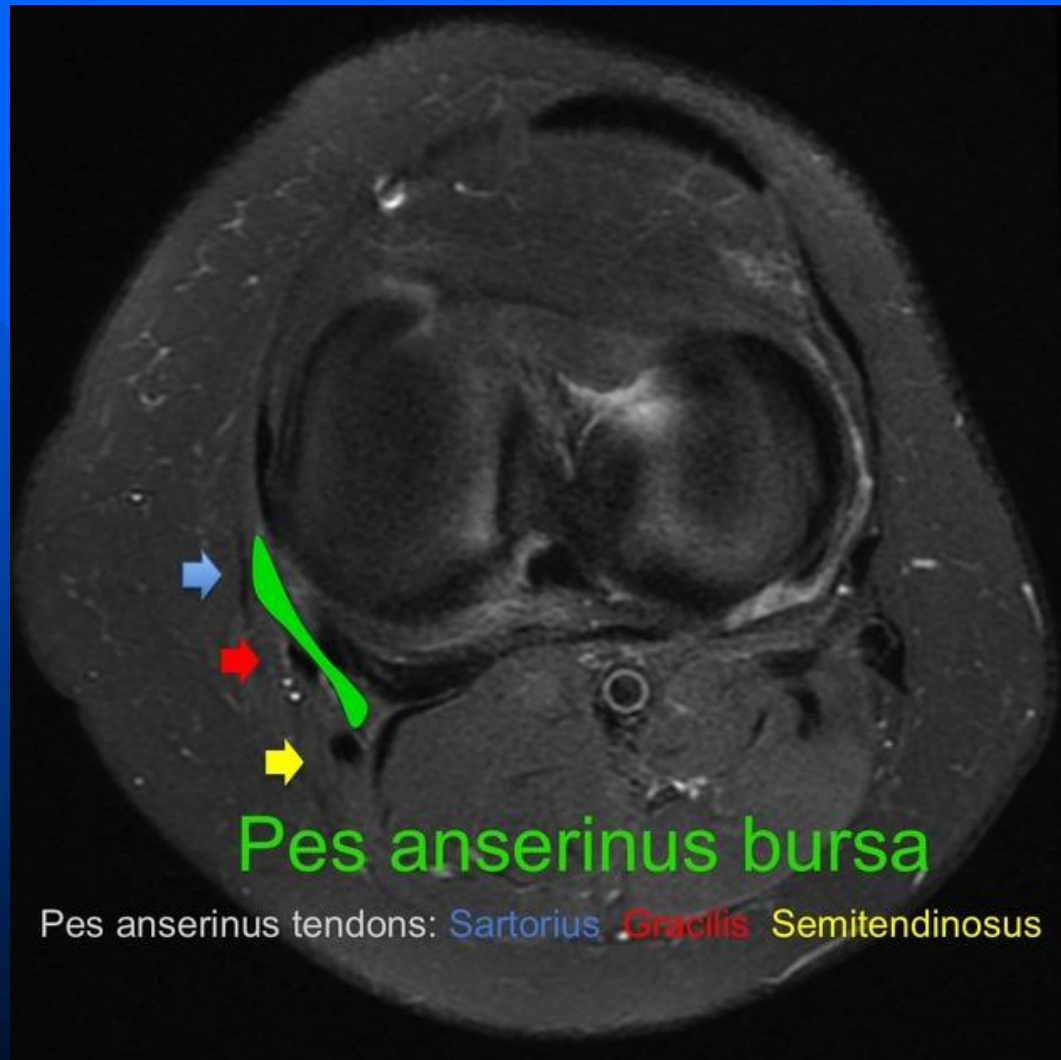

Pes Anserinus Bursitis



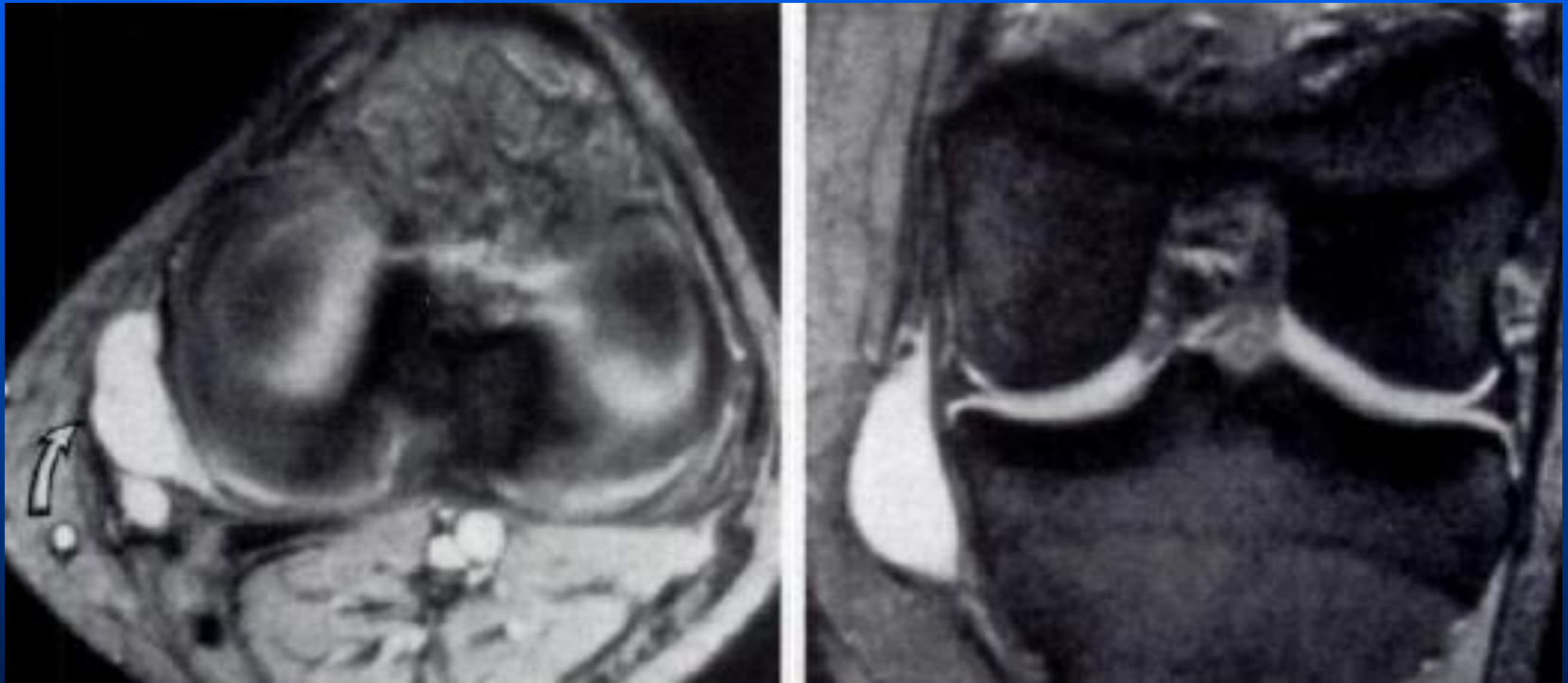

Pes Anserinus Bursitis



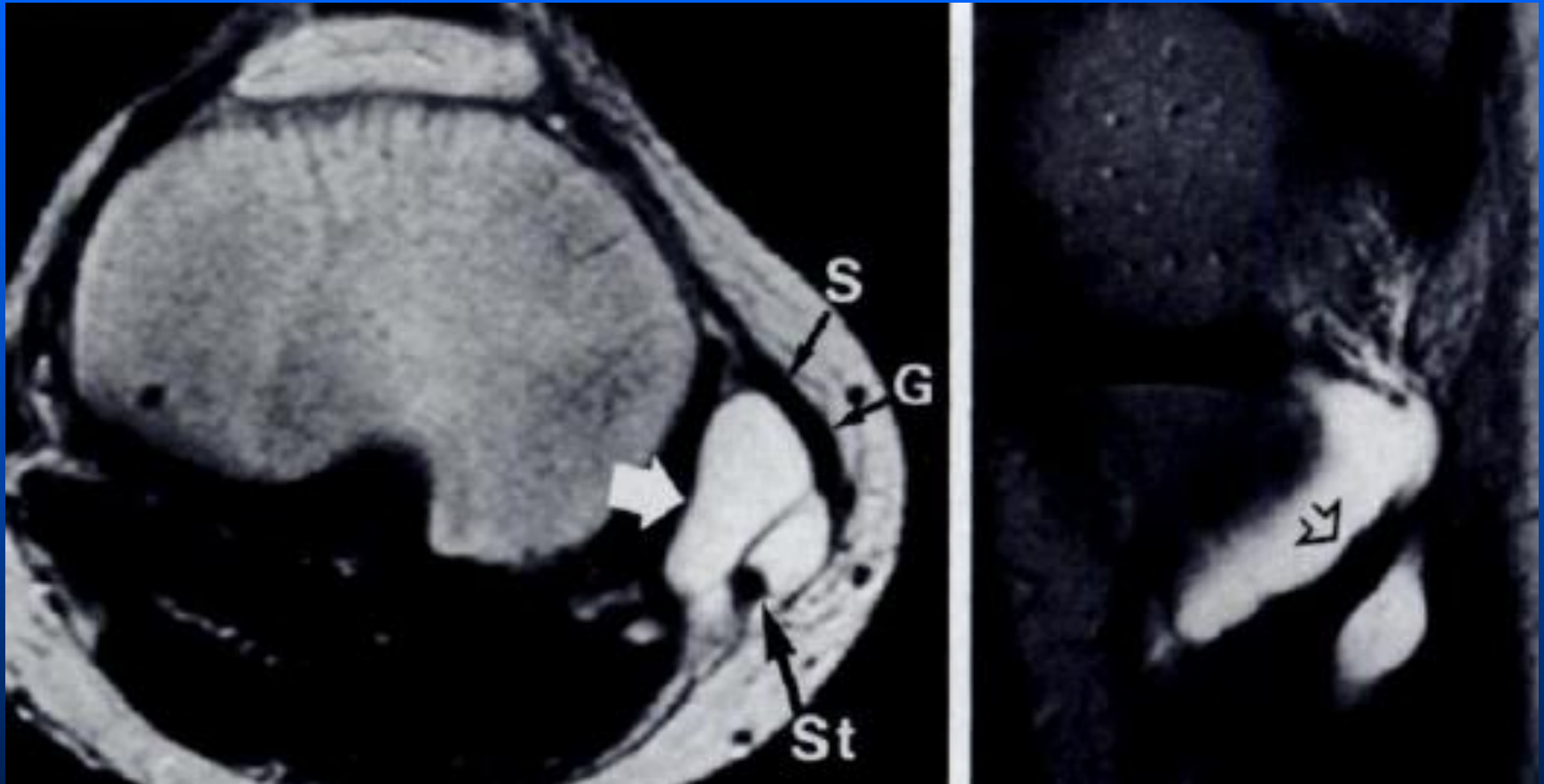

S= sartorius, G= gracilis, and ST = semitendinosus



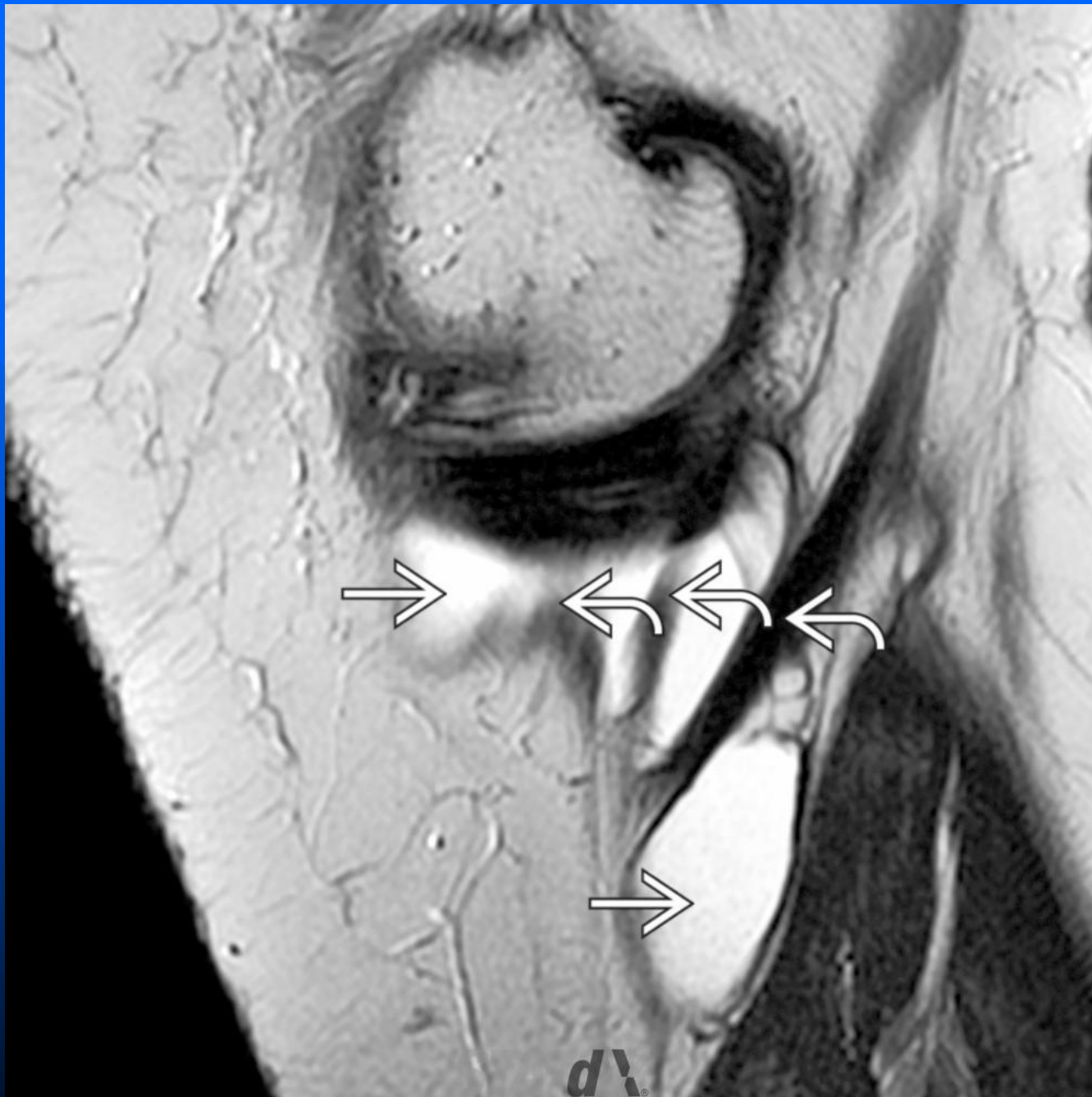

Sagittal T2WI MR shows a large lobular fluid collection (white solid arrow) deep to the tendons of the pes anserinus (white curved arrow).