Bucket Handle tear

Bucket handle tear
is a displaced
longitudinal tear.



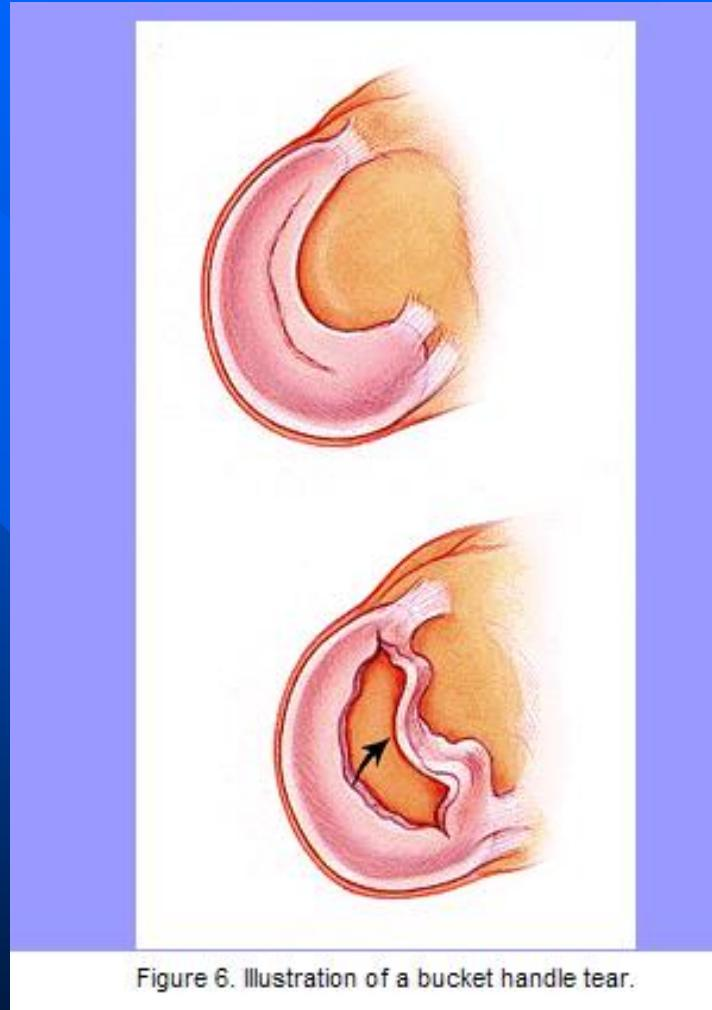

More common in medial menisci

Double delta sign is bucket handle tear





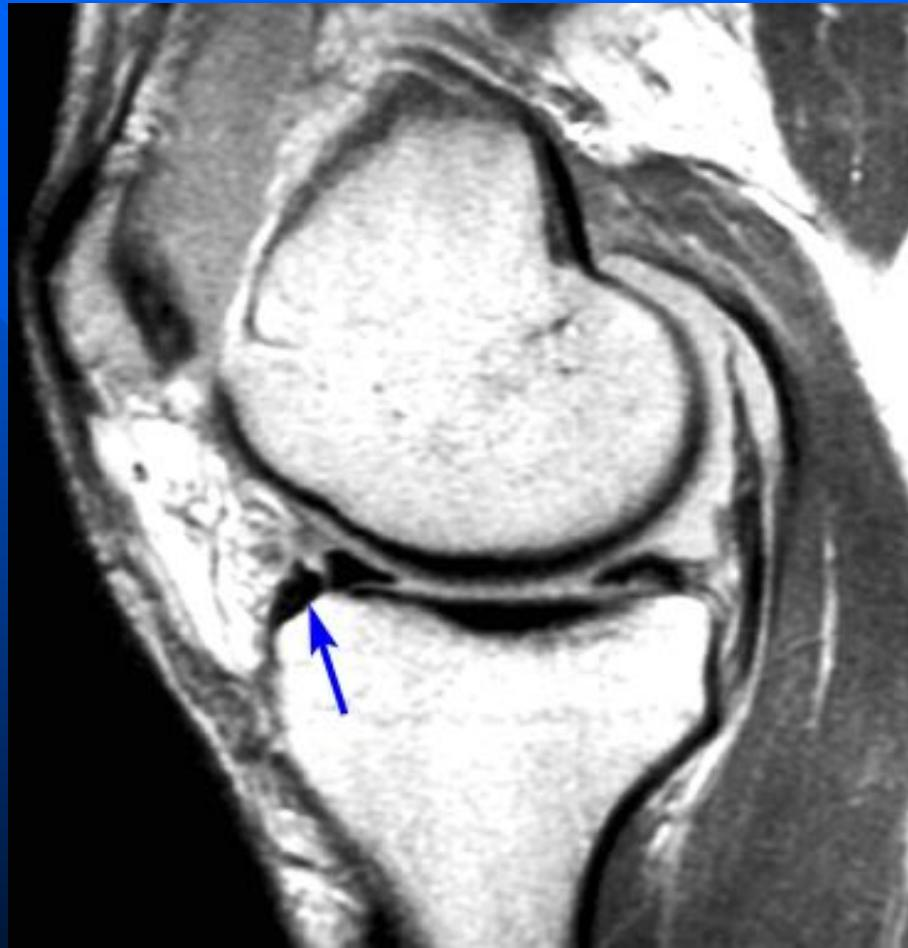

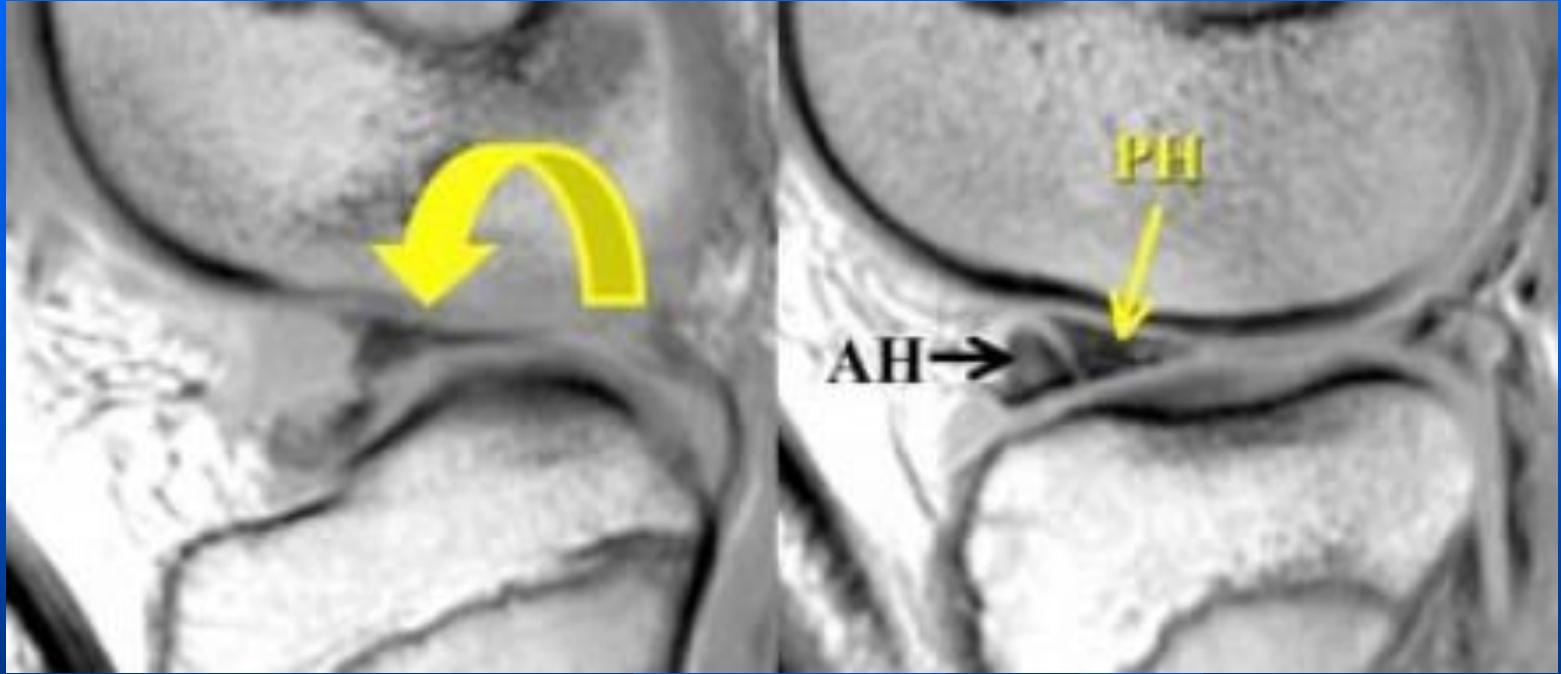

Flipped meniscus is a form of bucket handle tear.
There is a capsular detachment or peripheral tear of the meniscus,
usually the posterior horn.
The posterior horn flips over onto the anterior horn.

Flipped Menisci Bowing MCL

