Pelvic Anatomy

Sagittal



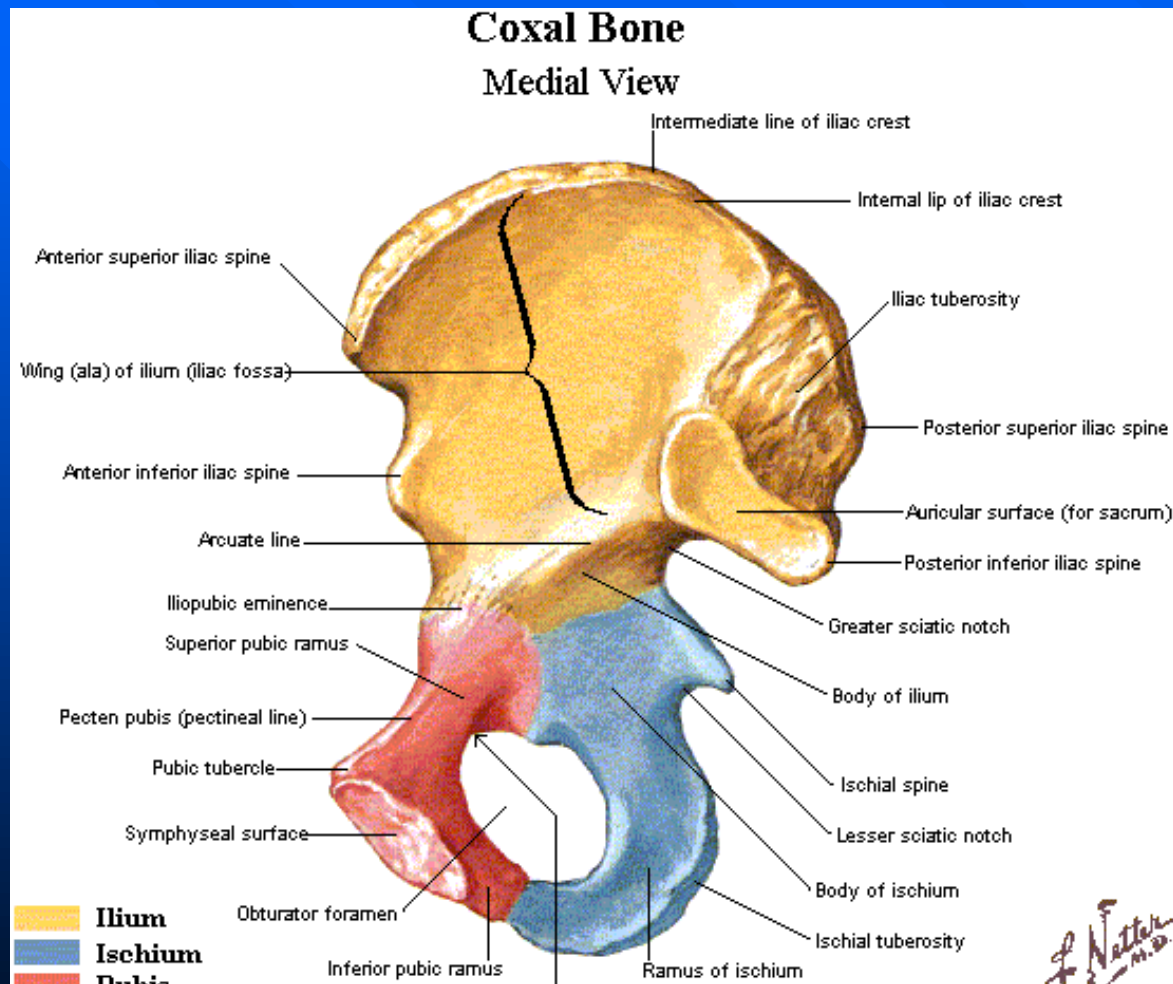

Pelvic Anatomy



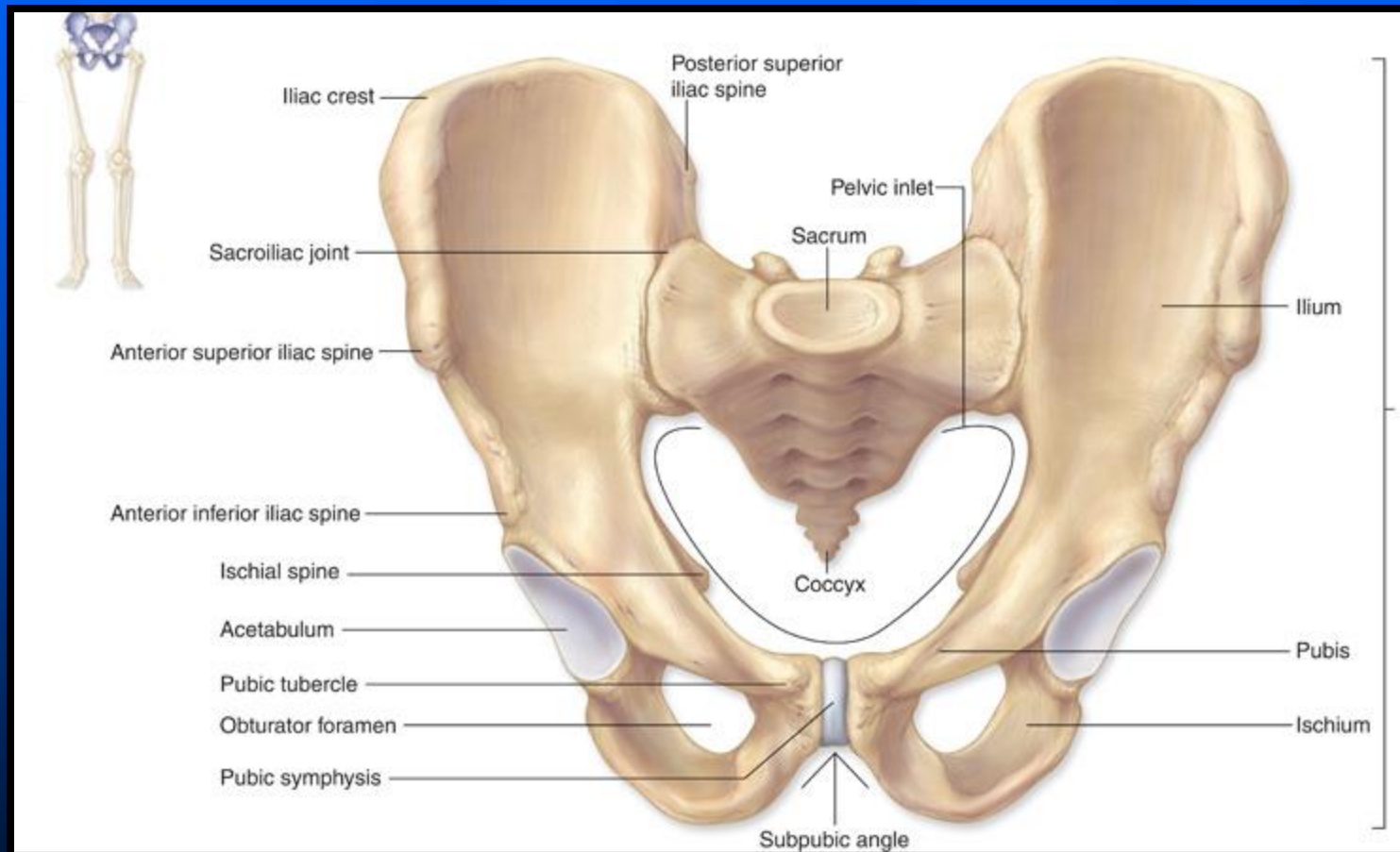

Pelvic Anatomy

Sagittal

Pelvis and Ligaments, Vertical Cross Section, Female



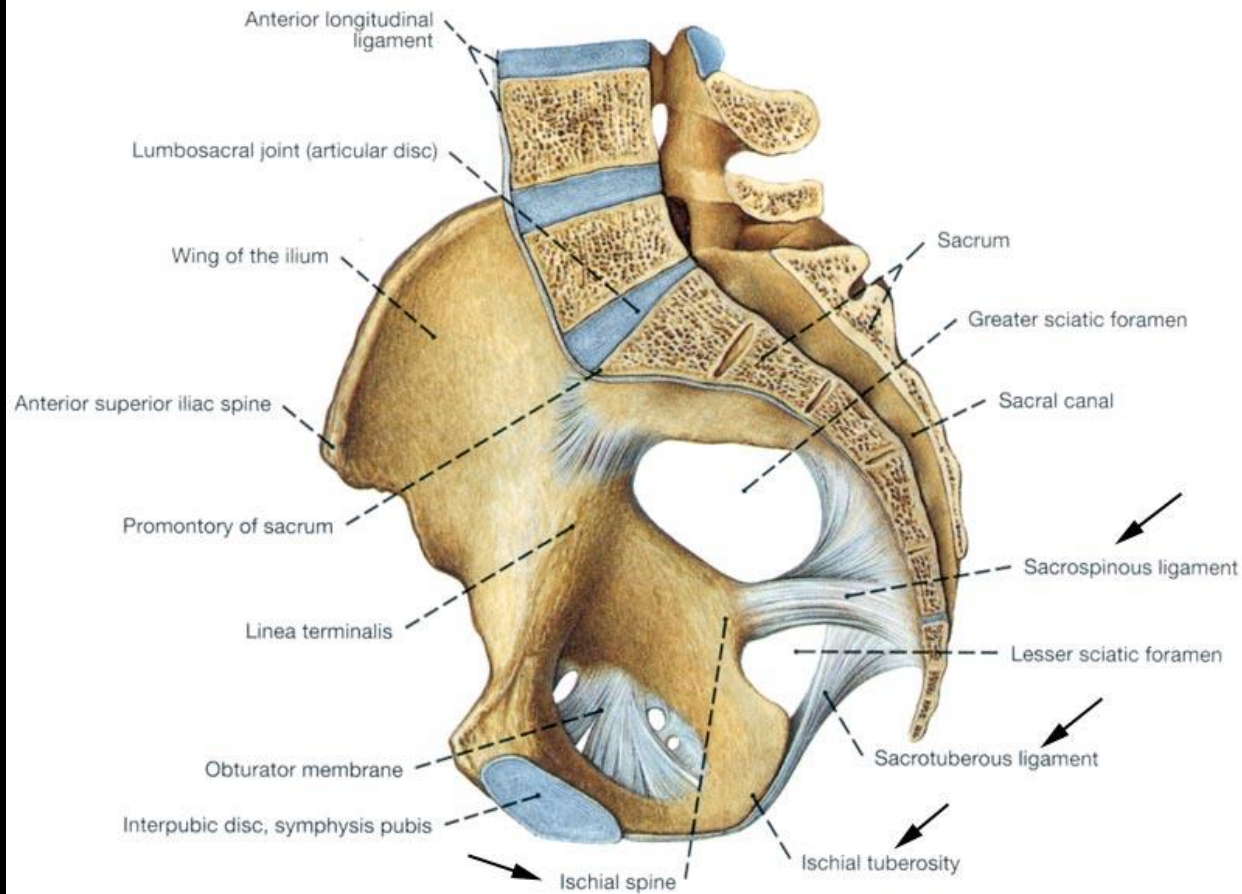

Axial Anatomy



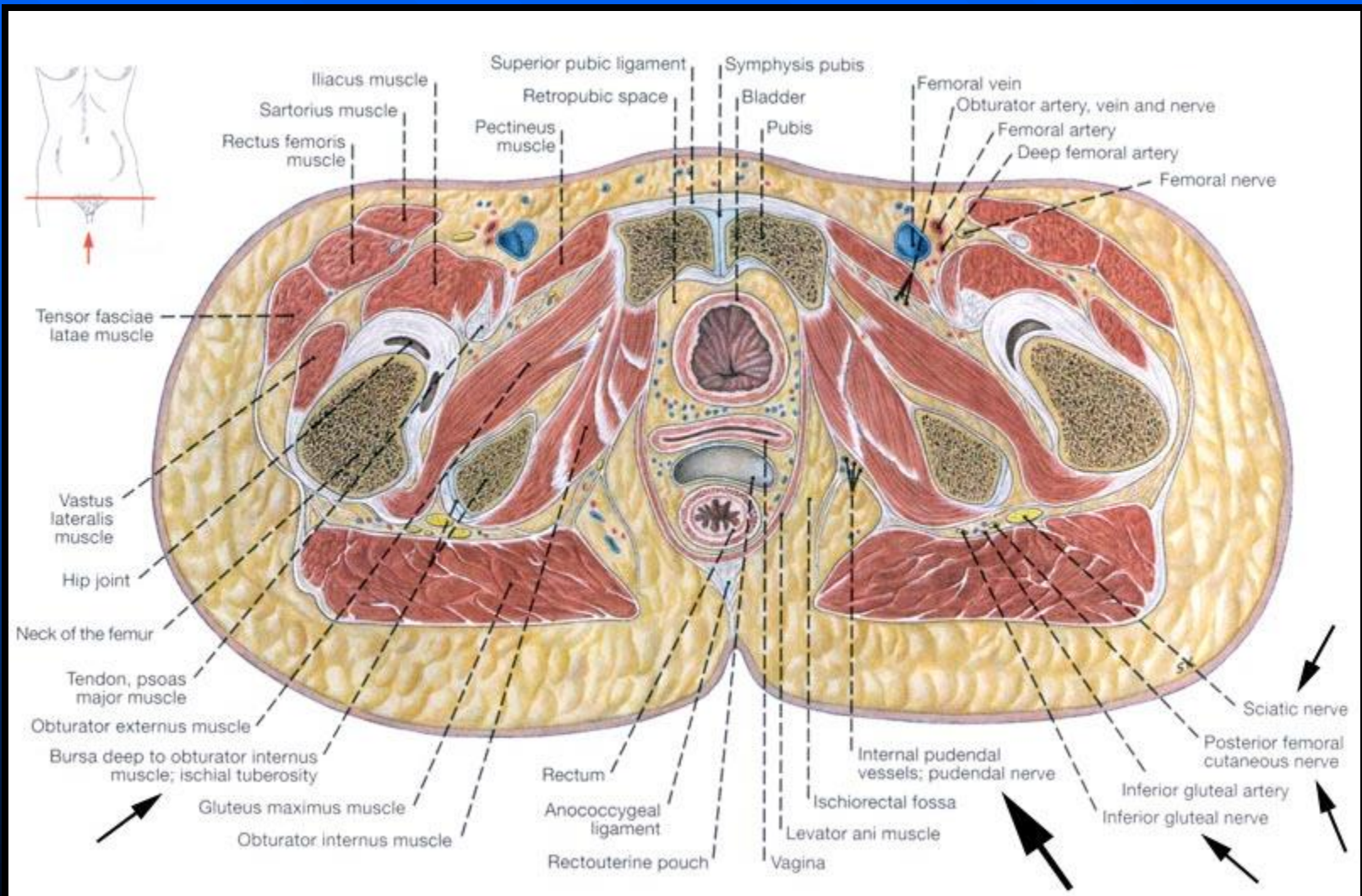

Axial Anatomy



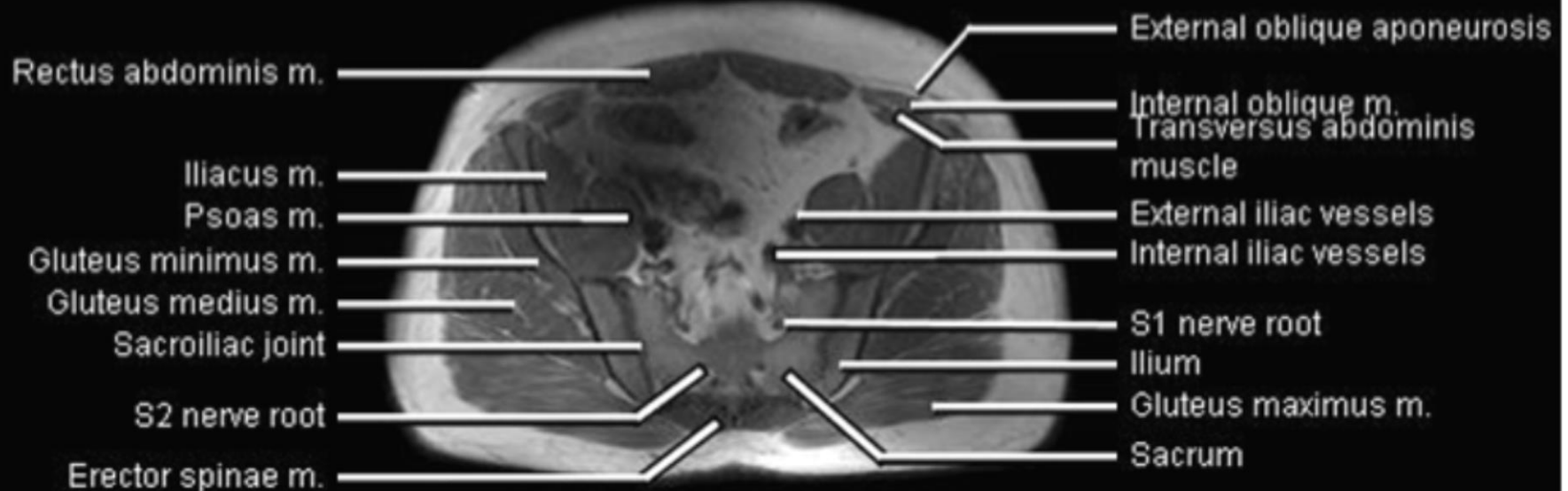

Axial Anatomy



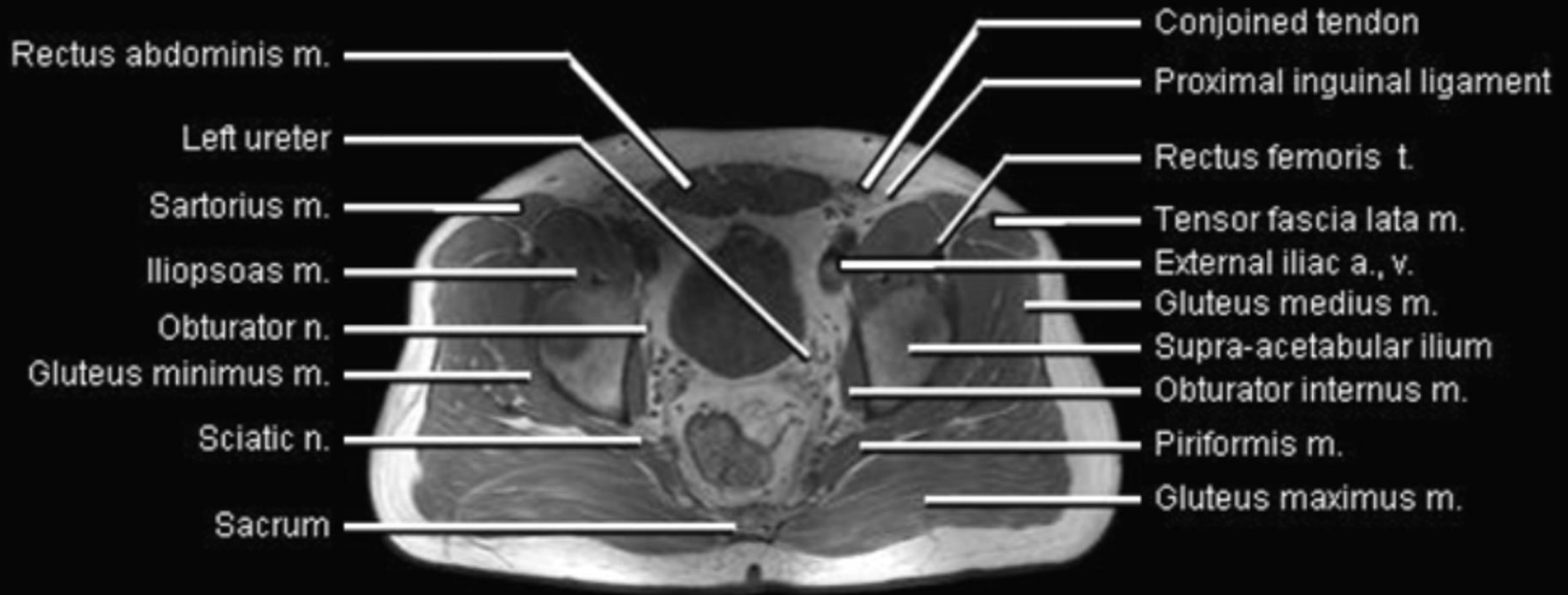

Axial Anatomy



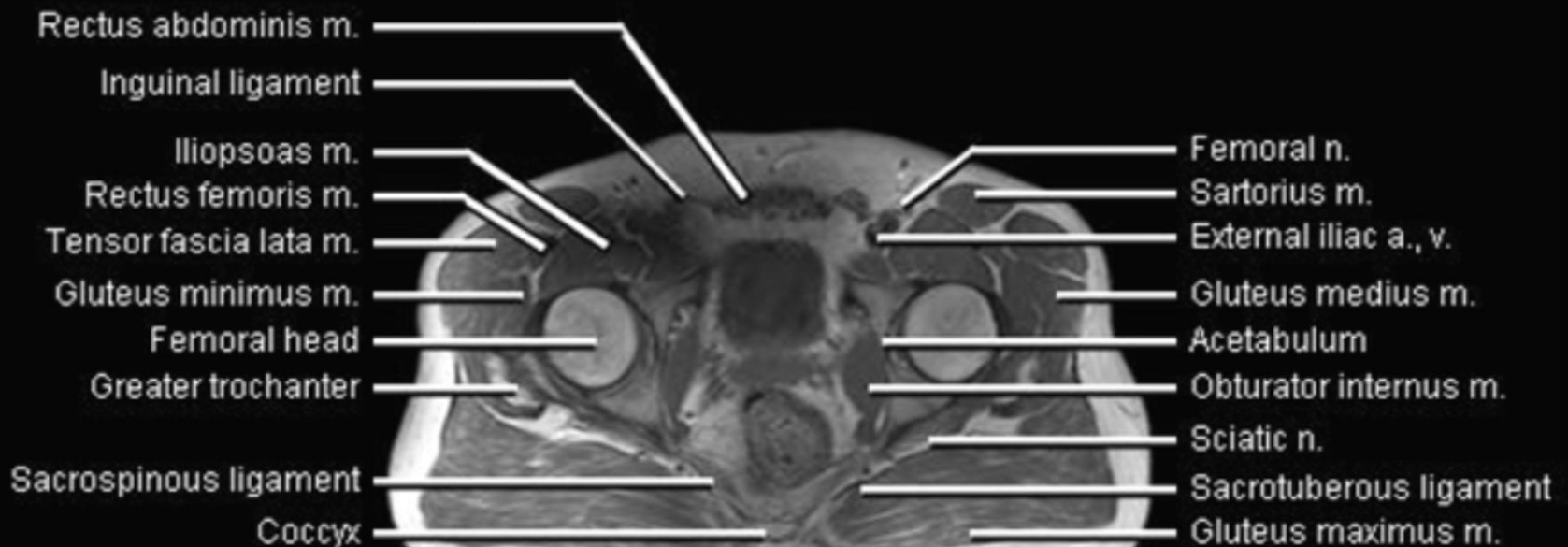

Axial Anatomy



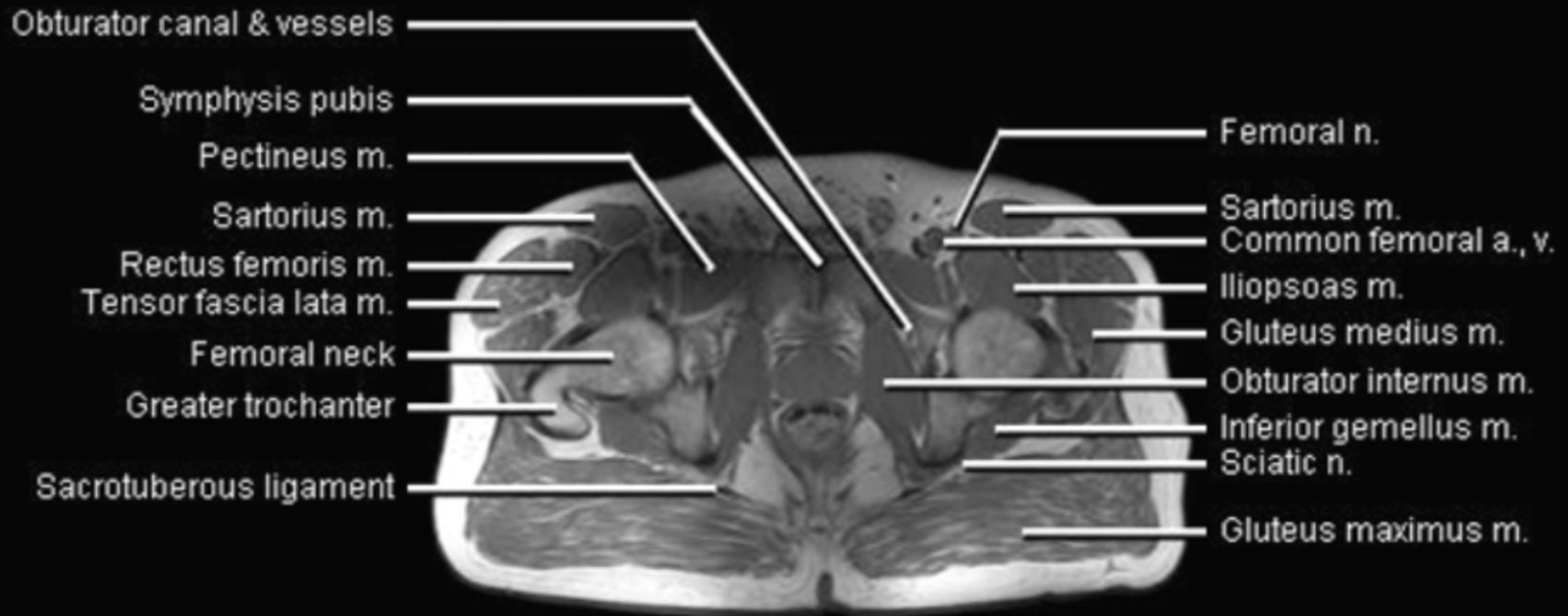

Insertion Sites

