Femoral Acetabular Impingement

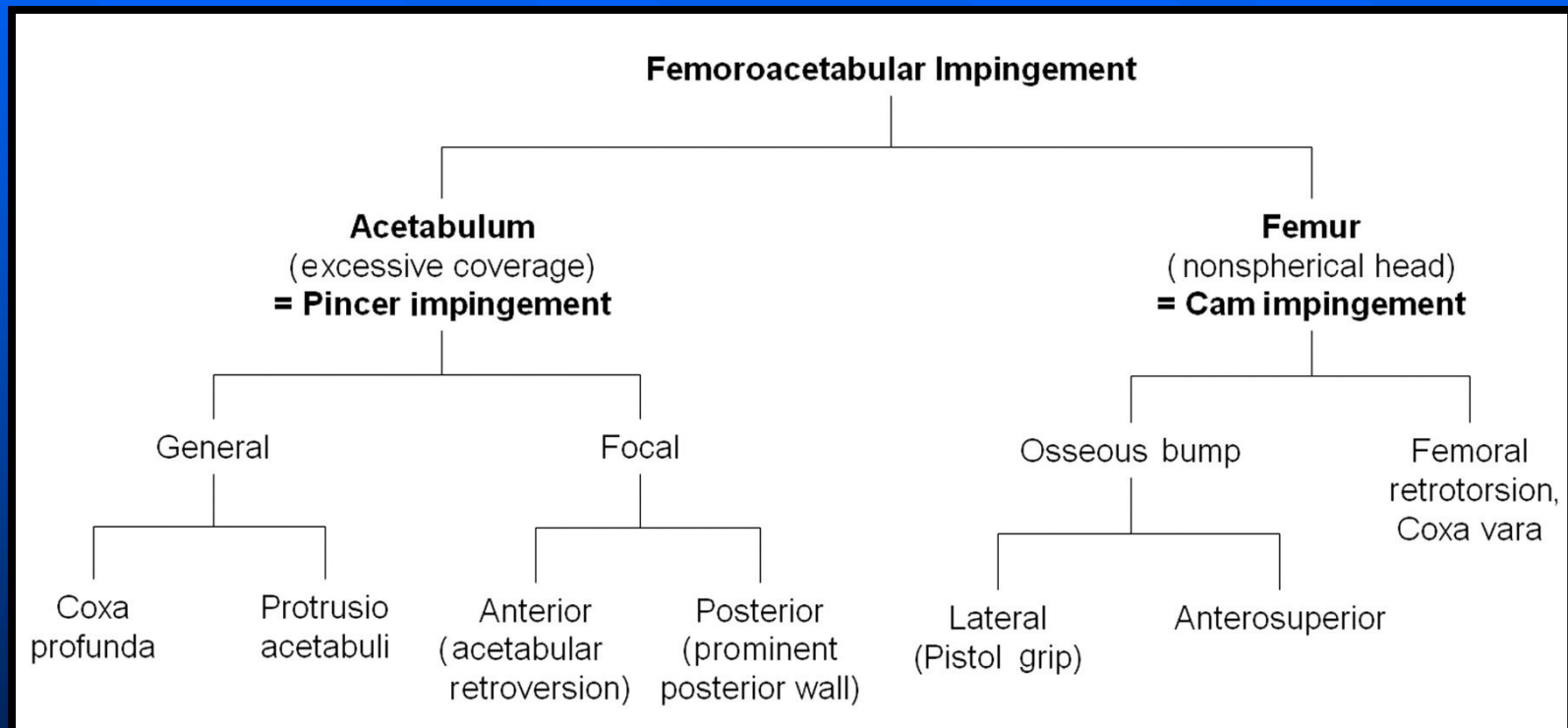

Femoral Acetabular Impingement

Normal

Pincer Impingement

Cam Impingement



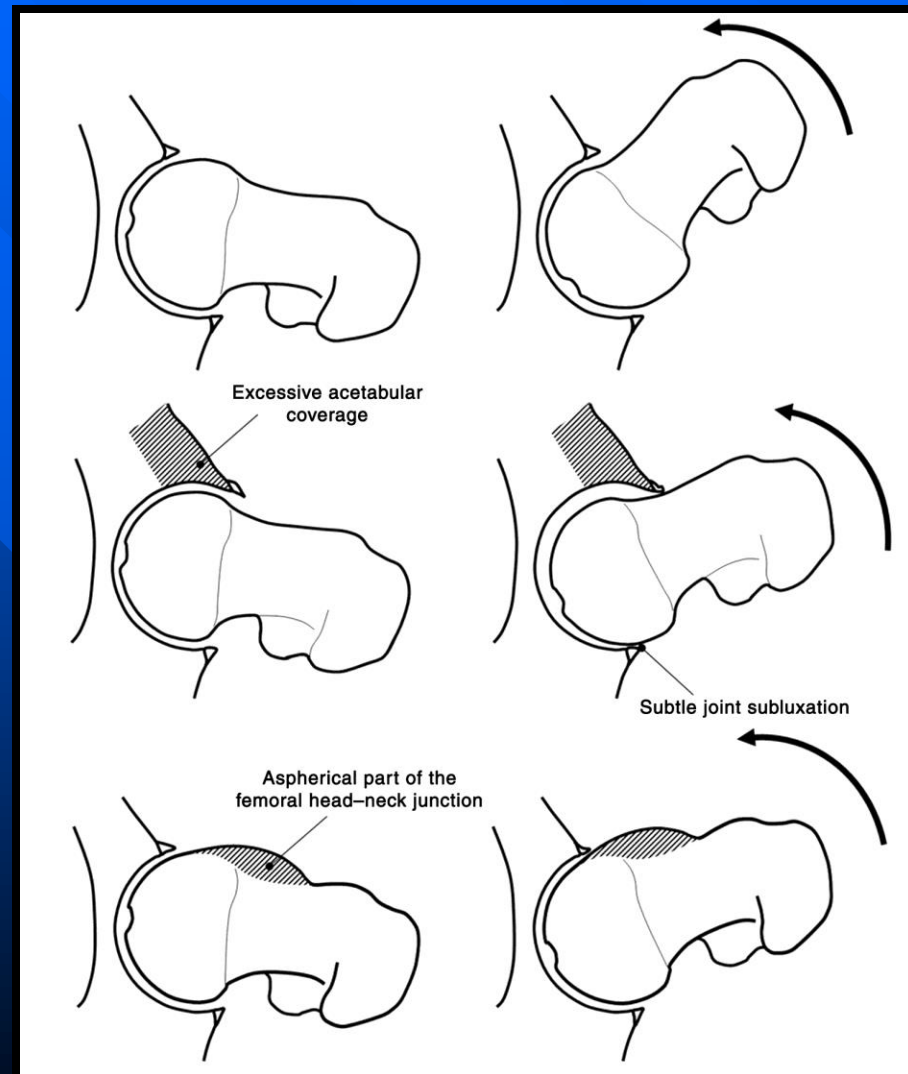

Femoral Acetabular Impingement



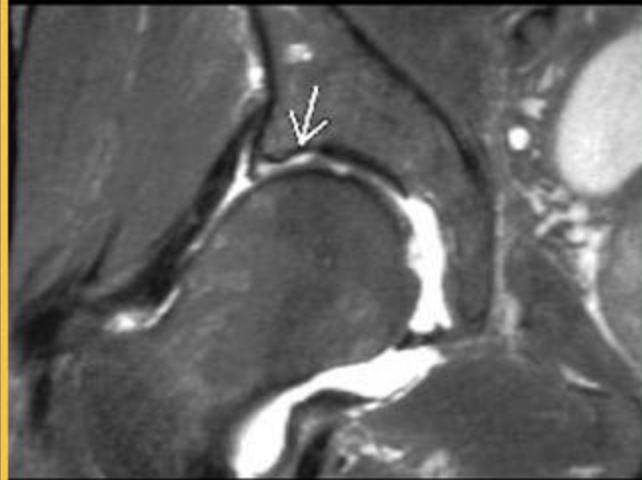

Coronal FS PD FSE MR shows femoroacetabular impingement with articular cartilage erosion (arrow) of the lateral margin of the acetabular roof. The acetabular labrum is torn.