Sciatic nerve

Sciatic Nerve injury Resulting in Foot Drop



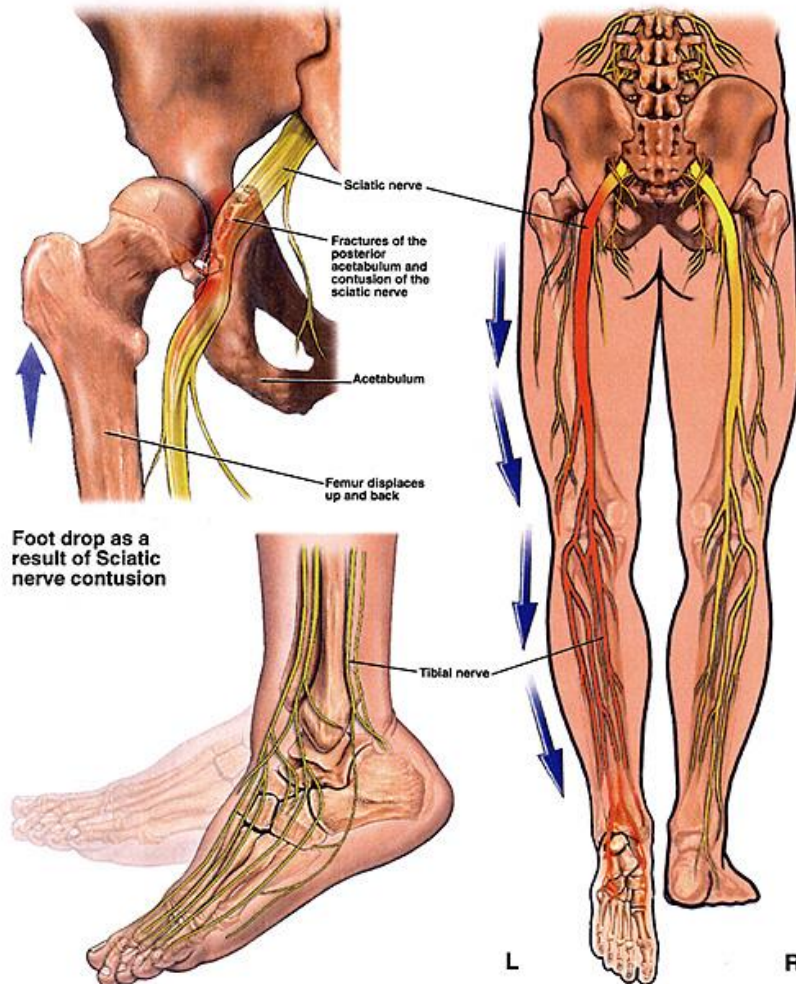

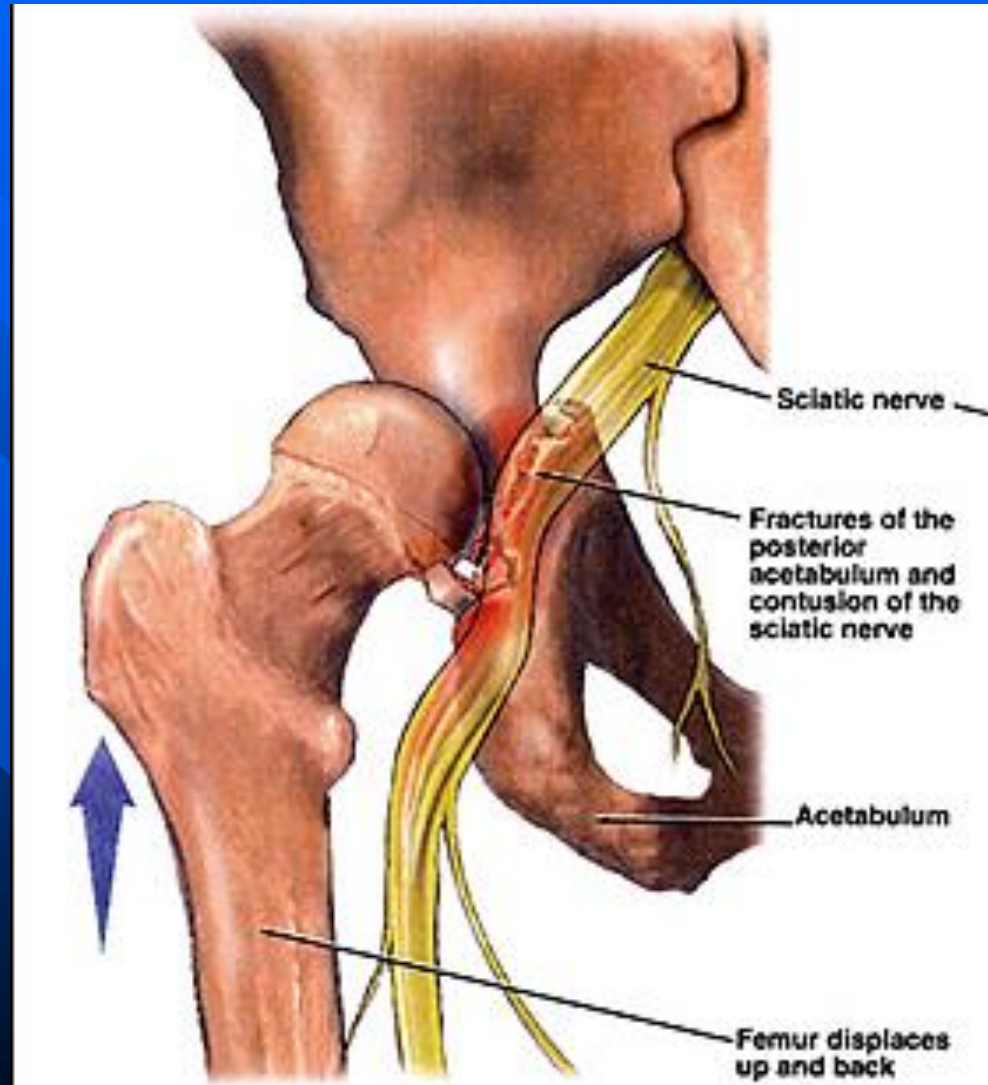

Sciatic nerve



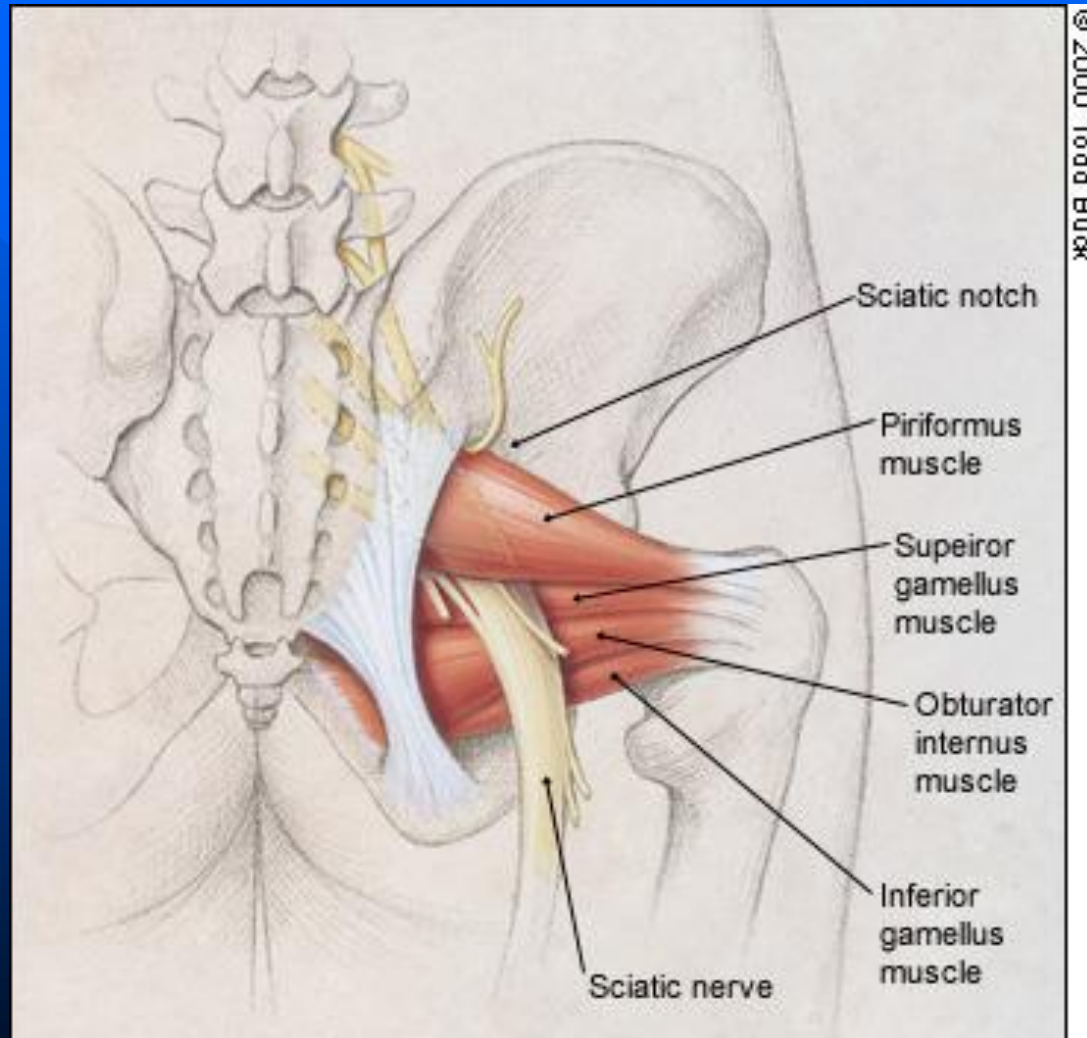

Normal Sciatic Nerve



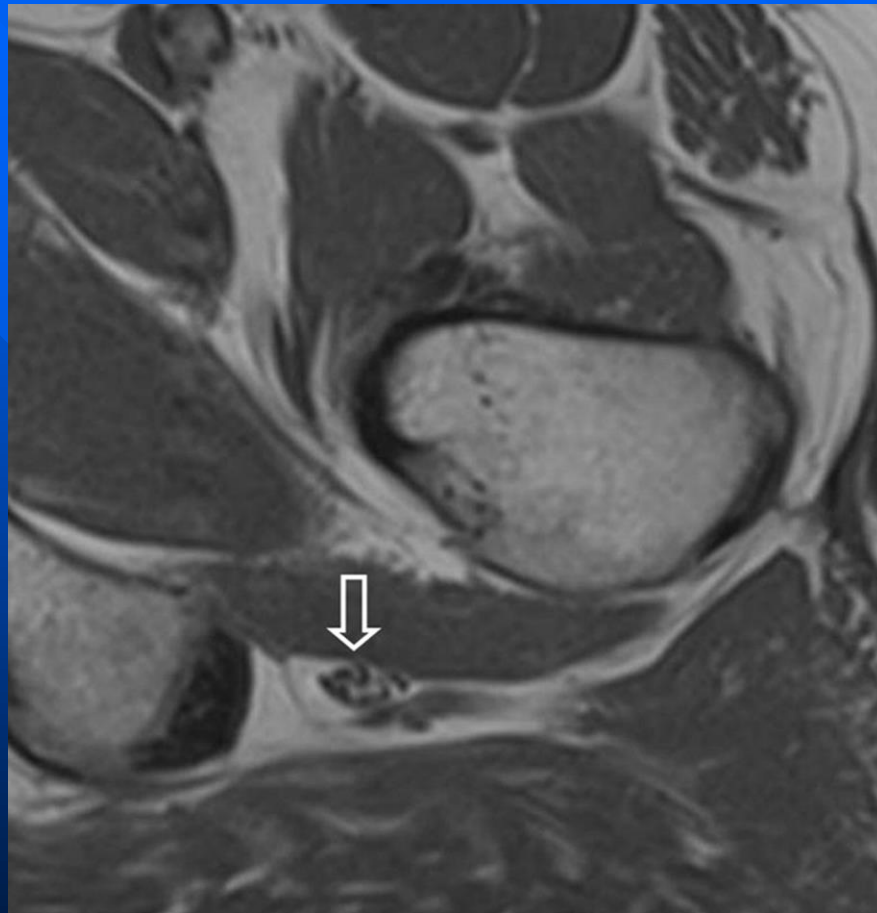

Schwannoma, right sciatic nerve



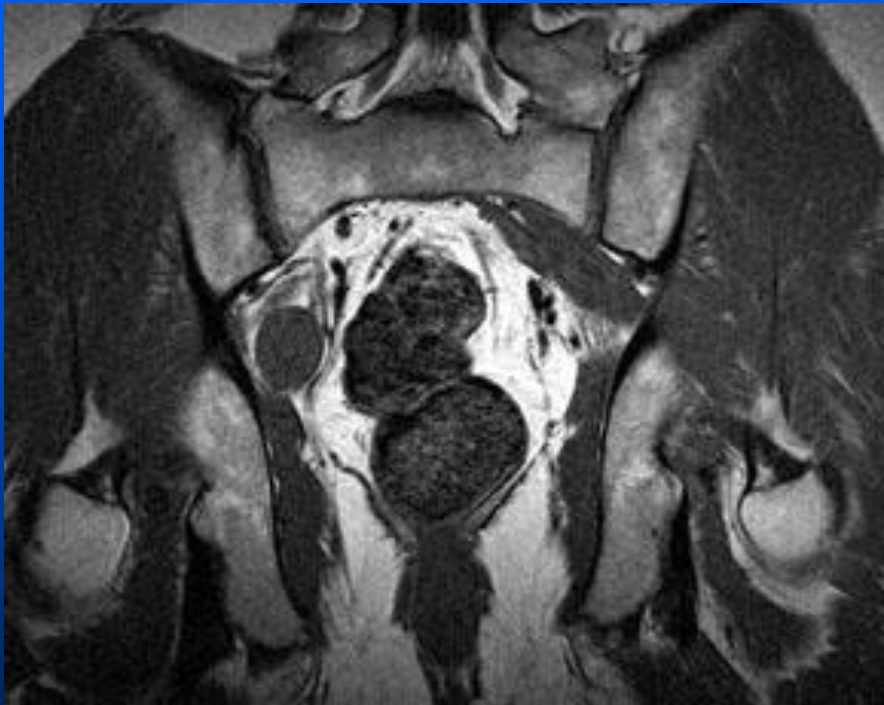

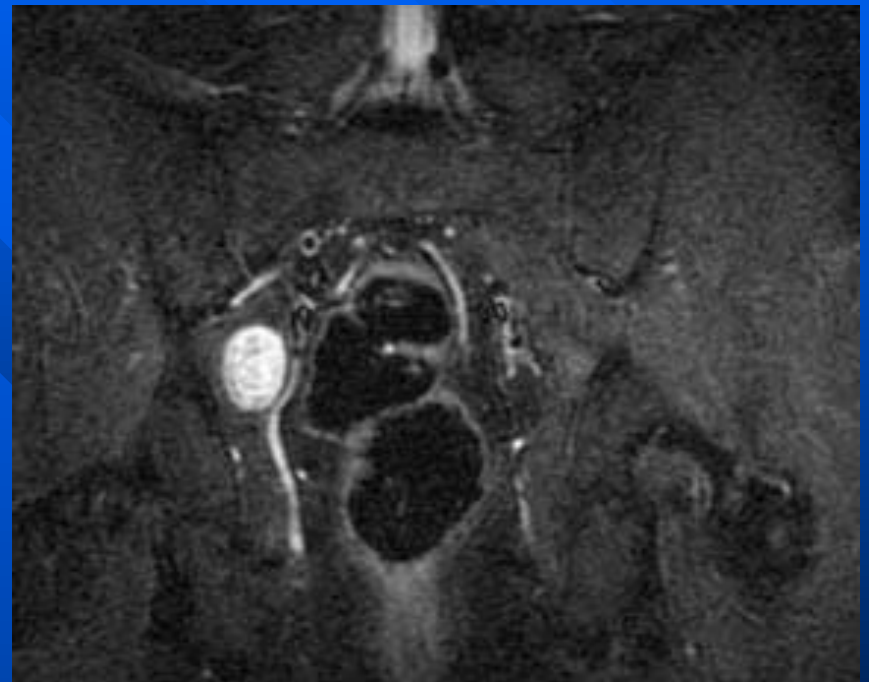

Piriformis muscle



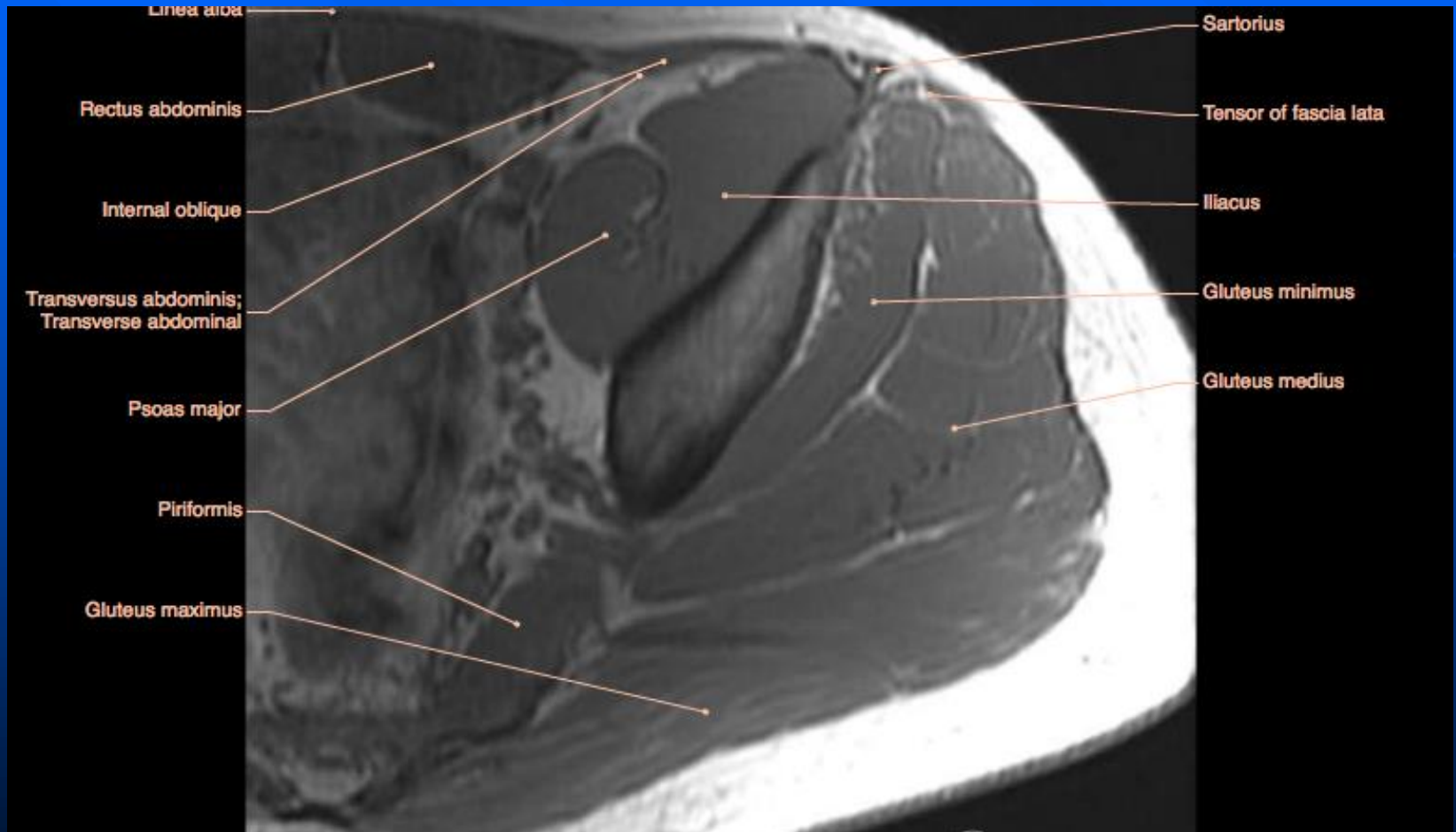

Piriformis muscle



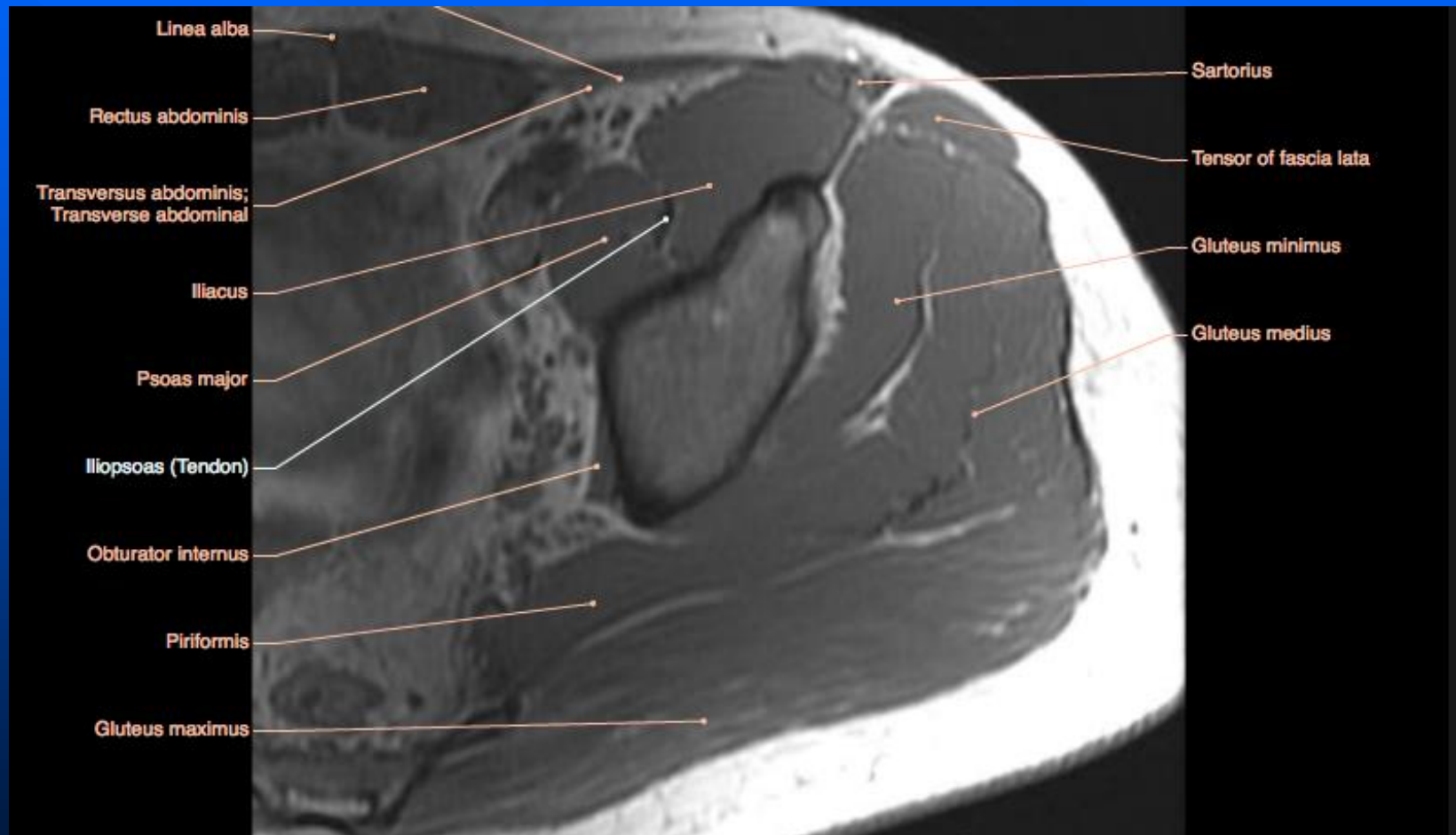

Enlarged Piriformis muscle

