Iliopsoas Bursitis

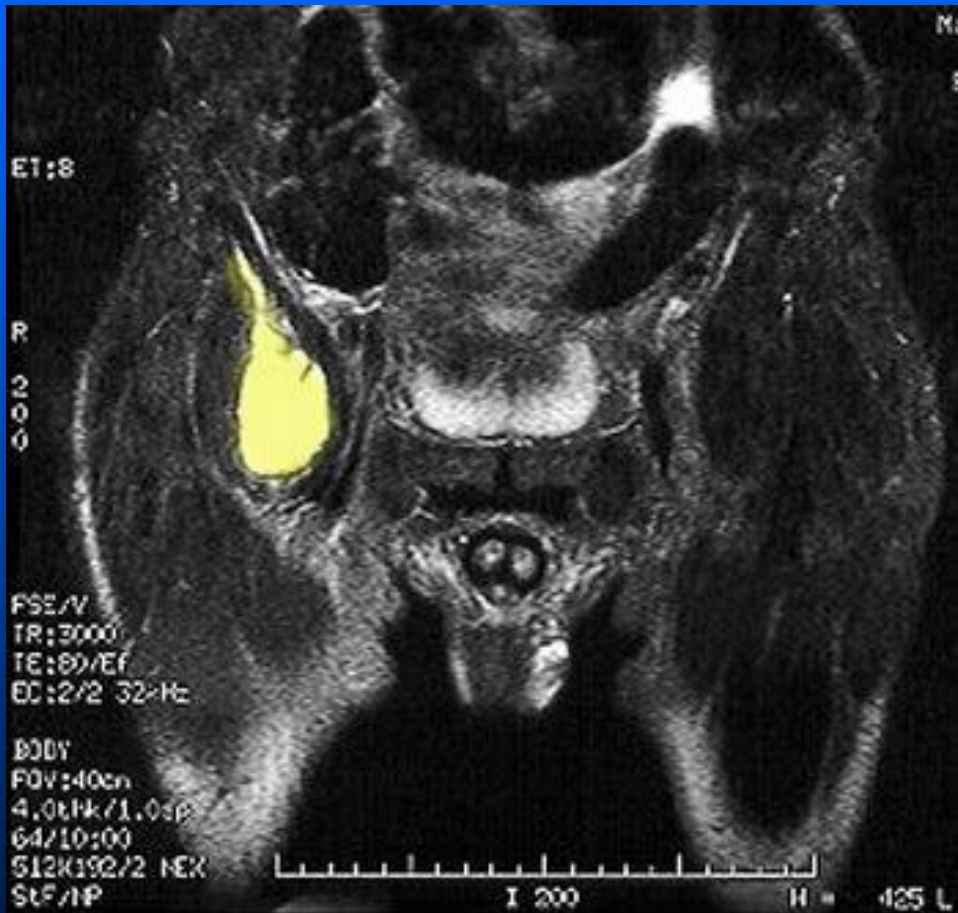

caused by various hip joint abnormalities such as joint degeneration, rheumatoid arthritis, PVNS, synovial osteochondromatosis, gout, joint infection, or avascular necrosis

Iliopsoas Bursitis



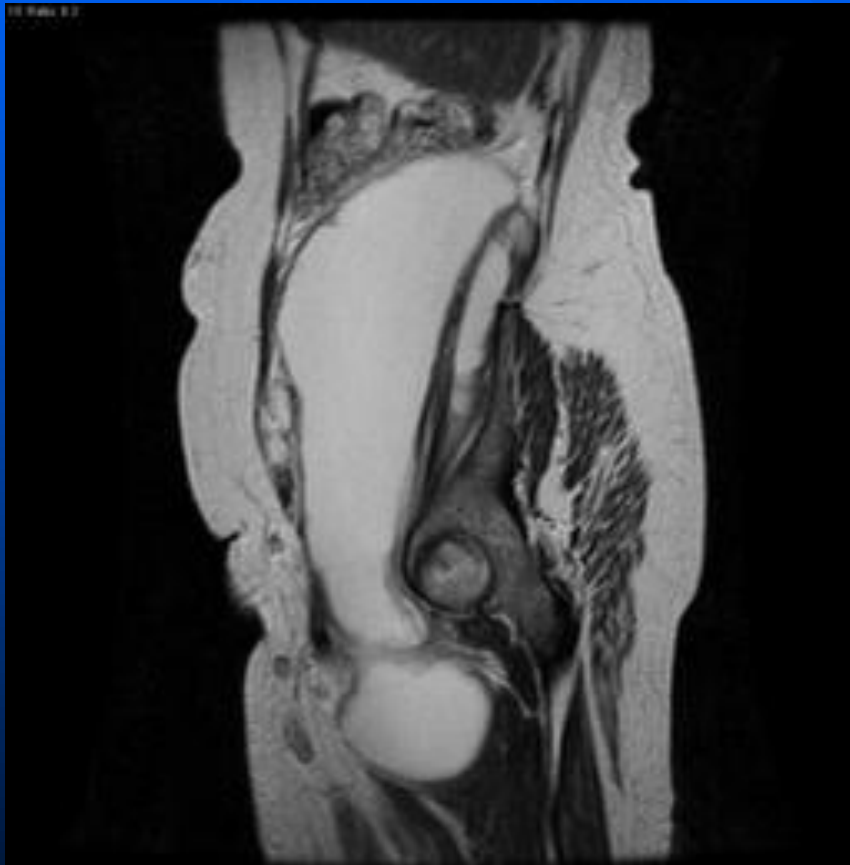

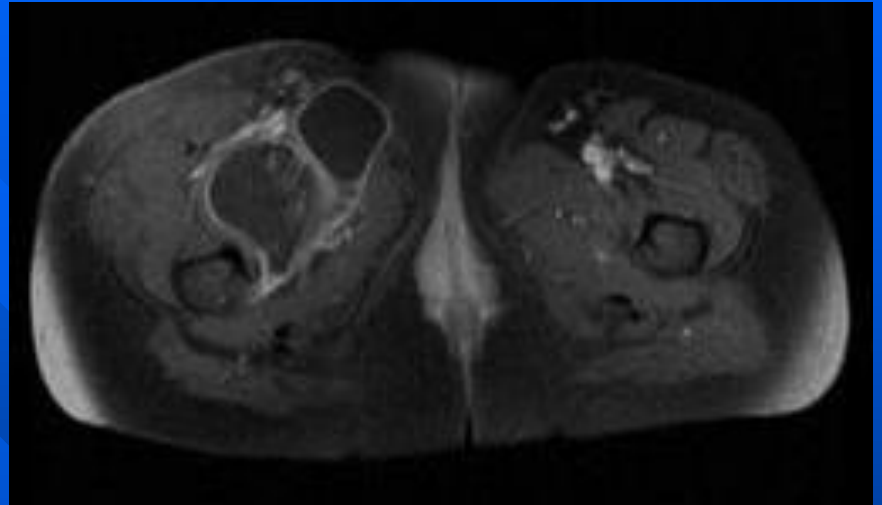

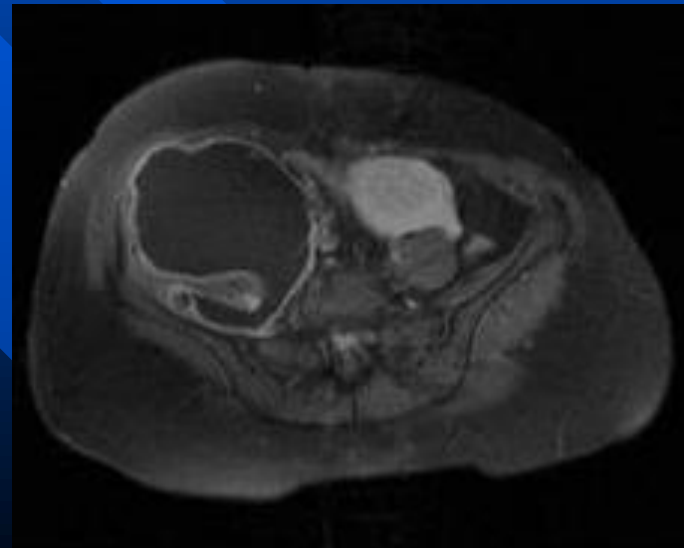

Iliopsoas bursal ganglion





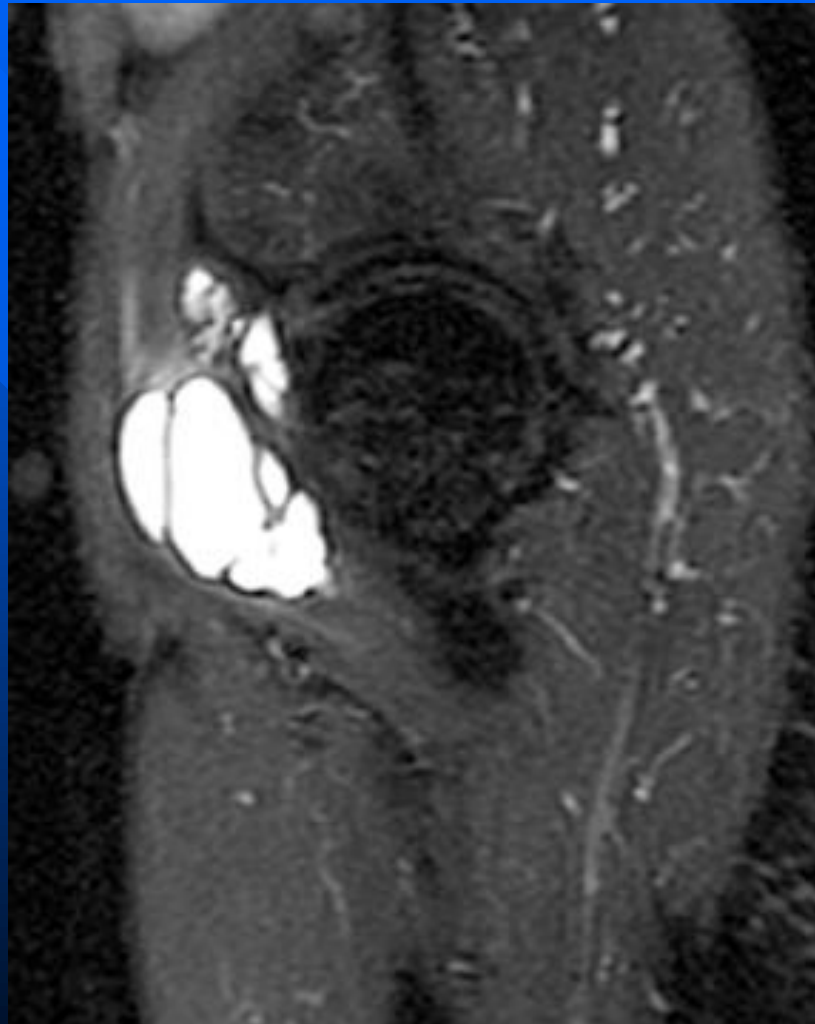

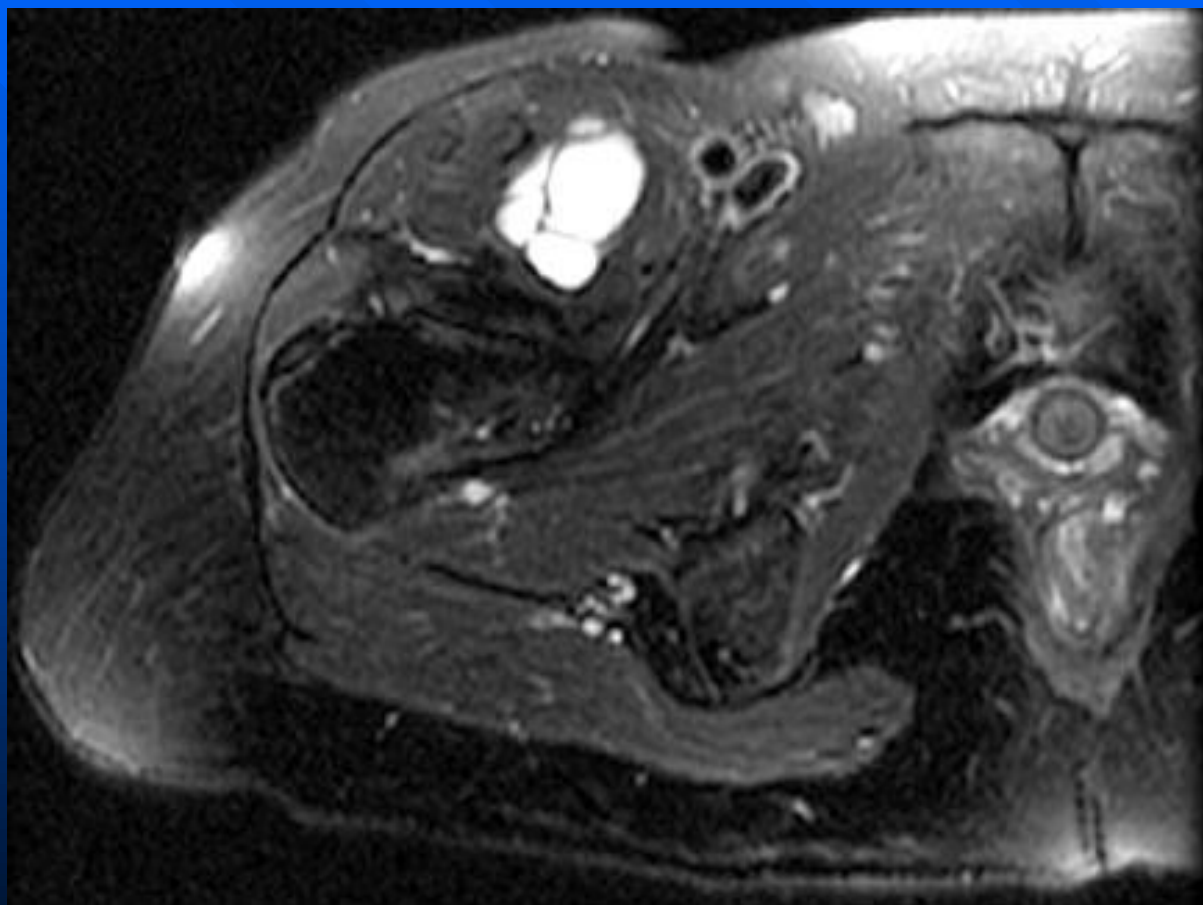

renal transplant and iliopsoas bursitis

