Hamstrings

- Semitendinosus
 - Semimembranosus
 - Biceps femoris
-
- Inserts on the ischial tuberosity



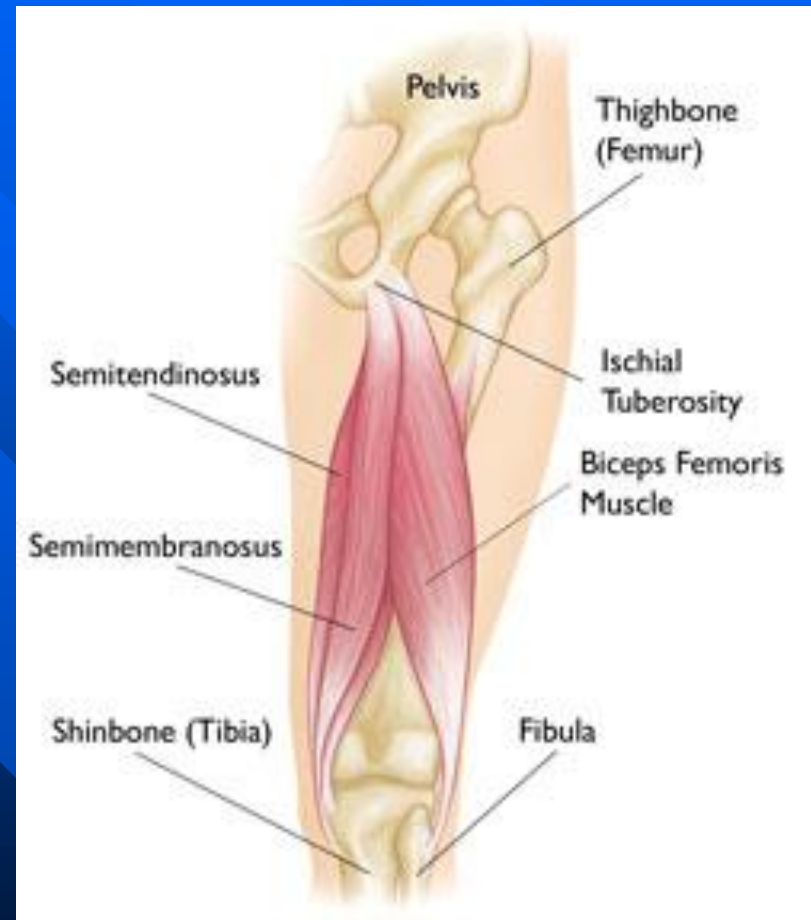

Hamstrings

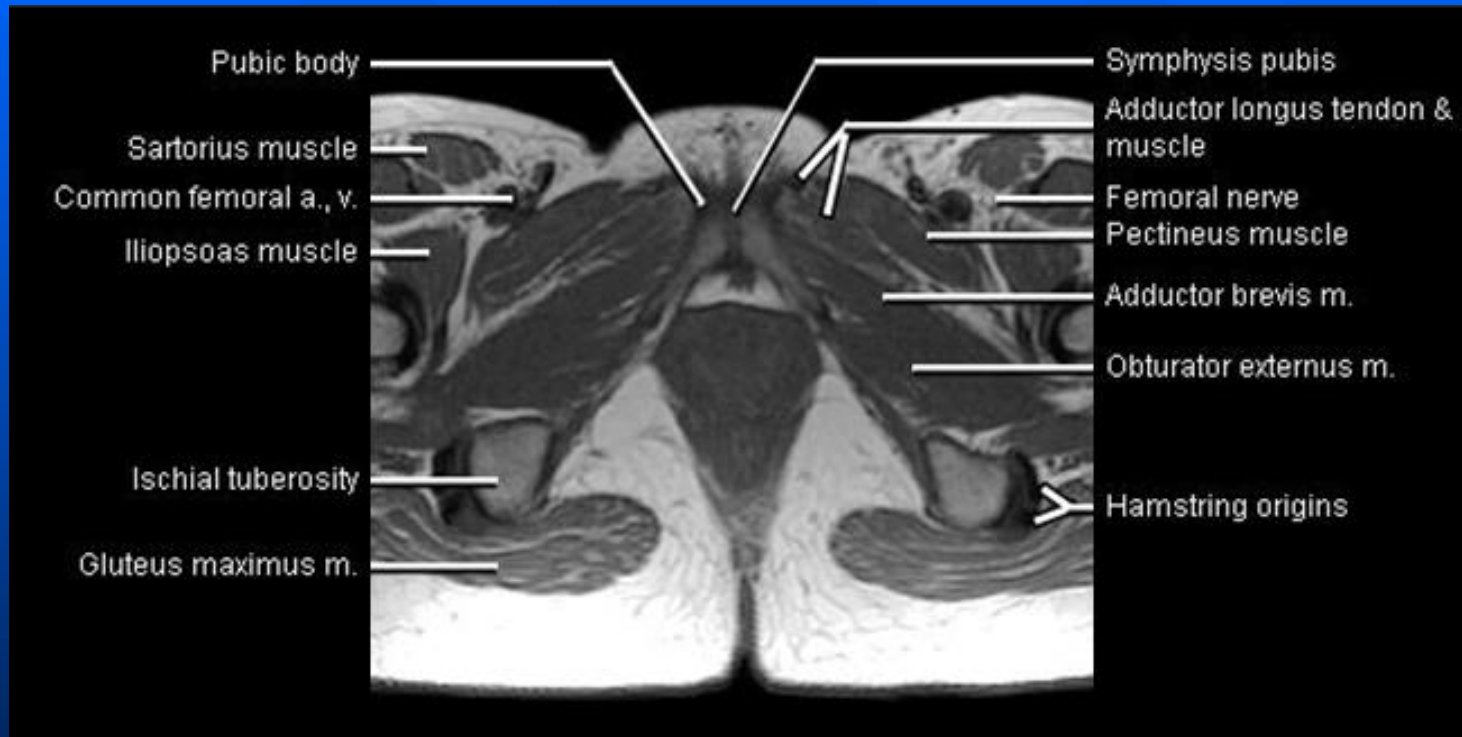

Hamstrings



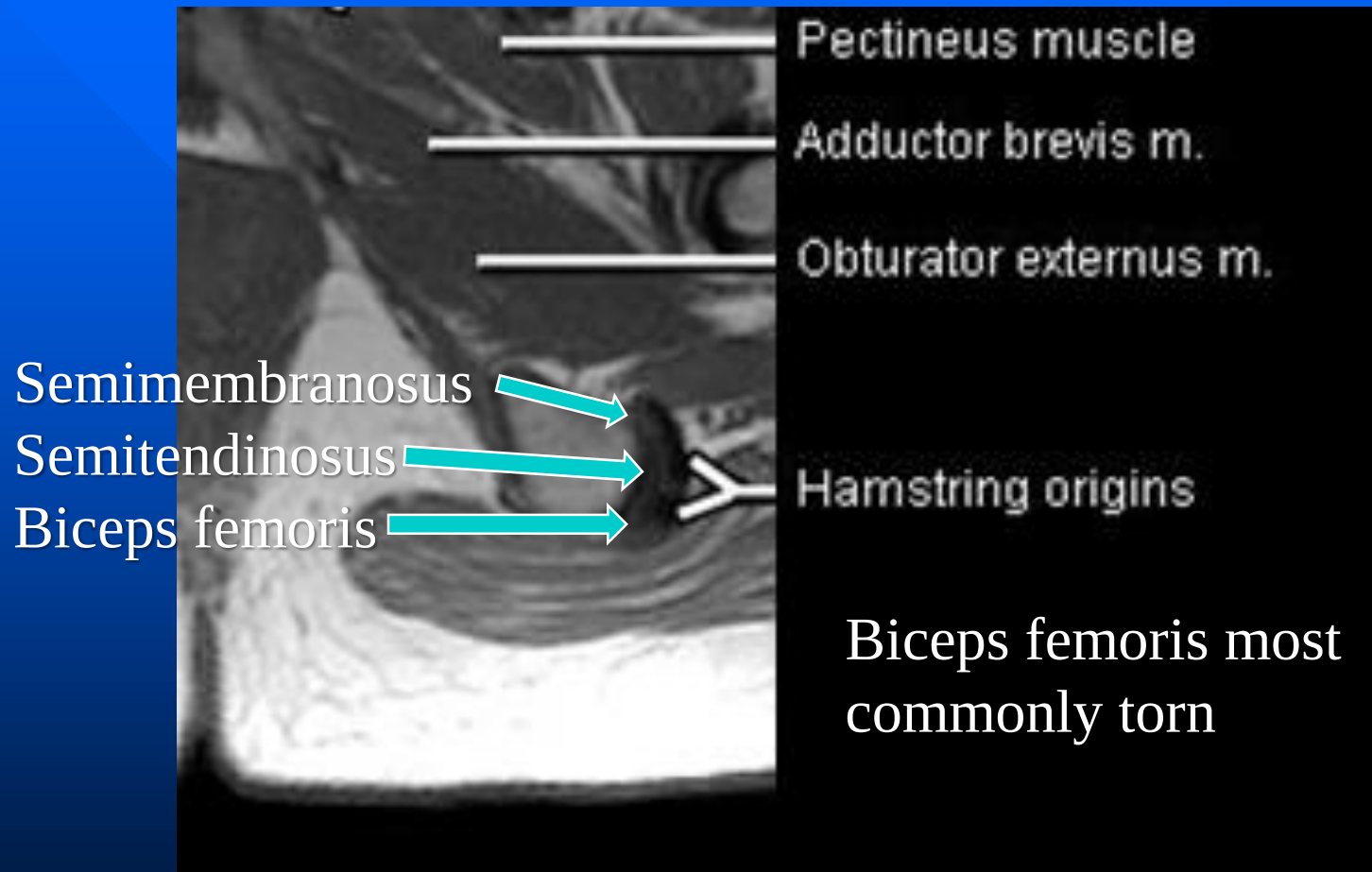

Hamstring avulsion

- Young athlete or elderly patient



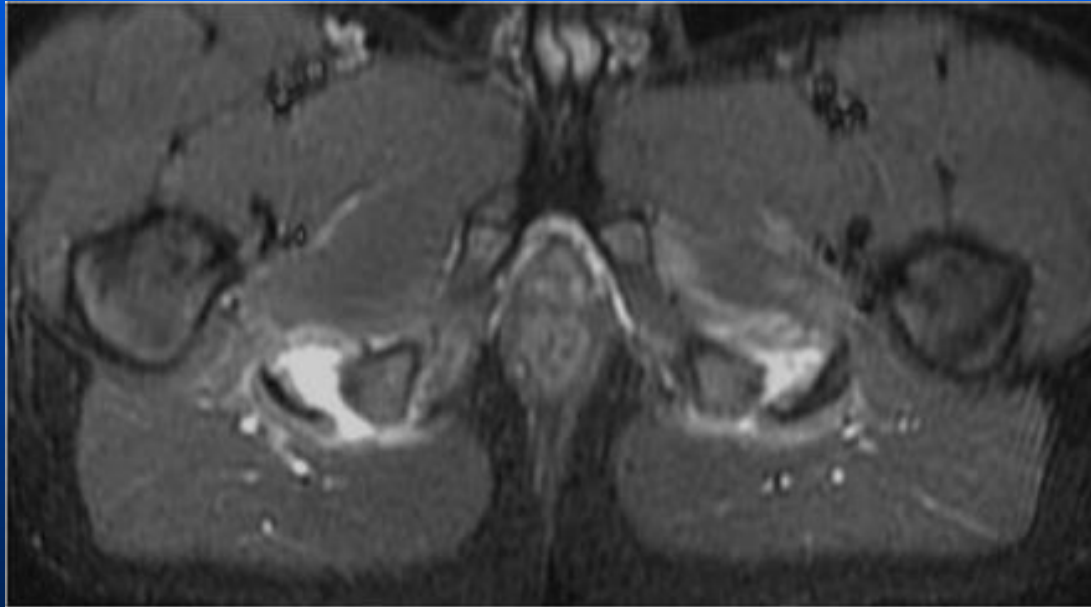

Partial tear of Biceps femoris - long head

