

# Triquetral Fracture



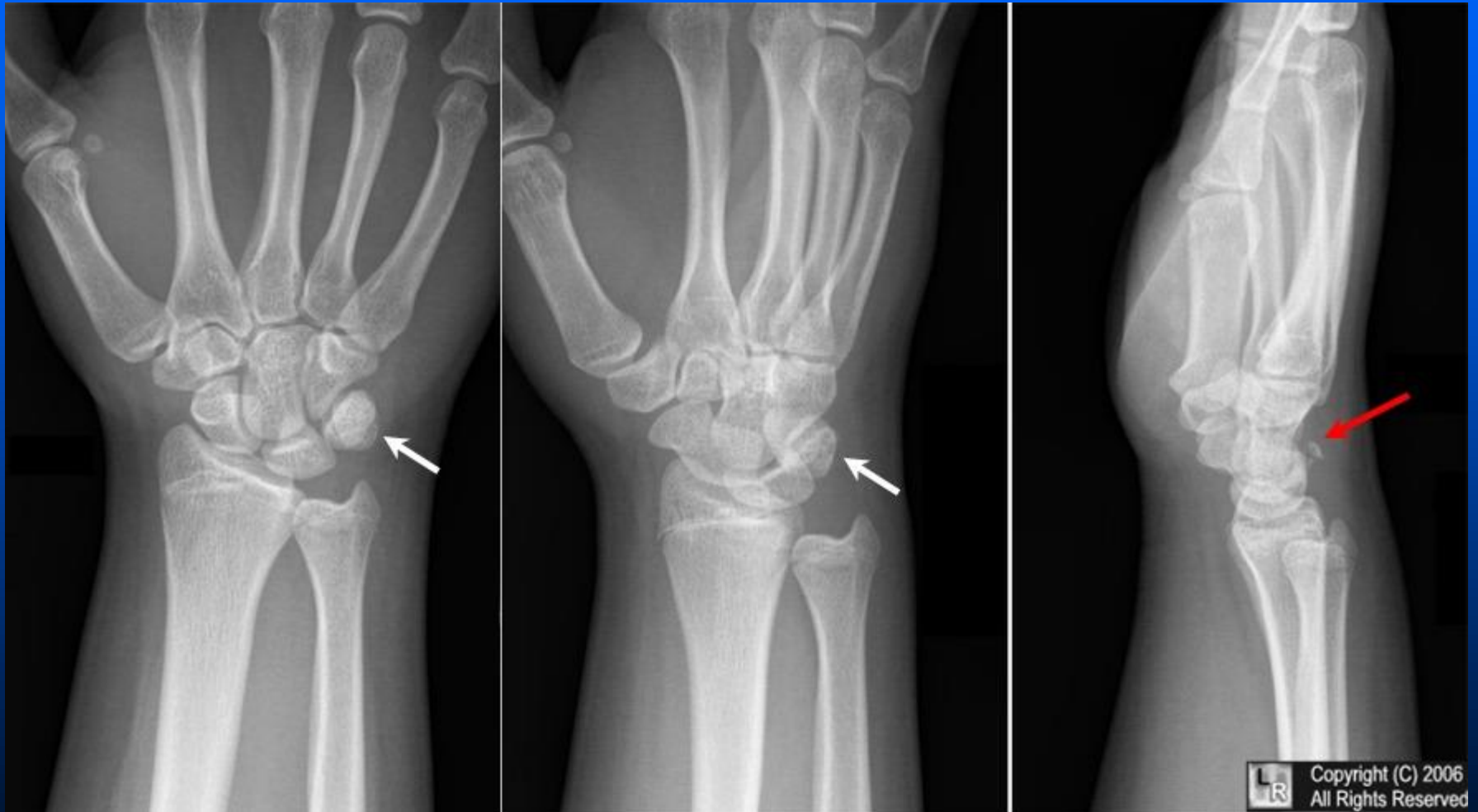

# Triquetral Fracture

- Next to fractures of the scaphoid, triquetral fractures are the second most common carpal bone to fracture
- May be associated with transscaphoid perilunate dislocations