Ulnar Impaction Syndrome

- chondromalacia of the ulnar head, the ulnar side of the lunate bone, and the radial side of the triquetral bone (arrows);
- central perforation of the TFC (small arrowhead); and lunotriquetral ligament tear (large arrowhead).

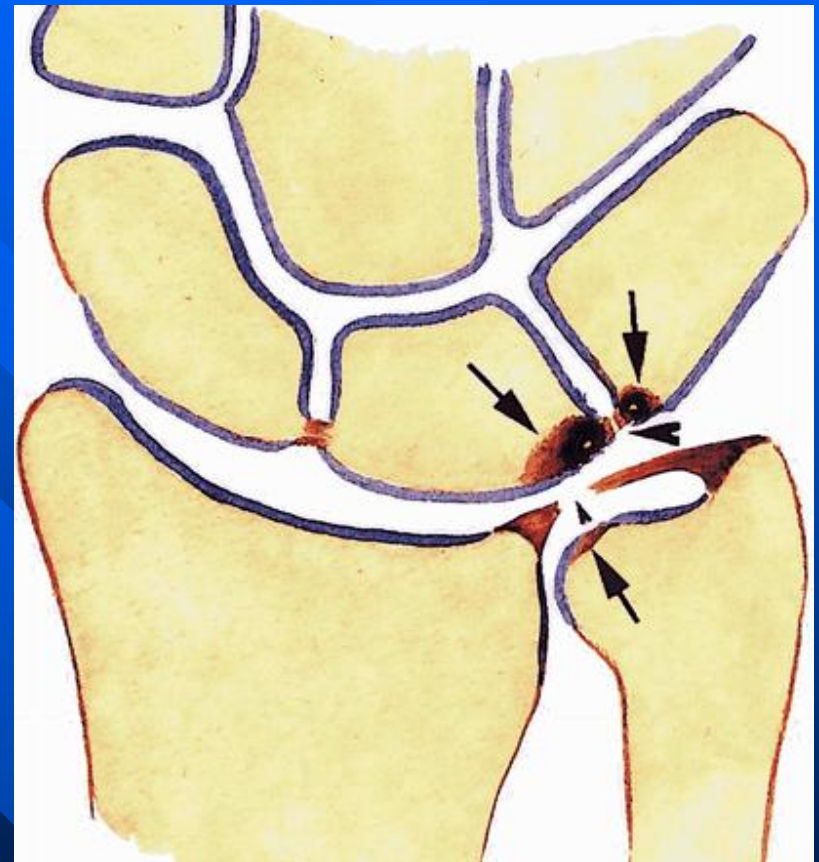

Ulnar Impaction Syndrome

- central perforation of the TFC (long arrow), and
- chondromalacia of the lunate bone (arrowhead in **a**) and triquetral bone (short arrow)



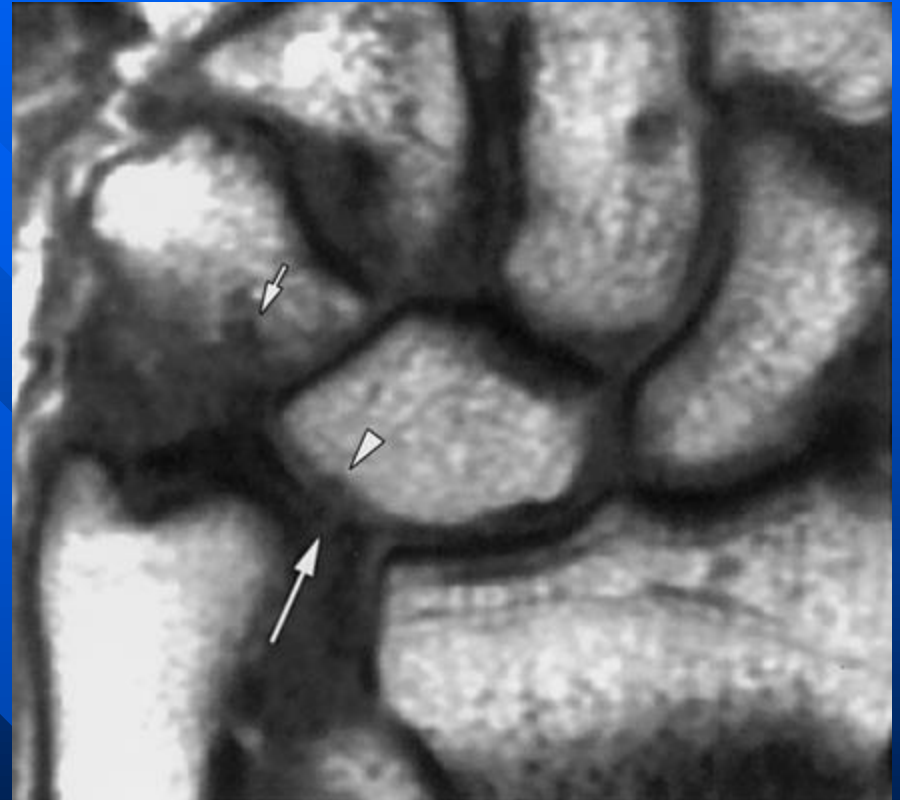

Ulnar Impaction Syndrome



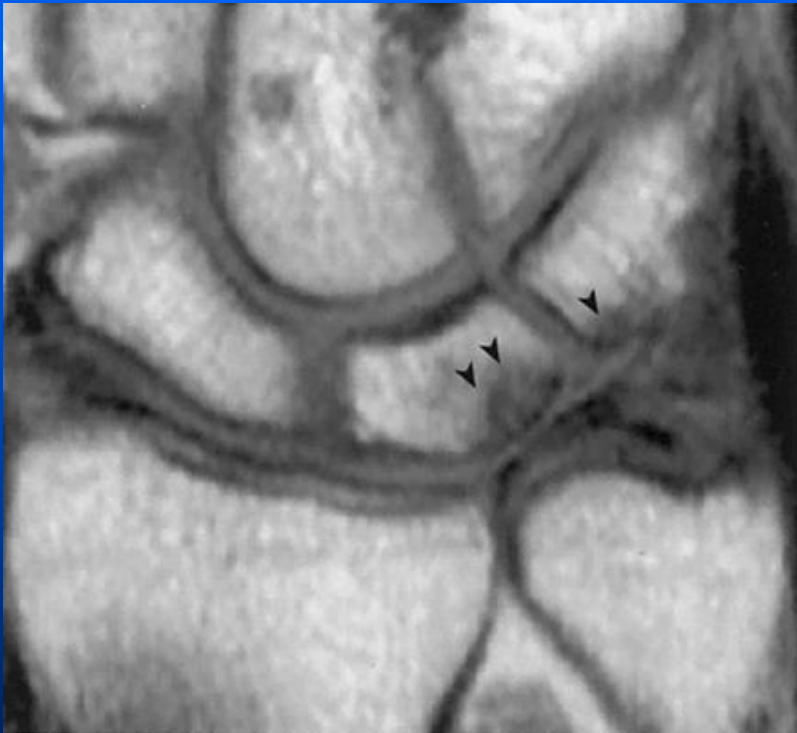

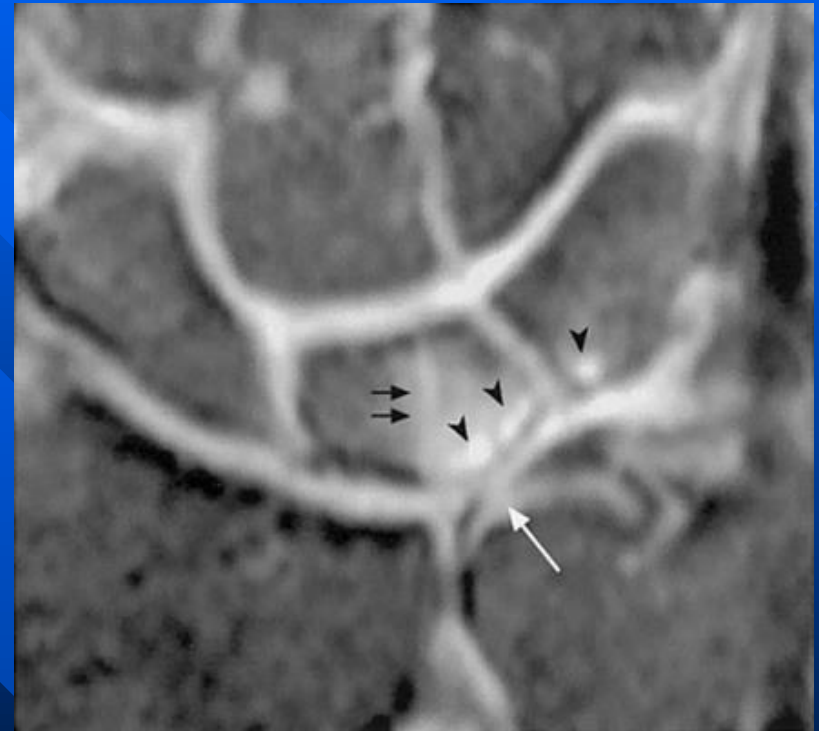

Ulnar impaction syndrome

