Normal Median Nerve



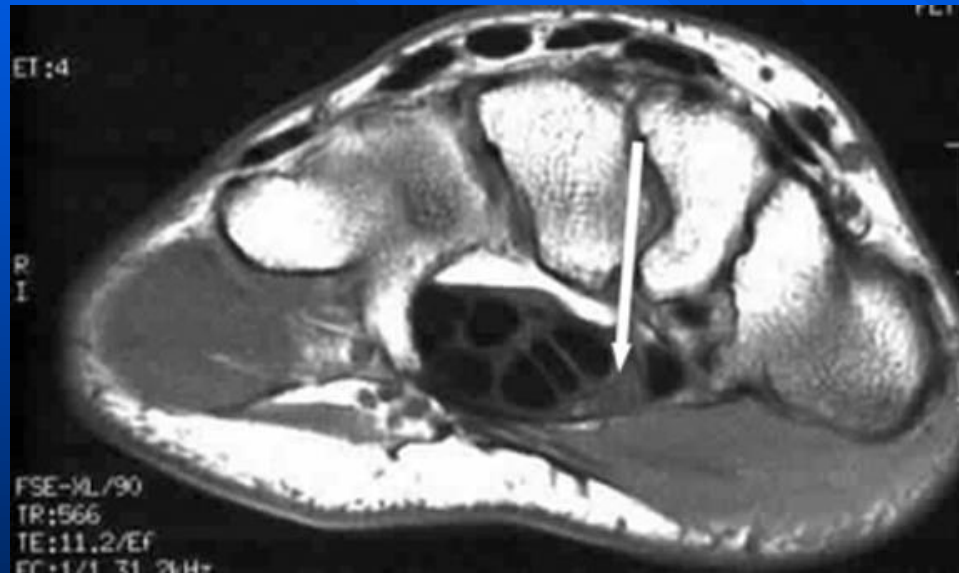

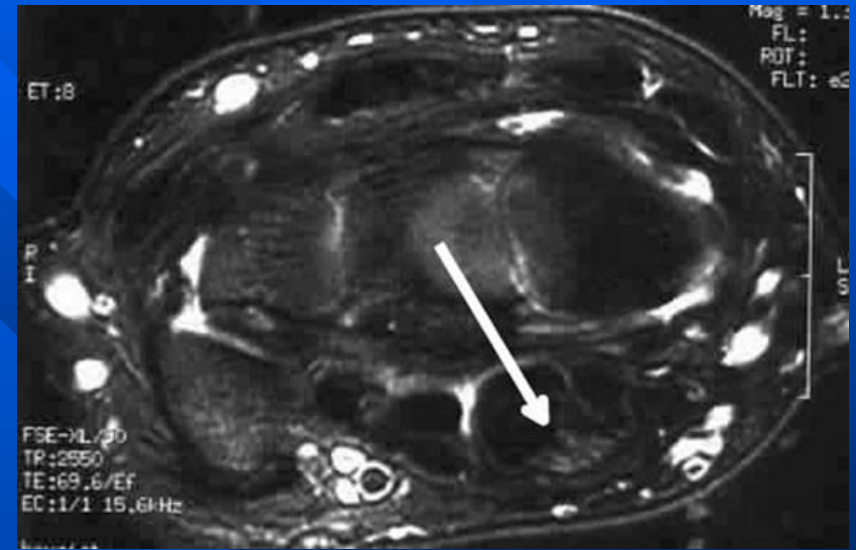

Carpal Tunnel with mild inflammation of nerve



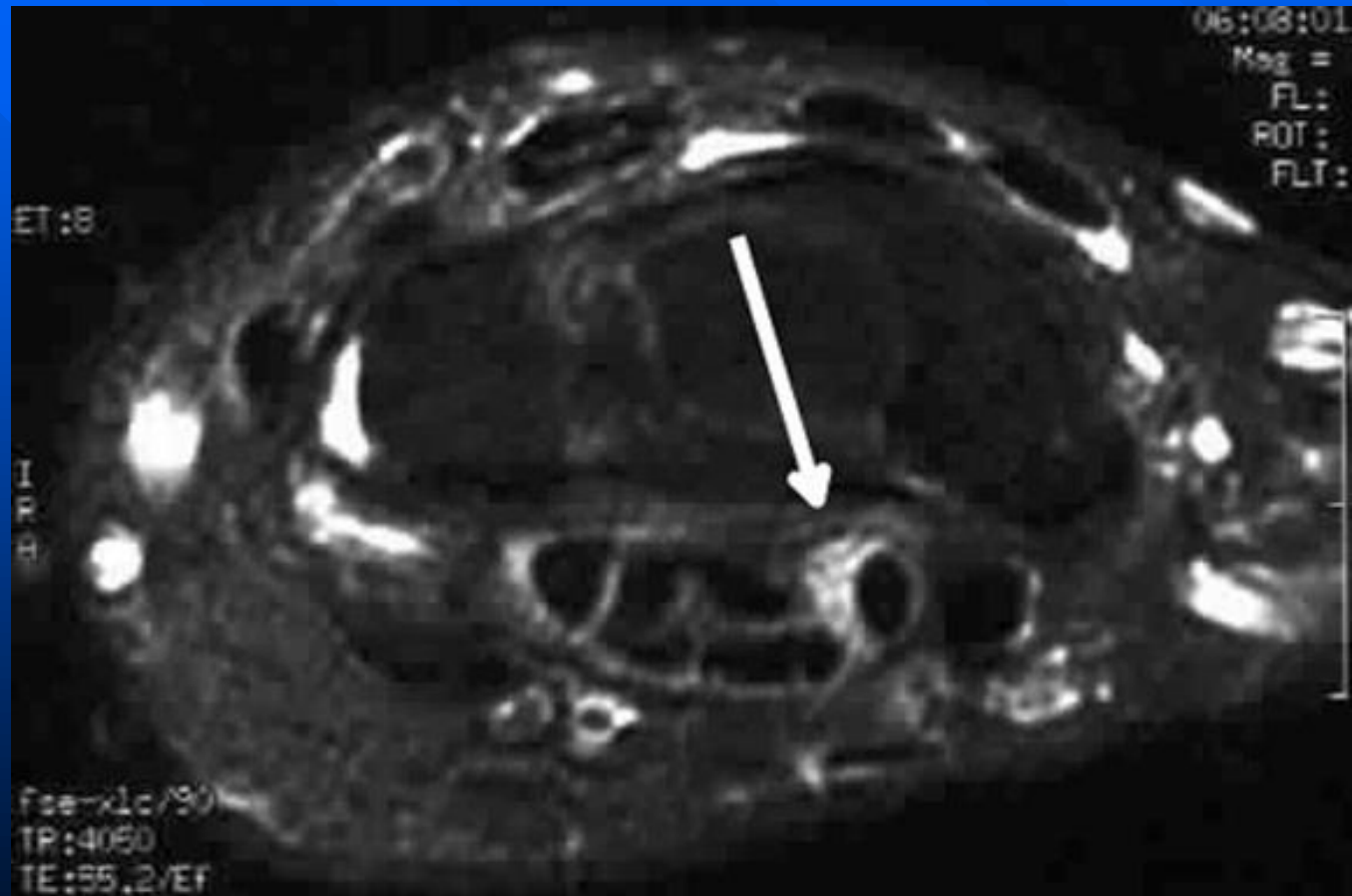

Carpal Tunnel Syndrome



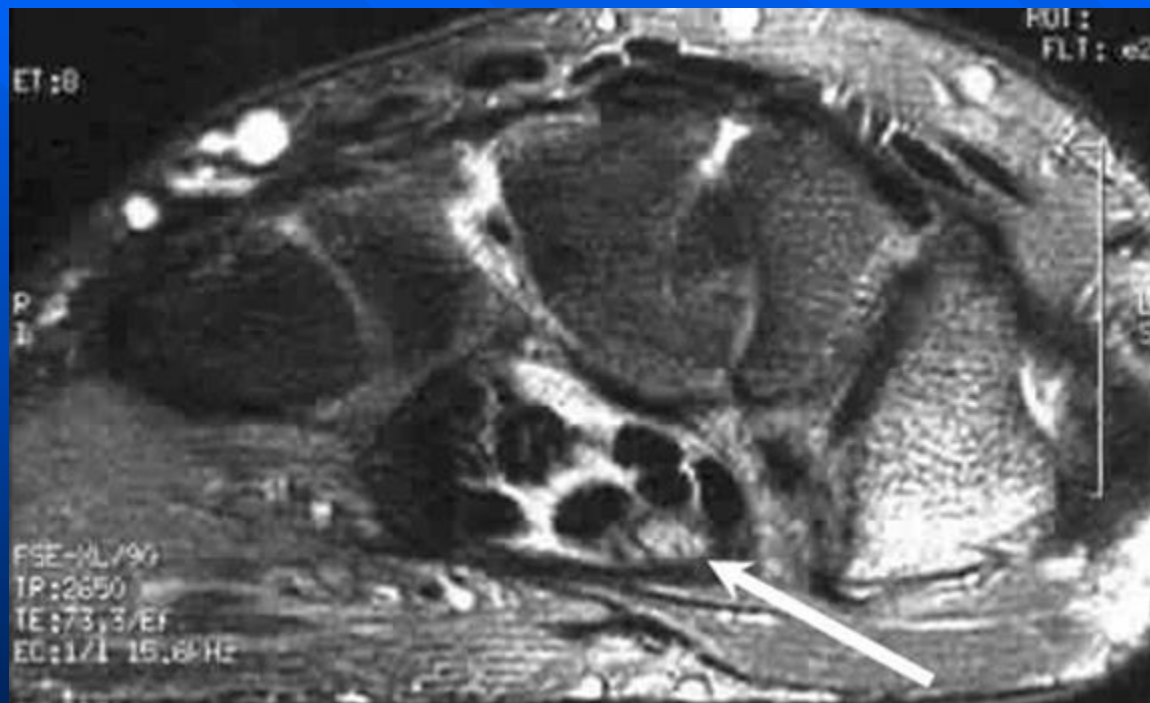

Carpal Tunnel Syndrome



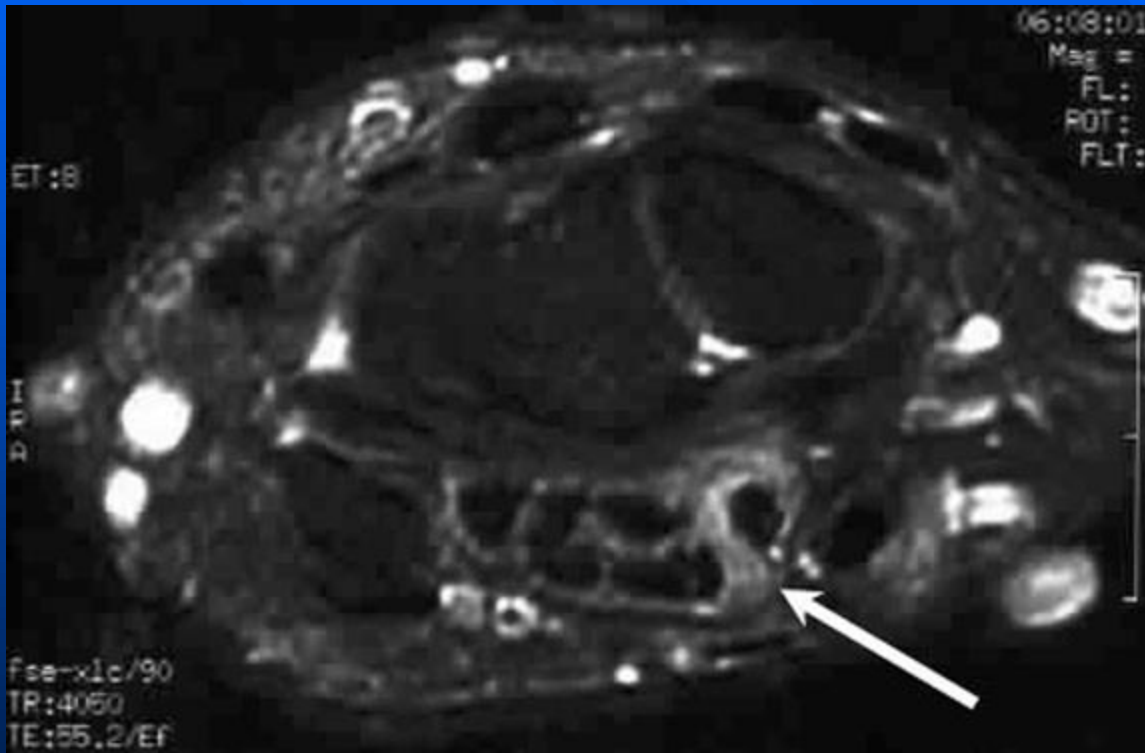

loss of definition
within the nerve
(arrow). Inflammatory
change is noted within
the carpal tunnel,