

Ankylosing Spondylitis



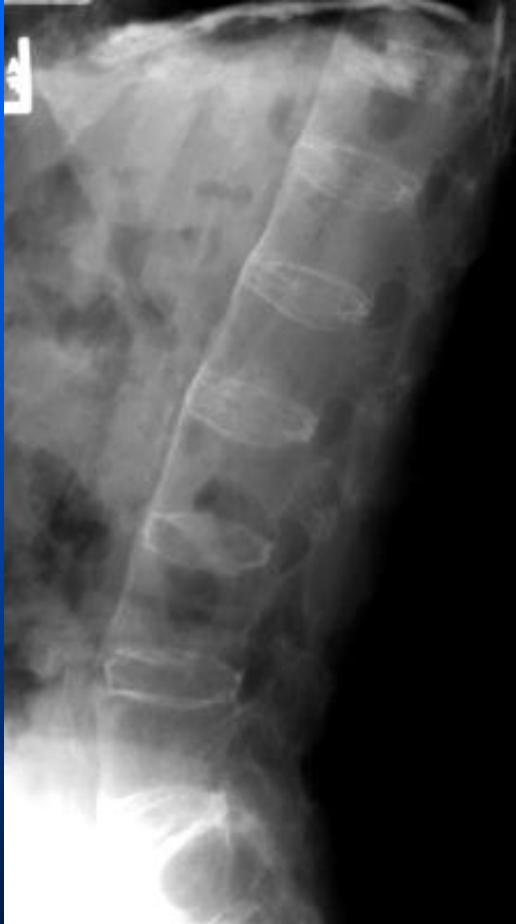

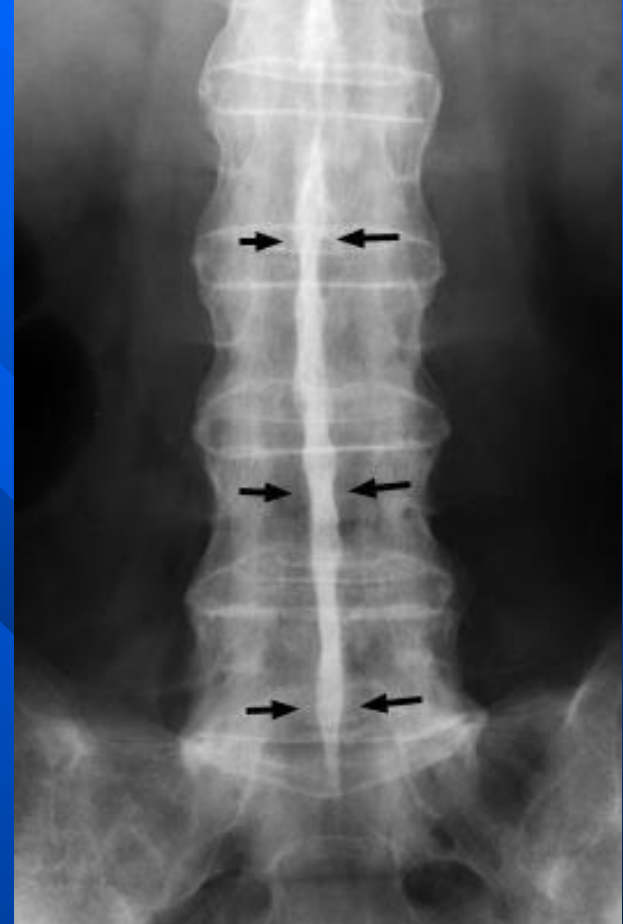

dagger sign

Ankylosing Spondylitis



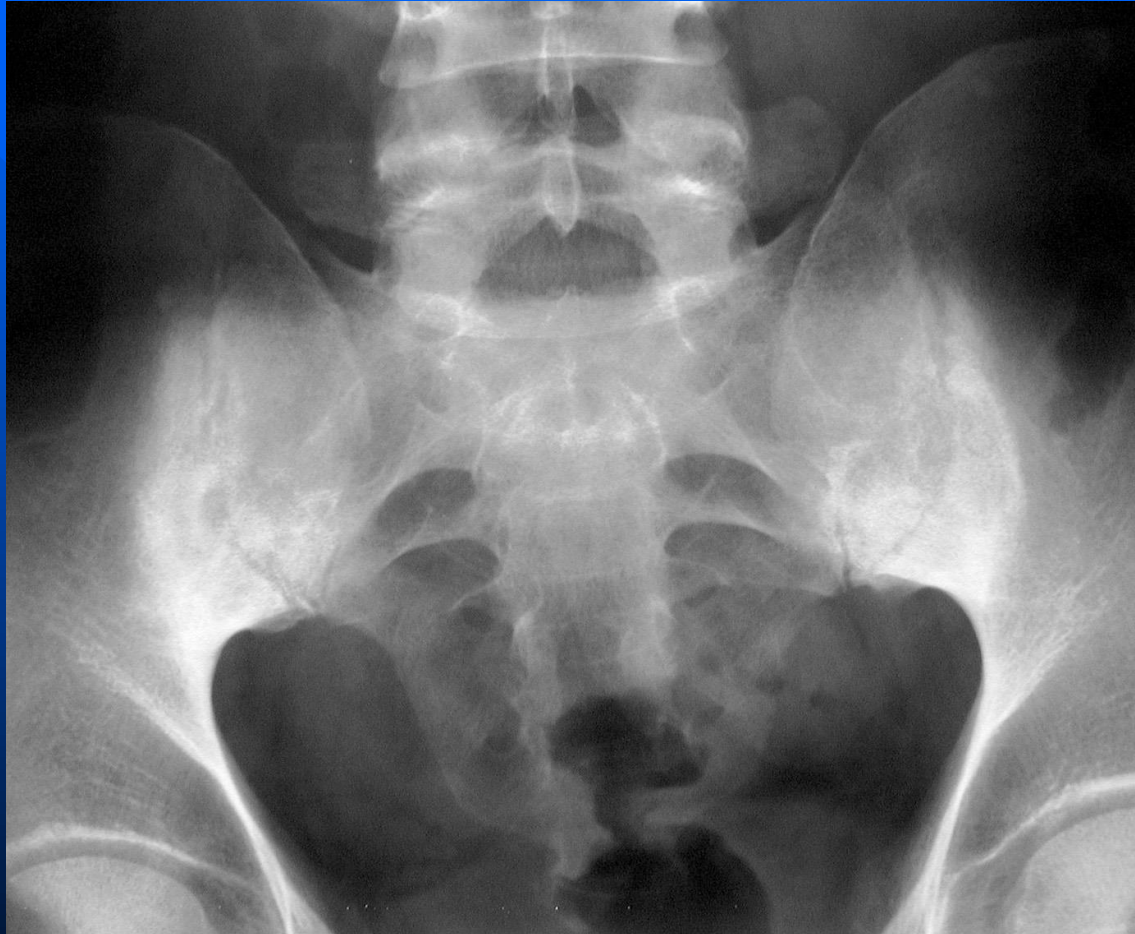

Ankylosing Spondylitis



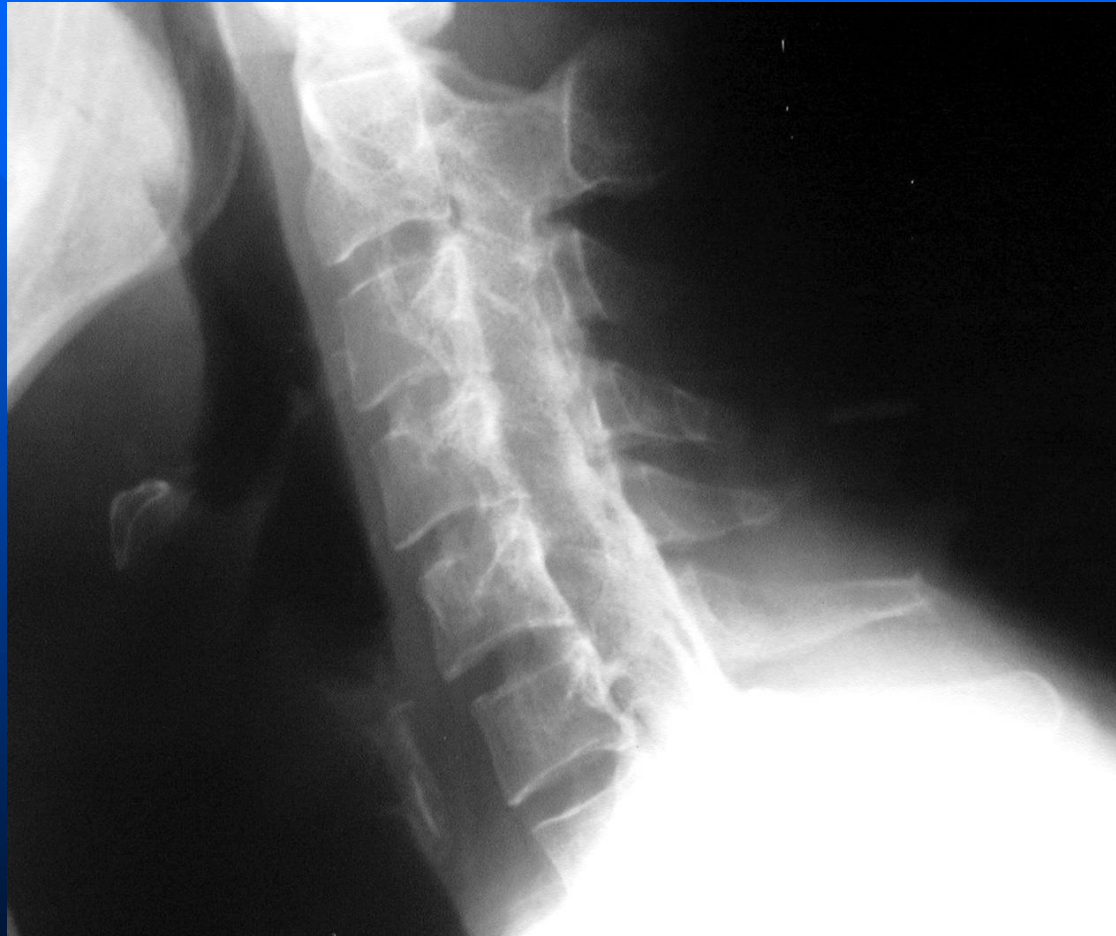

Ankylosing Spondylitis

- Sacroilitis
- Unilateral
 - think infection
- Bilateral and asymmetric
 - think Psoriasis or Ritters
- Bilateral and Symmetric
 - Think of Ankylosing Spondylitis or IBD

Seronegative Spondyloarthropathies

- Ankylosing spondylitis
- Psoriatic arthritis
- Reiter's syndrome