Non-ketotic Hyperglycemia



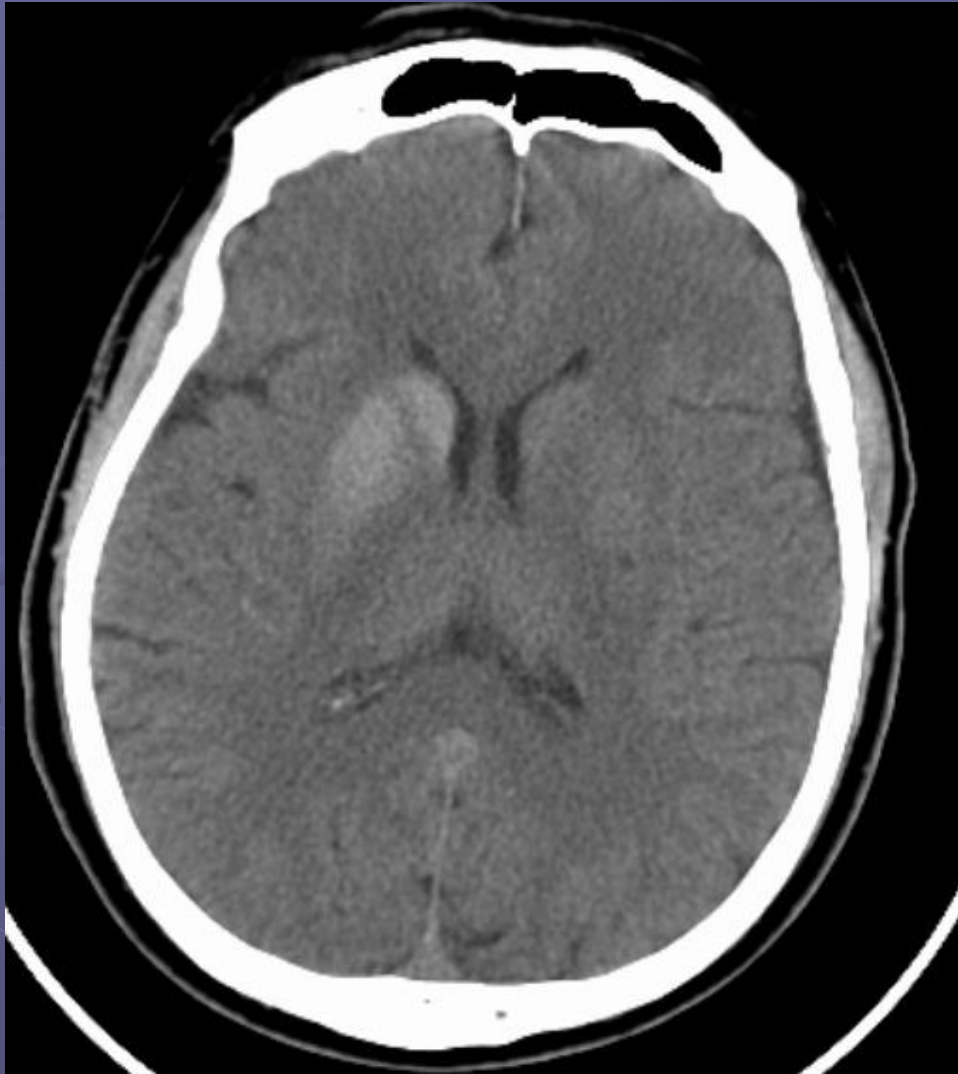

- Can Cause Chorea-Ballismus.
- Unilateral or bilateral
- Petechial hemorrhage vs demyelination
- CT may be normal
 - Or high density in caudate or putamen or both