Metastatic renal cell carcinoma with intraventricular metastases

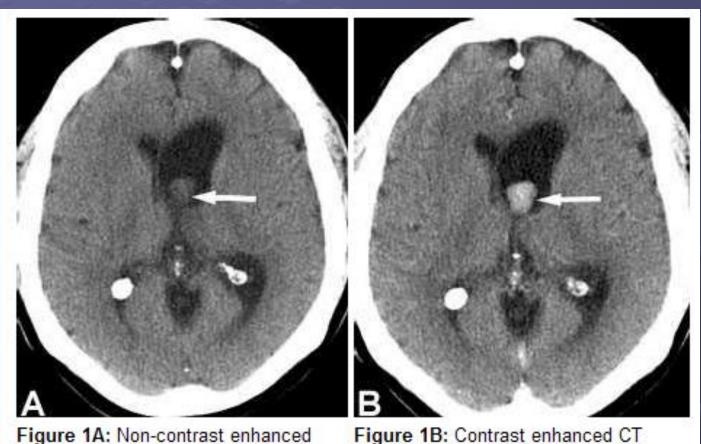

Figure 1A: Non-contrast enhanced head CT showing a well-defined isodense mass in the left lateral ventricle.

Figure 1B: Contrast enhanced CT shows marked homogeneous enhancement of the lesion.