Anterior choroidal artery





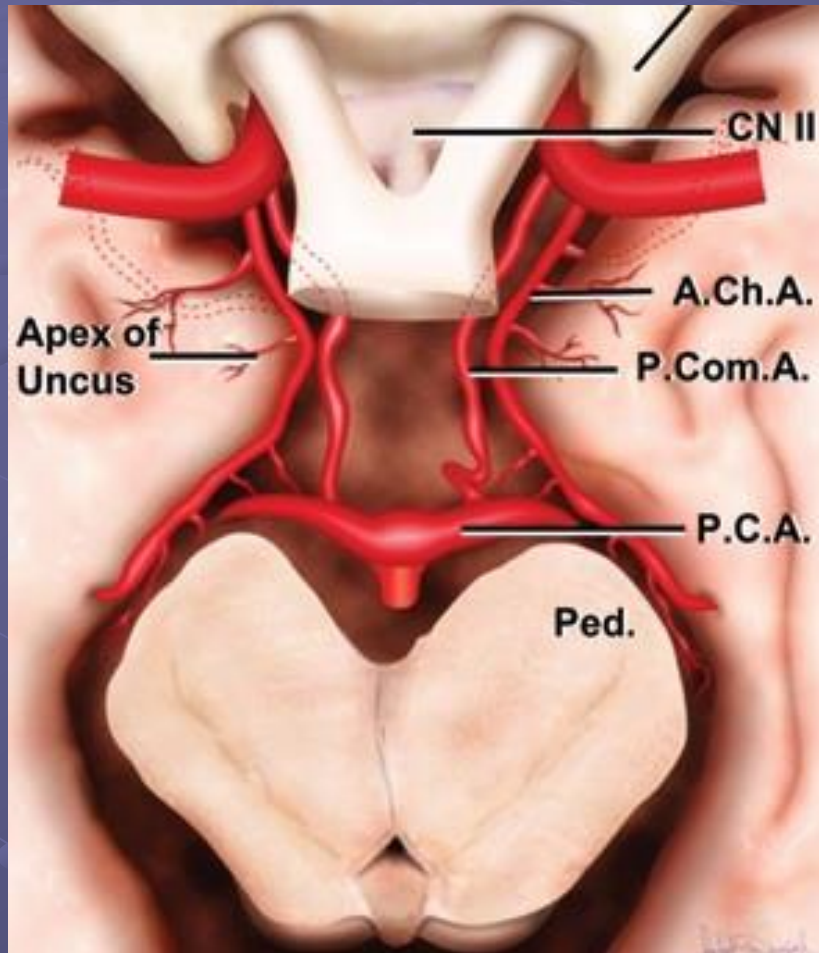

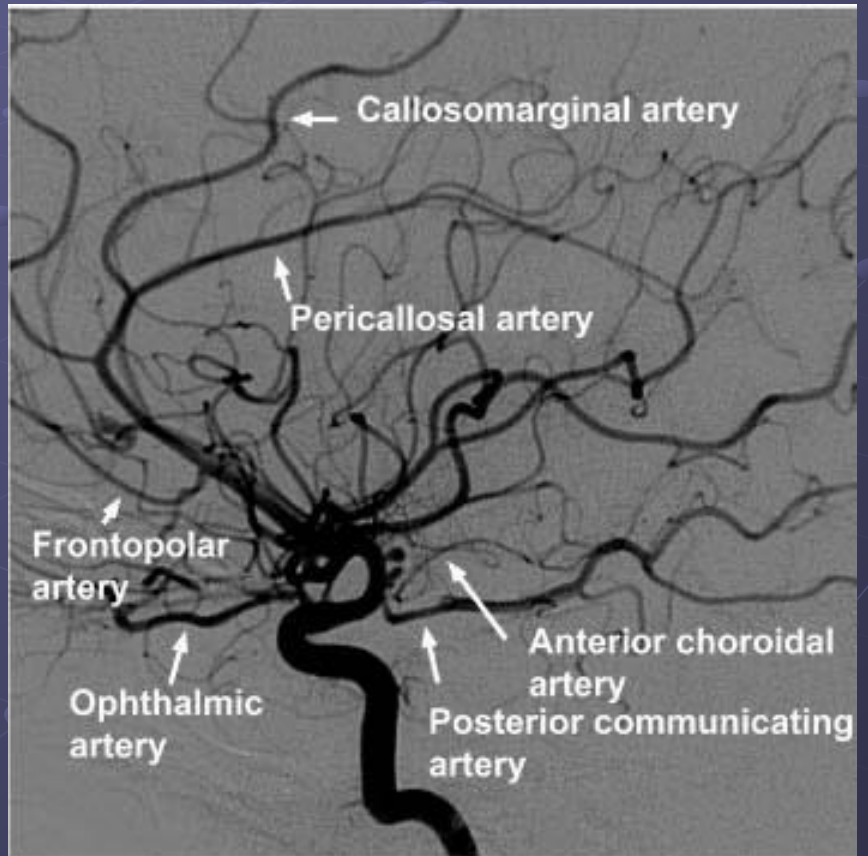

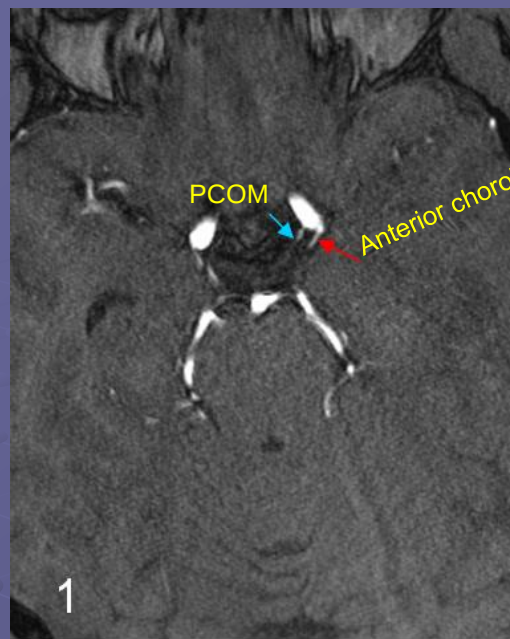

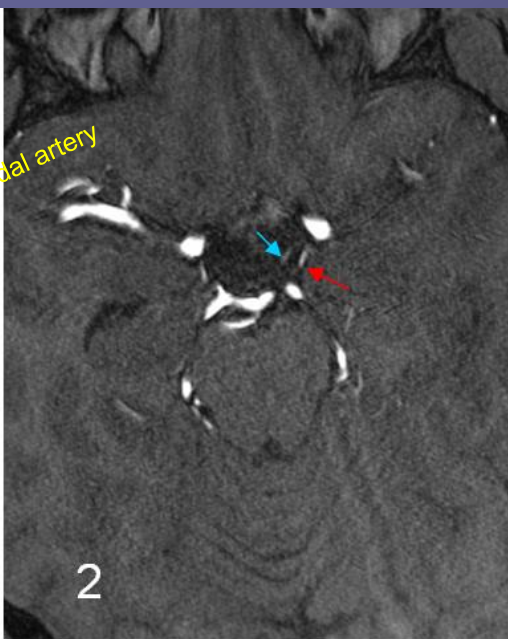

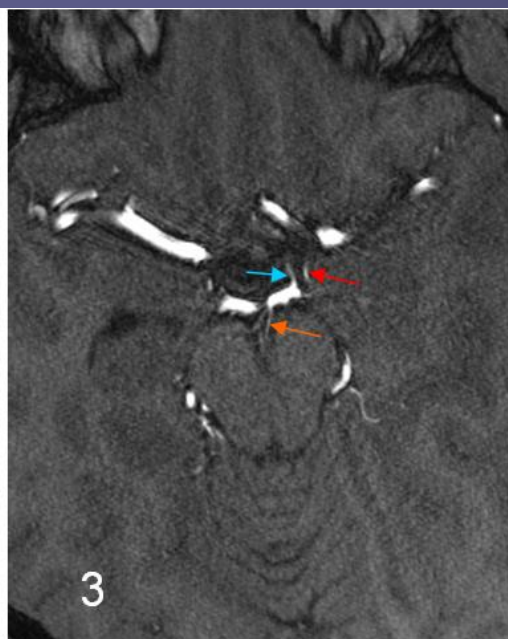

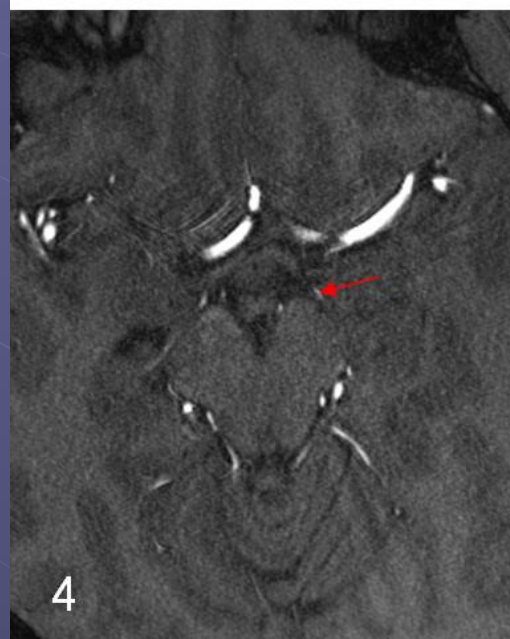

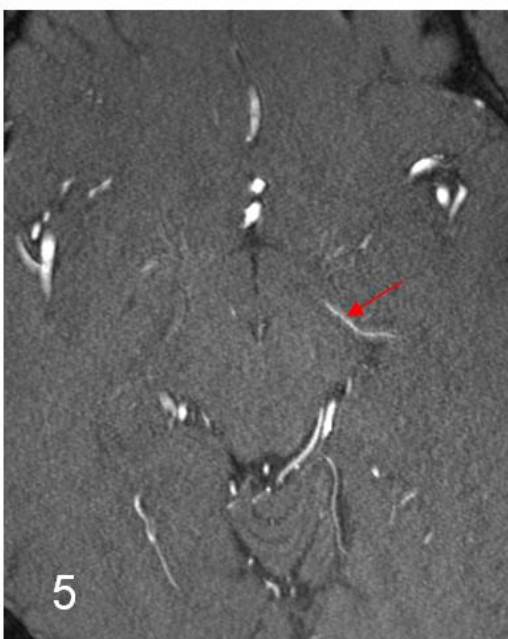

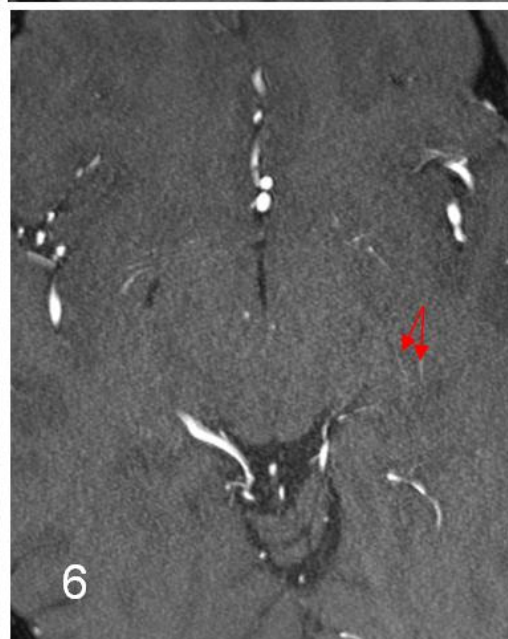

Anterior Choroidal Artery



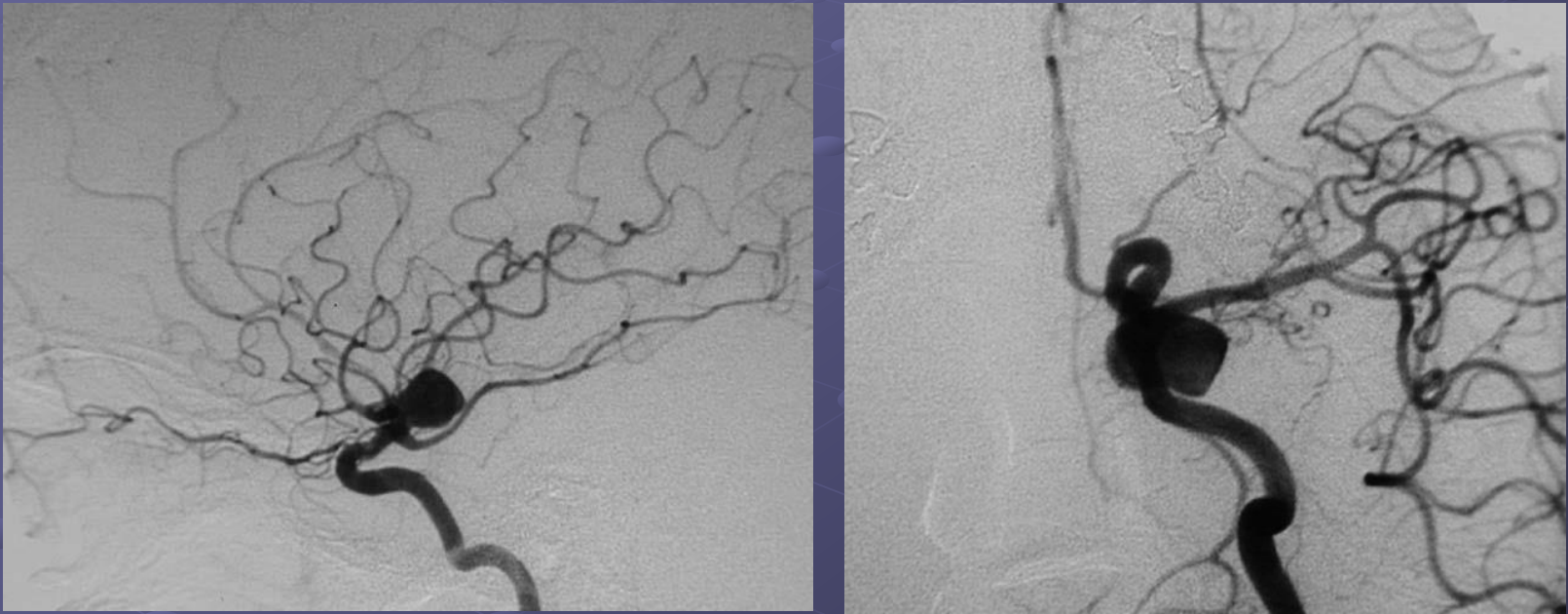

- Typically Superior and lateral
- PCOM – inferior and medial