Basilar Artery



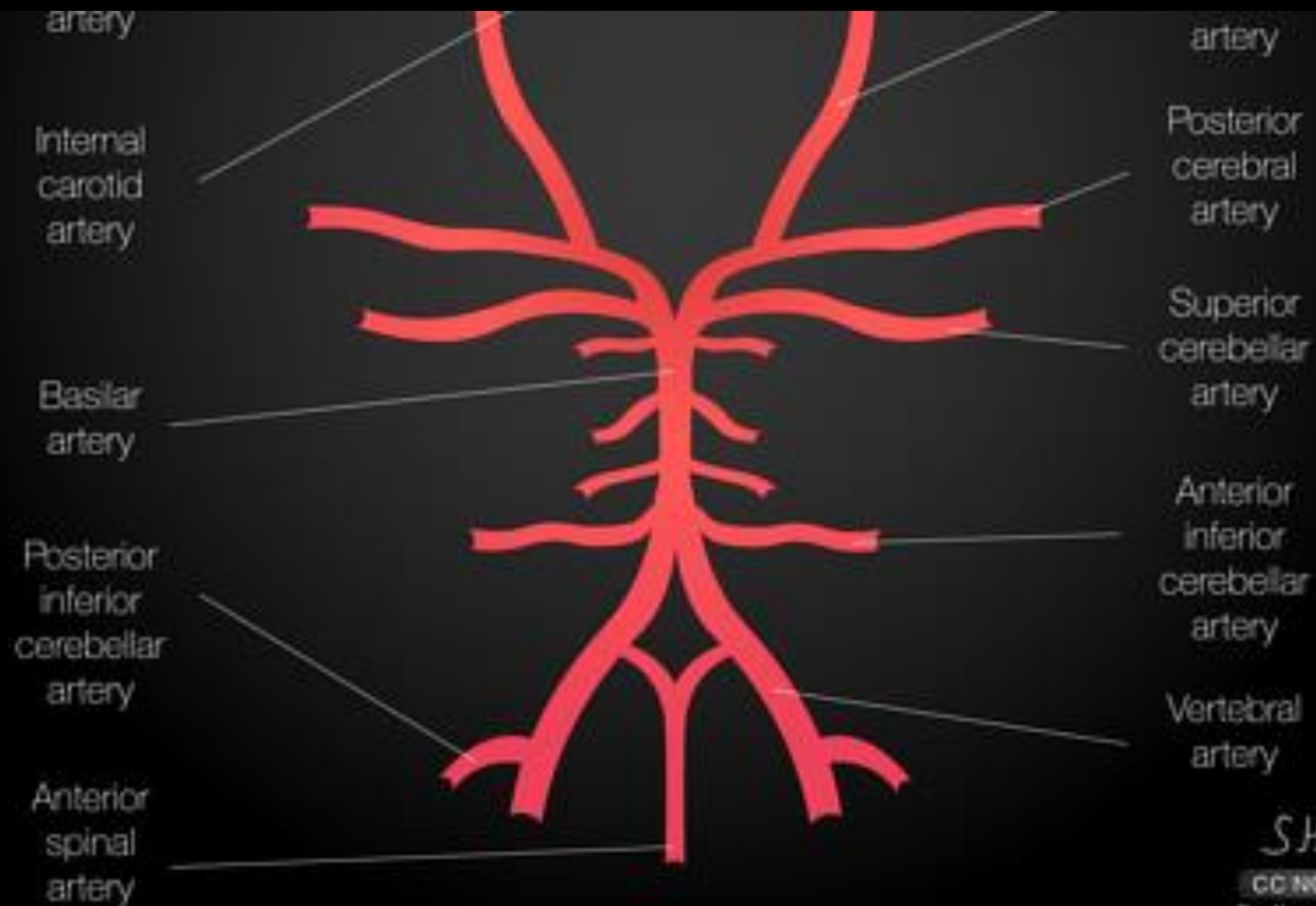

Basilar Artery

- PICA and Superior cerebellar supply most of cerebellum
- AICA very Little



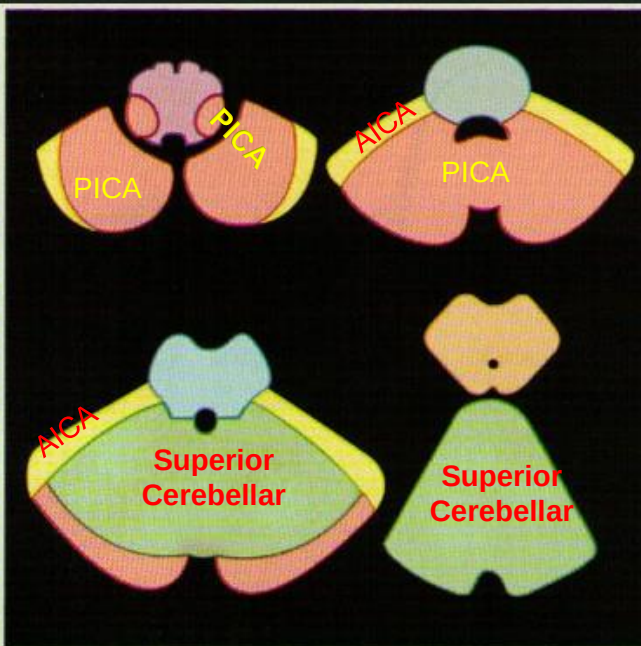

Axial graphic shows posterior fossa vascular territories. Blue = pontine perforating arteries. Green = SCA. Yellow = AICA. Red = PICA. Purple = medullary perforating arteries.

