Embololic infarction with aggressive dystrophic calcification



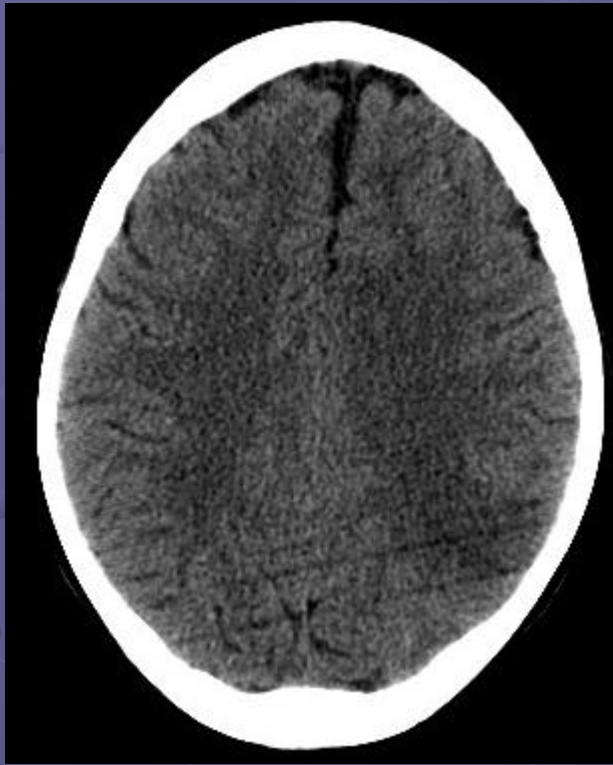

CT - 3/31/06



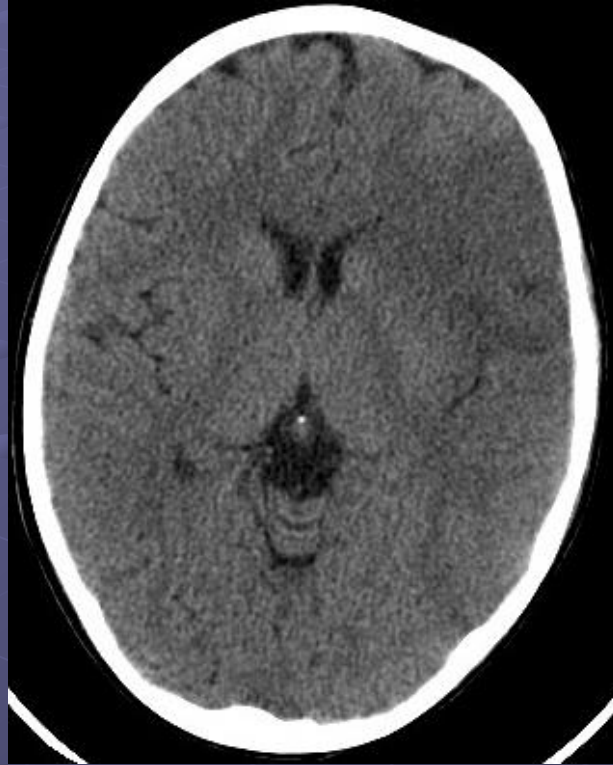

CT - 4/2/06



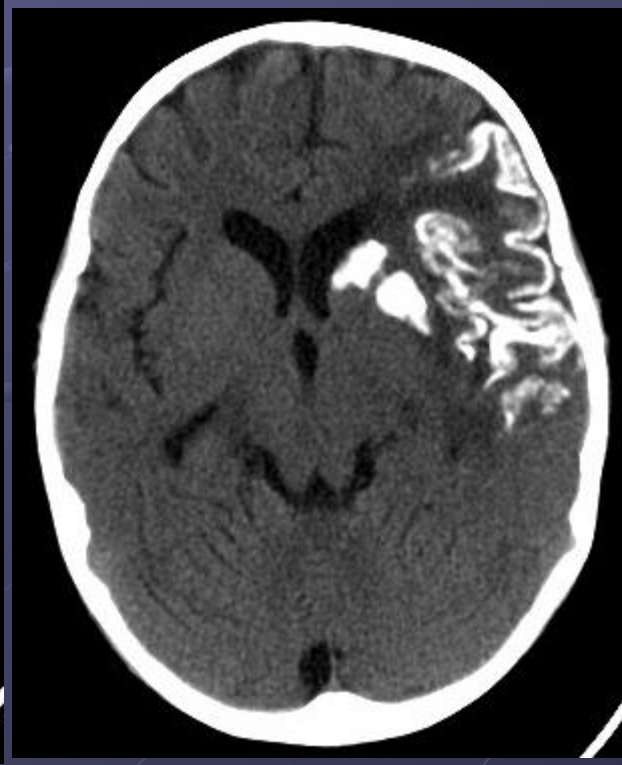

CT - 5/1/06