Can be tumefactive



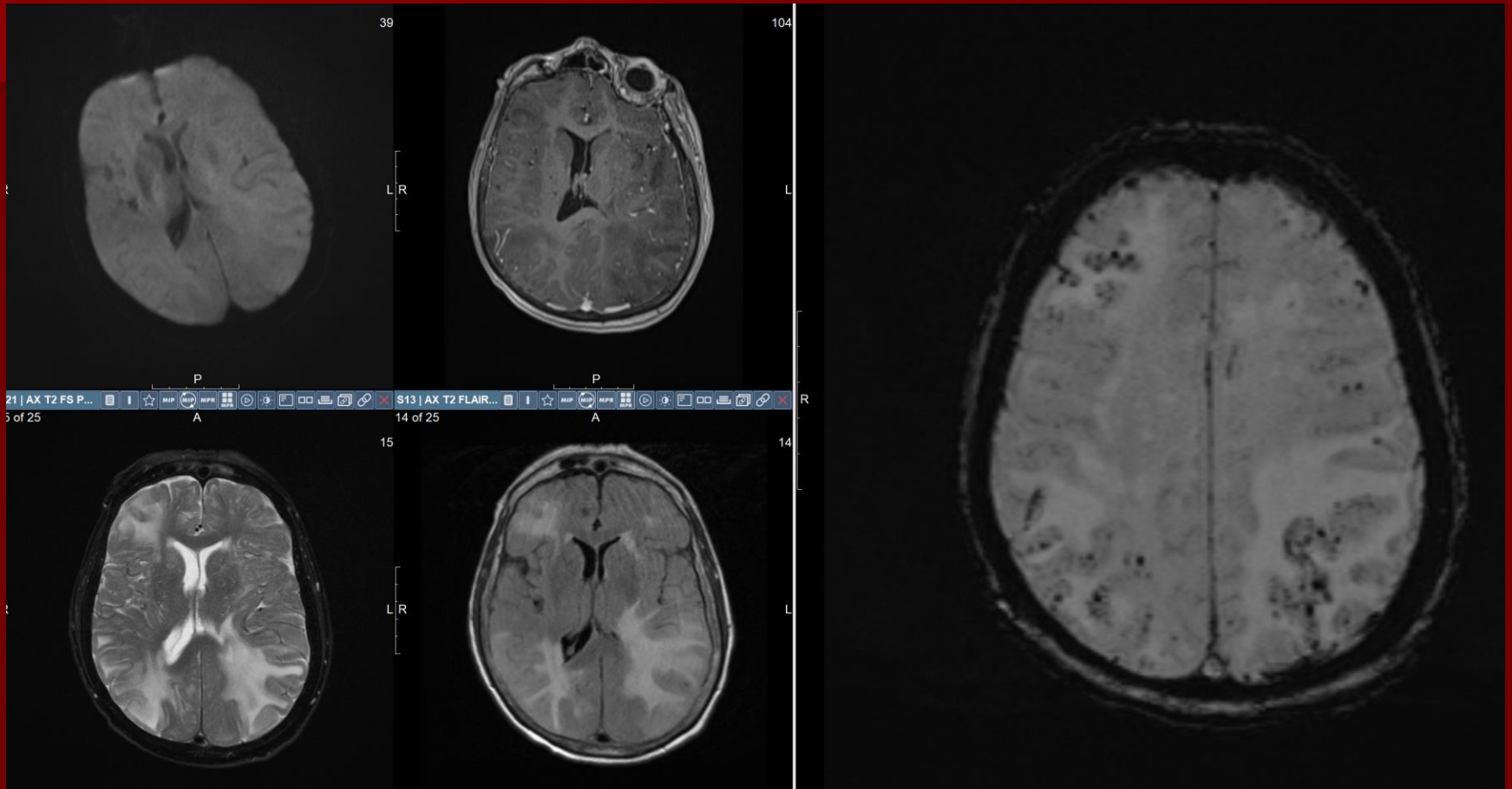

DDX:

- Infiltrative conventional gliomas
- Aggressive multiple sclerosis
- Leukodystrophy
- Encephalitis
- PML
- Vasculitis
- PRES