

Behcet's disease

- Chronic, idiopathic relapsing-remitting multisystem vascular-inflammatory disease
- Characterized by recurrent **orogenital ulcerations and uveitis**
- CNS involved in up to 20-25% of patients

● Age

- Young adults typically, 20-40 years; also reported in children

● Gender

- M > F in neuro-Behçet

● Epidemiology

- 5-25% of patients have CNS involvement

Imaging

- Best diagnostic clue: T2 hyperintense brainstem lesion in patient with oral and genital ulcers
 - Midbrain > pons > basal ganglia (BG) > thalami > white matter
 - Focal or multifocal lesions
 - May see expansion of involved structures acutely
- T2WI: Hyperintense lesions
- T1WI C+: Patchy enhancement typical
- ↓ NAA in acute lesions
 - NAA may normalize when lesions resolve
- May see atrophy of involved structures chronically

Behcet's Disease (BD)



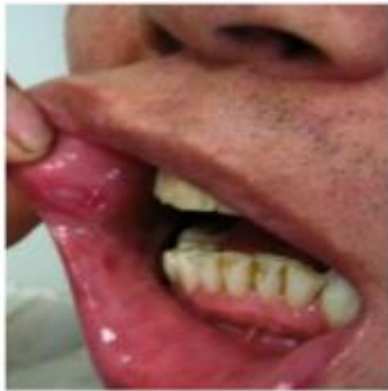

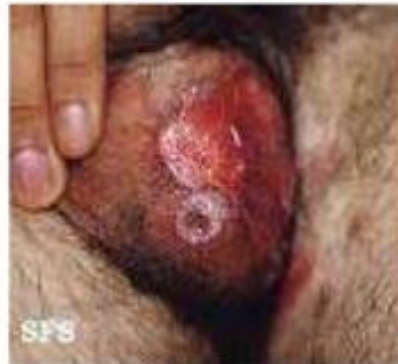

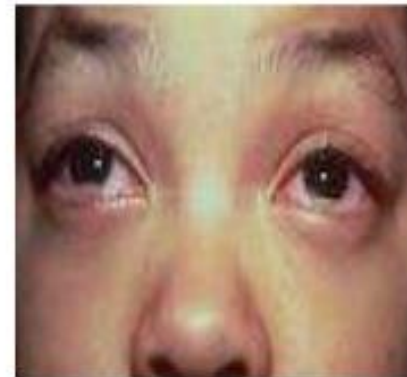

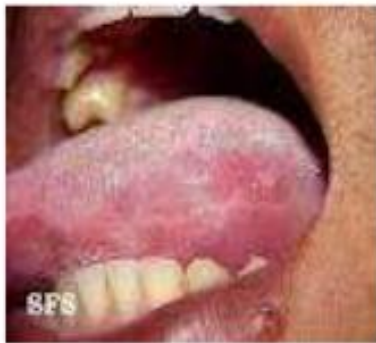

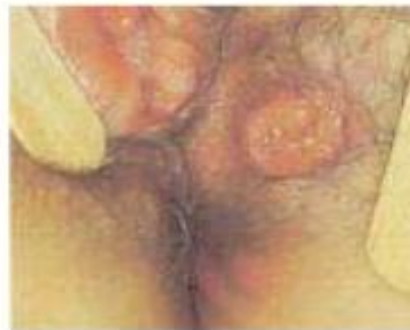

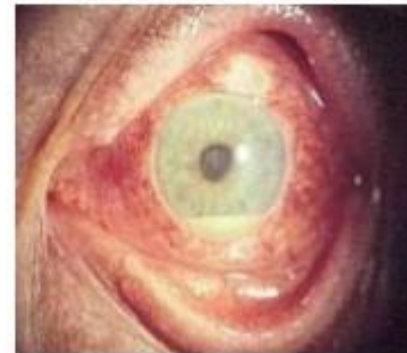

Behcet's disease



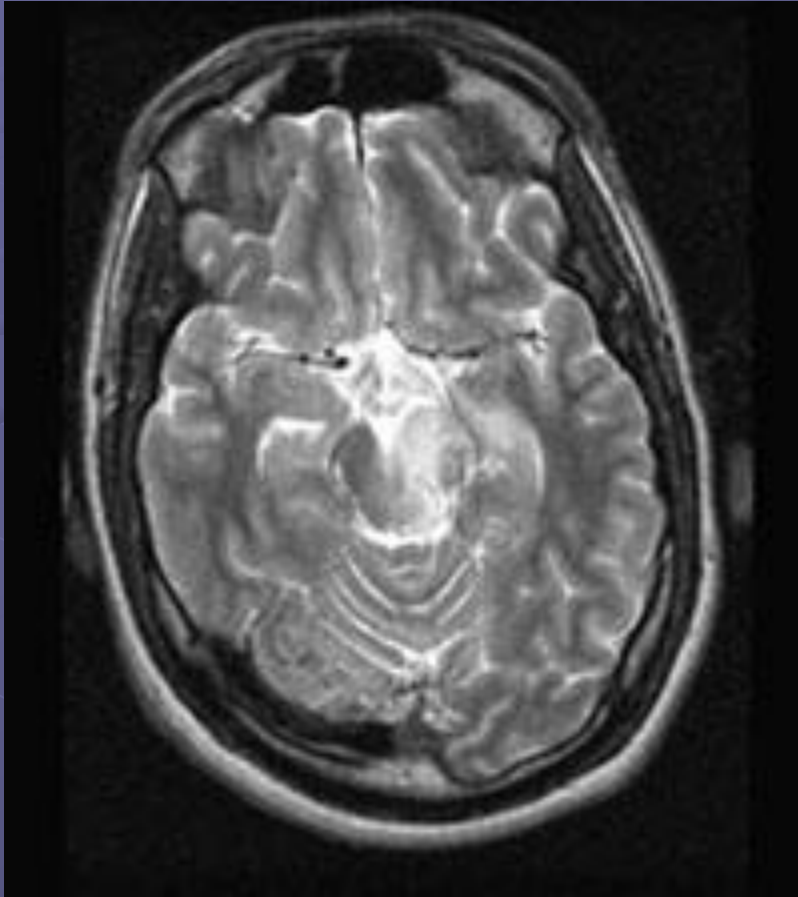

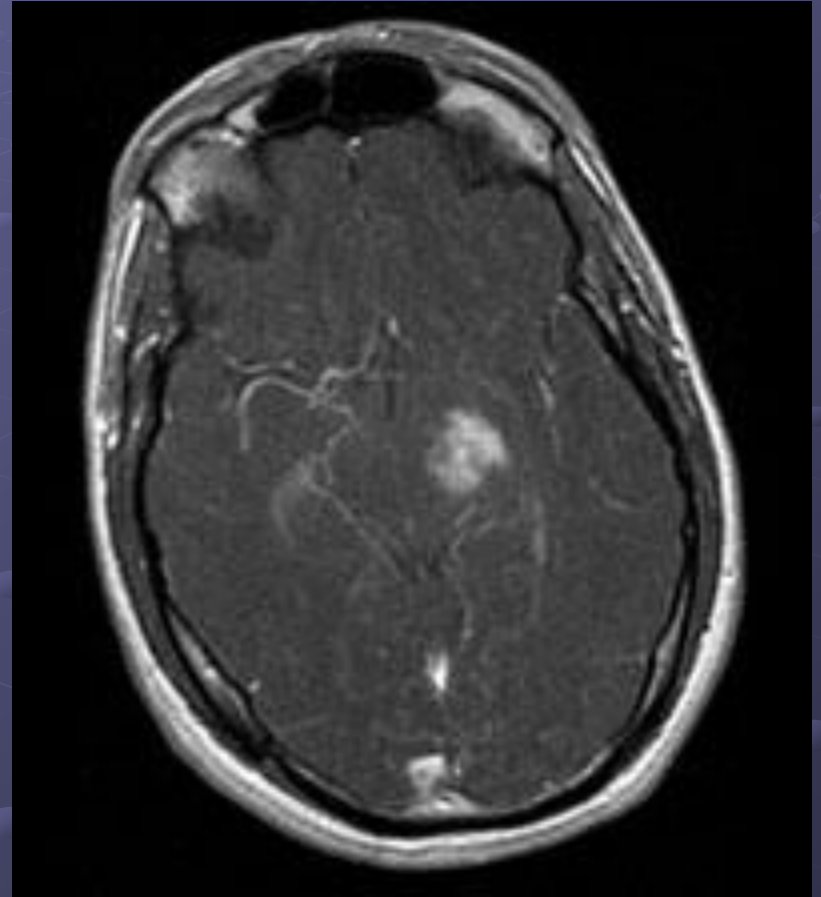

Most common neural parenchymal involvement is a mesodiencephalic junction lesion with edema. The next most common location is the pontobulbar area.

