Vasculitis

- T1WI: Can be normal early; +/- multifocal cortical/subcortical hypointensities
- T2WI: Multifocal hyperintensities
- FLAIR: Subcortical, basal ganglia hyperintensities
- T2* GRE: May show hemorrhage
- DWI: Can see restricted diffusion in acute stage
- T1 C+: May see patchy areas of enhancement
- Strokes, wm changes, SAH, interparanchamal



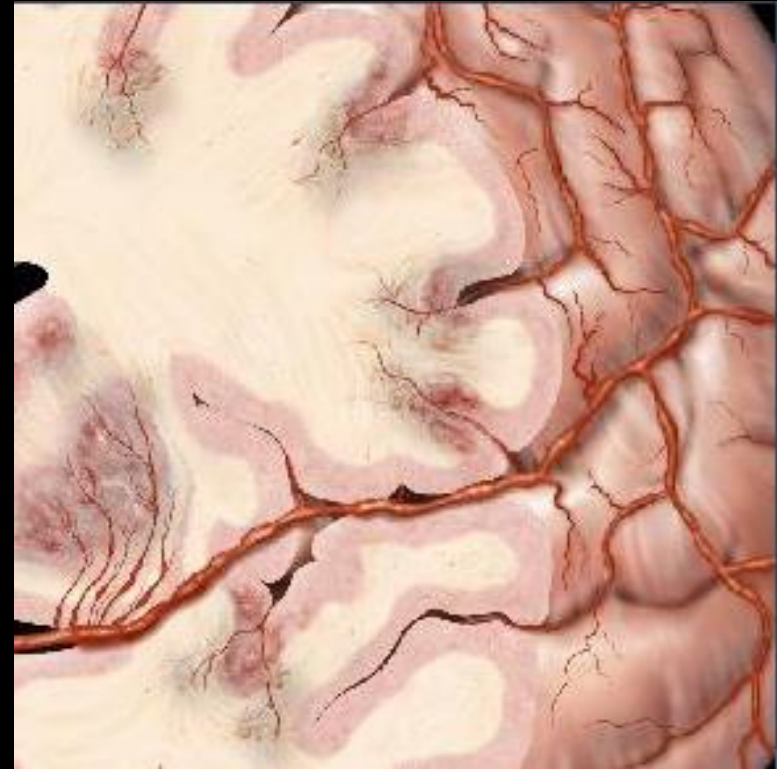

Vasculitis



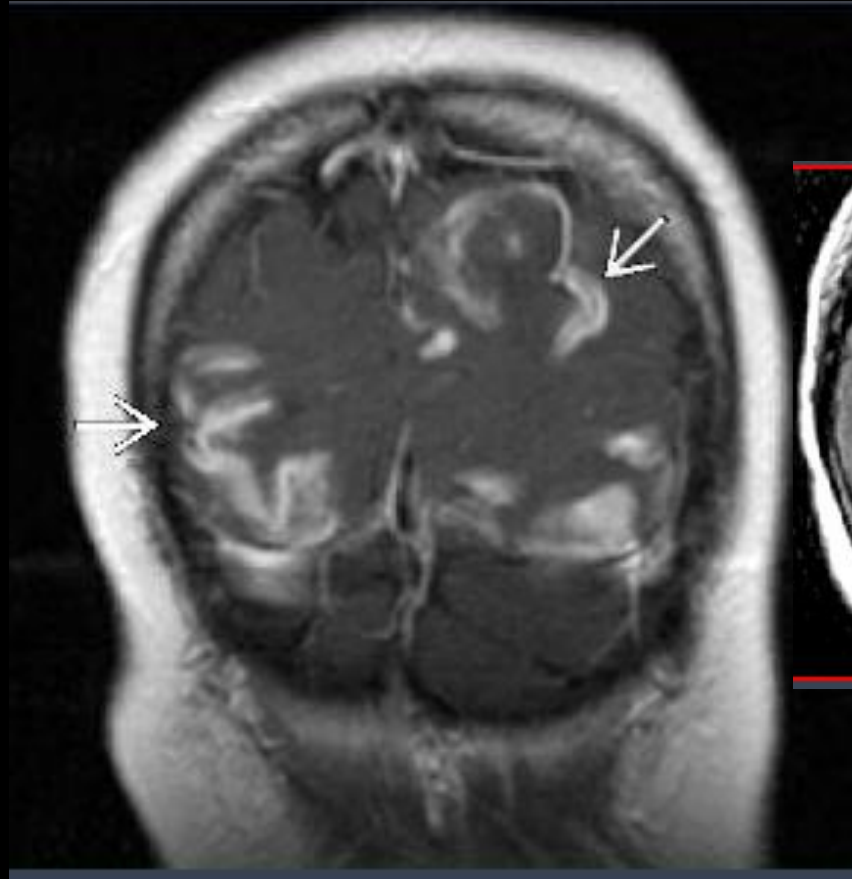

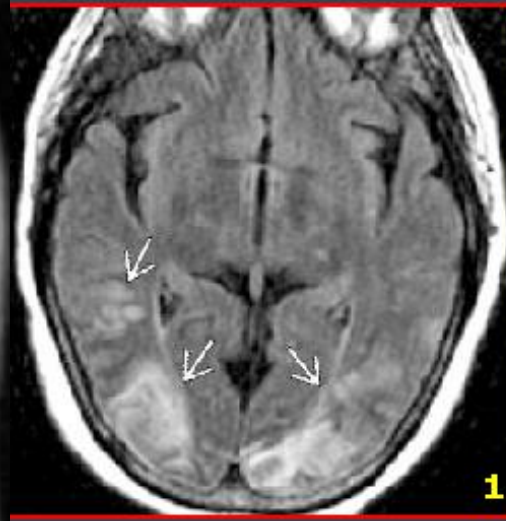

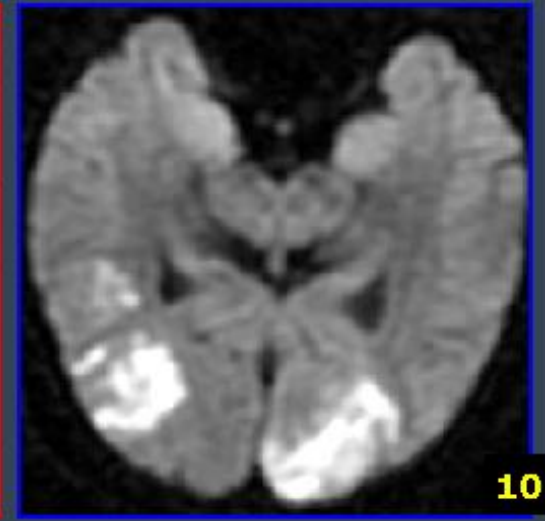

1

10

Vasculitis

