Suprahyoid Neck Anatomy Spaces of the Head and Neck



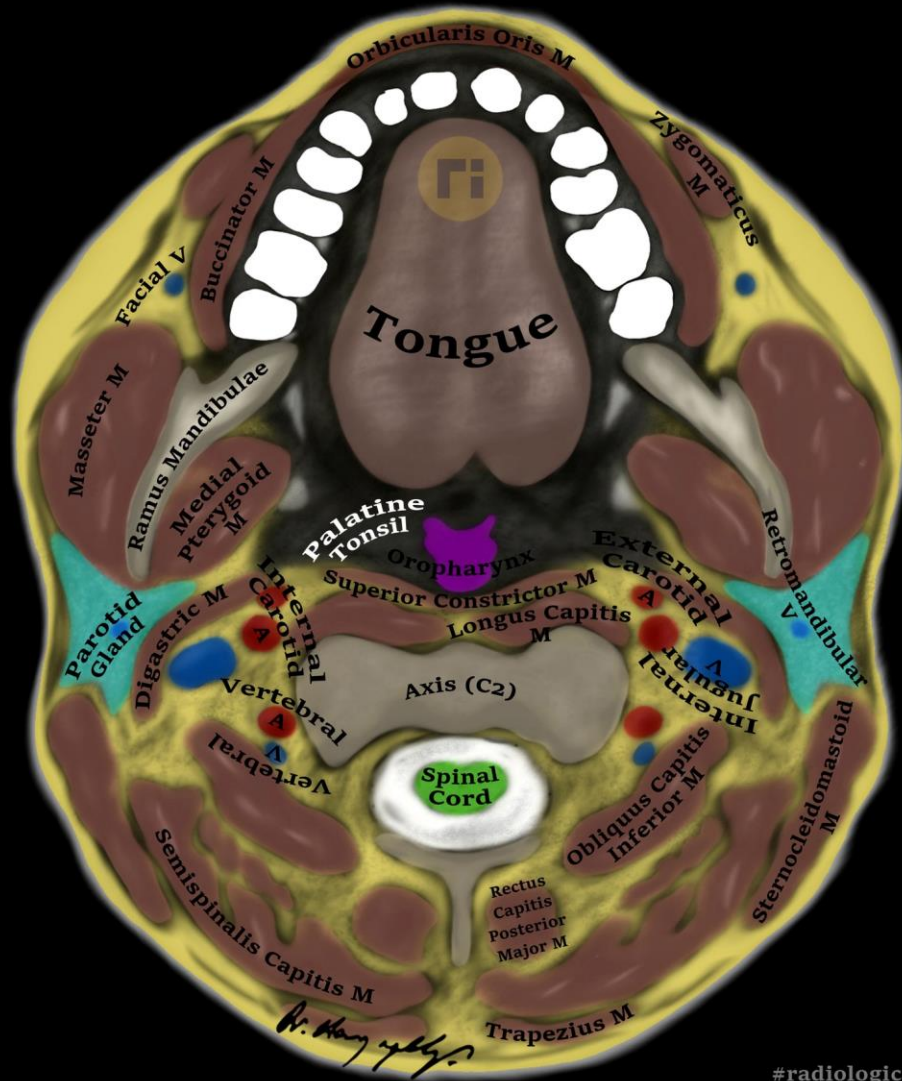

#radiologicalillustration
pixel by pixel handmade!



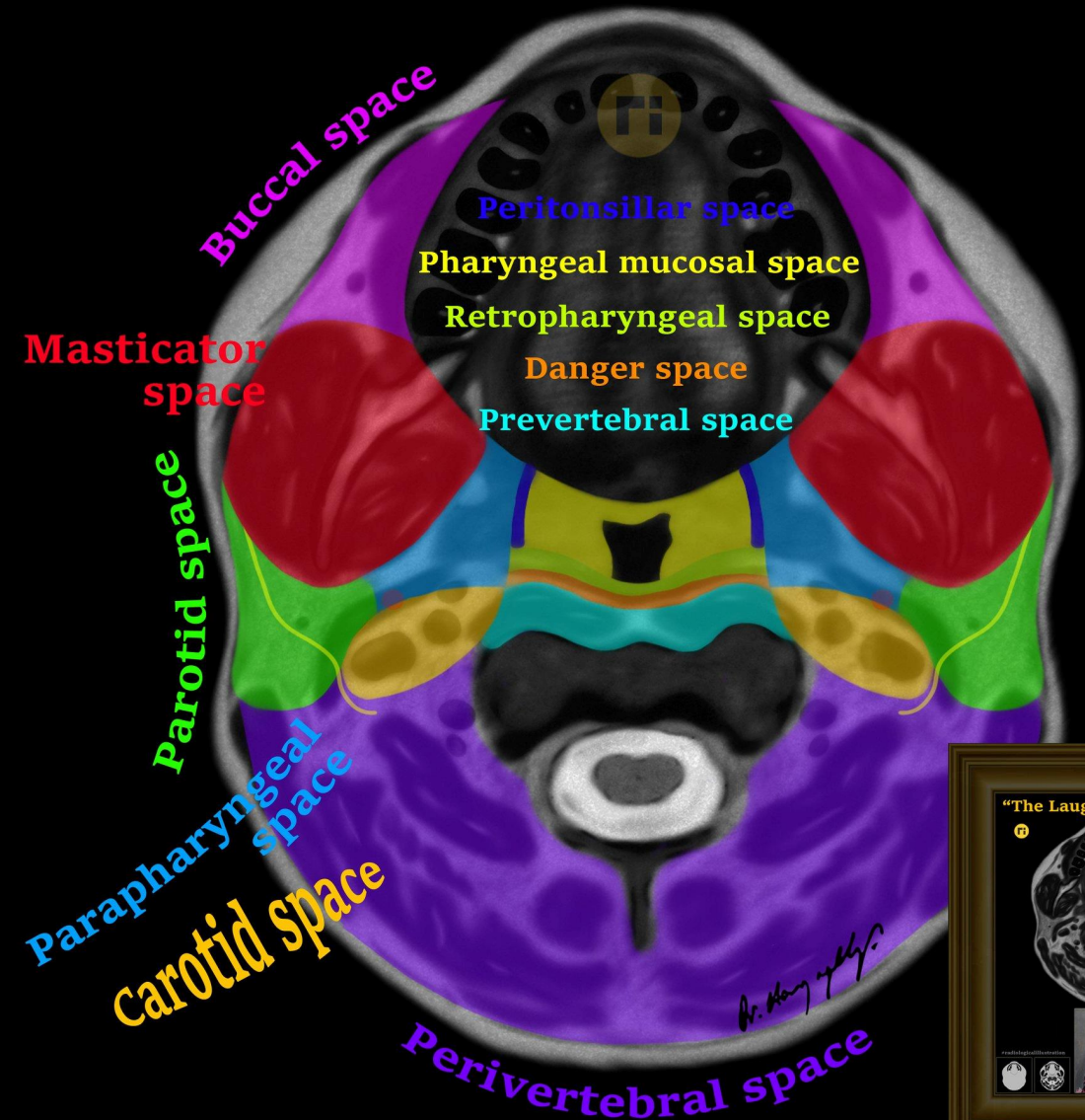

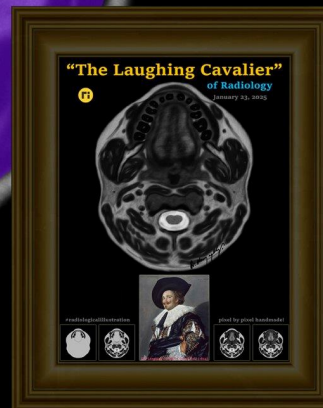

Spaces of the Head and Neck

