

Oral cavity

Oral Cavity

- Lip
- Buccal mucosa
- Alveolar ridges
- Retromolar trigone
- Floor of mouth
- Hard palate
- Anterior 2/3 of (oral) tongue

□:□ |

Anatomy

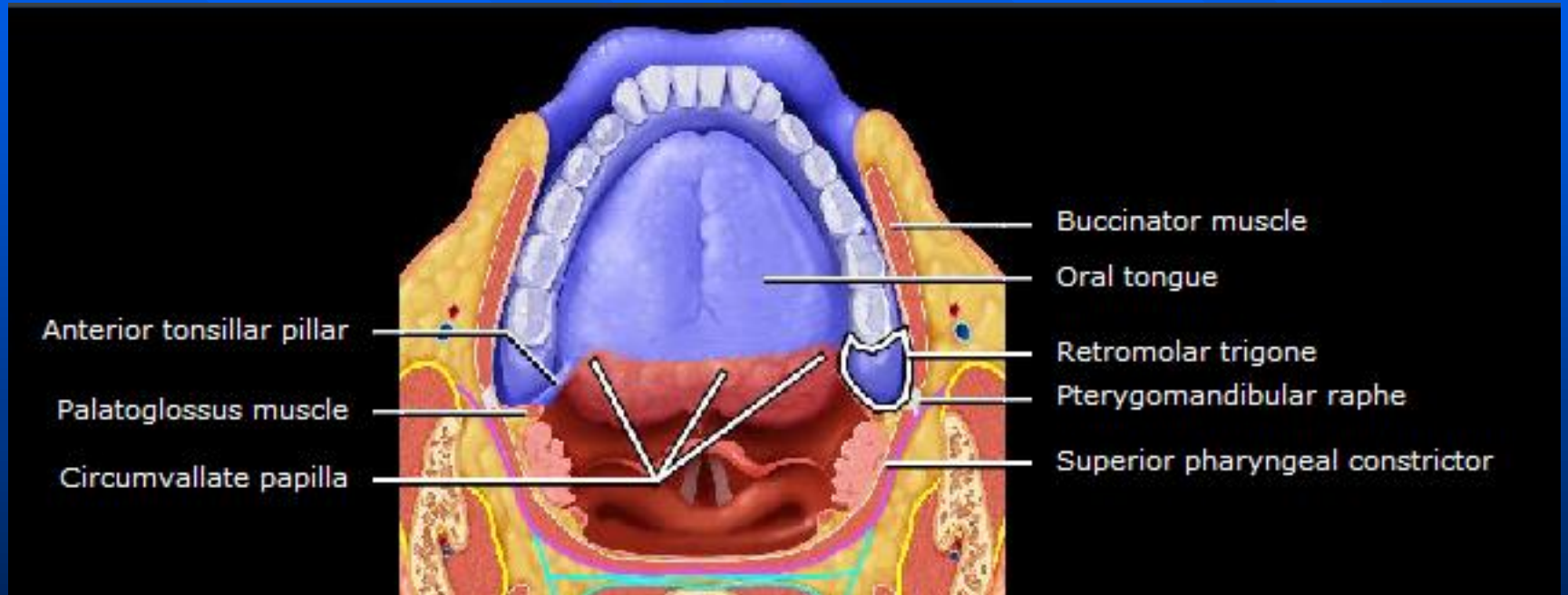

Anatomy



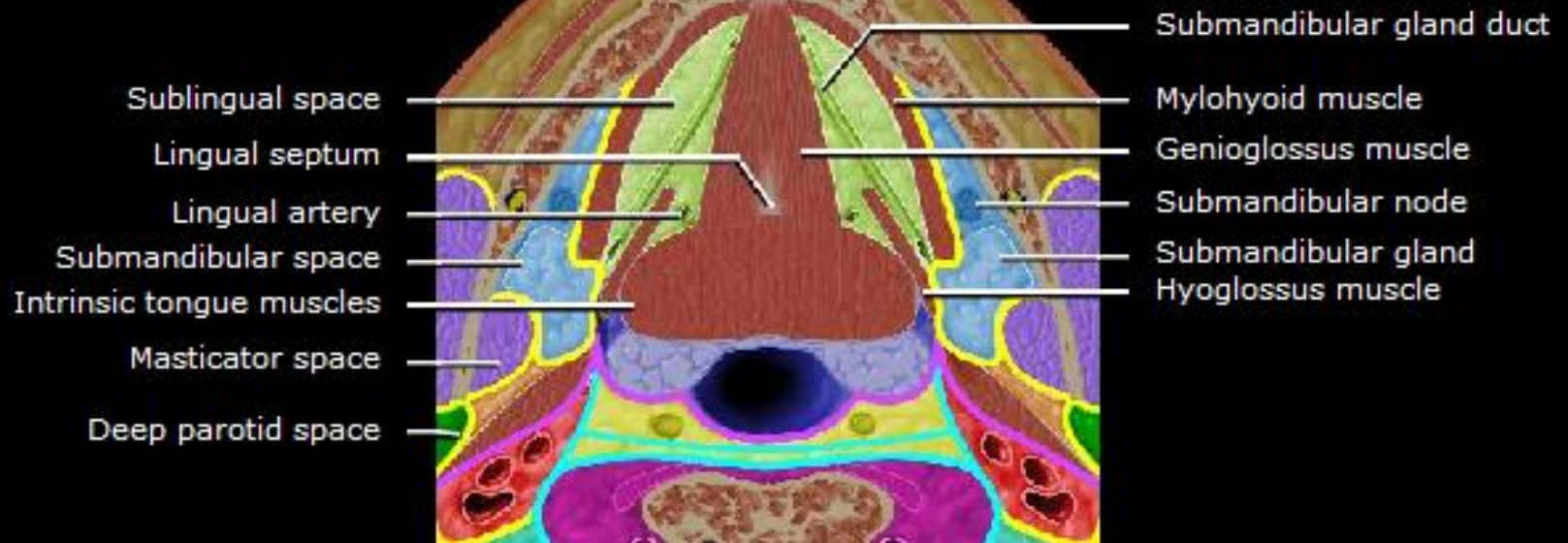

Anatomy



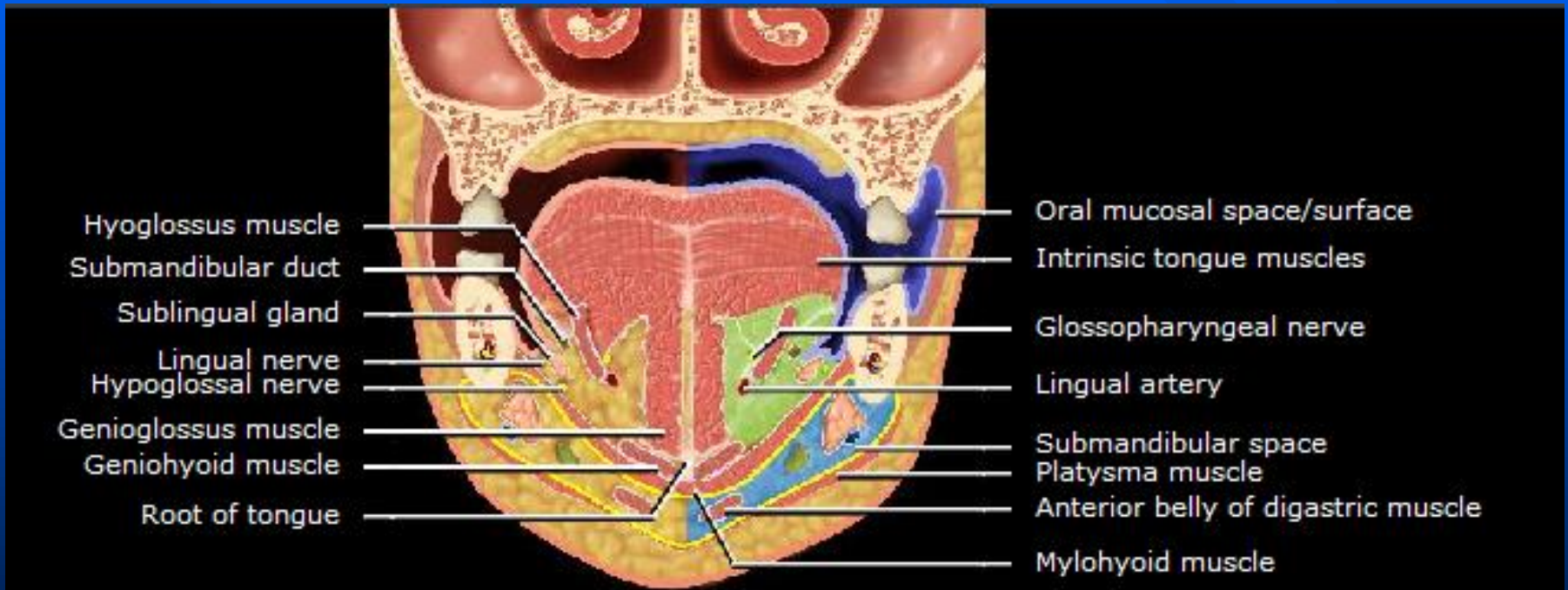

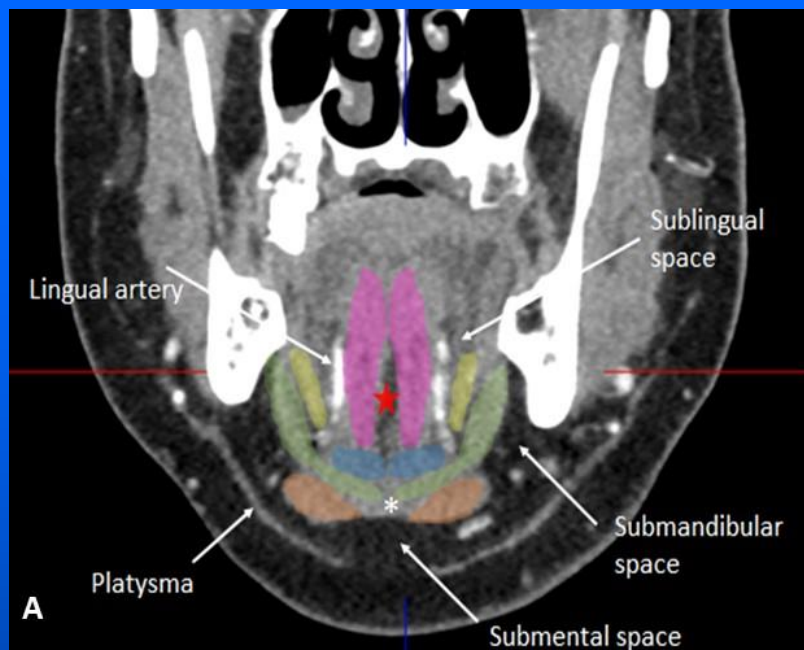

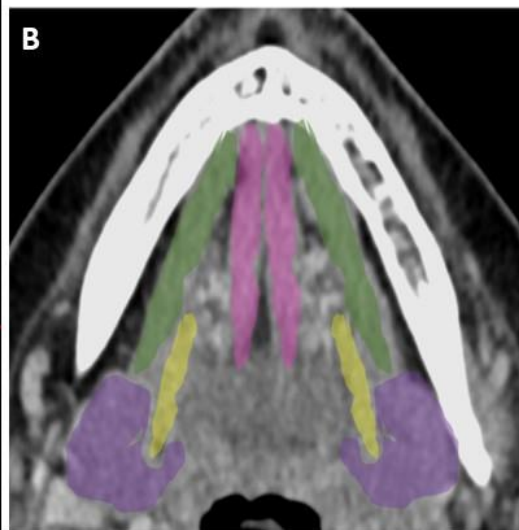

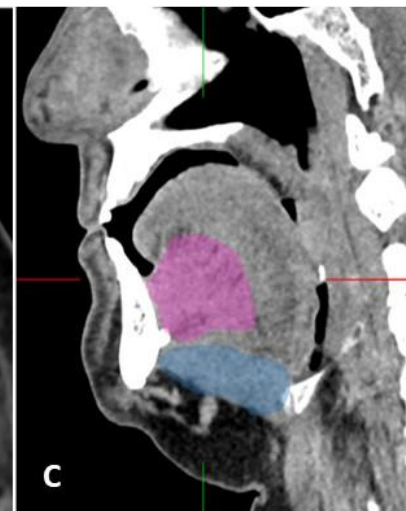

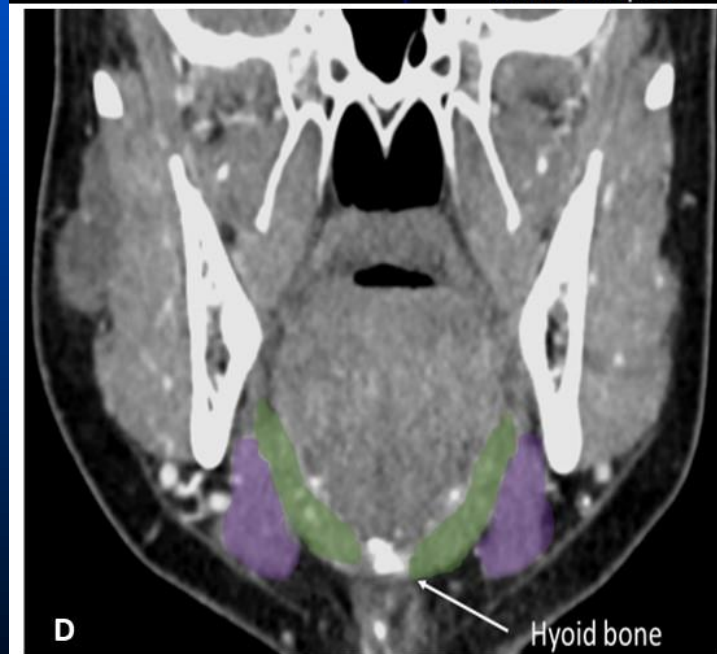

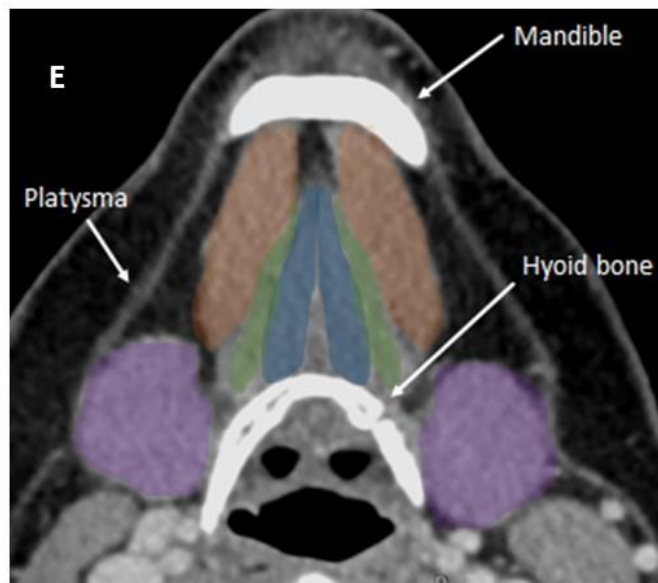

1. Mylohyoid muscles
2. Genioglossus muscles
3. Geniohyoid muscles
4. Anterior bellies of digastric muscles
5. Hyoglossus muscles
6. Submandibular gland

Median fibrous raphe (*)

Lingual fatty septum (★)

Anatomy



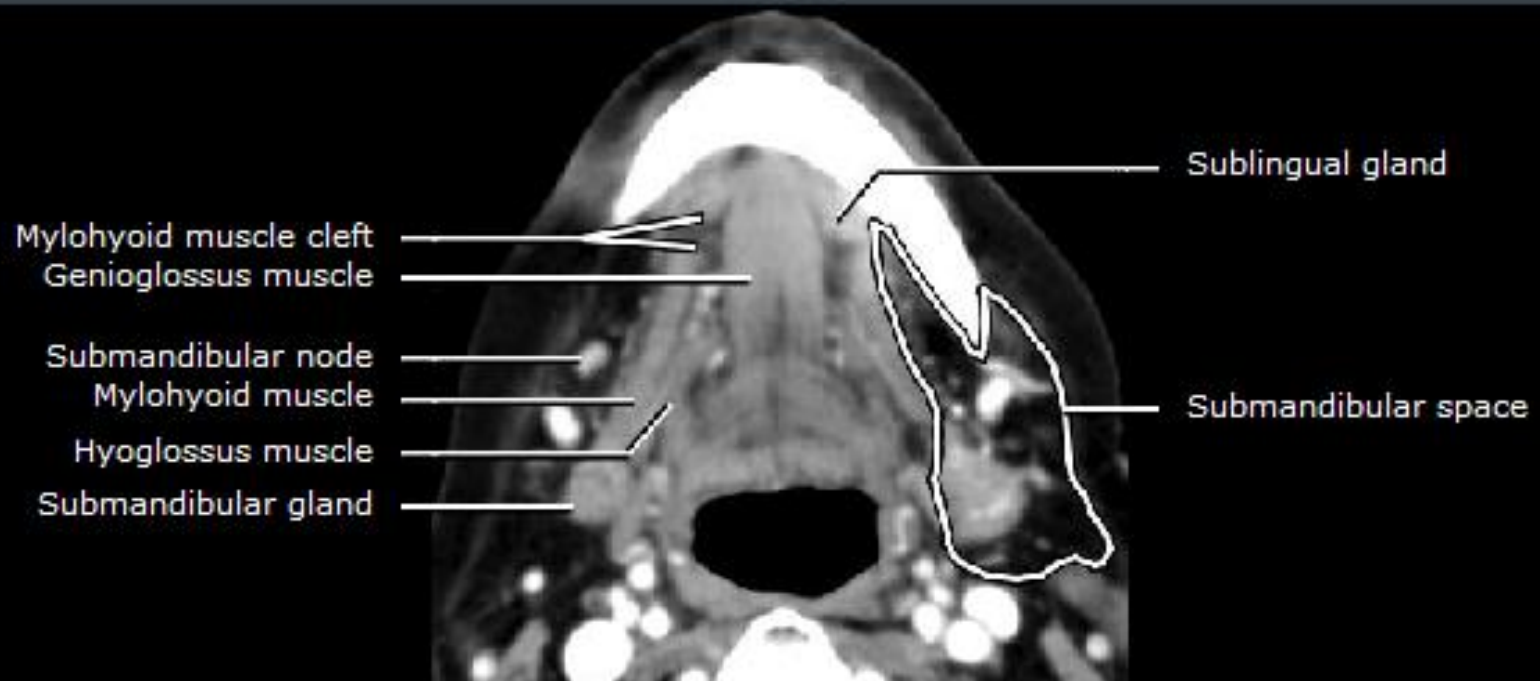

Anatomy



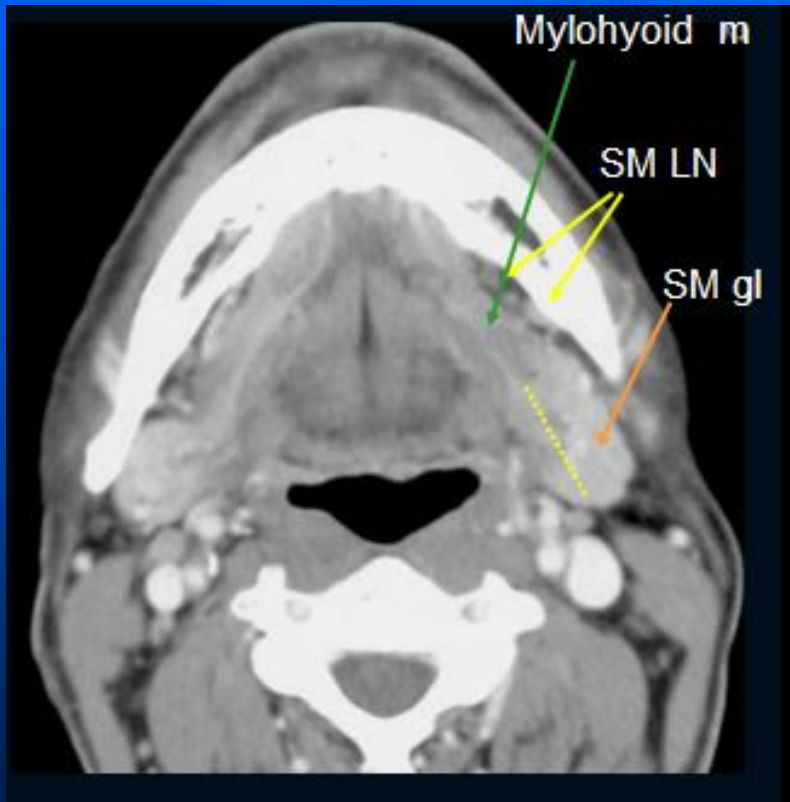

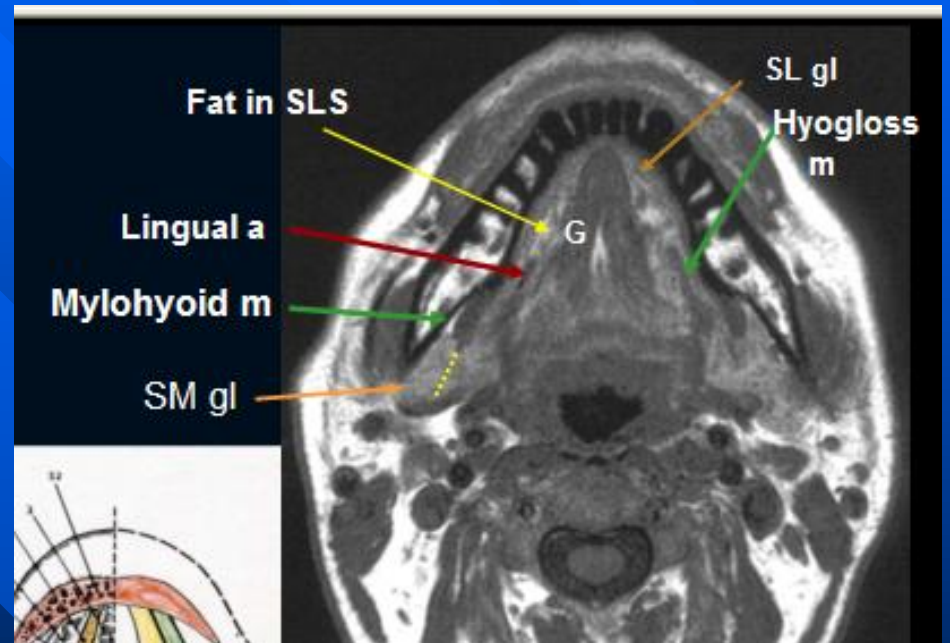

Anatomy



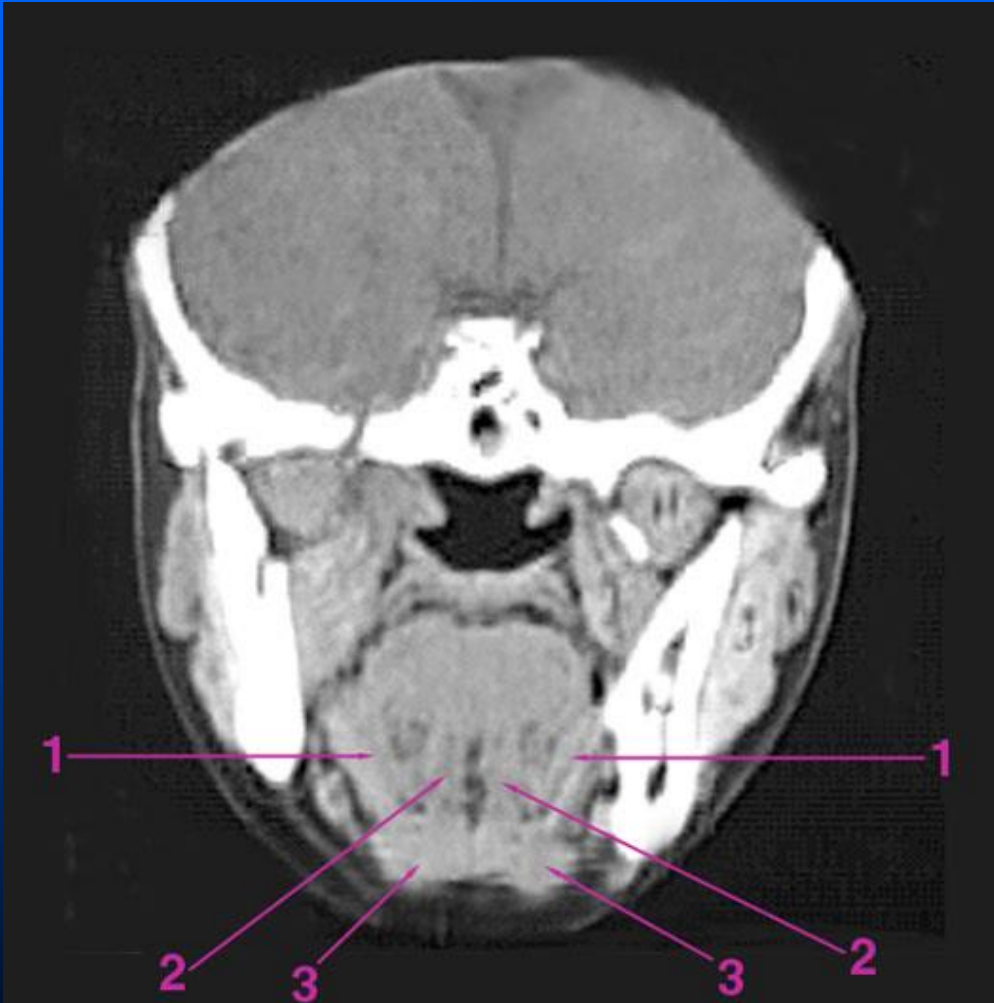

1. Mylohyoid muscle
2. Genioglossus muscle
3. Digastric muscle