Spontaneous Subperiosteal Hematomas

- Most commonly from direct trauma
- Also from increased central vascular congestion following valsalva, weightlifting, emesis, or scuba diving.
- Rare cause of spontaneous proptosis

Spontaneous Subperiosteal Hematomas

Spontaneous Subperiosteal Hematomas



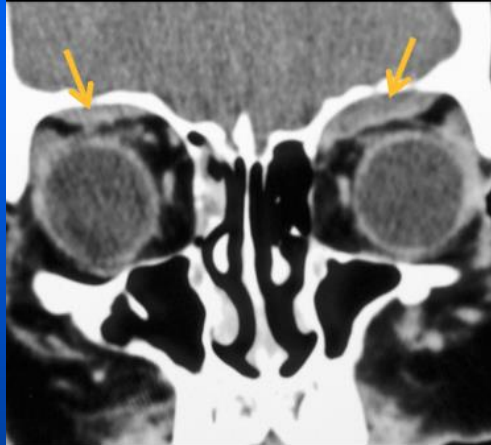

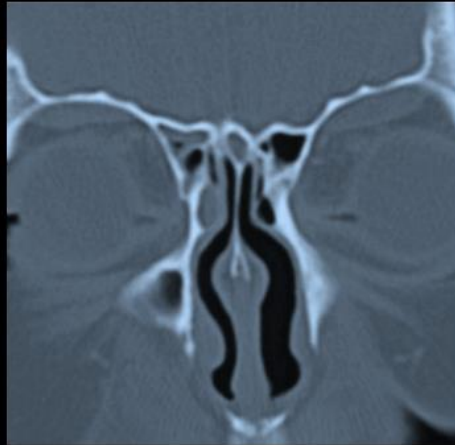

Follow-up



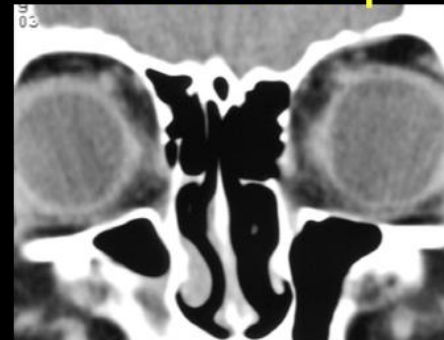

Extreme Weight Lifting!



Spontaneous Subperiosteal Hematomas

