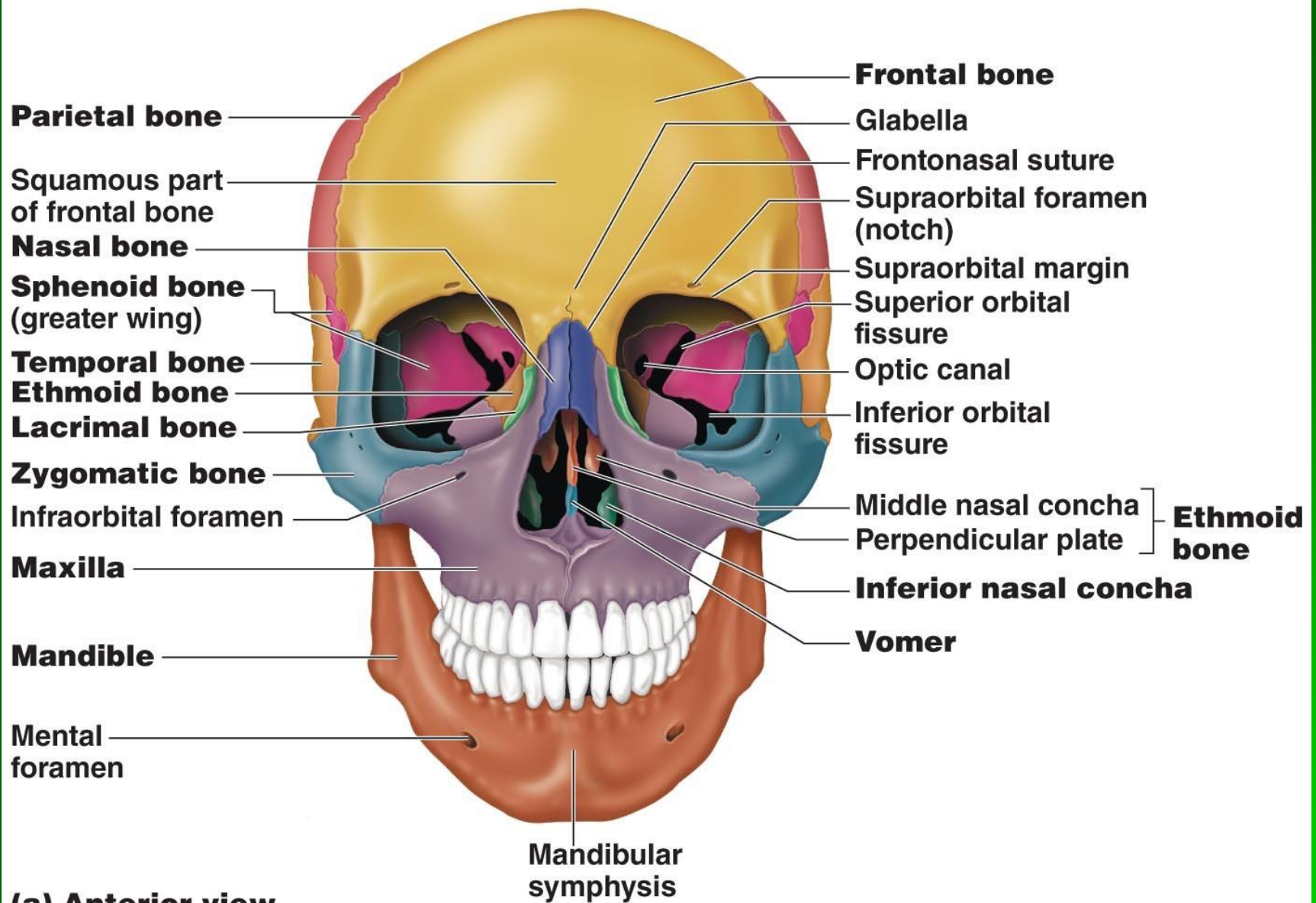
The skull in lateral view

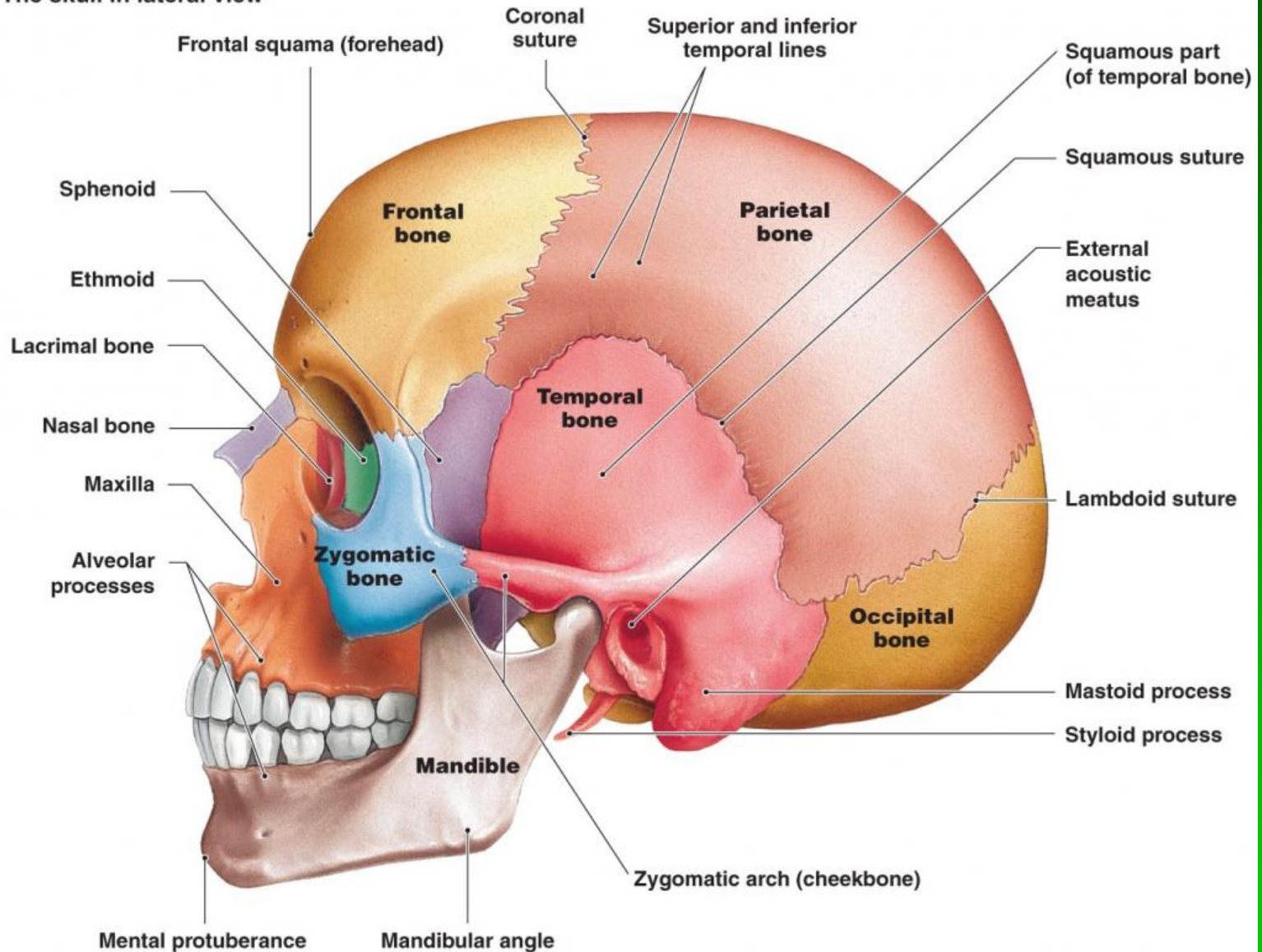

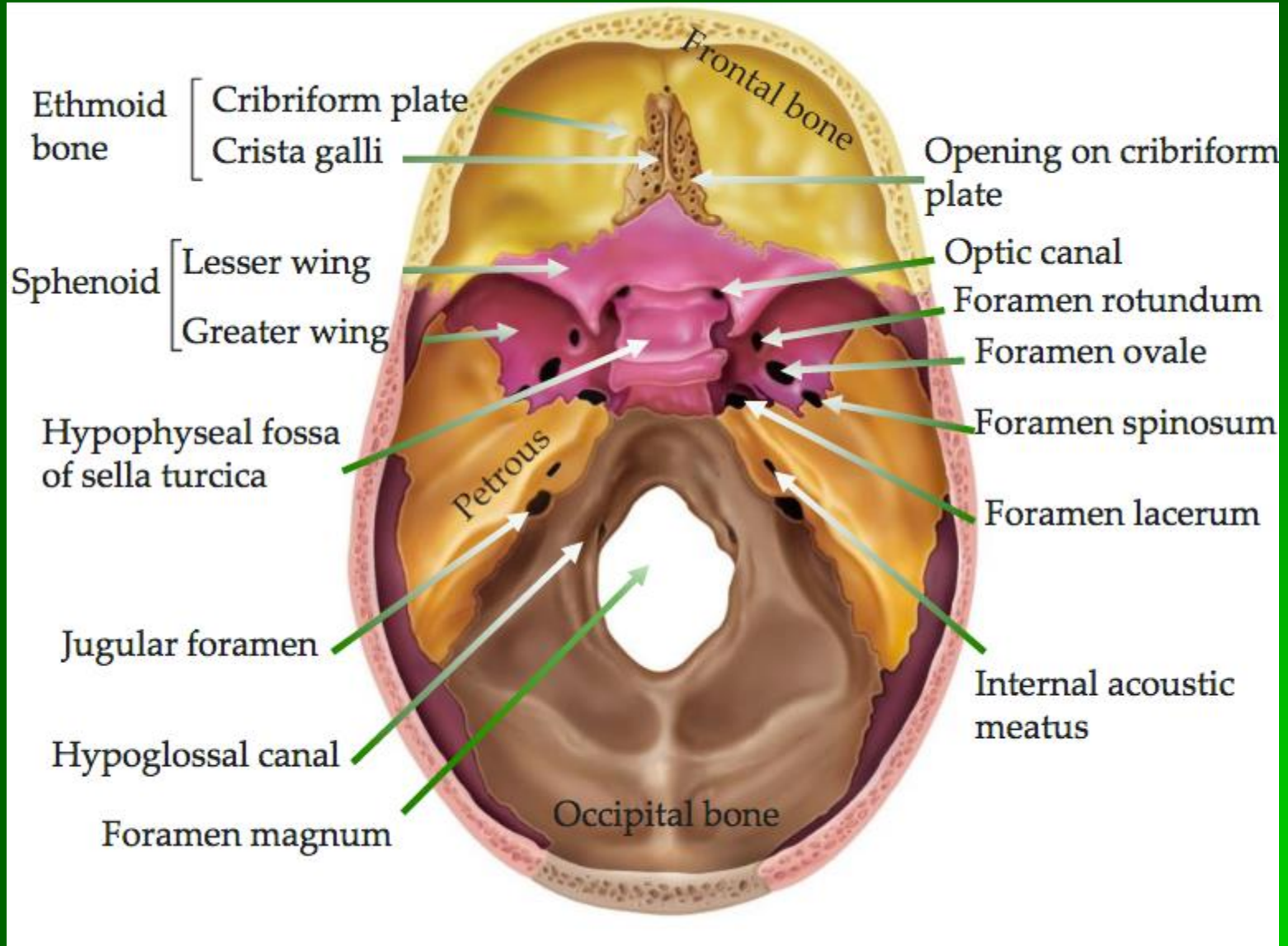

Skull
Midsagittal Section



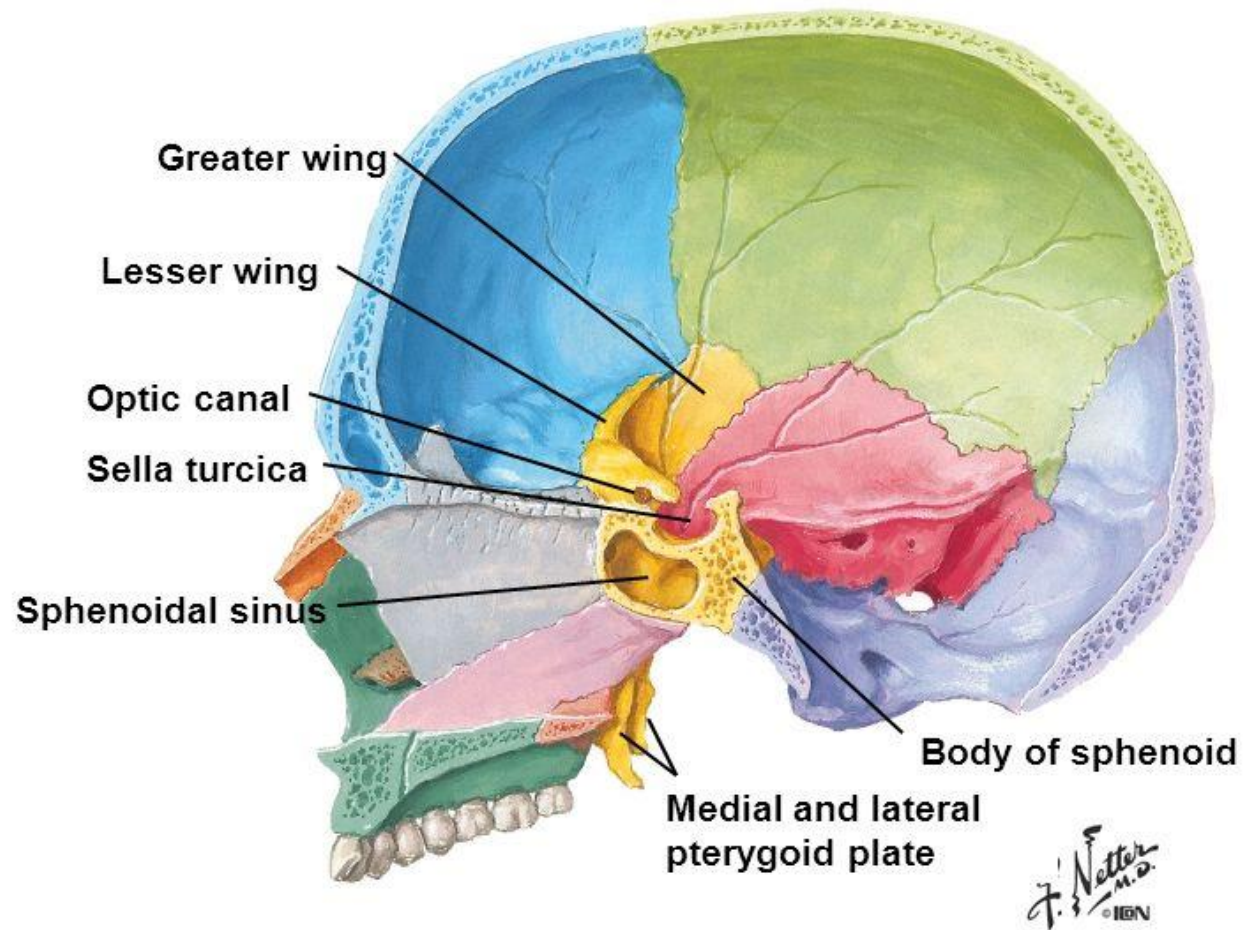

SUTURES OF THE SKULL BASE



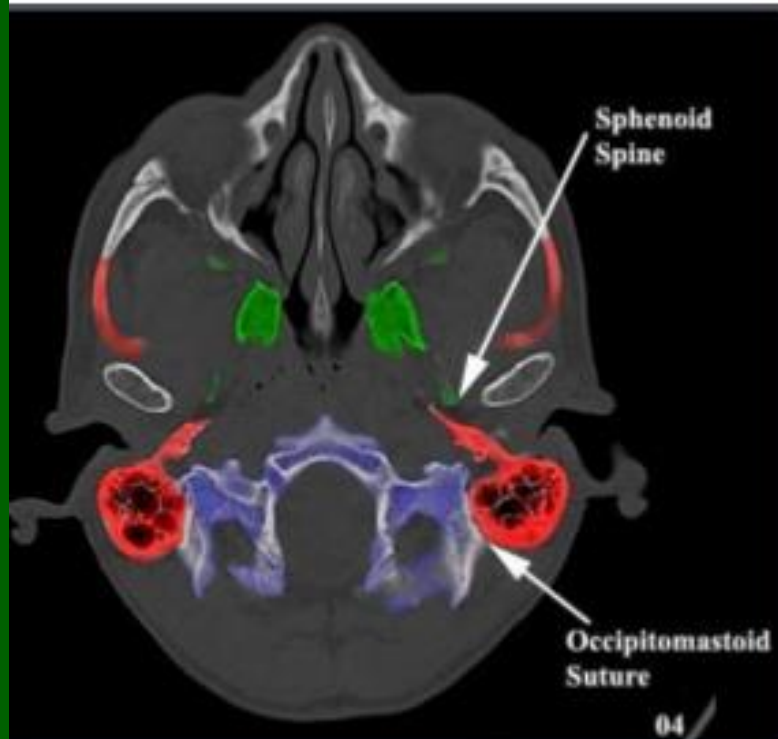

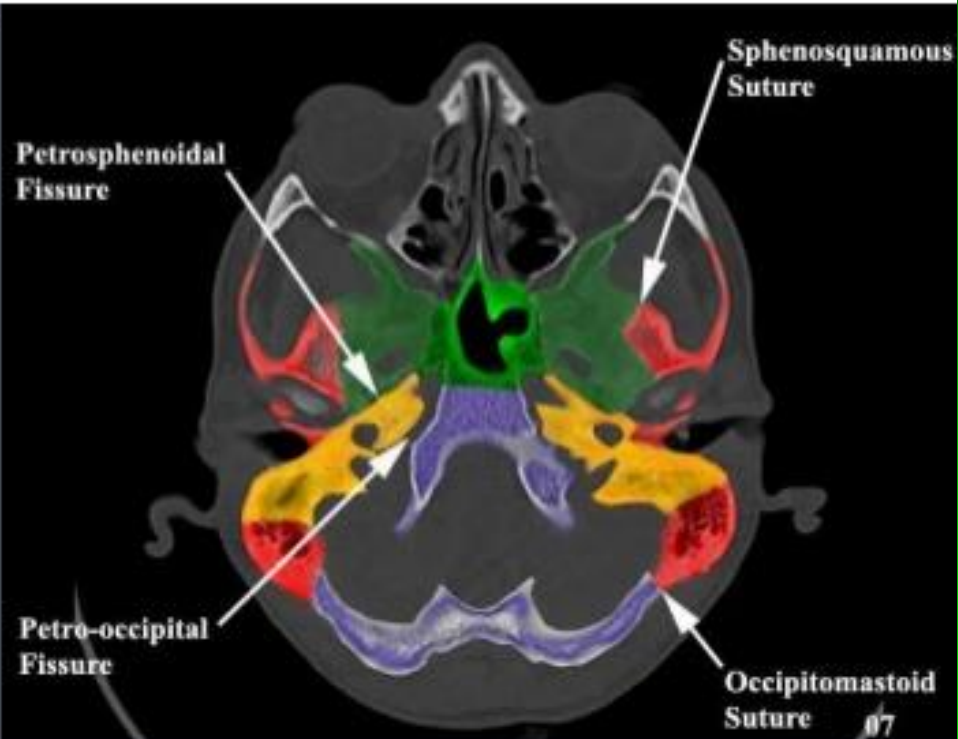

Anatomy



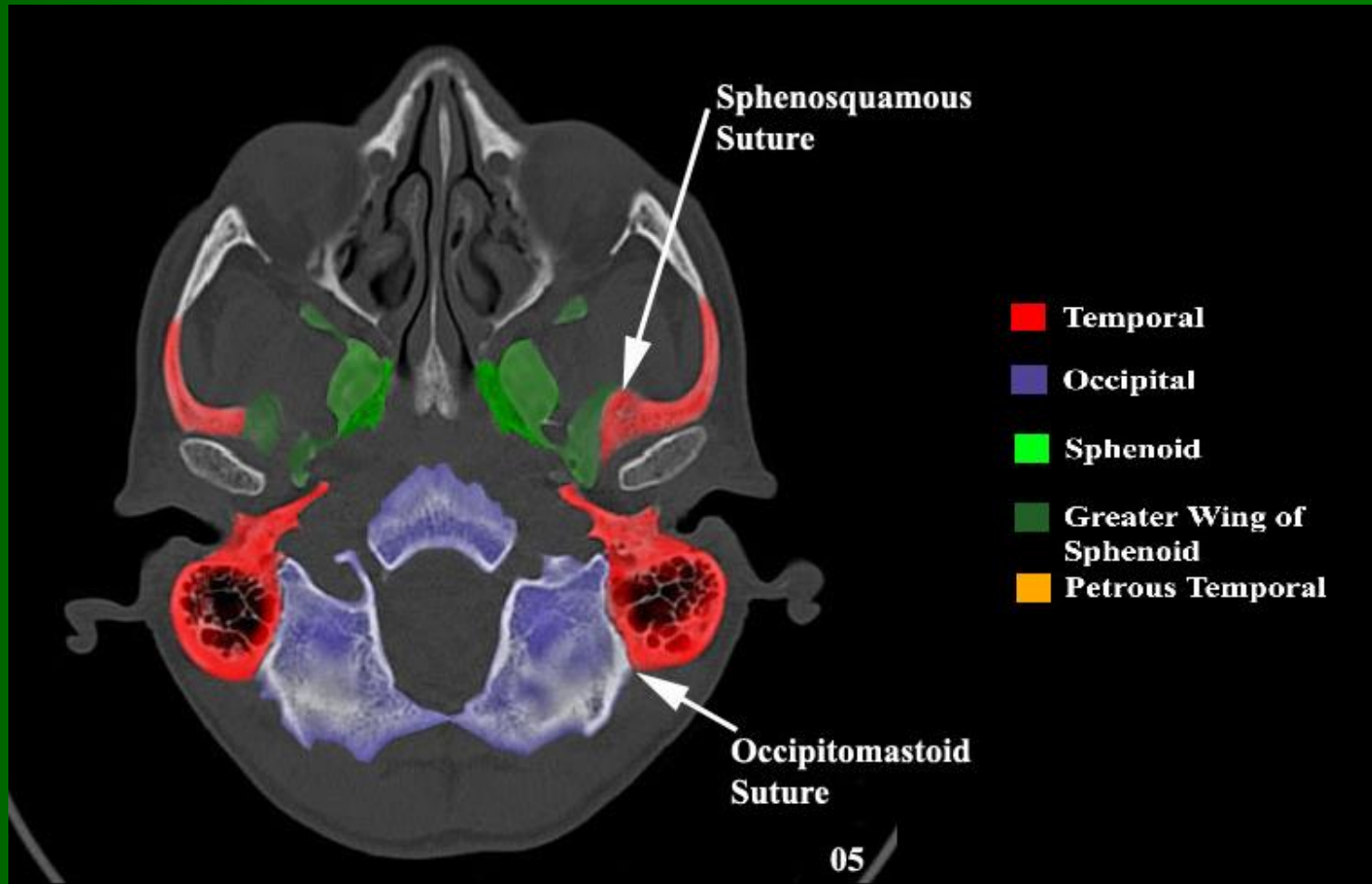

Anatomy



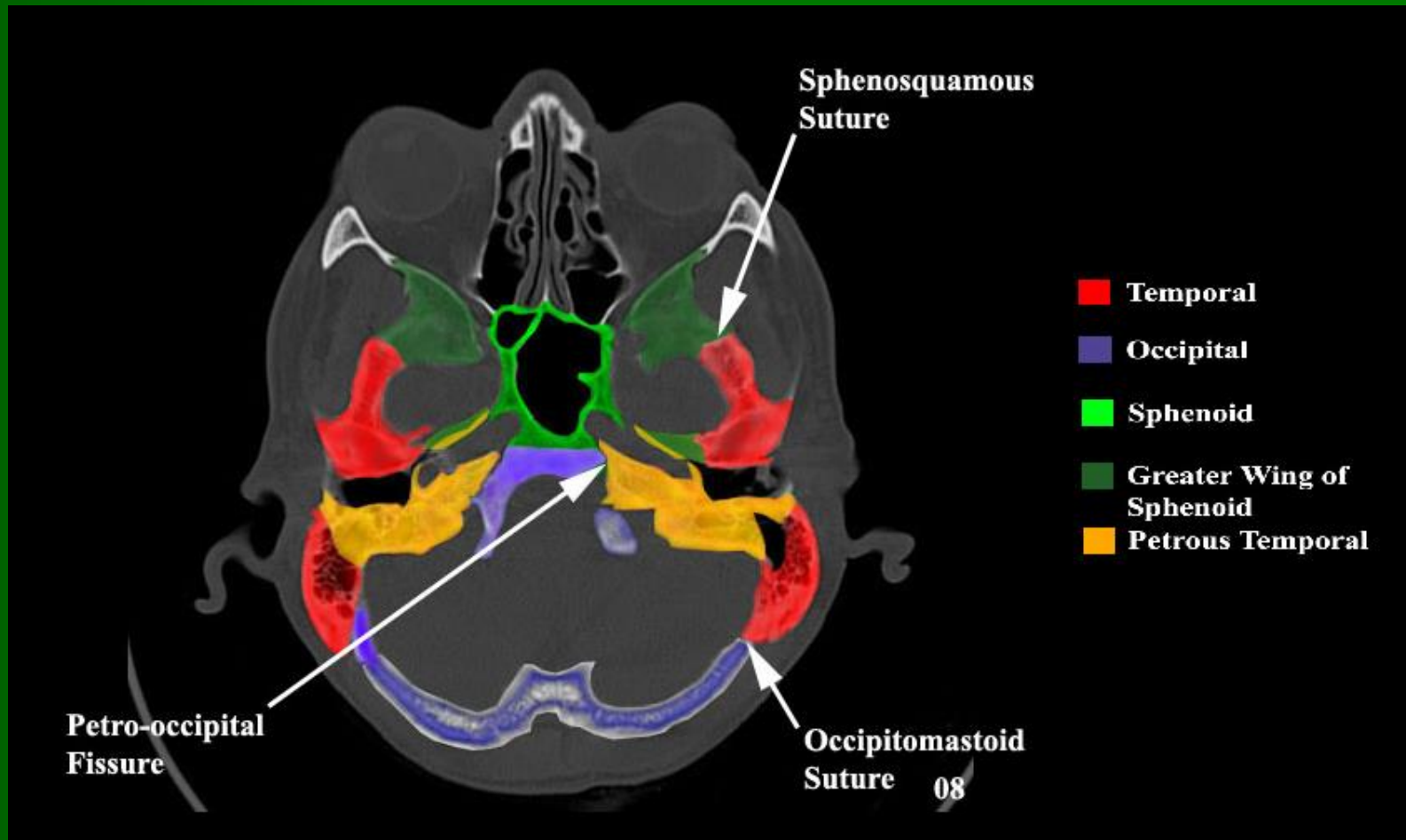

Anatomy

