M. St-Amant



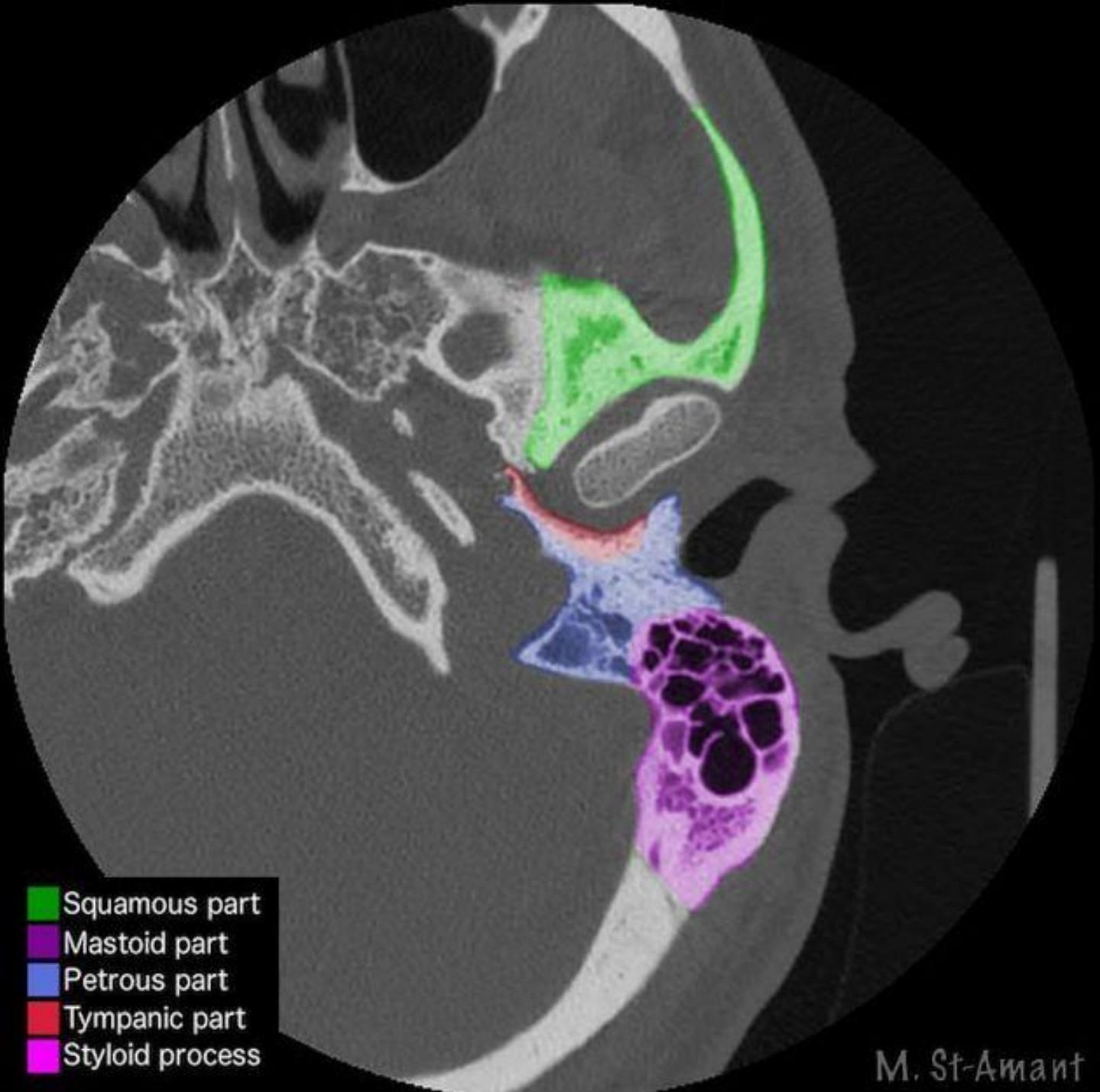

- Squamous part
- Mastoid part
- Petrous part
- Tympanic part
- Styloid process

M. St-Amant



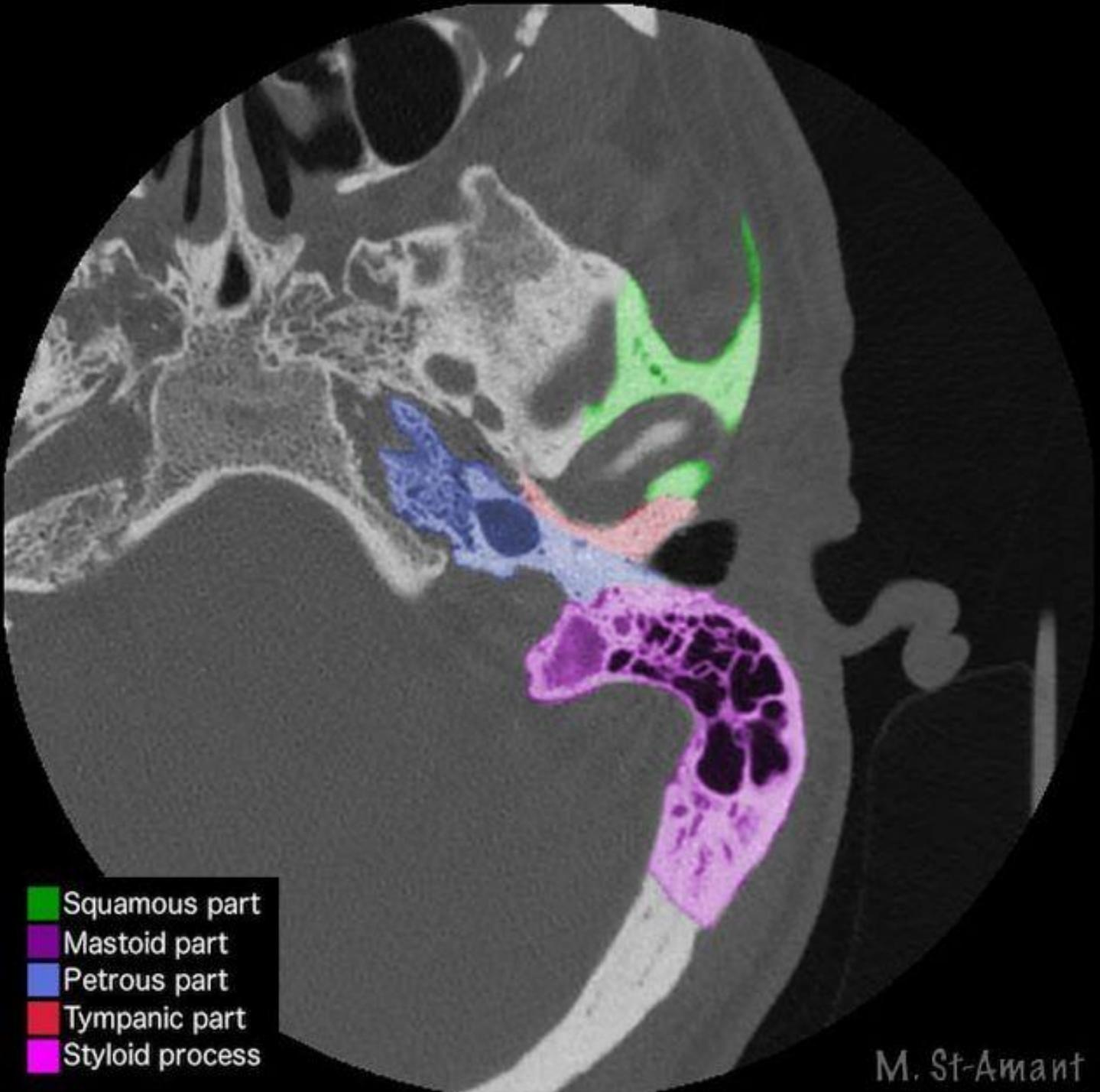

- Squamous part
- Mastoid part
- Petrous part
- Tympanic part
- Styloid process

M. St-Amant



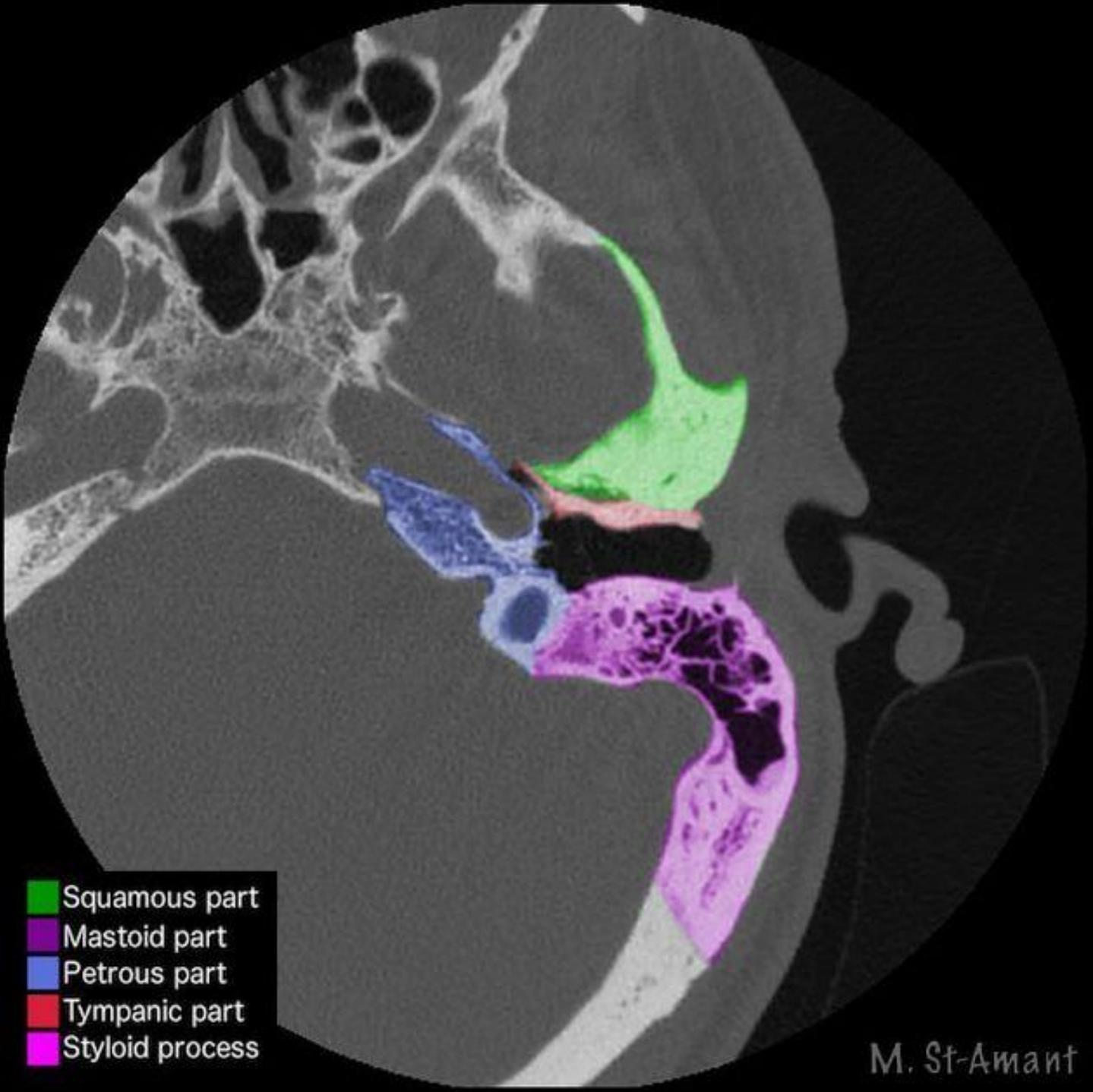

- Squamous part
- Mastoid part
- Petrous part
- Tympanic part
- Styloid process

M. St-Amant



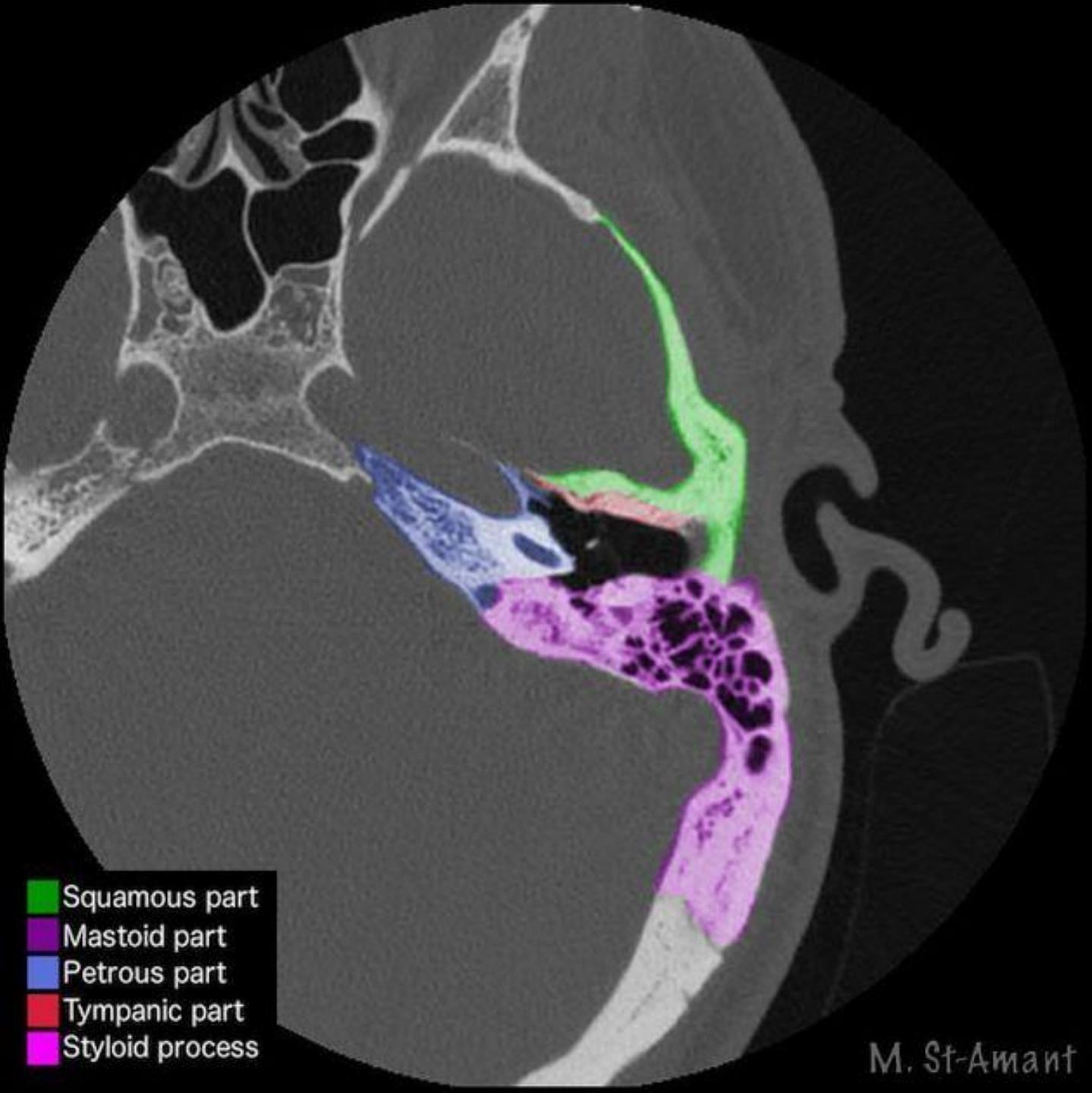

- [Green square] Squamous part
- [Purple square] Mastoid part
- [Blue square] Petrous part
- [Red square] Tympanic part
- [Pink square] Styloid process

M. St-Amant



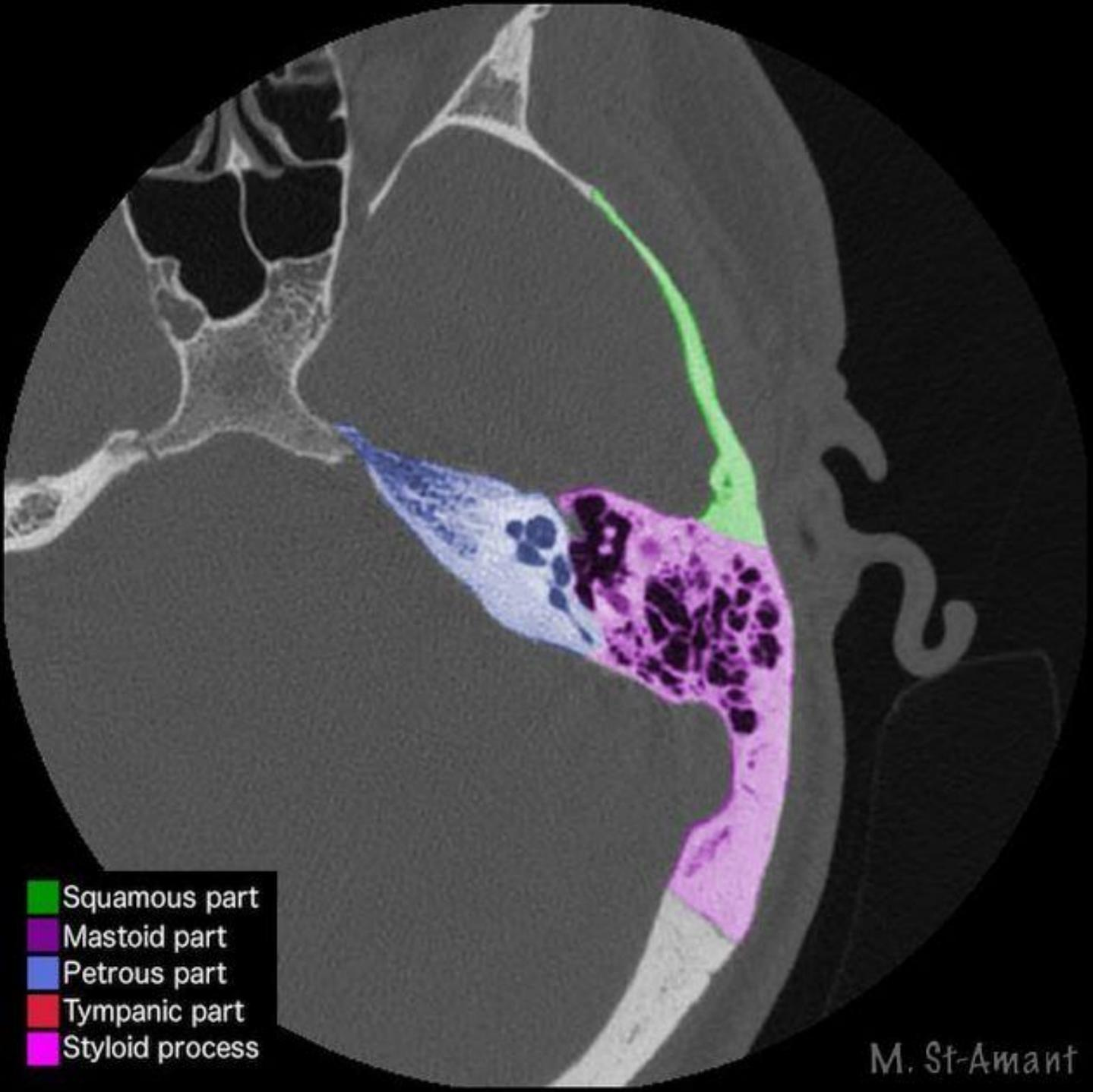

- Squamous part
- Mastoid part
- Petrous part
- Tympanic part
- Styloid process

M. St-Amant

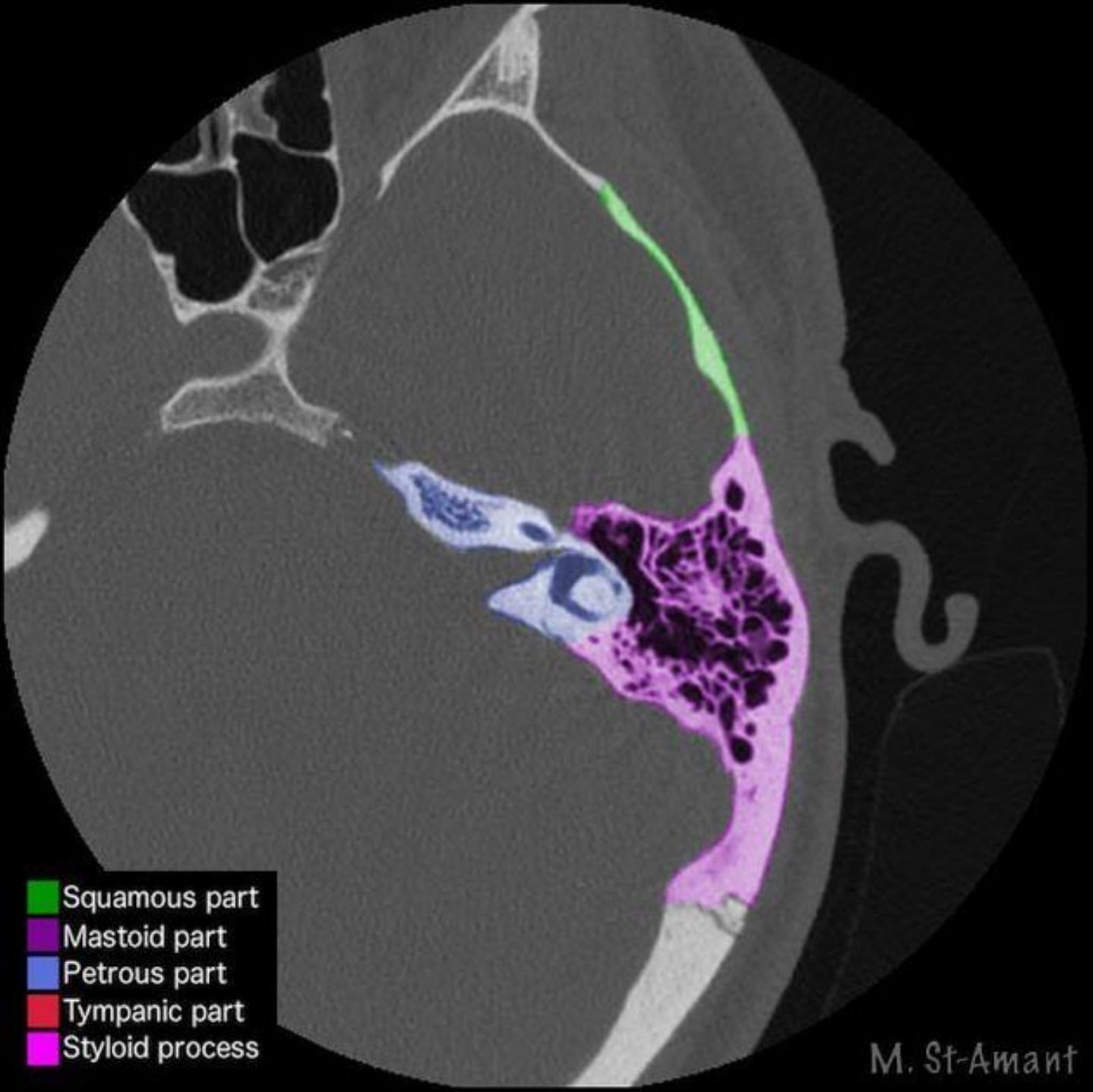

- Squamous part
- Mastoid part
- Petrous part
- Tympanic part
- Styloid process

M. St-Amant



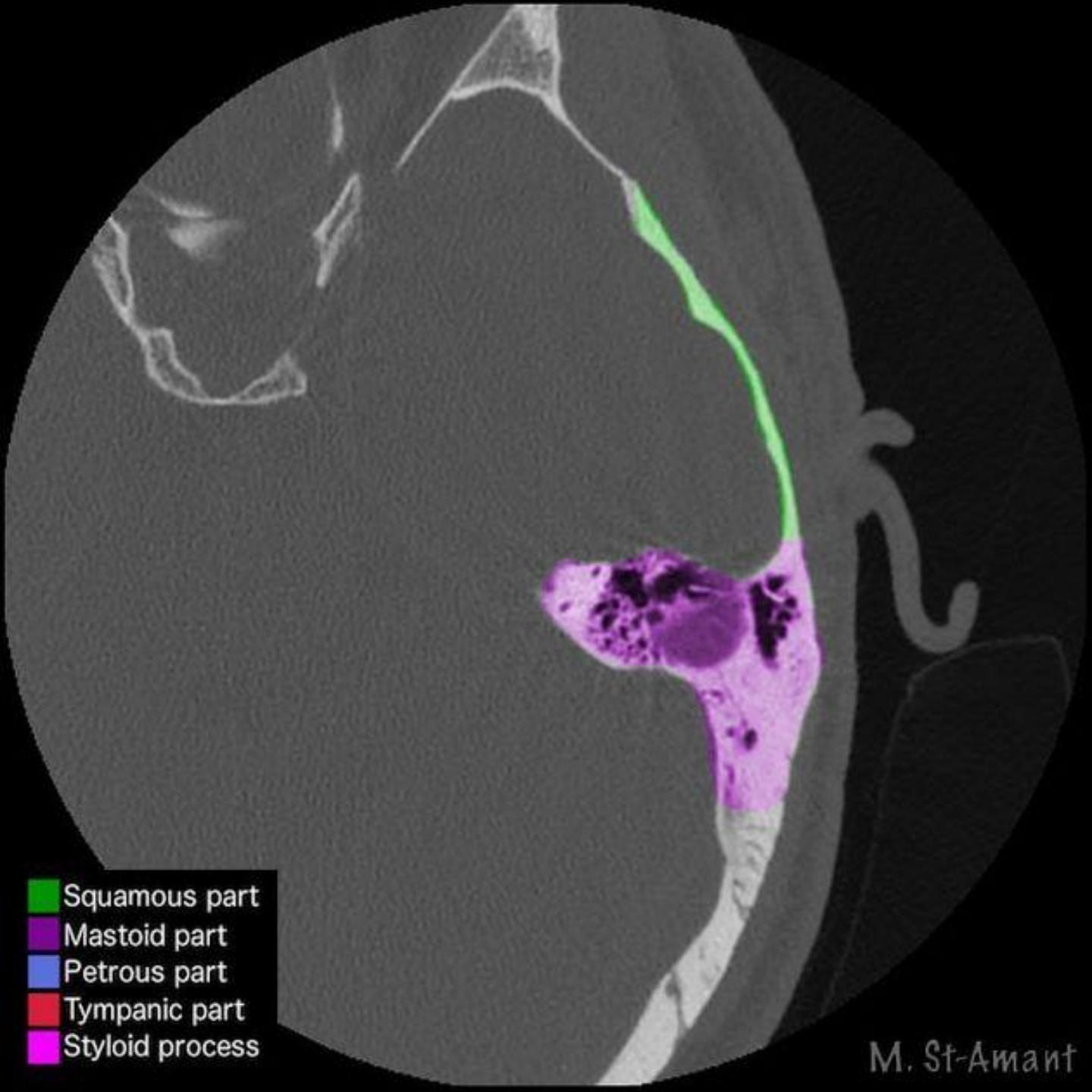

- Squamous part
- Mastoid part
- Petrous part
- Tympanic part
- Styloid process



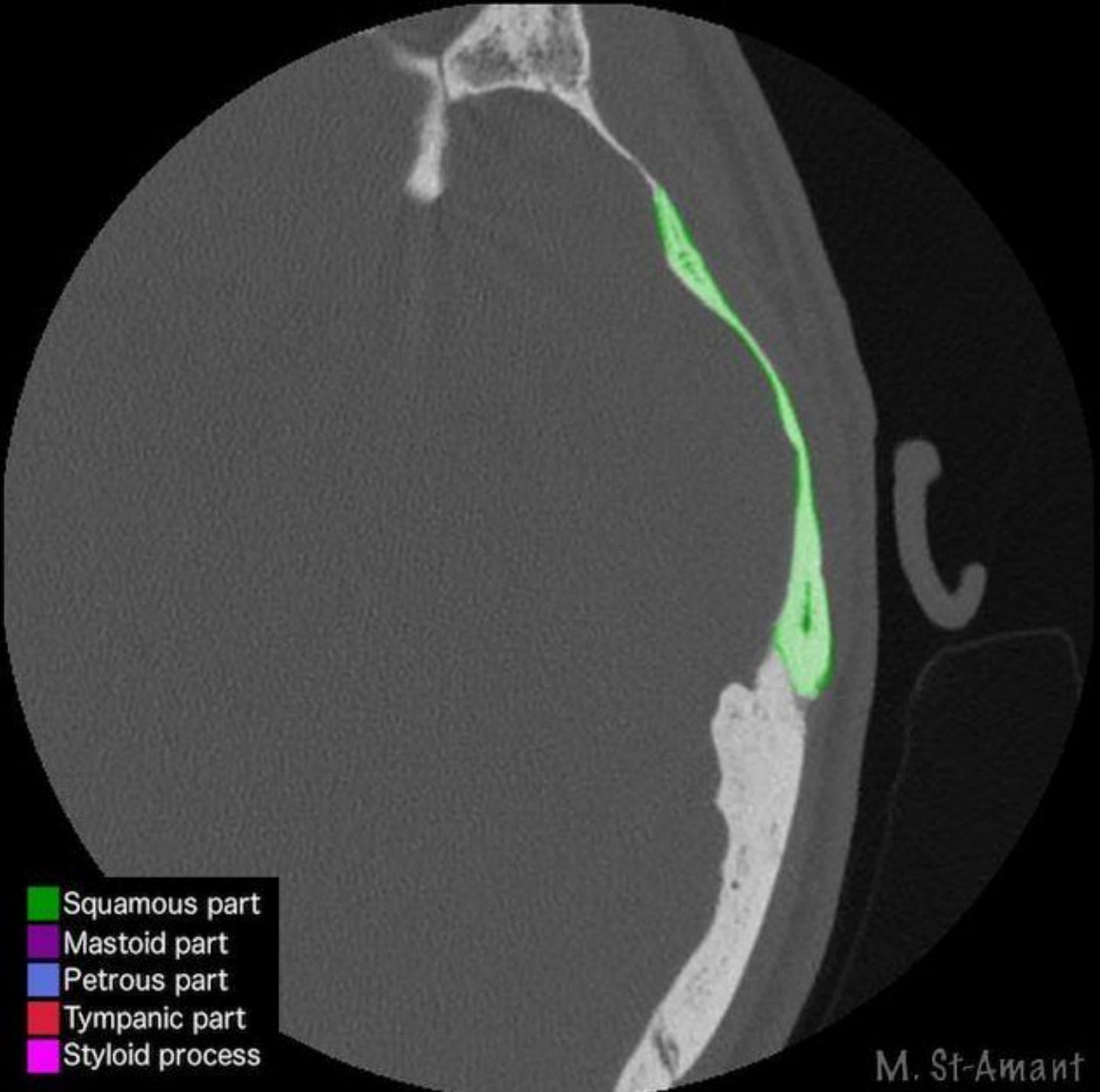

- Squamous part
- Mastoid part
- Petrous part
- Tympanic part
- Styloid process

M. St-Amant