Aberrant internal Left carotid artery



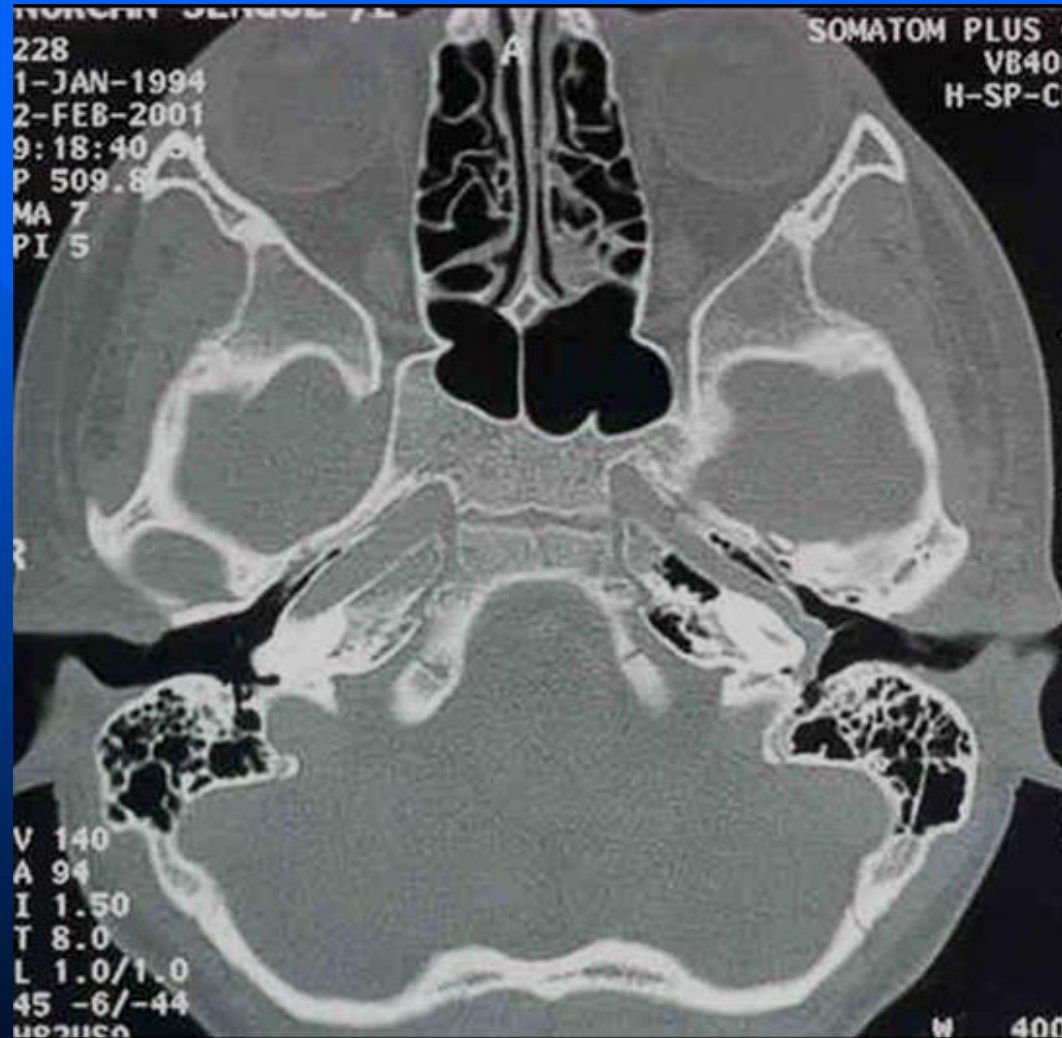

Aberrant and dehiscent left internal carotid artery



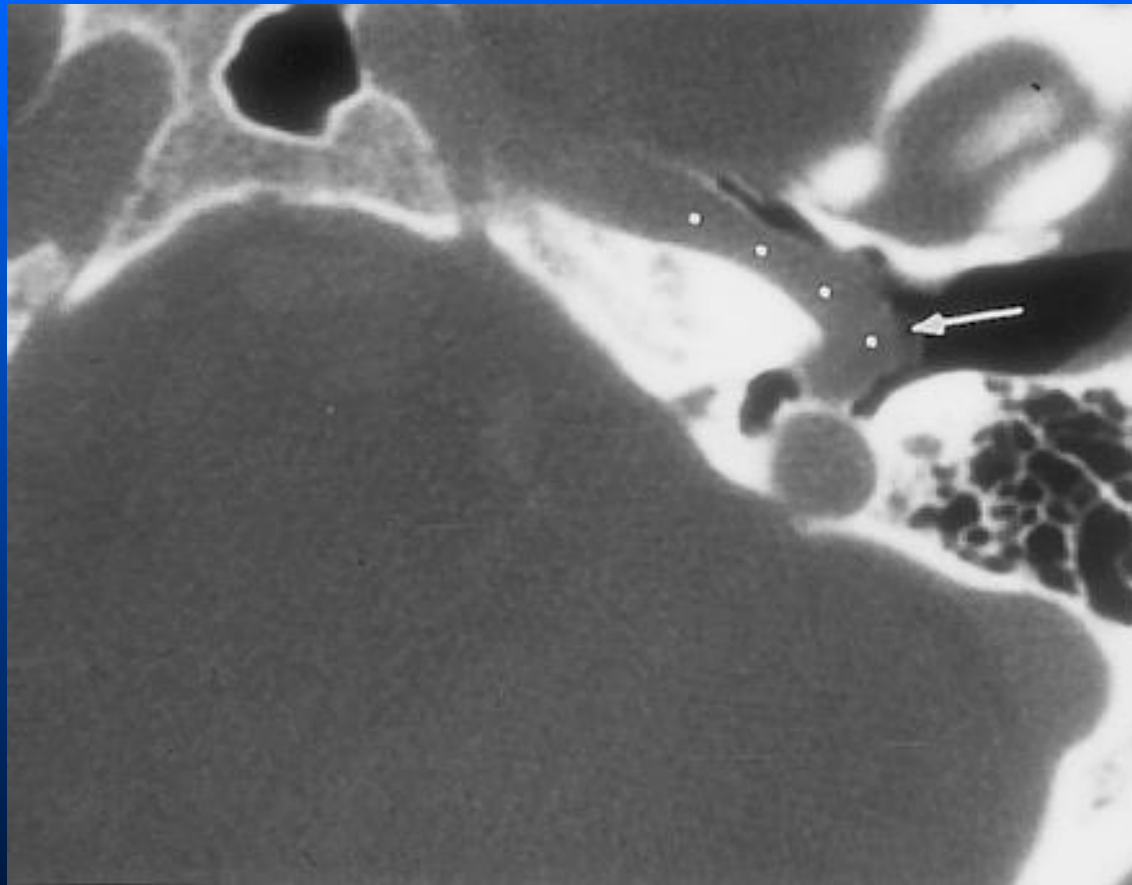

Aberrant ICA



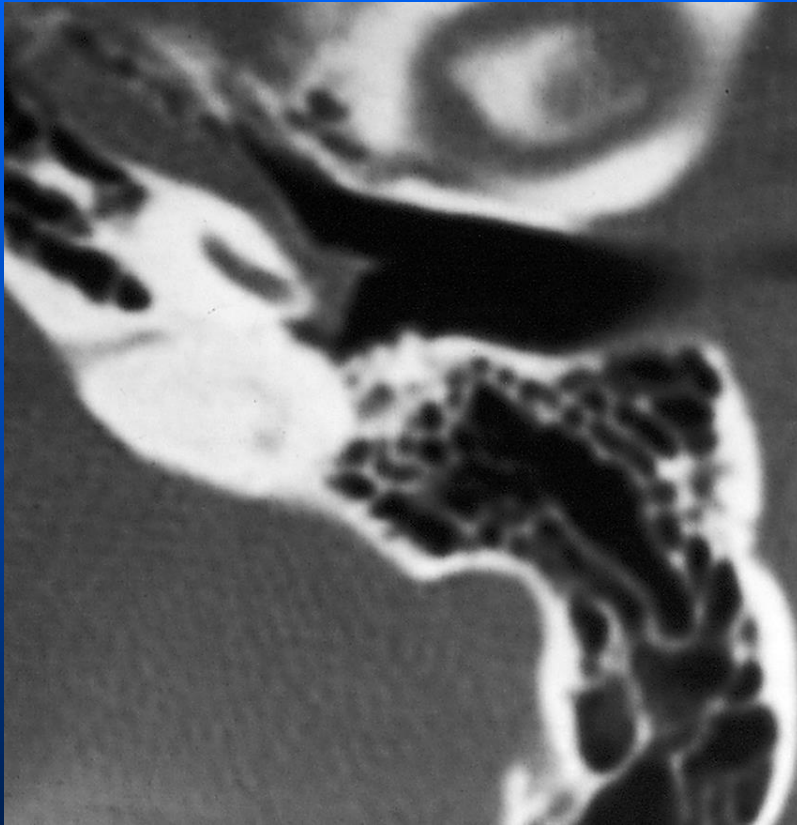

■ Pulsatile tinnitus,
vascular ME mass

■ Diff. Dx

- Glomus tympanicum
- High-riding jugular
- (Cholesteatoma)