External Auditory Canal Atresia

- **Microtia** – small, malformed pinna
 - Status of pinna parallels severity of middle ear abnormalities
- **Atresia** of external auditory canal







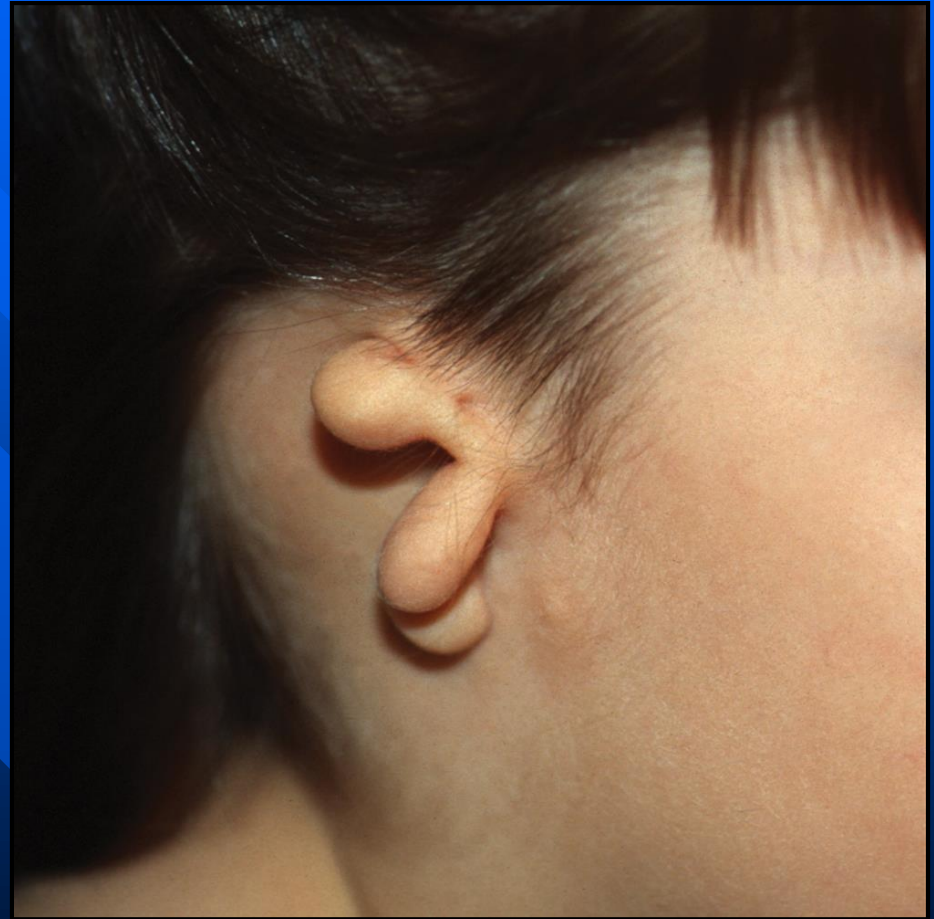

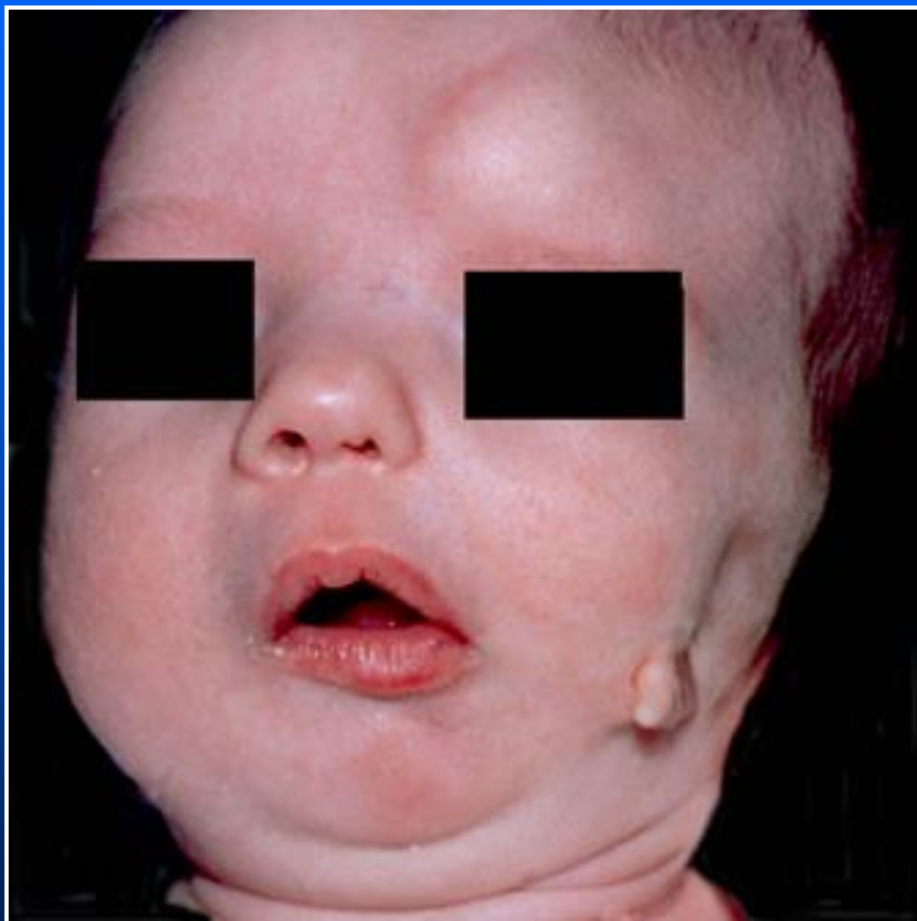

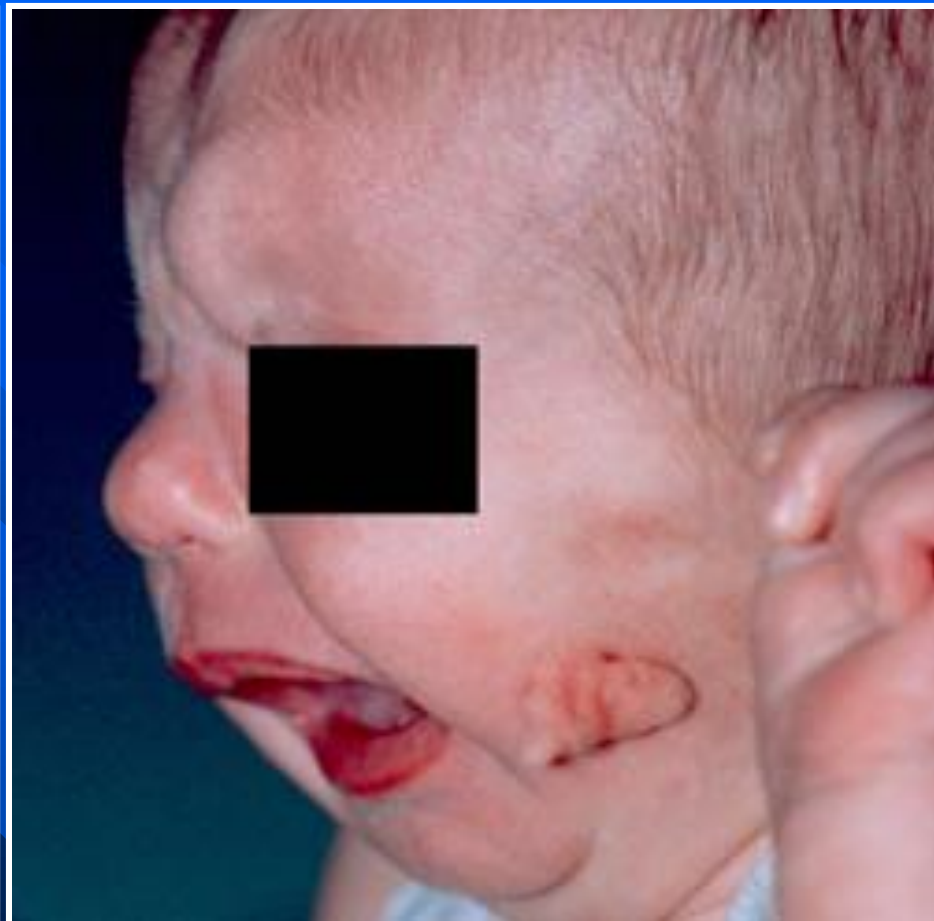

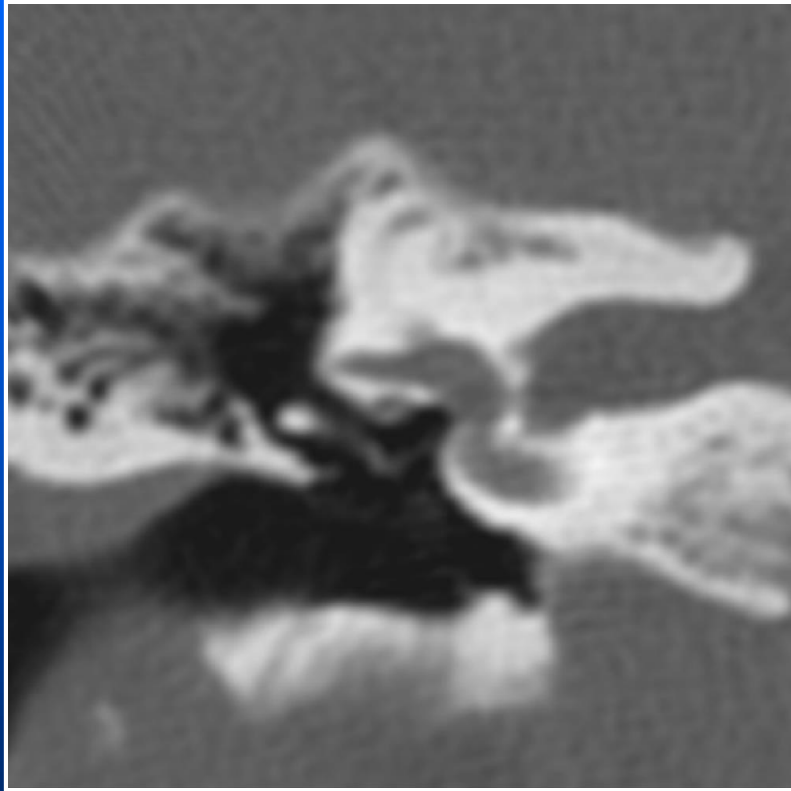

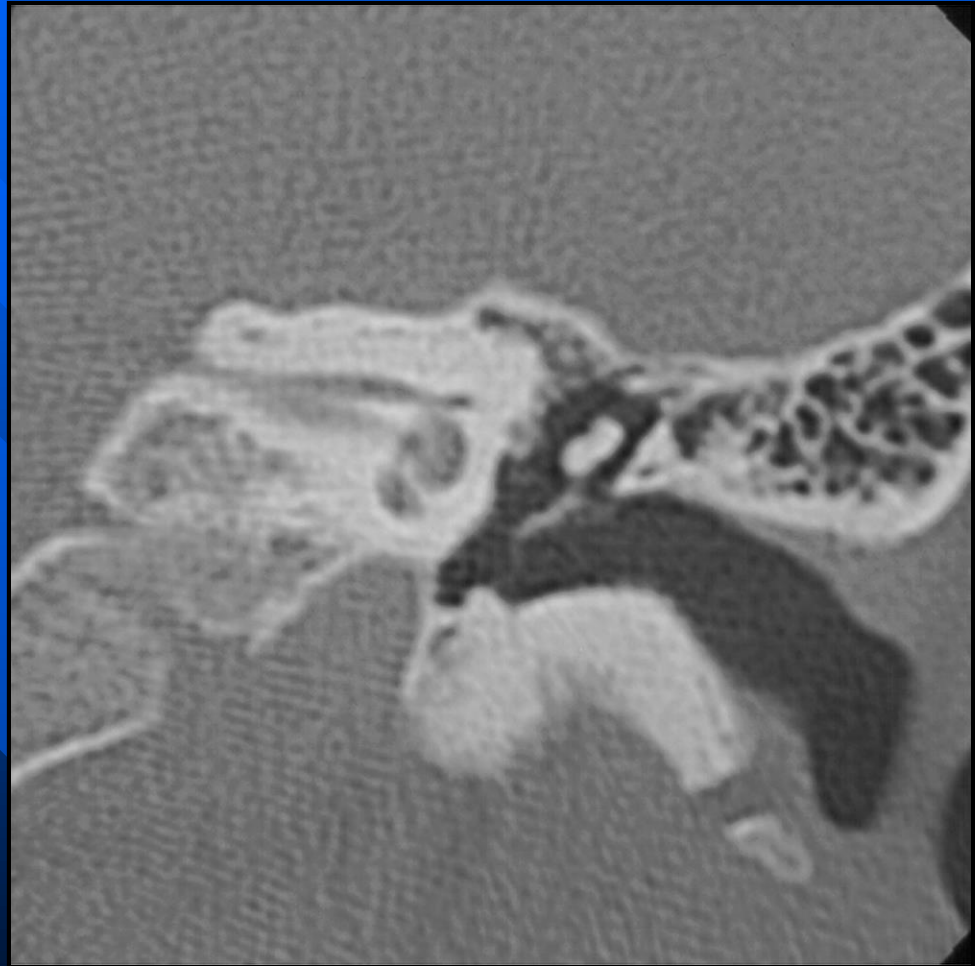

External Auditory Canal Atresia - Very Mild



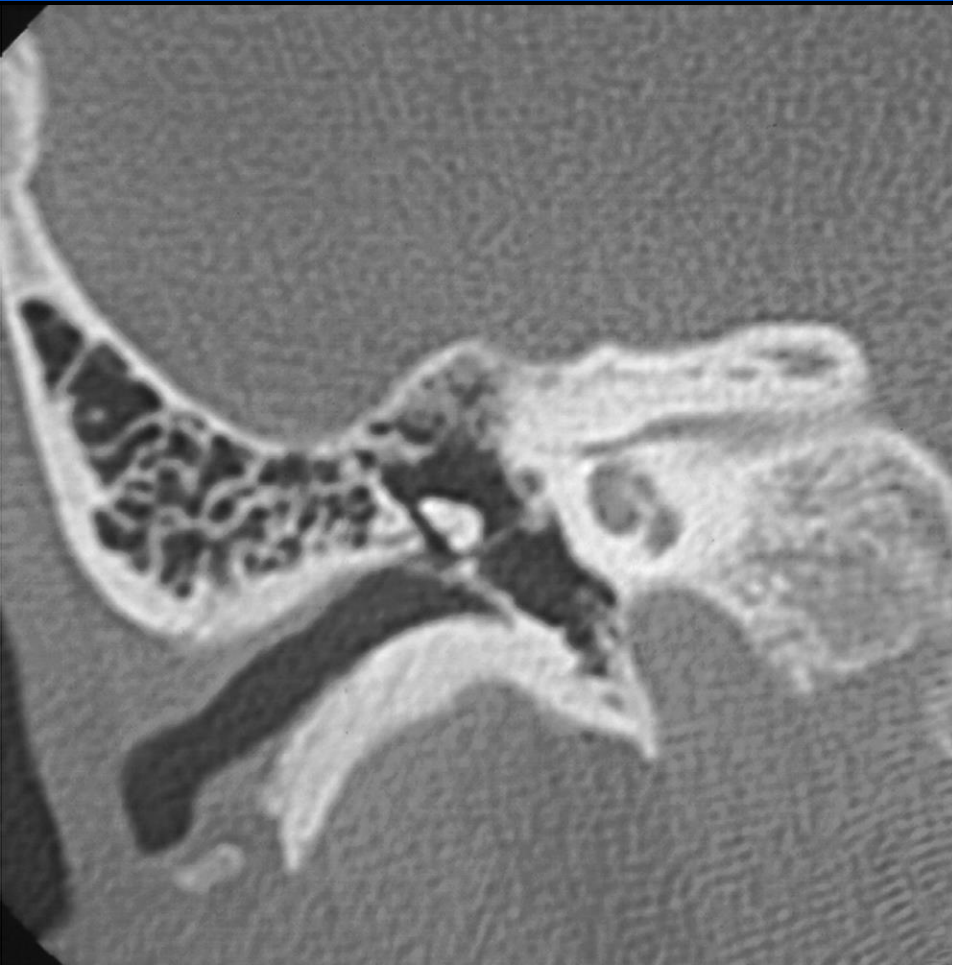

EAC Atresia



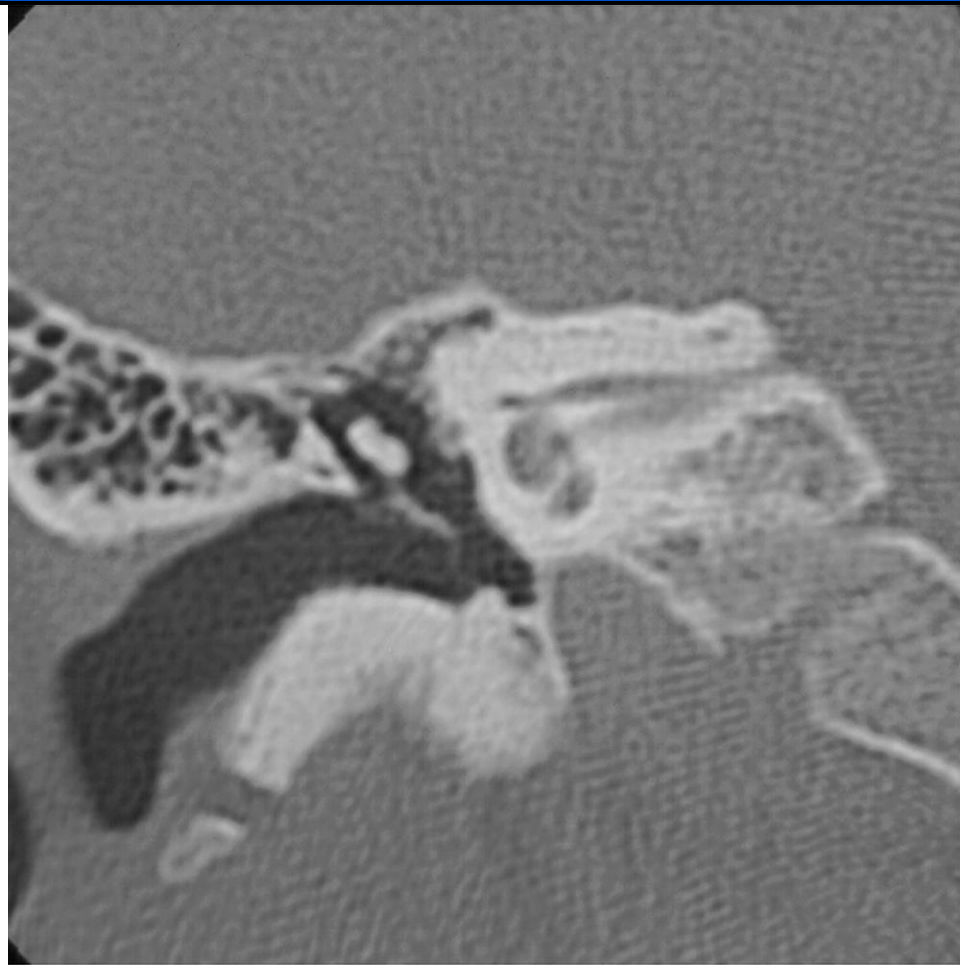

Normal

EAC Atresia - Severe

