Facial Nerve Anatomy

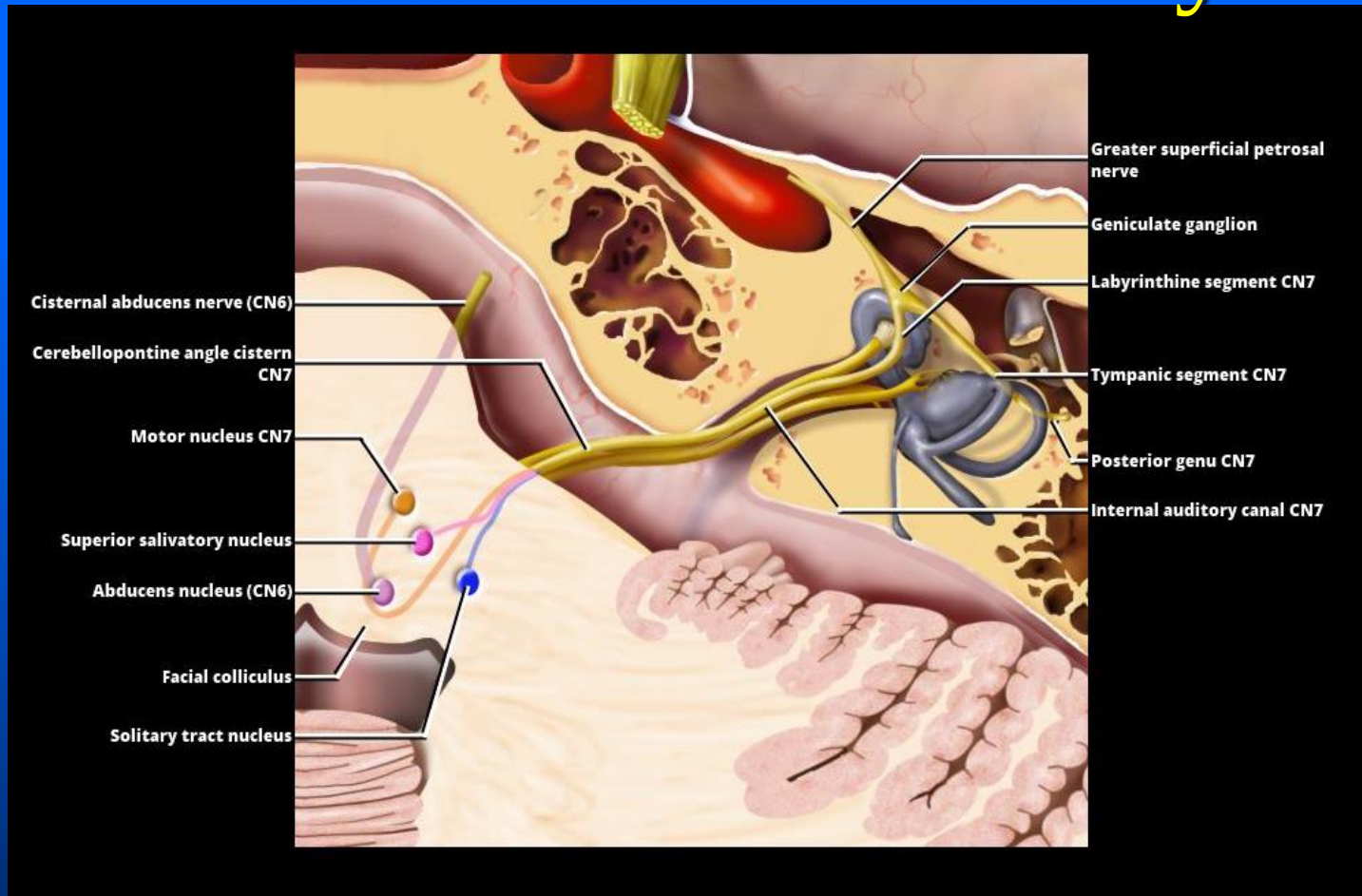

Axial graphic of CN7 nuclei. Motor nucleus sends out its fibers to circle CN6 nucleus before reaching root exit zone at pontomedullary junction.

Superior salivatory nucleus sends parasympathetic secretomotor fibers to lacrimal, submandibular and sublingual glands.

Solitary tract nucleus receives anterior 2/3 tongue taste information.

Anterosuperior.



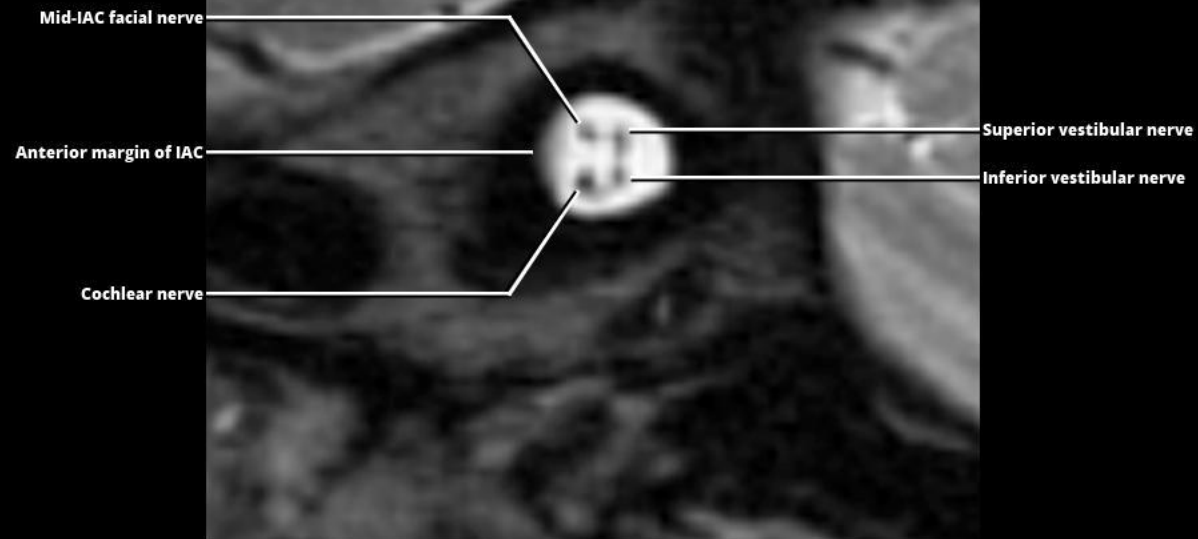

STAT 

In the mid-internal auditory canal (IAC) 4 nerves are clearly identified. The facial nerve is anterosuperior



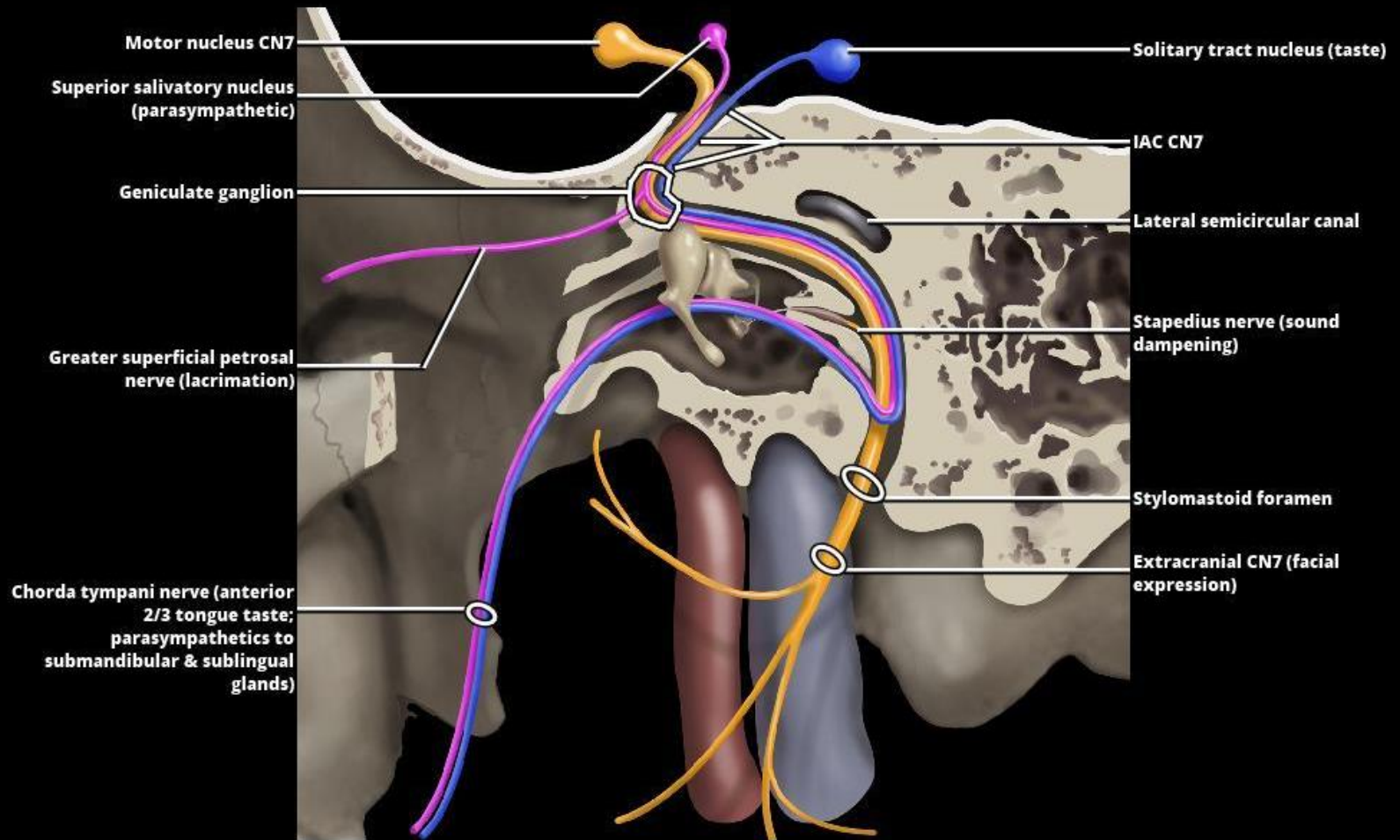

4 Segments

- Intraaxial
- Cisternal
- Intratemporal
- Extracranial (parotid)

Intratemporal Segment

■ IAC

- Porus acusticus to IAC fundus;

■ Labyrinthine

- Connects fundal CN7 to geniculate ganglion

■ Tympanic

- Connects anterior to posterior genu, passing under lateral semicircular canal
- Posterior genu connects tympanic to mastoid CN7

■ Mastoid

- Inferiorly directed from posterior genu to stylomastoid foramen
- Stapedius & chorda tympani nerves branch from mastoid segment

Facial Nerve Enhancement,

■ Normal

- Geniculate ganglion
- Tympanic
- Mastoid segments

■ Normal CN7

enhancement will not
change over time!

■ Not normal

- Cisternal
- Labyrinthine segment
- Extracranial mastoid FN



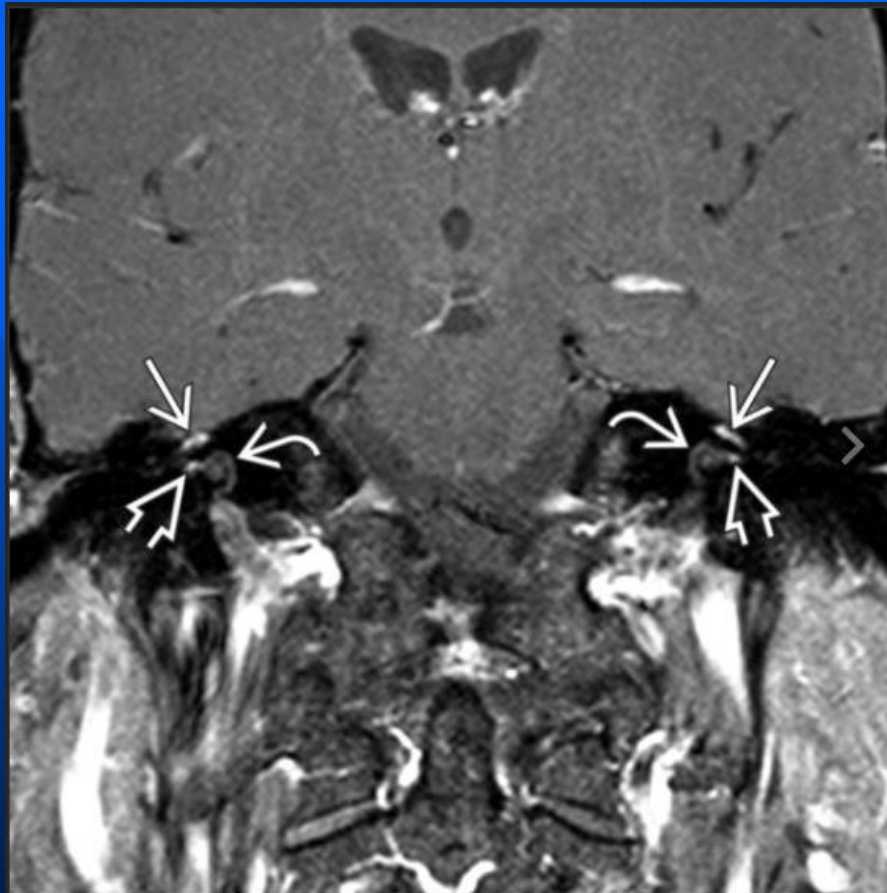

[Download to Presentation](#)

Coronal T1WI C+ FS MR in the same patient shows the normal geniculate ganglion enhancement → just superior to the cochleas ↗. Note that the tensor tympani muscles ↗ both also enhance. With 3T imaging, more normal enhancement of structures within the temporal bone is seen.

