Facial nerve venous malformation (FNVVM)

- Facial nerve hemangioma/ossifying hemangioma.
- Benign developmental lesion near intratemporal CN7 in geniculate fossa area
- Imaging
 - "Honeycomb" high-density matrix lesion in geniculate fossa area (bone CT)
 - Enhancing geniculate ganglion area lesion with irregular margins (T1 C+ MR)

Facial Nerve Hemangioma



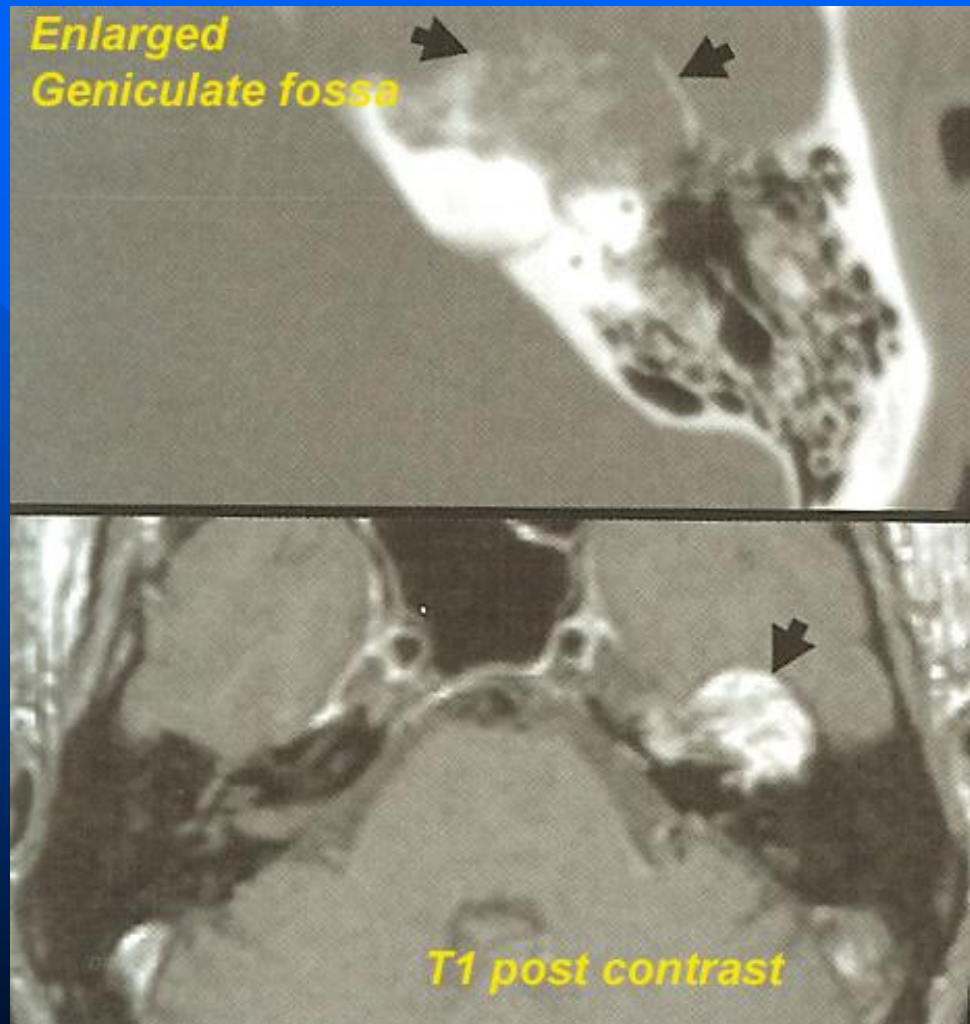

Cont



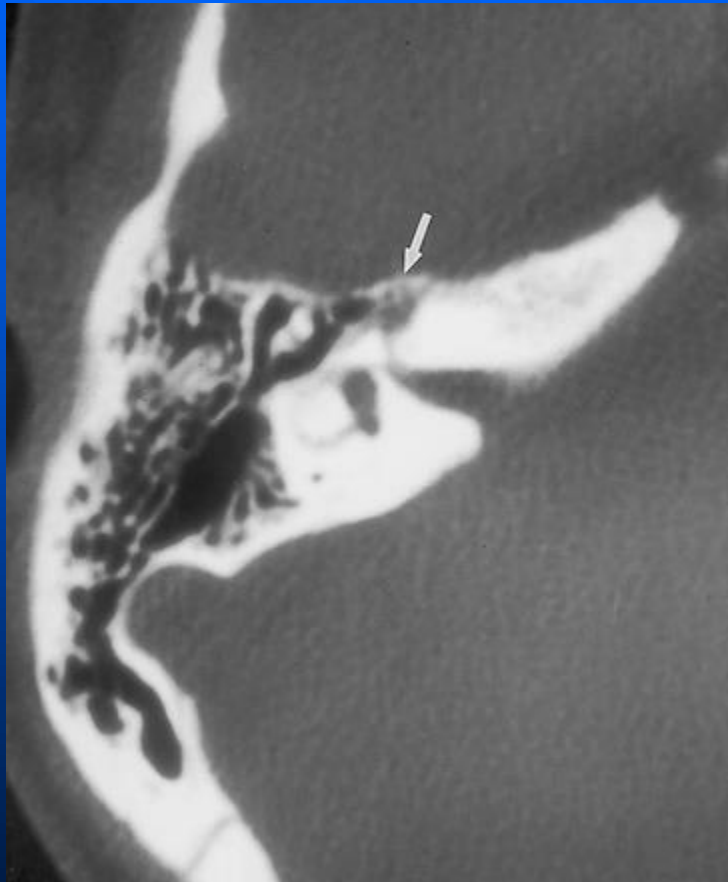

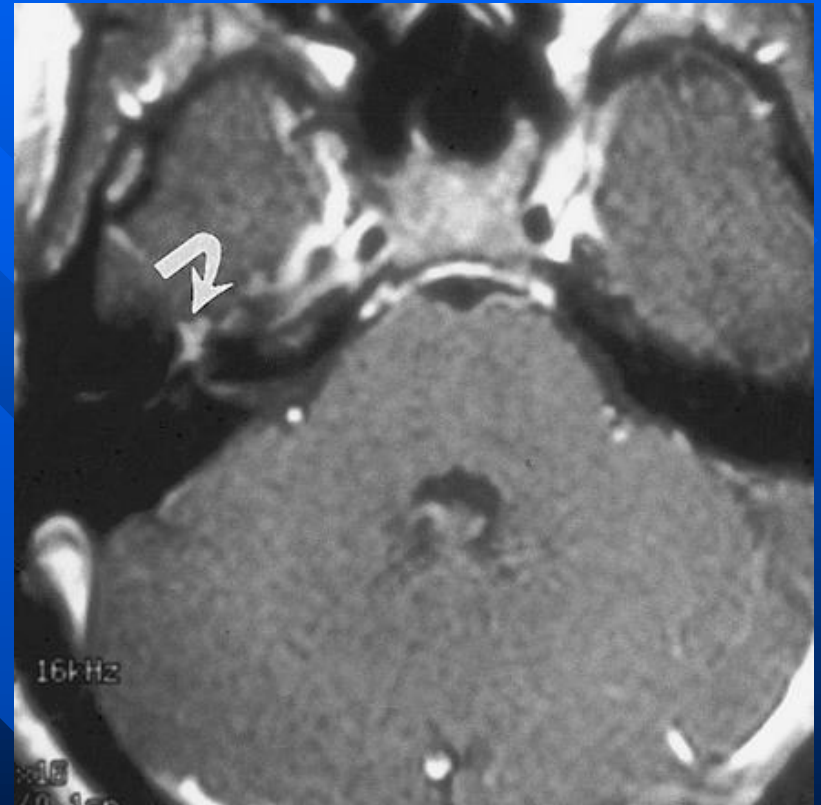

Cont

