Post-Inflammatory Bony Fixation = Tympanosclerosis

■ Clinical Presentation

- Chronic ME infection
- Post-traumatic or post-op middle ear
- Conductive HL



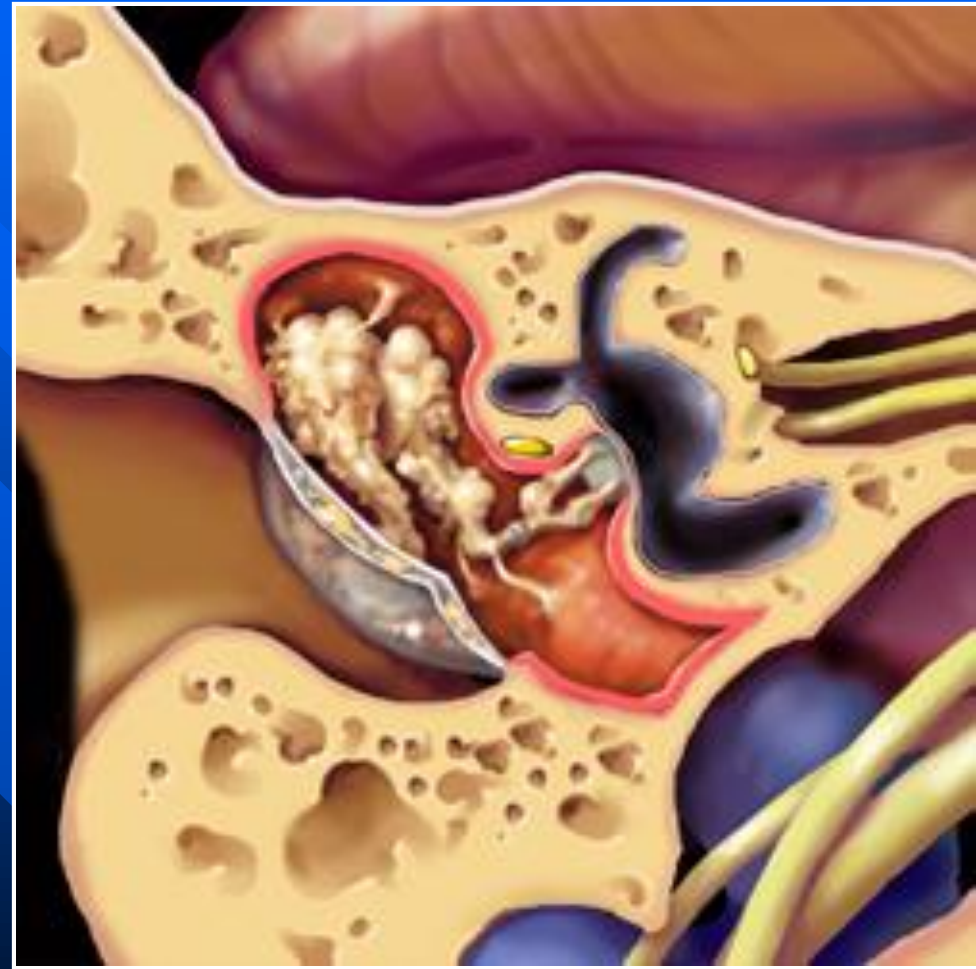

Tympanosclerosis: Clinical Presentation

Intact Tympanic Membrane

Middle Ear



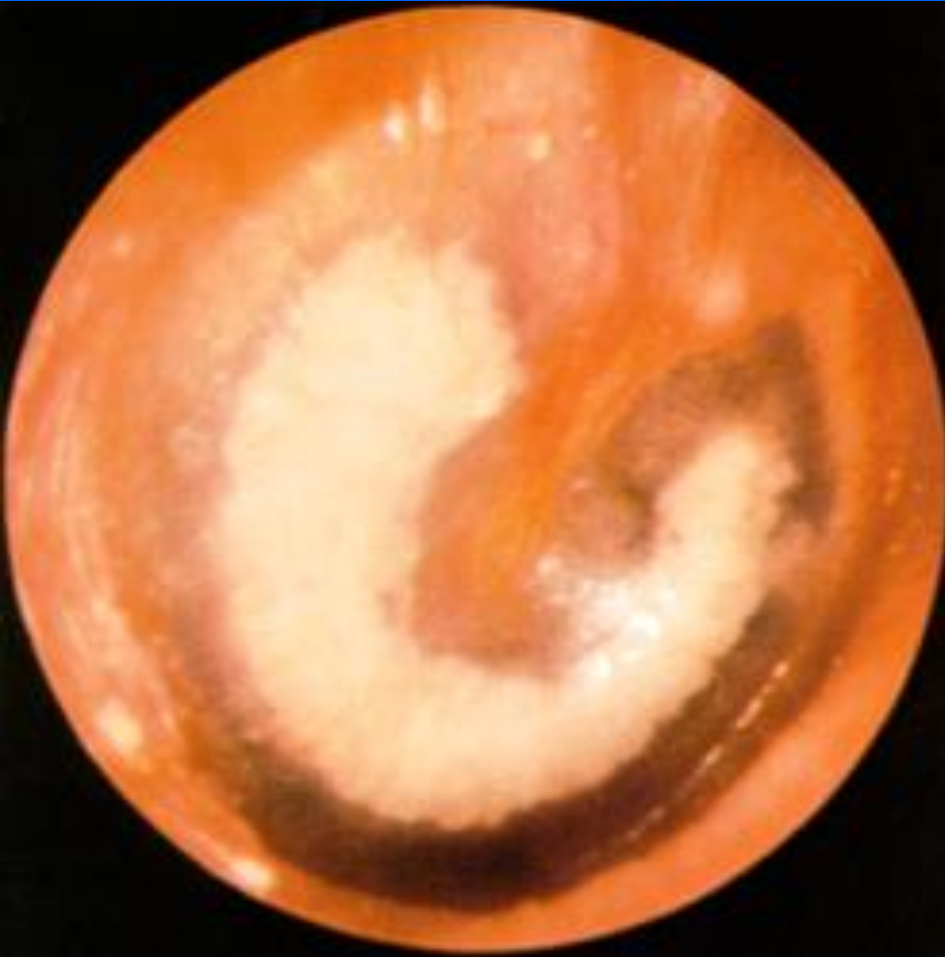

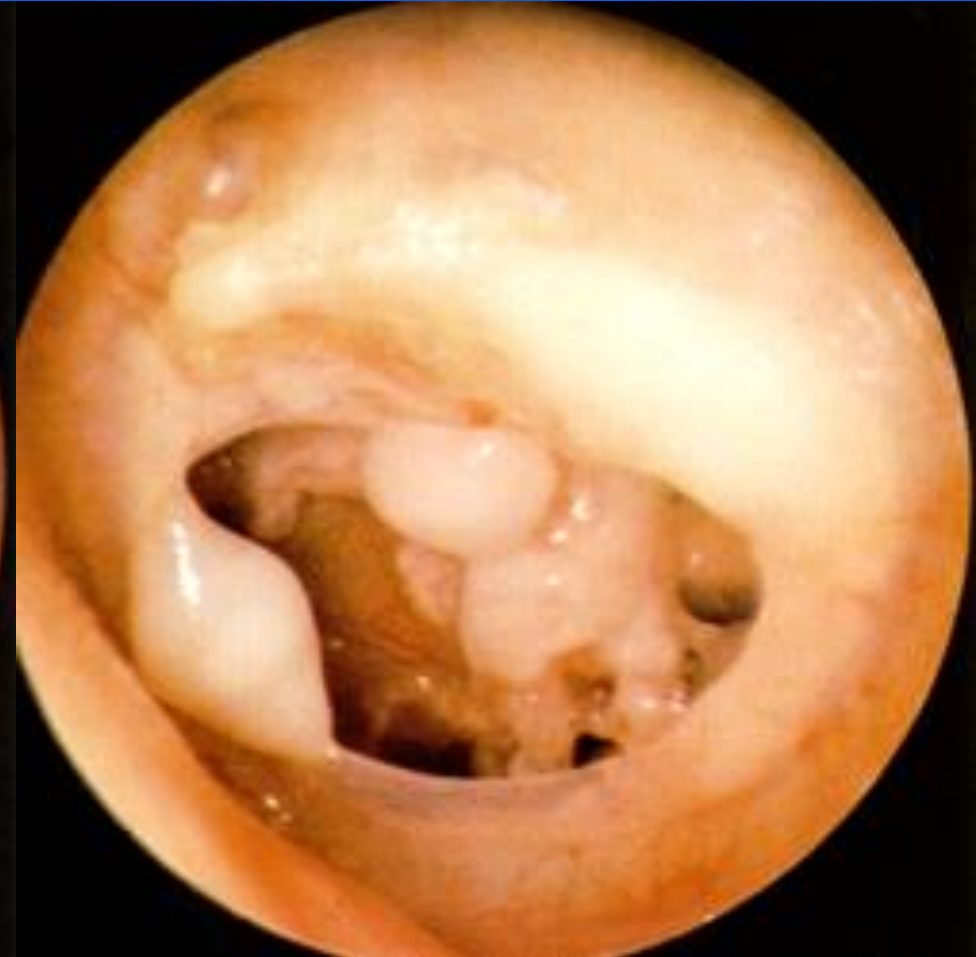

Ossicular Tympanosclerosis

