Fish vertebra

- Also **codfish vertebra**) describes the biconcave appearance of vertebrae (especially lumbar vertebrae).
- Osteoporosis
- sickle cell disease
- Hereditary spherocytosis
- Homocystinuria
- Renal osteodystrophy
- Osteogenesis imperfecta
- Thalassemia major (rarely)



Cupid's Bow



Wedge Vertebra



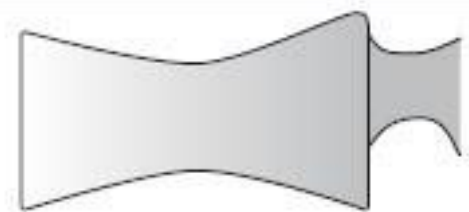

Fish Vertebra



Pancake Vertebra



H Vertebra



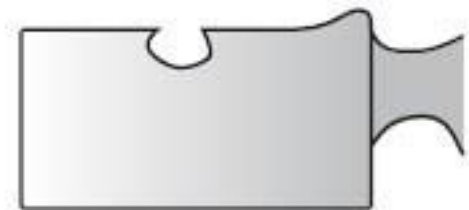

Schmorl Node

Vertebral Endplate Abnormalities

