Multiple Sclerosis



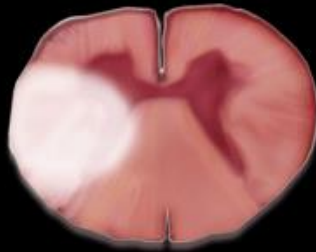

Multiple Sclerosis



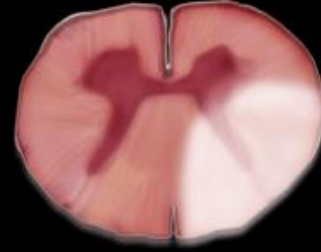

Multiple Sclerosis



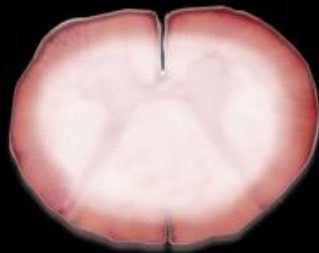

**Transverse Myelitis
Neuromyelitis Optica
Multiple Sclerosis
Cross sectional Ischemia**



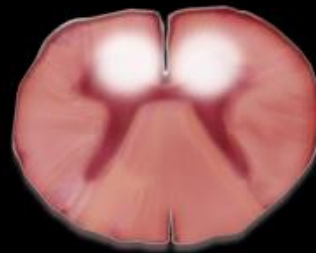

**Anterior horn Ischemia
Polio
Post-vaccination
Neuromyelitis Optica**



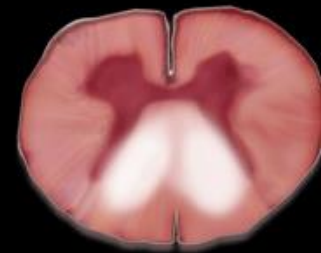

Vit B12 defic

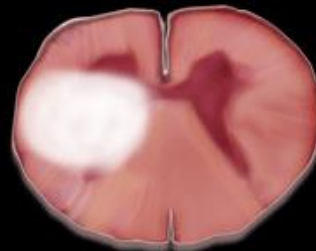

**MS
Herpes**



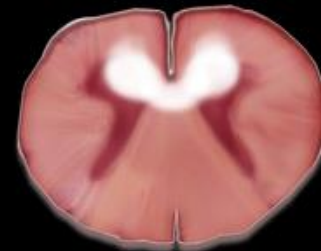

Ischemia

- Short segment involvement
 - common in:
 - MS
 - uncommon in:
 - Transverse myelitis - partial form
- Long segment involvement
 - common in:
 - Transverse myelitis - complete form
 - Neuromyelitis Optica
 - uncommon in:
 - MS

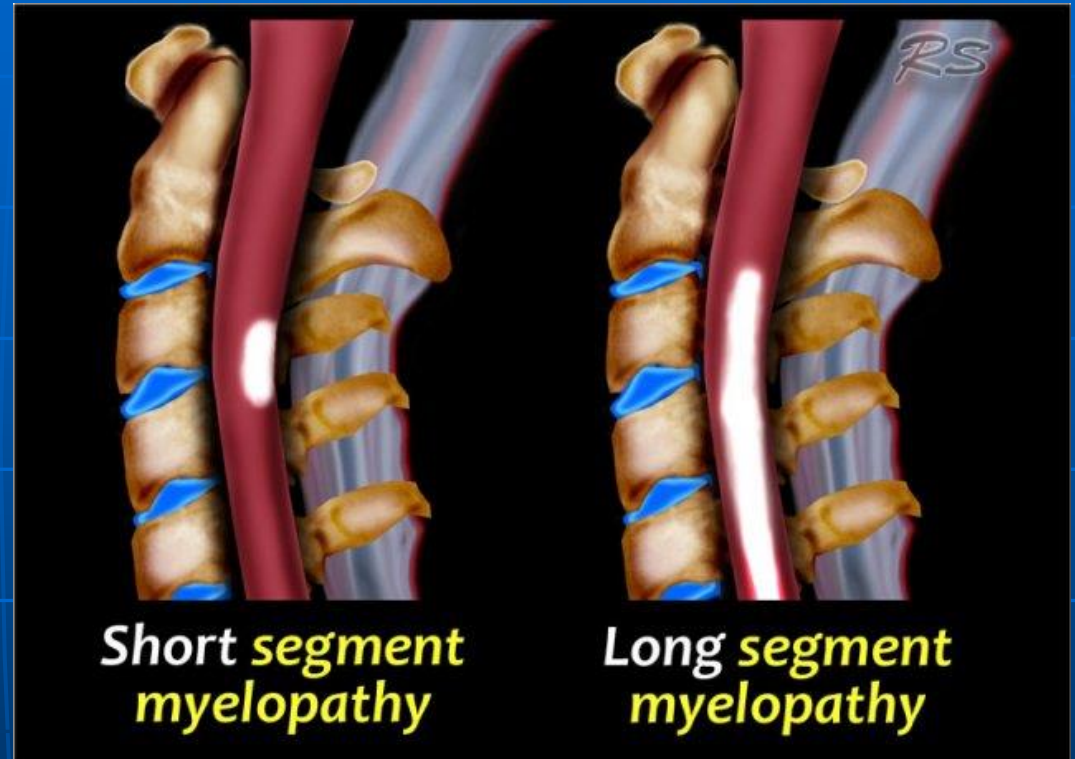

Biomarkers and Imaging Findings in Myelitis

Majda M Thurnher, MD, EDiNR



Multiple Sclerosis
(MS)



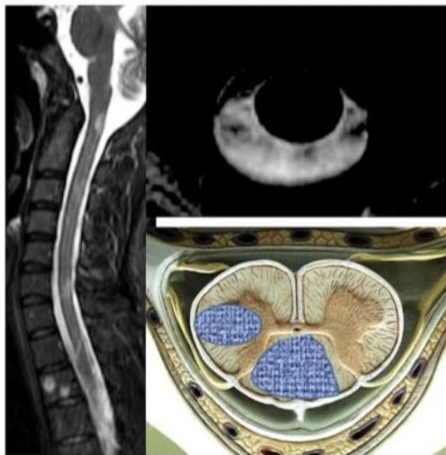

Neuromyelitis Optica
Spectrum Disorder
(NMOSD)



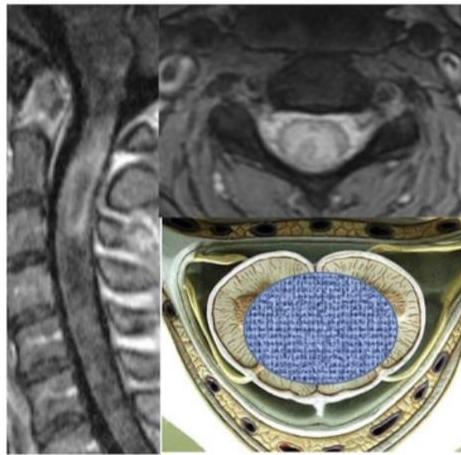

Myelin Oligodendrocyte
Glycoprotein-associated disease
(MOGAD)



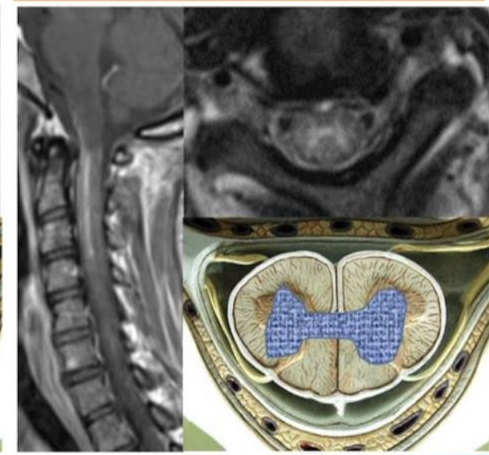

#ASNR23

ASNR23
APRIL 29 – MAY 3
CHICAGO
TRANSFORMING THE FUTURE
OF NEURORADIOLOGY

